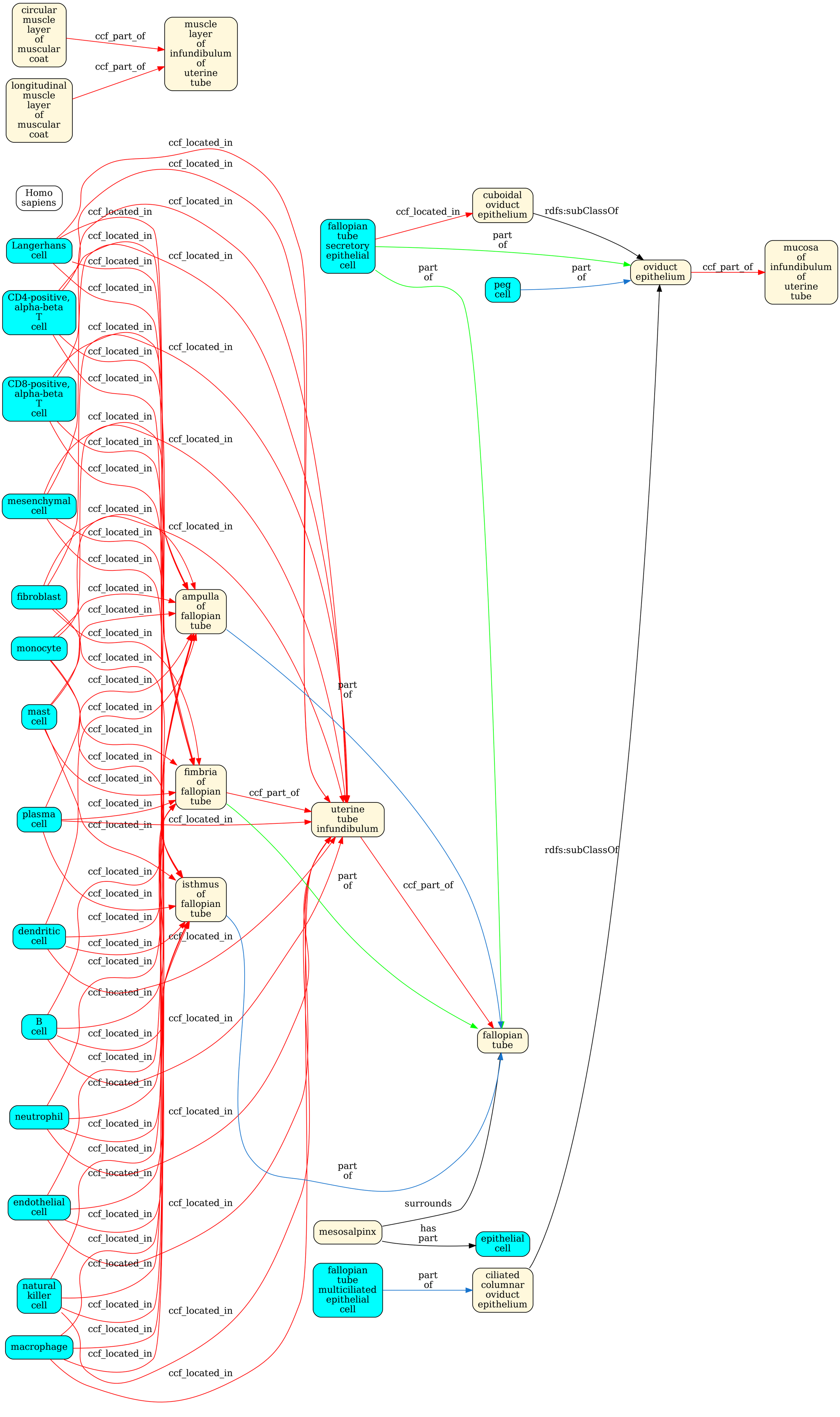
circular muscle layer of muscular coat
longitudinal muscle layer of muscular coat
ccf_part_of
ccf_part_of
muscle layer of infundibulum of uterine tube
Homo sapiens
Langerhans cell
CD4-positive, alpha-beta T cell
CD8-positive, alpha-beta T cell
mesenchymal cell
fibroblast
monocyte
mast cell
plasma cell
dendritic cell
B cell
neutrophil
endothelial cell
natural killer cell
macrophage
ccf_located_in
ampulla of fallopian tube
fimbria of fallopian tube
isthmus of fallopian tube
uterine tube infundibulum
fallopian tube
fallopian tube secretory epithelial cell
ccf_located_in
cuboidal oviduct epithelium
rdfs:subClassOf
part of
peg cell
oviduct epithelium
ccf_part_of
mucosa of infundibulum of uterine tube
part of
part of
part of
part of
rdfs:subClassOf
mesosalpinx
surrounds
has part
epithelial cell
fallopian tube multiciliated epithelial cell
part of
ciliated columnar oviduct epithelium