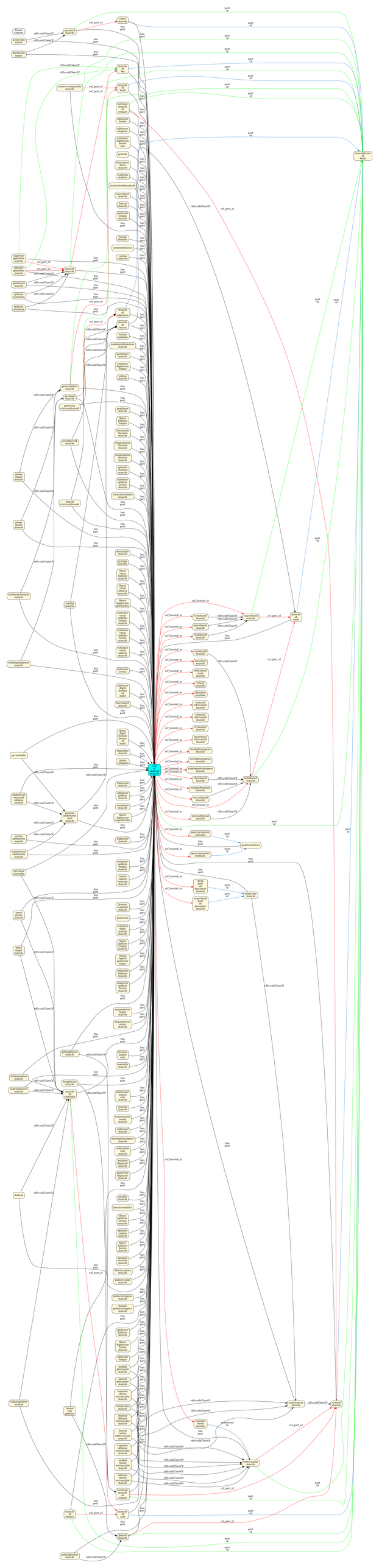
thoracic vertebra
pectoralis minor
pectoralis major
pectoral muscle
rdfs:subClassOf
has part
ccf_part_of
chest muscle
part of
muscle of leg
muscle of back
transversospinalis muscle
sternocostalis of tongue
adductor brevis
adductor longus
extensor digitorum brevis pes
gracilis
tibialis anterior muscle
soleus
scalenus medius
sternocleidomastoid
coccygeus muscle
iliacus muscle
palmaris longus muscle
biceps femoris
semitendinosus
rectus femoris
musculature of body
superior gemellus muscle
inferior gemellus muscle
gluteal muscle
piriformis muscle
gluteus minimus
gluteus maximus
muscle of arm
muscle of thorax
muscle of forearm
rectus abdominis
semimembranosus muscle
pectineus muscle
extensor longus
soleus muscle
pronator teres muscle
pectoral muscle
posterior crico-arytenoid
anconeus muscle
flexor digitorum longus
circumflexus iliacus muscle
circumflexus iliacus muscle
longissimus cervicis muscle
spinalis thoracis muscle
extensor brevis muscle
coracobrachialis muscle
lateral crico-arytenoid
power muscle
brachialis muscle
triceps brachii
flexor carpi radialis muscle
flexor carpi ulnaris muscle
flexor digitorum profundus
extensor carpi radialis longus muscle
extensor carpi radialis brevis muscle
extensor ulnaris muscle
supinator muscle
palmaris brevis
abductor digiti minimi manus
opponens digiti minimi
interossei
lumbricalis muscle
flexor digiti minimi brevis manus
flexor digiti minimi brevis pedis
stapedius muscle
tensor tympani
gracilis muscle
ccf_located_in
ccf_located_in ccf_part_of
myohyoid muscle
rdfs:subClassOf
suprahyoid muscle
ccf_part_of
geniohyoid muscle
emohyoid muscle
stylohyoid muscle
has part
omohyoid muscle
sternothyroid muscle
sartorius muscle
sphincter ani muscle
ciliary muscle
dilatator pupillae
internal intercostal muscle
external intercostal muscle
cremaster muscle
innominate intercostal muscle
cricopharyngeus muscle
cricopharyngeus muscle
salpingopharyngeus muscle
thyrohyoid muscle
rectus capitis anterior muscle
sternothyroid muscle
gastrocnemius lateralis
gastrocnemius
gastrocnemius medialis
deep part of masseter muscle
superficial part of masseter muscle
masseter muscle
transversus abdominis muscle
rectus abdominis muscle
external abdominal oblique muscle
internal abdominal oblique muscle
rectus capitis posterior major
rectus capitis posterior minor
obliquus capitis inferior muscle
obliquus capitis superior muscle
splenius muscle
longissimus muscle
iliocostalis muscle
serratus posterior inferior muscle
serratus posterior superior muscle
levator scapulae muscle
platysma
extensor digiti minimi muscle
flexor pollicis longus muscle
rectus capitis anterior muscle
abductor pollicis brevis muscle
abductor pollicis longus muscle
supinator muscle
pronator quadratus
flexor pollicis brevis muscle
opponens pollicis muscle
opponens digiti minimi manus
interossei manus
lumbricalis manus
anterior muscle
posterior muscle
deltoid
teres minor muscle
teres major muscle
subscapularis muscle
supraspinatus muscle
infraspinatus muscle
serratus anterior muscle
pectoralis major muscle
pectoralis minor muscle
latissimus dorsi muscle
rhomboideus major
rhomboideus minor
trapezius muscle
levator scapulae
serratus anterior
brachioradialis
flexor digitorum brevis muscle
abductor longus
rectus capitis anterior muscle
lateral pterygoid muscle
superior rectus muscle
inferior rectus muscle
superior oblique muscle
inferior oblique muscle
lateral rectus muscle
superior oblique extraocular muscle
rectus capitis lateralis muscle
inferior oblique extraocular muscle
extraocular muscle
ocular muscle
superior lateral pterygoid
connected to
has part
ccf_part_of
rdfs:subClassOf
ccf_located_in
part of
has part
deltoid muscle
muscle of manus
muscle of pes
lateral muscle
pedunculopontine muscle
rectus femoris muscle
vastus medialis
vastus lateralis
vastus intermedius
iliopsoas muscle
sartorius muscle
tensor fasciae latae muscle
adductor magnus
adductor brevis
adductor longus
pectineus muscle
gracilis
obturator externus muscle
obturator internus muscle
quadratus femoris muscle
gemellus muscle
piriformis muscle
gluteus minimus
gluteus medius
gluteus maximus
tensor fasciae latae muscle
sartorius muscle
rectus femoris muscle
vastus medialis
vastus lateralis
vastus intermedius
iliopsoas muscle
pectineus muscle
adductor magnus
adductor brevis
adductor longus
gracilis
obturator externus muscle
obturator internus muscle
quadratus femoris muscle
gemellus muscle
piriformis muscle
gluteus minimus
gluteus medius
gluteus maximus
tensor fasciae latae muscle
sartorius muscle
rectus femoris muscle
vastus medialis
vastus lateralis
vastus intermedius
iliopsoas muscle
pectineus muscle
adductor magnus
adductor brevis
adductor longus
gracilis
obturator externus muscle
obturator internus muscle
quadratus femoris muscle
gemellus muscle
piriformis muscle
gluteus minimus
gluteus medius
gluteus maximus
tensor fasciae latae muscle
sartorius muscle
rectus femoris muscle
vastus medialis
vastus lateralis
vastus intermedius
iliopsoas muscle
pectineus muscle
adductor magnus
adductor brevis
adductor longus
gracilis
obturator externus muscle
obturator internus muscle
quadratus femoris muscle
gemellus muscle
piriformis muscle
gluteus minimus
gluteus medius
gluteus maximus
tensor fasciae latae muscle