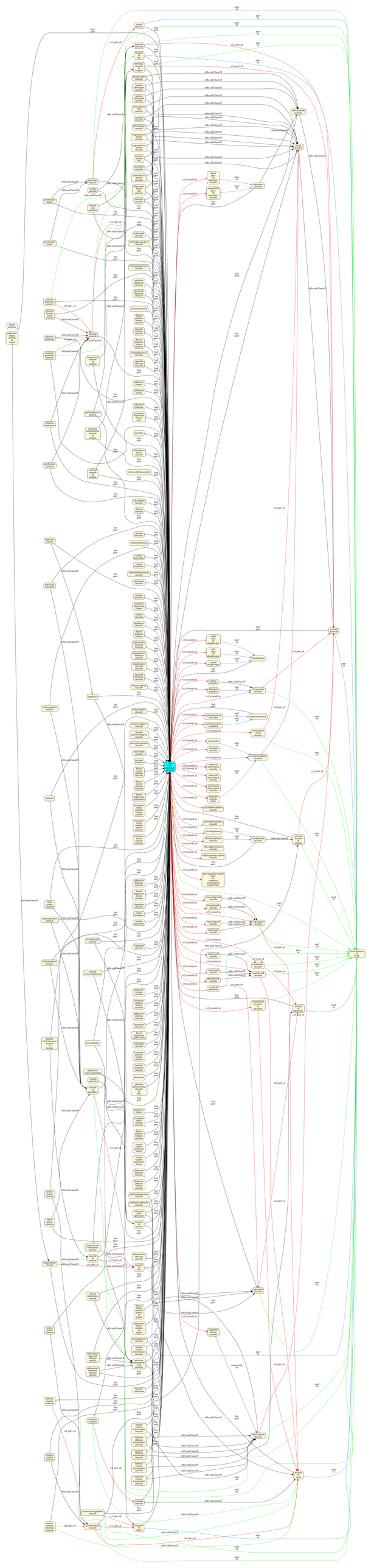

Homo sapiens
abductor digiti minimi of hand
chest muscle
palatal muscle
muscle of leg
intrinsic muscle of tongue
temporalis muscle
medial pterygoid muscle
lateral pterygoid muscle
orbicularis oris muscle
nasalis muscle
buccinator muscle
zygomaticus major muscle
zygomaticus minor muscle
levator anguli oris
mentalis muscle
transversus menti muscle
depressor anguli oris muscle
risorius muscle
pectoral muscle
uvular muscle
pectoralis major
tensor veli palatini
masticatory muscle
facial muscle
deep part of masseter muscle
superficial part of masseter muscle
masseter muscle
subcostal muscle
palatopharyngeus muscle
pectoralis minor
thyroepiglotticus muscle
anterior digastric muscle
posterior digastric muscle
inferior gemellus muscle
tensor fasciae latae muscle
brachioradialis
flexor pollicis brevis muscle
gluteus minimus
gluteal muscle
spinalis capitis muscle
superior gemellus muscle
flexor hallucis brevis muscle
aryepiglotticus muscle
transverse muscle of tongue
spinalis cervicis muscle
adductor longus
adductor brevis
adductor magnus
extensor digitorum brevis pes
palatoglossus muscle
gluteus maximus
gracilis
superior longitudinal muscle of tongue
latissimus dorsi muscle
piriformis muscle
vertical muscle of tongue
sternocleidomastoid
coccygeus muscle
iliacus muscle
splenius capitis
biceps femoris
semitendinosus
vastus lateralis
vastus medialis
semimembranosus muscle
serratus ventralis
pectineus muscle
tibialis anterior
extensor digitorum longus
soleus muscle
popliteus muscle
flexor hallucis longus
iliocostalis thoracis muscle
longissimus thoracis muscle
longissimus cervicis muscle
spinalis thoracis muscle
iliococcygeus muscle
splenius
subscapularis muscle
puborectalis muscle
pubococcygeus muscle
female pubococcygeus muscle
coracobrachialis muscle
brachialis muscle
triceps brachii
cell of skeletal muscle
flexor carpi radialis muscle
flexor carpi ulnaris muscle
deltoid
flexor digitorum profundus
extensor carpi radialis longus muscle
extensor carpi radialis brevis muscle
extensor carpi ulnaris muscle
cranial muscle
right crus of diaphragm
left crus of diaphragm
costal diaphragm
diaphragm
ciliary muscle
dilatator pupillae
intra-ocular muscle
gastrocnemius lateralis
gastrocnemius medialis
gastrocnemius
orbicularis oculi muscle
occipitalis
sartorius muscle
occipitofrontalis muscle
internal intercostal muscle
external intercostal muscle
innermost intercostal muscle
frontalis muscle belly
stylopharyngeus muscle
cricopharyngeus muscle
ceratoglossus
chondroglossus muscle
hyoglossus muscle
extrinsic muscle of tongue
thyropharyngeus muscle
salpingopharyngeus muscle
pterygopharyngeal part of superior pharyngeal constrictor
adductor hallucis muscle
flexor digitorum brevis muscle
teres major muscle
stapedius muscle
tensor tympani
supraspinatus muscle
tibialis posterior
cricothyroid muscle
trapezius muscle
infraspinatus muscle
lateral crico-arytenoid
sternothyroid muscle
thyrohyoid muscle
sternohyoid muscle
infrahyoid muscle
omohyoid muscle
stylohyoid muscle
cremaster muscle
musculature of body
palmaris longus muscle
extensor pollicis brevis muscle
adductor pollicis muscle
mylohyoid muscle
suprahyoid muscle
geniohyoid muscle
urethral sphincter
anconeus muscle
constrictor muscle of pharynx
muscle of abdomen
palmar interosseous muscle of manus
pyramidalis
flexor digitorum superficialis
supinator muscle
extensor pollicis longus muscle
levator scapulae muscle
posterior crico-arytenoid
platysma
vocalis muscle
muscle of shoulder
plantar interosseous muscle of pes
palmaris brevis
extensor digiti minimi muscle
flexor pollicis longus muscle
rectus capitis posterior major
rectus capitis posterior minor
abductor hallucis muscle
abductor pollicis brevis muscle
psoas major muscle
bulbospongiosus muscle
ischiocavernosus muscle
external anal sphincter
teres minor muscle
muscle of larynx
transversus abdominis muscle
iliocostalis cervicis muscle
hypothenar muscle
muscle of manus
muscle of arm
perineal muscle
rectus abdominis muscle
flexor digiti minimi brevis of hand
superior tarsal muscle
psoas minor muscle
opponens digiti minimi of hand
genioglossus muscle
medial rectus extraocular muscle
abdominal internal oblique muscle
anterior abdominal wall muscle
abdominal external oblique muscle
levator costarum
rectus capitis anterior
scalenus medius
lateral rectus extra-ocular muscle
extra-ocular muscle
longus capitis muscle
inferior oblique extraocular muscle
superior oblique extraocular muscle
inferior rectus extraocular muscle
superior rectus extraocular muscle
muscle of neck
scalene muscle
transversospinales muscle
rectus capitis lateralis muscle
prevertebral muscle
muscle of back
has part
part of
rdfs:subClassOf
ccf_part_of
ccf_located_in
connected to