

XXXXXX  
Age: 55 Years

XXXXXX, XXXXXX

HR 61 . Sinus rhythm  
    . Right bundle branch block  
PR 127 \* Inferior QRS fractionation (crochetage sign), suggestive of structural heart  
QRSD 143 disease (ASD)  
QT 464 . No previous ECG available for comparison  
QTcR 430  
QTcF 467  
-- AXIS --  
P 28  
QRS -4  
T -14

- ABNORMAL ECG -

Edited

12 Lead; Standard Placement

Not confirmed



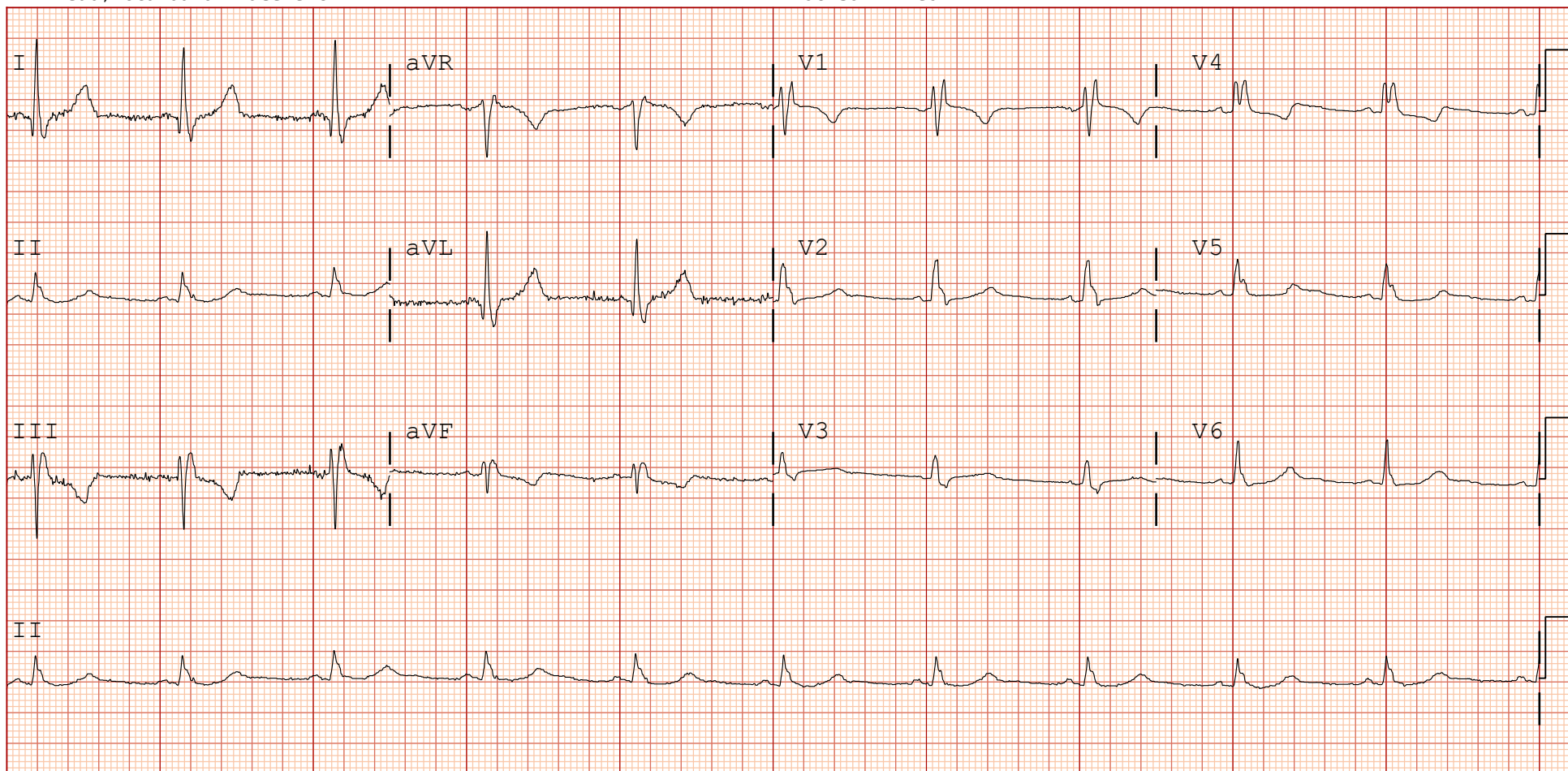

bc908804a311ed4823001417670029