

XXXXXX

XXXXXX, XXXXXX

Age: 58 Years

HR 86 . Sinus rhythm
* QT prolongation, measurement limited by P wave fusion
PR 161 . When compared with ECG of 21-Apr-2023 0:01:08,
QRSD 94 . Significant axis, voltage or hypertrophy change

QTcB 0

QTcF 0

-- AXIS --

P 73

QRS 67

T -74

- ABNORMAL ECG -

Edited

12 Lead; Standard Placement

Not confirmed



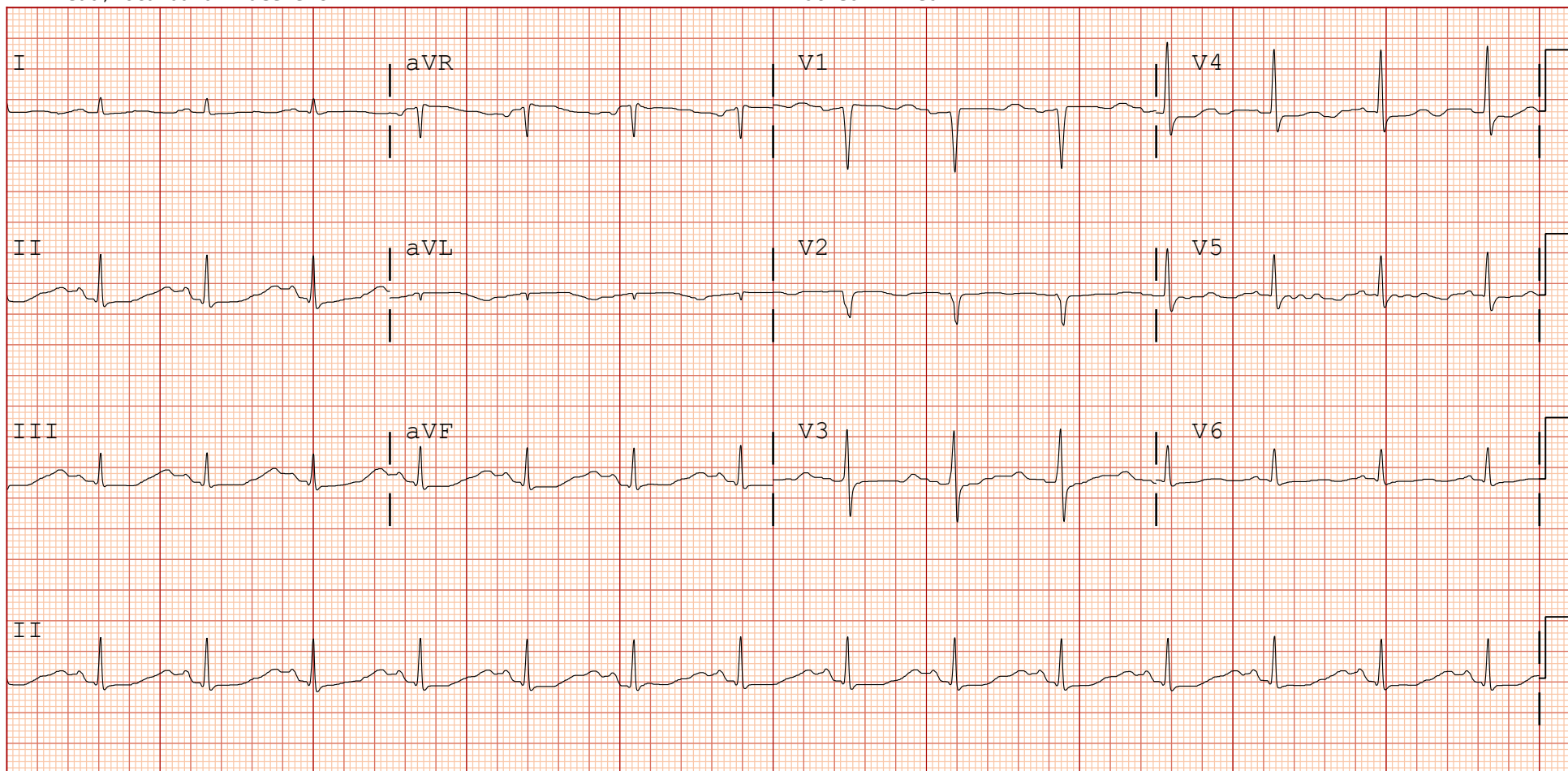

Device: AMCAHT831401

Speed: 25 mm/sec

Limb: 10 mm/mV

Chest: 10 mm/mV

F 60~ 0.5-40 Hz W

PH110CS66 bCL P?