

XXXXXX
Age: 80 Years

XXXXXX, XXXXXX

HR 75 . Sinus or ectopic atrial rhythm
 . Right bundle branch block
PR 155 . When compared with ECG of 07-Dec-2022 11:49:24,
QRSD 122 . Significant axis, voltage or hypertrophy change
QT 448
QTcR 460
QTcF 483
-- AXIS --
P -70
QRS -9
T 5

- ABNORMAL ECG -

12 Lead; Standard Placement

Not confirmed



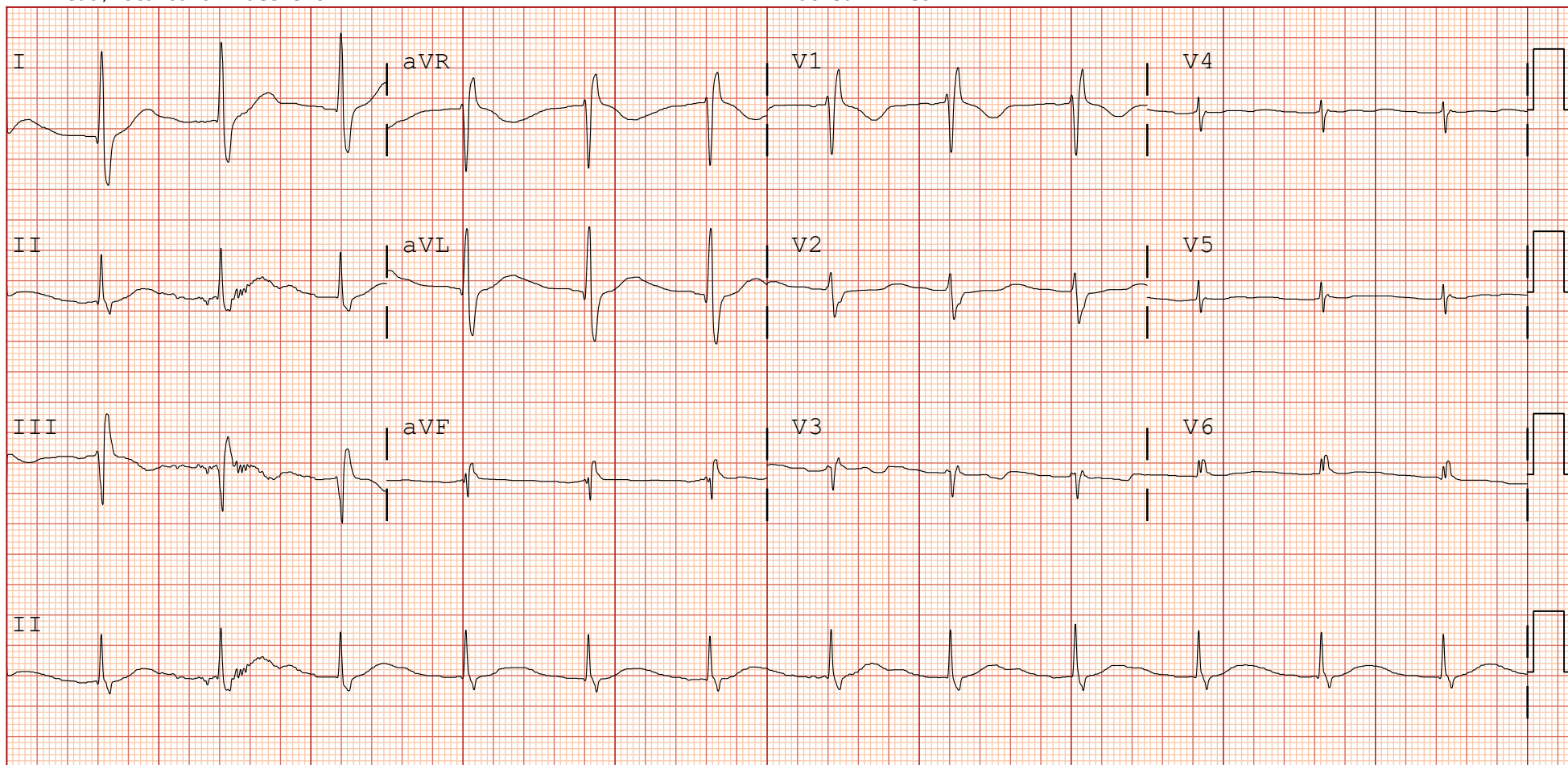

Device: AMCAHT831407

Speed: 25 mm/sec

Limb: 10 mm/mV

Chest: 10 mm/mV

F 60~ 0.15-100 Hz

PH110CS66 bCL P?