Mesorectal
Fascia
Involvement



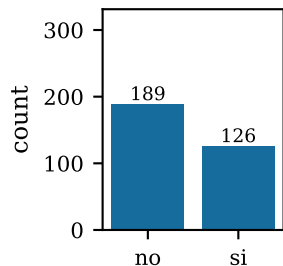

Peritoneal
Reflection
Involvement



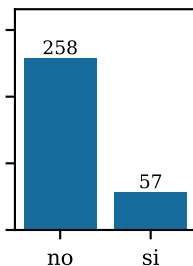

N Stage



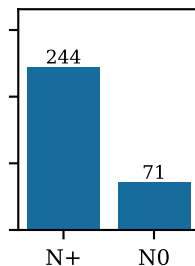

MRF



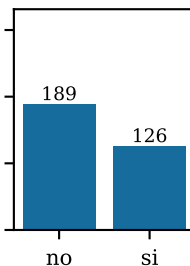

EMVI



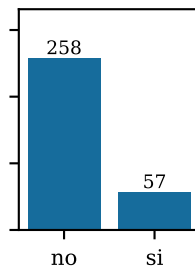

Metastasis



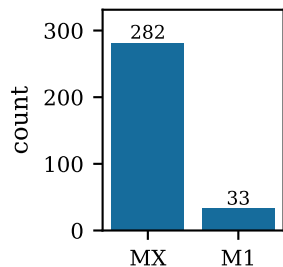

Sphincter
Infiltration



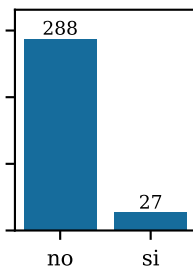

Extra-organ
Infiltration



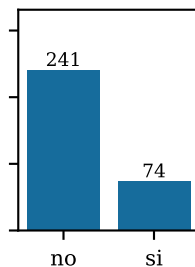

Unknown
Lymph
Nodes



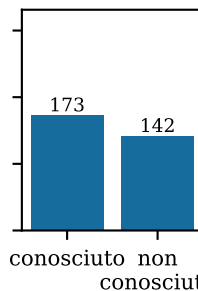

Tumor
Deposits

