Morphology



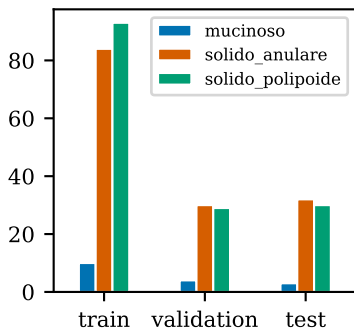

Adipose Tissue Infiltration



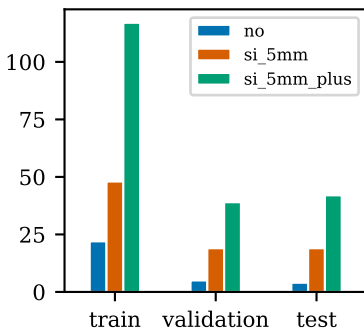

Peritoneal Reflection Involvement



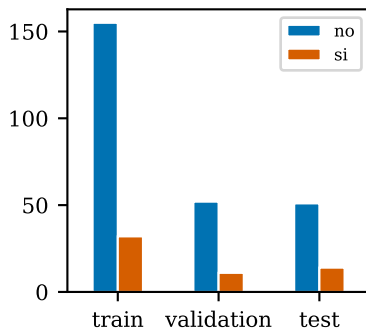

T Stage



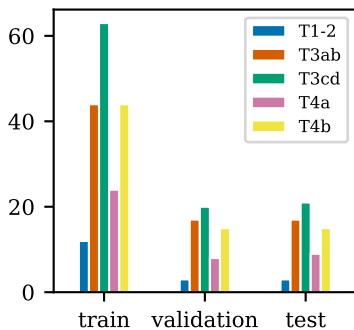

N Stage



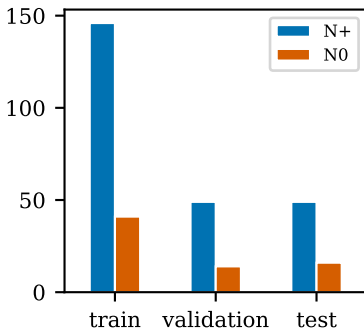

EMVI



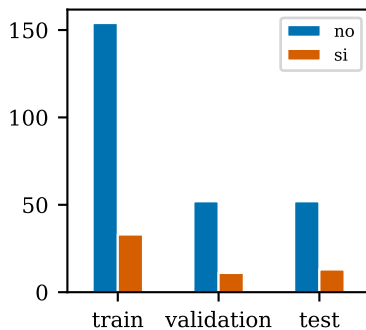

Metastases



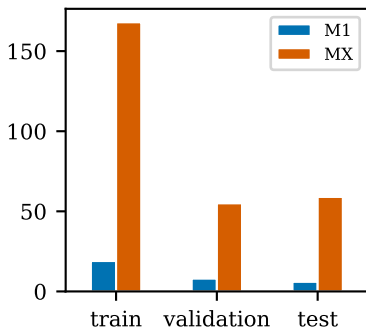

Sphincter Infiltration



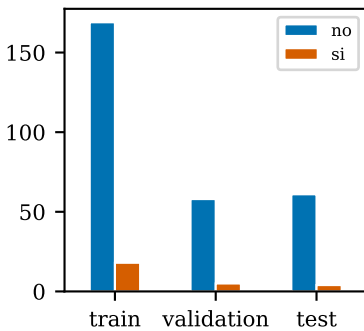

Tumor Deposits

