

# ECG Report

**DECK MOUNT**

## Patient Details

Name:	asdf	Age:	22	Gender:	Male
Date:	2025-09-29	Time:	17:02:02		

## Report Overview

Maximum Heart Rate:	0 bpm
Minimum Heart Rate:	0 bpm
Average Heart Rate:	0 bpm

## OBSERVATION

Interval Names	Observed Values	Standard Range
Heart Rate	0 bpm	60-100
PR Interval	0 ms	120 ms - 200 ms
QRS Complex	0 ms	70 ms - 120 ms
QT Interval	380 ms	300 ms - 450 ms
QTC Interval	0 ms	300 ms - 450 ms
QRS Axis	--°	Normal
ST Interval	0 ms	80 ms - 120 ms

## ECG Report Conclusion

S.No.	Conclusion
1	Sinus Rhythm
2	PAC (Premature Supraventricular Contraction)
3	Couplet of PAC
4	PAC Trigeminy
5	Supraventricular Tachycardia

Name: asdf  
Age: 22  
Gender: Male

HR : 0 bpm      QT : 380 ms  
PR : 0 ms      QTc: 0 ms  
QRS: 0 ms      ST : 0 ms



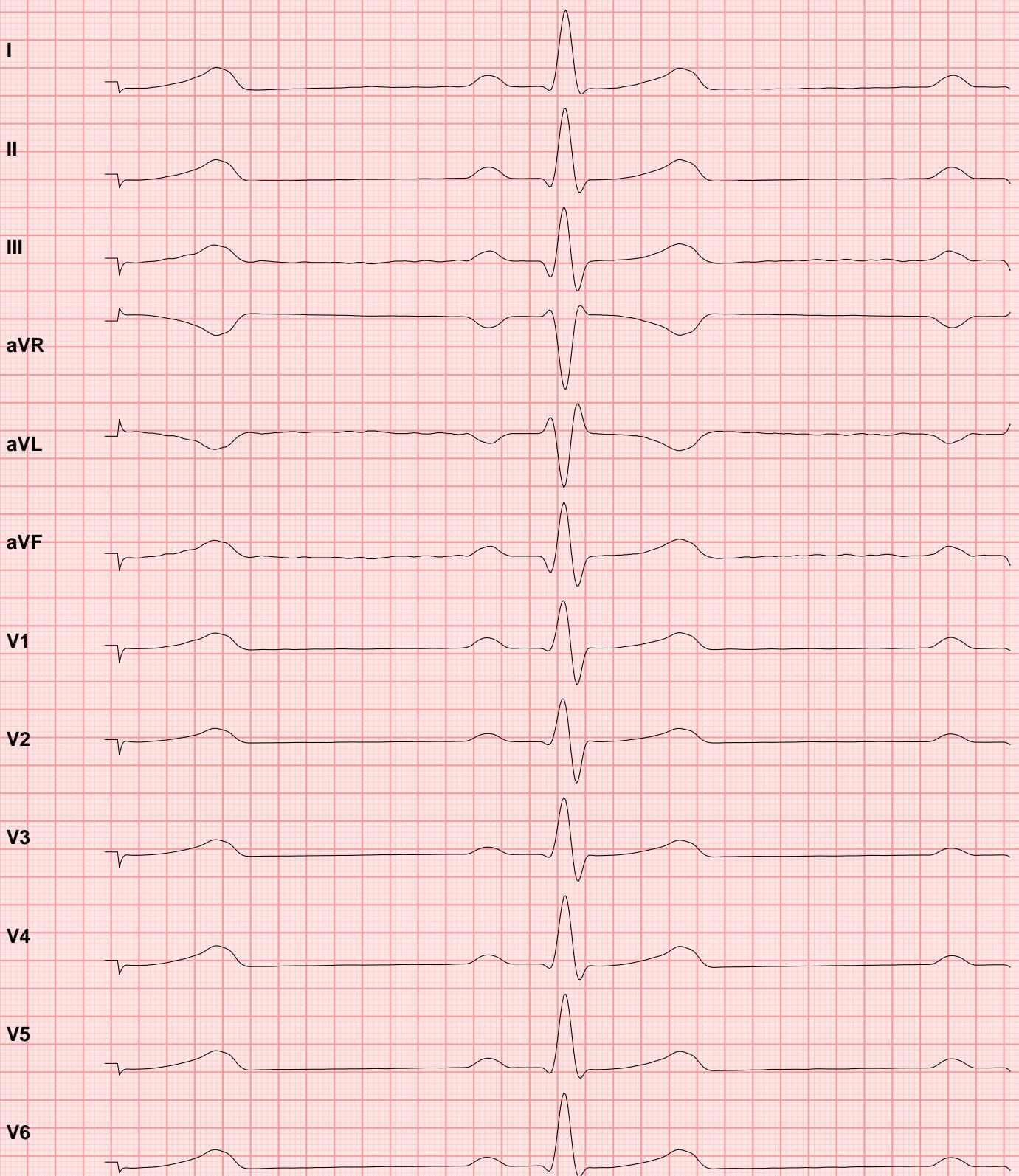

#### ◆ CONCLUSION ◆

- |                    |                     |
|--------------------|---------------------|
| 1. Sinus Rhythm    | 4. PAC Trigeminy    |
| 2. PAC (Premature) | 5. Supraventricular |
| 3. Couplet of PAC  | 6. Normal ECG       |

Doctor Name: asdf

Doctor Sign: