

Patient Details

| | | | | | |
|-------|------------|-------|----------|---------|------|
| Name: | Divayns | Age: | 12 | Gender: | Male |
| Date: | 2025-11-04 | Time: | 18:02:28 | | |

Report Overview

| | |
|---------------------|--------|
| Maximum Heart Rate: | 0 bpm |
| Minimum Heart Rate: | 0 bpm |
| Average Heart Rate: | 60 bpm |

OBSERVATION

| Interval Names | Observed Values | Standard Range |
|----------------|-----------------|-----------------|
| Heart Rate | 60 bpm | 60-100 |
| PR Interval | 160 ms | 120 ms - 200 ms |
| QRS Complex | 85 ms | 70 ms - 120 ms |
| QT Interval | 360 ms | 300 ms - 450 ms |
| QTC Interval | 380 ms | 300 ms - 450 ms |
| QRS Axis | --° | Normal |
| ST Interval | 0 ms | 80 ms - 120 ms |

ECG Report Conclusion

| S.No. | Conclusion |
|-------|-----------------------------|
| 1 | Normal heart rate |
| 2 | Normal PR interval |
| 3 | Normal QRS duration |
| 4 | Good heart rate variability |
| 5 | --- |
| 6 | --- |
| 7 | --- |
| 8 | --- |

Name: Divayns

Age: 12

Gender: Male

HR : 60 bpm

PR : 160 ms

QRS : 85 ms

RR : 1000 ms

QT : 360 ms

QTc : 380 ms

P/QRS/T : 12/37/34

RV5/SV1 : 1.260/0.786

RV5+SV1 : 2.046

QTCF : 0.049

ST : 0 ms



Date: 2025-11-04
Time: 18:02:28



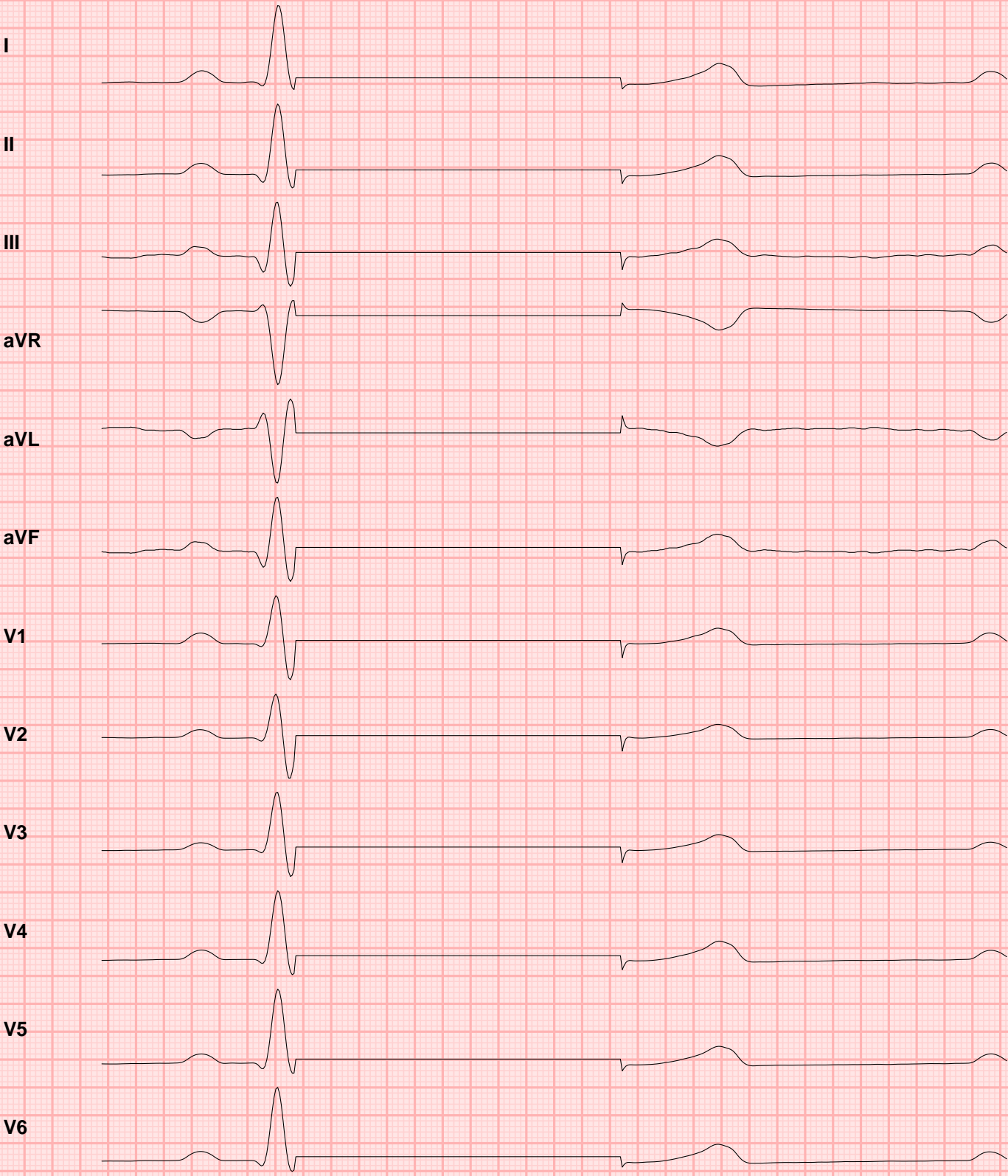

Doctor Name: Divyash
Doctor Sign:

◆ CONCLUSION ◆

1. Normal heart rate

2. Normal PR interval

3. Normal QRS duration

4. Good heart rate variability

5. ---

6. ---

7. ---

8. ---