

Patient Details

|       |            |       |          |         |      |
|-------|------------|-------|----------|---------|------|
| Name: | deck       | Age:  | 12       | Gender: | Male |
| Date: | 2025-10-14 | Time: | 13:25:45 |         |      |

Report Overview

|                     |        |
|---------------------|--------|
| Maximum Heart Rate: | 0 bpm  |
| Minimum Heart Rate: | 0 bpm  |
| Average Heart Rate: | 60 bpm |

OBSERVATION

| Interval Names | Observed Values | Standard Range  |
|----------------|-----------------|-----------------|
| Heart Rate     | 60 bpm          | 60-100          |
| PR Interval    | 180 ms          | 120 ms - 200 ms |
| QRS Complex    | 65 ms           | 70 ms - 120 ms  |
| QT Interval    | 363 ms          | 300 ms - 450 ms |
| QTC Interval   | 383 ms          | 300 ms - 450 ms |
| QRS Axis       | --°             | Normal          |
| ST Interval    | -2 ms           | 80 ms - 120 ms  |

ECG Report Conclusion

| S.No. | Conclusion                  |
|-------|-----------------------------|
| 1     | Tachycardia detected        |
| 2     | Normal PR interval          |
| 3     | Wide QRS complex            |
| 4     | Good heart rate variability |
| 5     | ---                         |
| 6     | ---                         |
| 7     | ---                         |
| 8     | ---                         |

Name: deck  
Age: 12  
Gender: Male

HR : 60 bpm  
PR : 180 ms  
QRS: 65 ms  
RR : 1000 ms  
P/QRS/T = 12/37/34  
RV5/SV1 = 1.260/0.786

QT : 363 ms  
QTc: 383 ms  
ST : -2 ms  
RV5+SV1 = 0.512  
OTCF = 0.049

**DECK MOUNT**

Date: 2025-10-14  
Time: 13:25:45



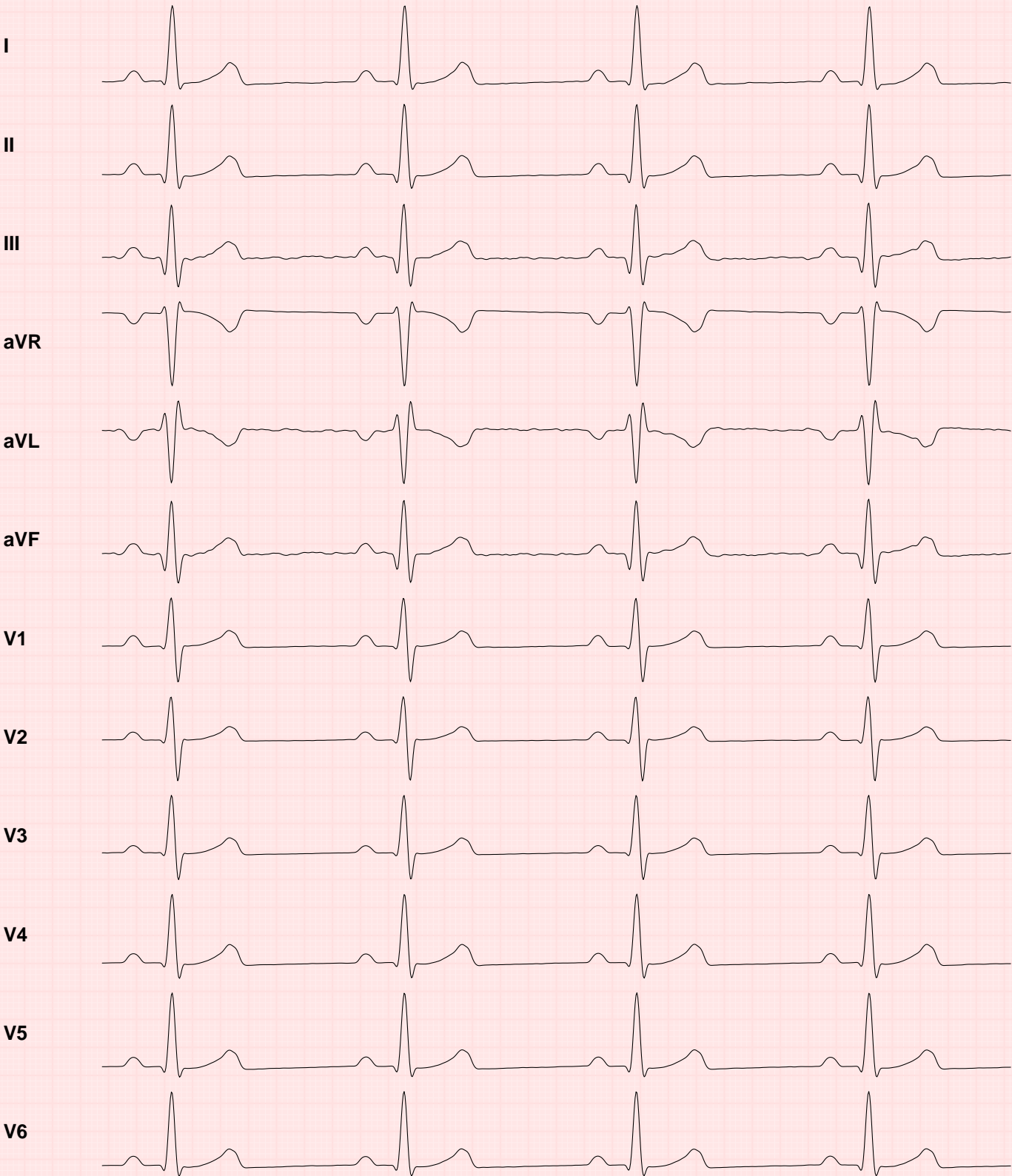

**◆ CONCLUSION ◆**

- |                         |                                |
|-------------------------|--------------------------------|
| 1. Tachycardia detected | 2. Normal PR interval          |
| 3. Wide QRS complex     | 4. Good heart rate variability |
| 5. ---                  | 6. ---                         |
| 7. ---                  | 8. ---                         |

Doctor Name: deck  
Doctor Sign: