

Compte-rendu d'examen

Patient(e) : nom du pat005
Date de naissance : --/------

Adressé(e) par Dr -----
Date d'examen : 20260318

Synthèse

T2

Thighs · Legs

Examen actuel : 18/03/2026 — Valeur agrégée sur l'ensemble du volume musculaire, représentative de l'état global du muscle.



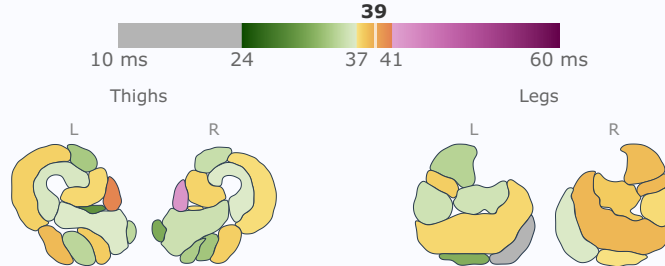

Évolution depuis l'examen précédent — La couleur indique la variation du biomarqueur par rapport à l'examen antérieur.



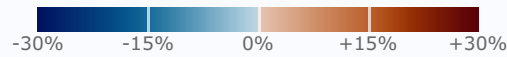

Thighs 08/09/2025 → 18/03/2026

VL: +0ms
VM: -1ms
SAR: +3ms
SM: -1ms
BF: -1ms
AM: -1ms
AB: -3ms

VI: +0ms
RF: +0ms
GRA: +3ms
ST: +0ms
BF_SH: -5ms
AL: -1ms



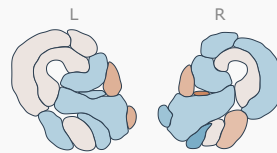

VL: -1ms
VM: -1ms
SAR: +2ms
BF: +1ms
AM: -1ms
AB: +1ms

VI: +0ms
RF: -1ms
GRA: -3ms
ST: +0ms
BF_SH: -9ms
AL: +9ms

Legs 08/09/2025 → 18/03/2026

TA: +0ms
PER: +0ms
POP: -2ms
GAS_MED: -6ms

ED: +1ms
DLPC: -2ms
SOL: -1ms
GAS_LAT: -3ms



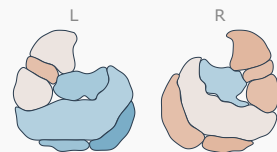

TA: +2ms
PER: +1ms
POP: -5ms
GAS_MED: +1ms

ED: +1ms
DLPC: -1ms
SOL: +0ms
GAS_LAT: +2ms

FF

Thighs · Legs

Examen actuel : 18/03/2026 — Valeur agrégée sur l'ensemble du volume musculaire, représentative de l'état global du muscle.



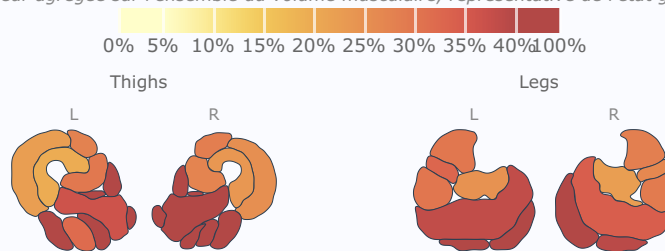

Évolution depuis l'examen précédent — La couleur indique la variation du biomarqueur par rapport à l'examen antérieur.



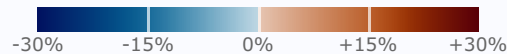

Thighs 08/09/2025 → 18/03/2026

VL: -1%
VM: +1%
SAR: +3%
SM: +1%
BF: +0%
AM: +0%
AB: +6%

VI: -1%
RF: +0%
GRA: +0%
ST: -3%
BF_SH: -2%
AL: +2%



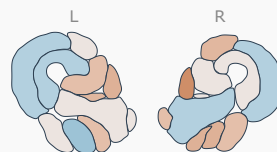

VL: -1%
VM: +0%
SAR: +8%
SM: +3%
BF: +1%
AM: -1%
AB: -10%

VI: +0%
RF: +2%
GRA: +1%
ST: +3%
BF_SH: +3%
AL: +0%

Legs 08/09/2025 → 18/03/2026

TA: +1%
PER: -2%
POP: +4%
GAS_MED: +1%

ED: +5%
DLPC: +0%
SOL: +2%
GAS_LAT: +5%



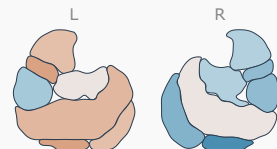

TA: -1%
PER: -4%
POP: +5%
GAS_MED: -5%

ED: -4%
DLPC: -1%
SOL: +0%
GAS_LAT: -10%

Repères anatomiques



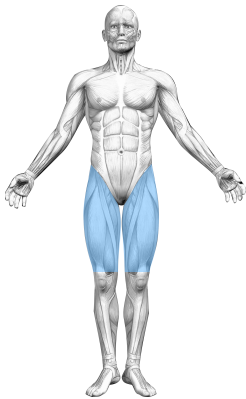

Région : membres inférieurs
Segments : cuisses

Muscles :

- | | |
|-----------------------|-------------------------|
| VL – Vastus Lateralis | VI – Vastus Intermedius |
| VM – Vastus Medialis | RF – Rectus Femoris |
| SAR – Sartorius | GRA – Gracilis |
| SM – Semimembranosus | ST – Semitendinosus |
| BF – Biceps Femoris | AM – Adductor Magnus |
| AL – Adductor Longus | |

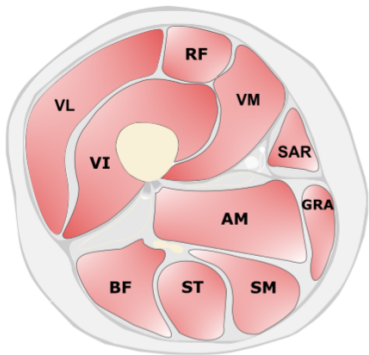

schéma d'une coupe de cuisses

zone anatomique concernée indiquée en bleu



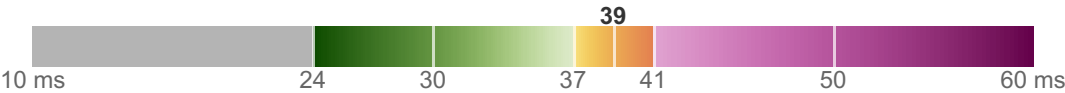

Les contours musculaires sont issus d'une segmentation automatique.



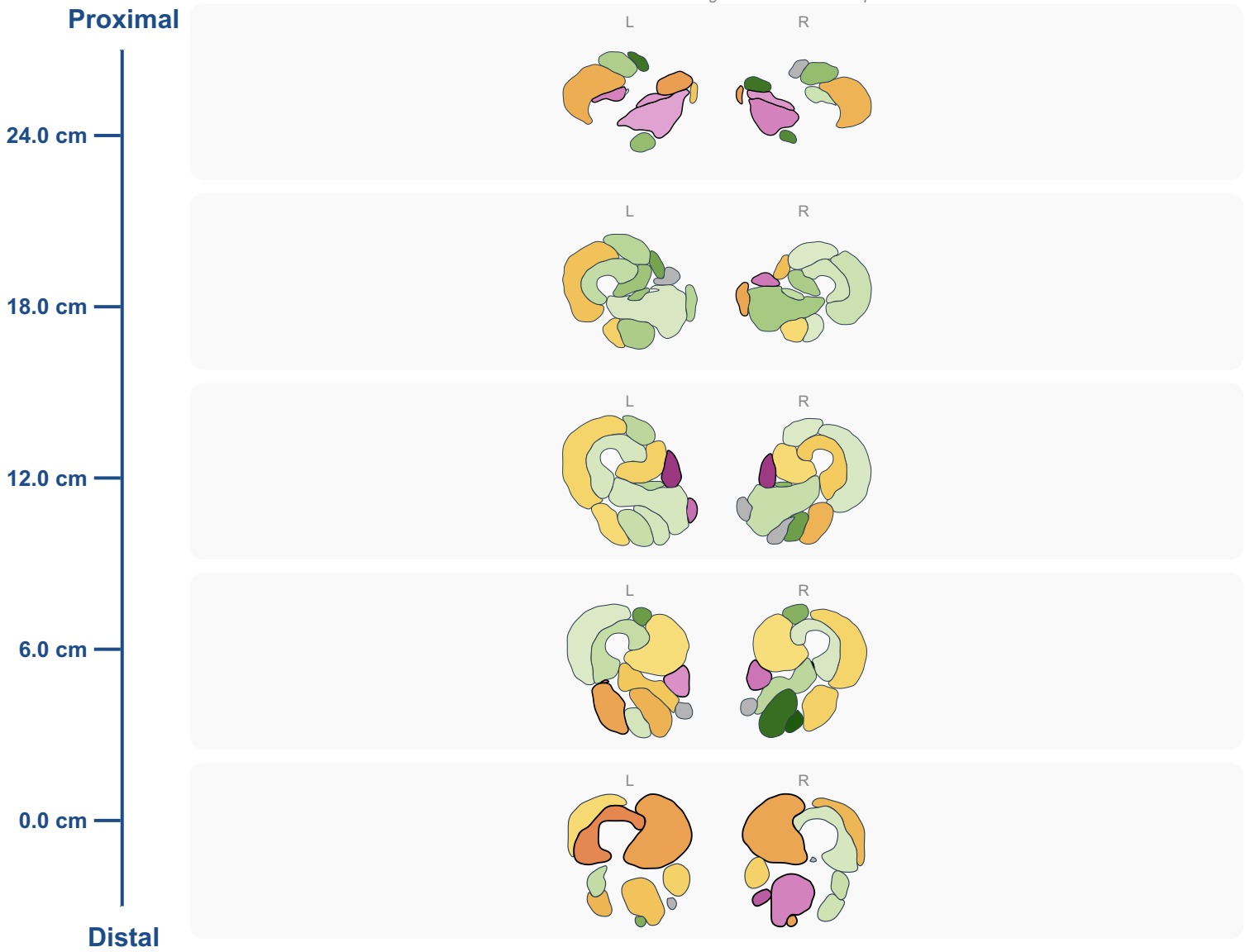

Commentaire : Augmentation modérée et significative des moyennes du T2 musculaire dans plusieurs territoires musculaires suggérant l'existence de processus inflammatoires/lésionnels actifs.

Commentaire généré automatiquement à partir des valeurs de T2 par muscle.

Repères anatomiques



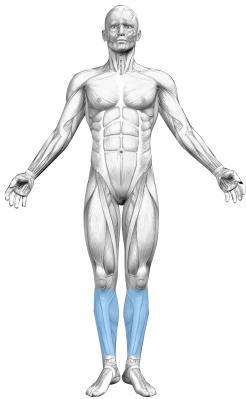

Région : membres inférieurs
Segments : jambes

Muscles :

TA – Tibialis Anterior

PER – Fibularis / Peroneus longus

POP – Popliteus

GM – Gastrocnemius Medialis

ED – Extensor Digitorum

DLPC – Deep Post. Compartment (TP + fléch. longs orteils/hallux)

SOL – Soleus

GL – Gastrocnemius Lateralis

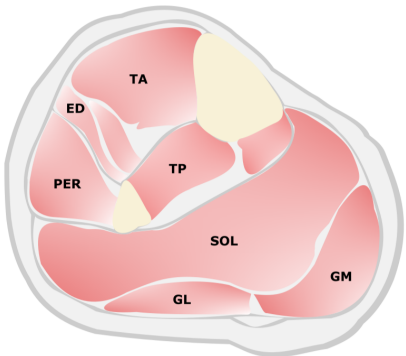

schéma d'une coupe de jambes

zone anatomique concernée indiquée en bleu



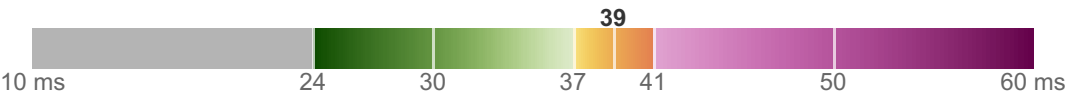

Les contours musculaires sont issus d'une segmentation automatique.



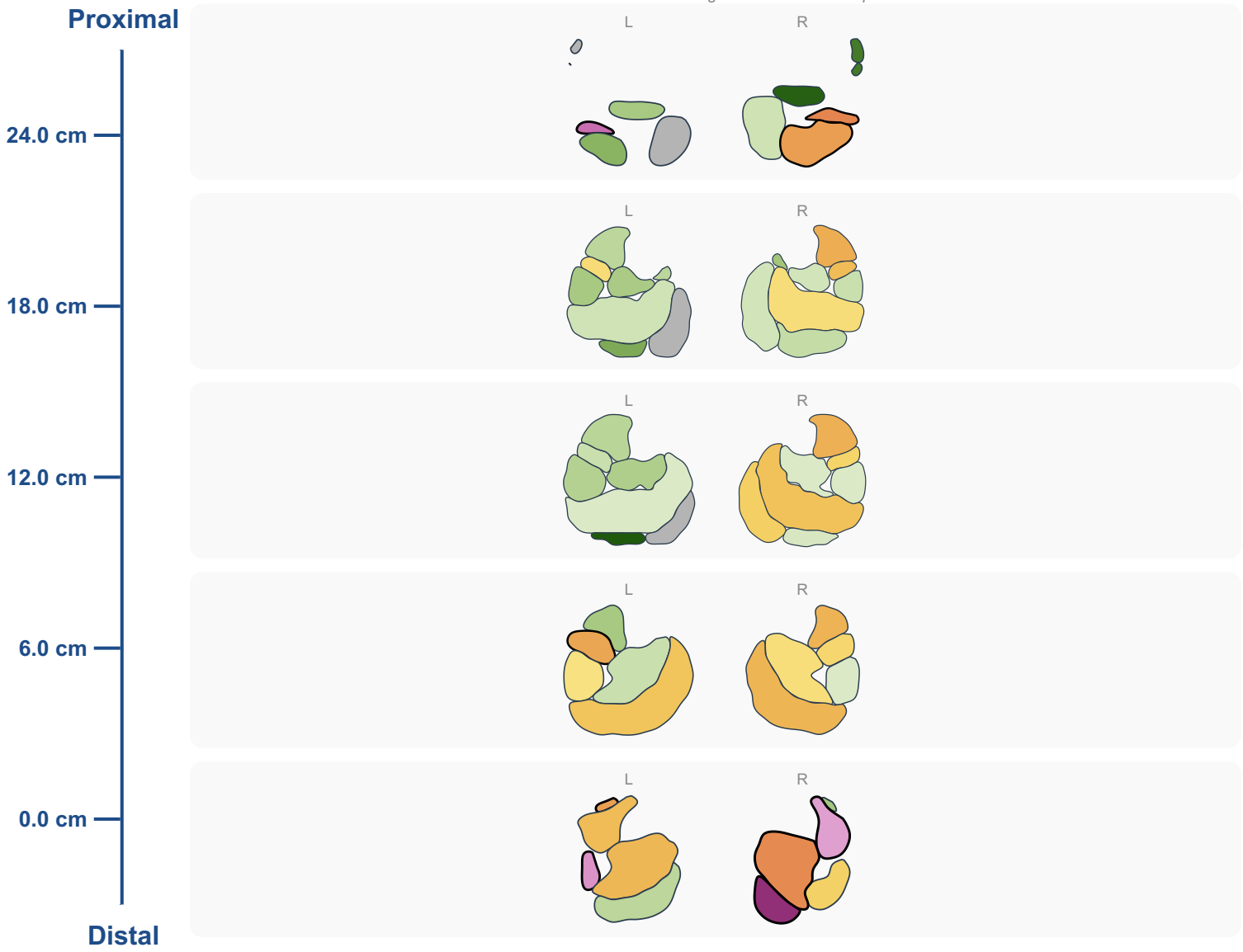

Commentaire : Valeurs des moyennes du T2 musculaire dans la norme.

Commentaire généré automatiquement à partir des valeurs de T2 par muscle.

Examen précédent — 08/09/2025



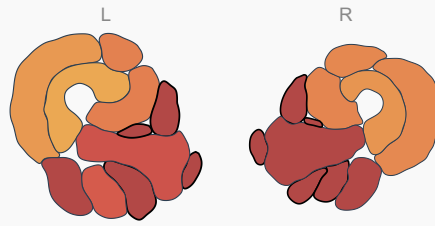

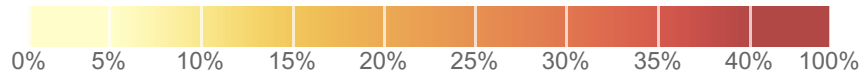

Les contours musculaires sont issus d'une segmentation automatique.

Proximal

24.0 cm



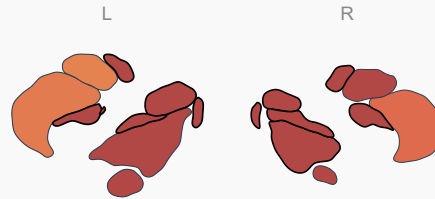

18.0 cm



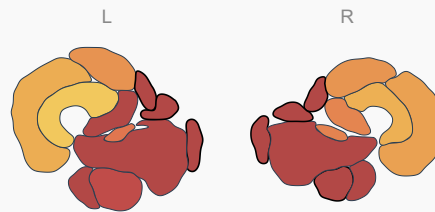

12.0 cm



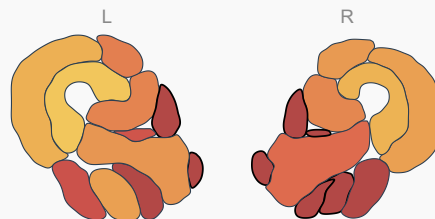

6.0 cm

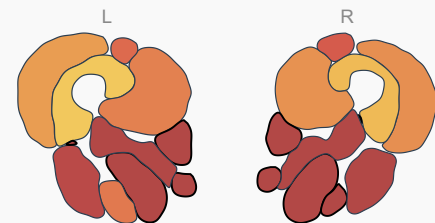

0.0 cm



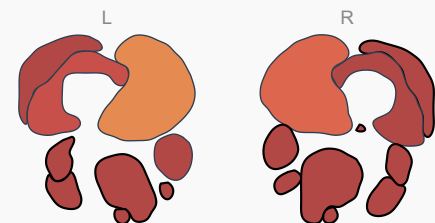

Distal

Examen précédent — 08/09/2025



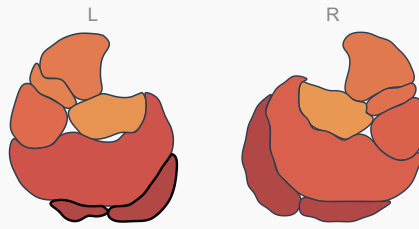

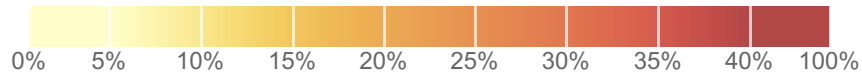

Les contours musculaires sont issus d'une segmentation automatique.

Proximal



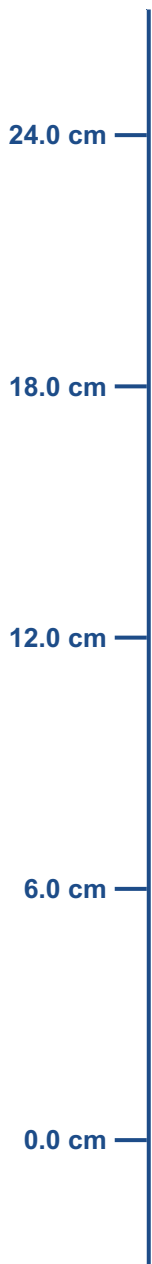

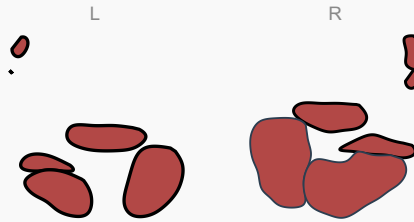

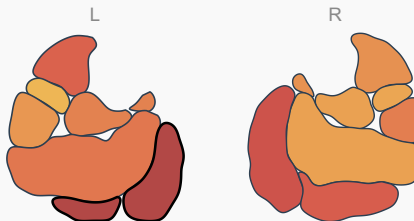

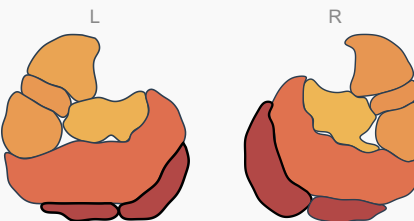

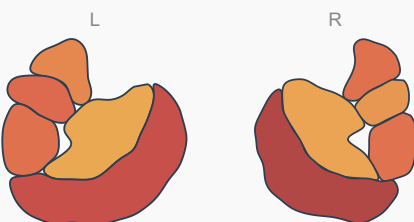

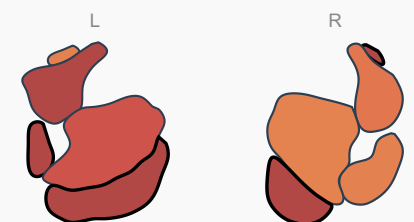

Distal