

Compte-rendu d'examen

Patient(e) : nom du pat006
Date de naissance : --/------

Adressé(e) par Dr -----
Date d'examen : 20221219

Synthèse

T2

Thighs

Examen actuel : 07/07/2025 — Valeur agrégée sur l'ensemble du volume musculaire, représentative de l'état global du muscle.



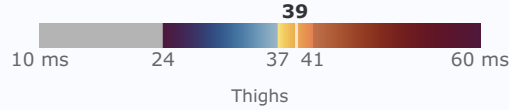

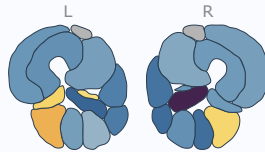

Évolution depuis l'examen précédent — La couleur indique la variation du biomarqueur par rapport à l'examen antérieur.



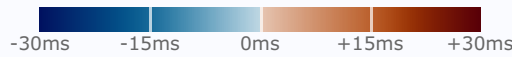

Thighs 19/12/2022 → 07/07/2025

VL: +1ms
VM: -2ms
SAR: -3ms
SM: -1ms
BF: +3ms
AM: +3ms
AB: -3ms

VI: -2ms
RF: -2ms
GRA: -2ms
ST: -1ms
BF_SH: +1ms
AL: -1ms



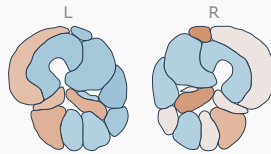

VL: +0ms
VM: -1ms
SAR: -1ms
SM: -1ms
BF: +2ms
AM: +6ms
AB: +0ms

VI: -1ms
RF: +7ms
GRA: +0ms
ST: +0ms
BF_SH: +0ms
AL: +0ms

FF

Thighs

Examen actuel : 07/07/2025 — Valeur agrégée sur l'ensemble du volume musculaire, représentative de l'état global du muscle.



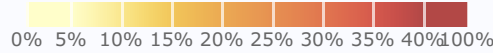

Thighs



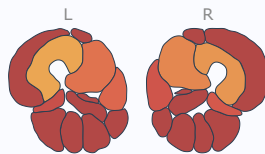

Évolution depuis l'examen précédent — La couleur indique la variation du biomarqueur par rapport à l'examen antérieur.



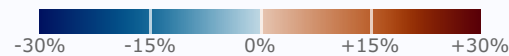

Thighs 19/12/2022 → 07/07/2025

VL: -3%
VM: +1%
SAR: +3%
SM: +4%
BF: +3%
AM: +0%
AB: +0%

VI: +0%
RF: +1%
GRA: +0%
ST: +4%
BF_SH: +3%
AL: +3%



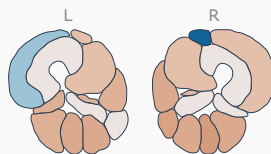

VL: +1%
VM: +1%
SAR: +4%
SM: +4%
BF: +4%
AM: +0%
AB: -6%

VI: +0%
RF: -16%
GRA: +5%
ST: +6%
BF_SH: +0%
AL: +2%

Repères anatomiques



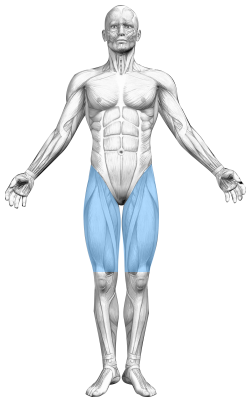

Région : membres inférieurs
Segments : cuisses

Muscles :

- VL** – Vastus Lateralis

VM – Vastus Medialis

SAR – Sartorius

SM – Semimembranosus

BF – Biceps Femoris

AL – Adductor Longus
- VI** – Vastus Intermedius

RF – Rectus Femoris

GRA – Gracilis

ST – Semitendinosus

AM – Adductor Magnus

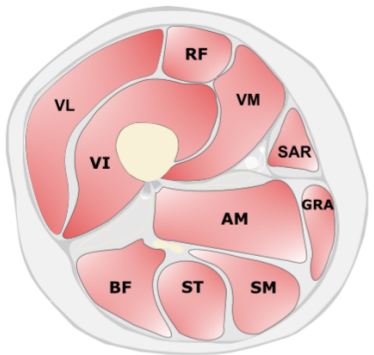

schéma d'une coupe de cuisses

zone anatomique concernée indiquée en bleu

Examen précédent — 19/12/2022

Gauche (L)

VL: 33.5

VM: 37.0

SAR: 35.7

SM: 38.0

BF: 36.1

AL: 37.9

VI: 36.1

RF: 19.7

GRA: 34.9

ST: 35.8

AM: 28.5



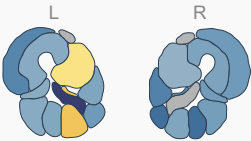

Droite (R)

VL: 34.9

VM: 36.5

SAR: 33.3

SM: 35.6

BF: 35.1

AL: 34.3

VI: 35.5

RF: 13.4

GRA: 32.0

ST: 32.0

AM: 19.7



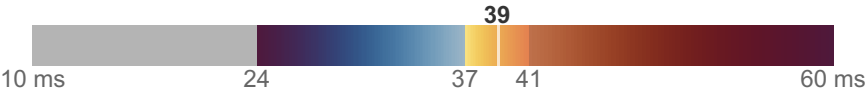

Les contours musculaires sont issus d'une segmentation automatique.

Proximal

Gauche (L)

VL: 30.8

VM: 37.6

SAR: 30.5

SM: --

BF: 37.7

AL: 37.9

VI: 33.2

RF: 28.0

GRA: 33.2

ST: 35.6

AM: 24.6



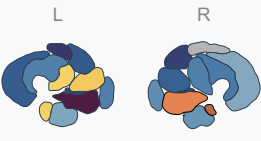

Droite (R)

VL: 36.0

VM: 33.2

SAR: 28.7

SM: 50.5

BF: 41.9

AL: 31.1

VI: 32.8

RF: 22.3

GRA: 34.1

ST: 34.5

AM: 40.9

Gauche (L)

VL: 33.6

VM: 35.2

SAR: 32.2

SM: 22.8

BF: 37.3

AL: 34.5

VI: 34.0

RF: 11.9

GRA: 32.9

ST: 35.7

AM: 29.9



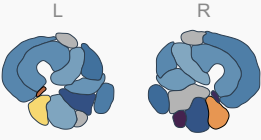

Droite (R)

VL: 33.1

VM: 35.8

SAR: 33.7

SM: 25.7

BF: 40.0

AL: 34.9

VI: 34.2

RF: 18.3

GRA: 31.7

ST: 30.2

AM: 17.0

Gauche (L)

VL: 37.2

VM: 34.5

SAR: 36.1

SM: 36.8

BF: 40.0

AL: 42.6

VI: 34.0

RF: 13.4

GRA: 33.4

ST: 35.5

AM: 32.1



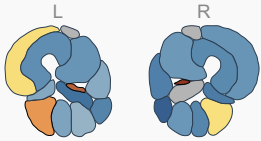

Droite (R)

VL: 34.5

VM: 34.8

SAR: 33.2

SM: 34.7

BF: 37.1

AL: 47.5

VI: 33.8

RF: 15.9

GRA: 31.0

ST: 33.6

AM: 17.1

Gauche (L)

VL: 36.9

VM: 33.5

SAR: 33.9

SM: 38.3

BF: 37.0

AL: --

VI: 33.5

RF: --

GRA: 32.2

ST: 32.7

AM: 32.0



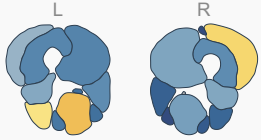

Droite (R)

VL: 37.4

VM: 35.6

SAR: 31.2

SM: 35.3

BF: 31.5

AL: --

VI: 34.0

RF: 29.5

GRA: 29.6

ST: 30.7

AM: 20.5

Gauche (L)

VL: 37.6

VM: 38.2

SAR: 32.4

SM: 35.5

BF: 29.0

AL: --

VI: 38.0

RF: --

GRA: 26.5

ST: --

AM: --



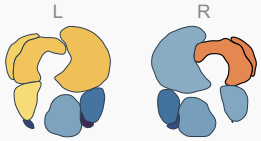

Droite (R)

VL: 40.9

VM: 36.2

SAR: 32.2

SM: 35.2

BF: 19.0

AL: --

VI: 40.7

RF: --

GRA: 29.8

ST: --

AM: --

Distal

Commentaire : Valeurs des moyennes du T2 musculaire dans la norme.

Commentaire généré automatiquement à partir des valeurs de T2 par muscle.

Repères anatomiques



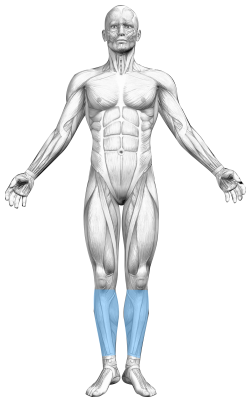

Région : membres inférieurs
Segments : jambes

Muscles :

TA – Tibialis Anterior
PER – Fibularis / Peroneus longus
POP – Popliteus
GM – Gastrocnemius Medialis

ED – Extensor Digitorum
DLPC – Deep Post. Compartment (TP + fléch. longs orteils/hallux)
SOL – Soleus
GL – Gastrocnemius Lateralis

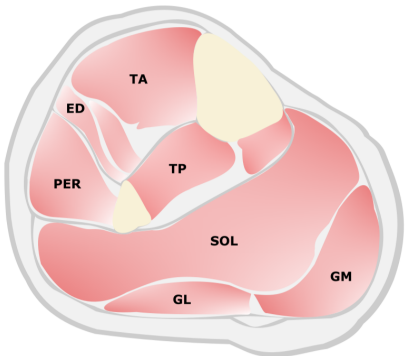

schéma d'une coupe de jambes

zone anatomique concernée indiquée en bleu

Premier examen enregistré — aucun antécédent disponible pour cette séquence.



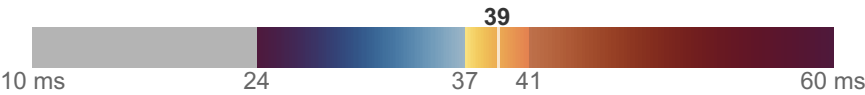

Les contours musculaires sont issus d'une segmentation automatique.



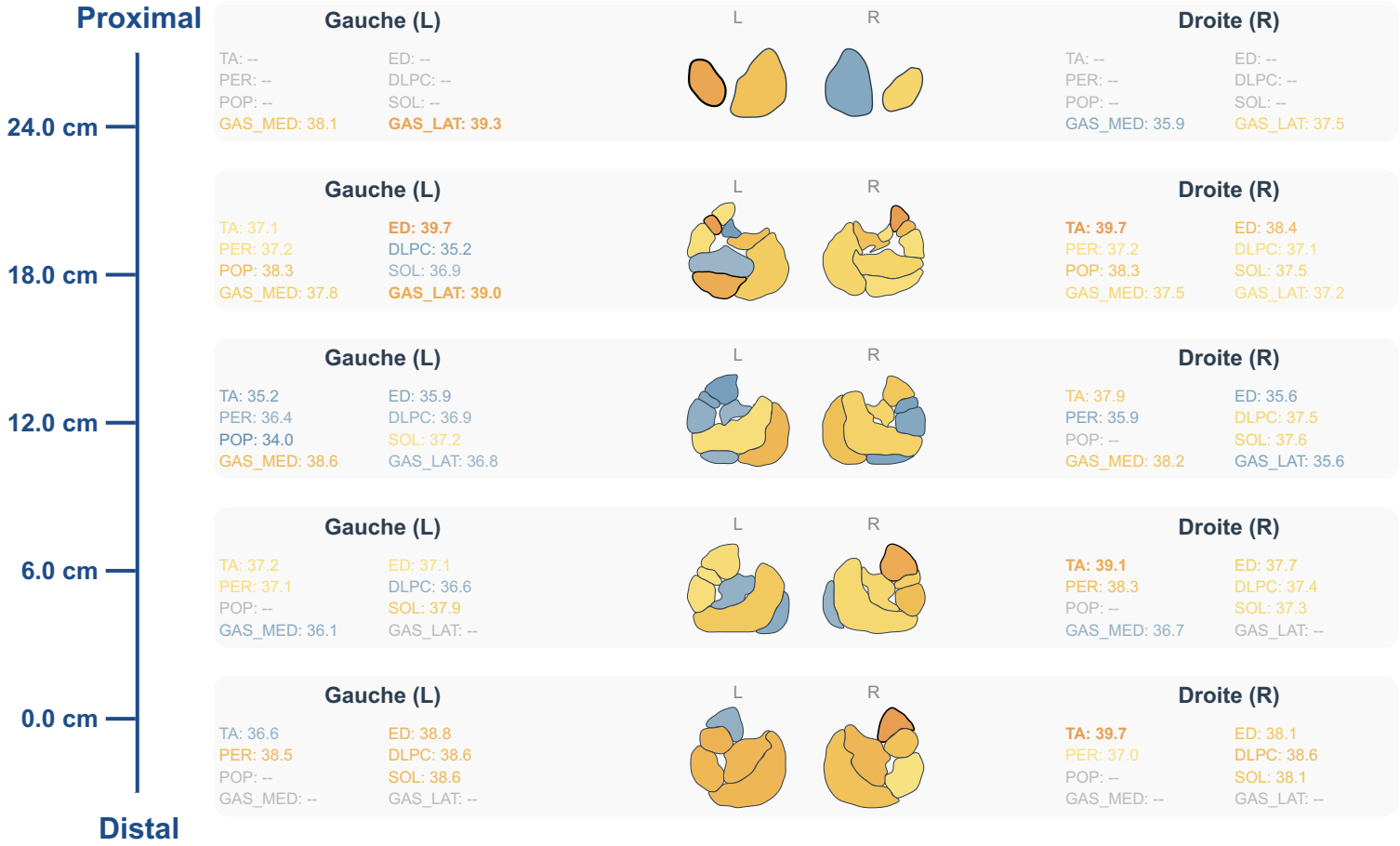

Commentaire : Valeurs des moyennes du T2 musculaire dans la norme.

Commentaire généré automatiquement à partir des valeurs de T2 par muscle.

Examen précédent — 19/12/2022

Gauche (L)

VL: 66.6%
 VM: 29.7%
 SAR: 29.5%
 SM: 42.6%
 BF: 70.7%
 AM: 92.0%
 AB: 94.4%

VI: 20.8%
 RF: 90.9%
 GRA: 41.8%
 ST: 40.3%
 BF_SH: 34.7%
 AL: 57.3%



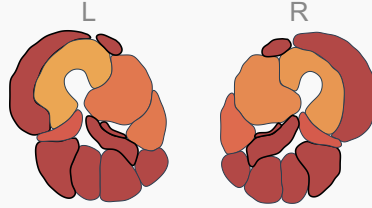

Droite (R)

VL: 42.7%
 VM: 26.4%
 SAR: 32.0%
 SM: 44.6%
 BF: 62.2%
 AM: 93.7%
 AB: 87.4%

VI: 23.8%
 RF: 93.0%
 GRA: 44.4%
 ST: 46.3%
 BF_SH: 35.0%
 AL: 53.3%



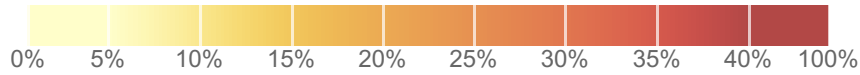

Les contours musculaires sont issus d'une segmentation automatique.

Proximal

Gauche (L)

VL: 41.1%
 VM: 39.7%
 SAR: 39.2%
 SM: --
 BF: 92.7%
 AM: 94.2%
 AB: 94.8%

VI: 19.5%
 RF: 83.6%
 GRA: 47.6%
 ST: 45.2%
 BF_SH: --
 AL: 68.0%



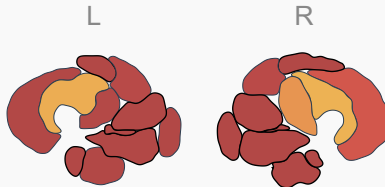

Droite (R)

VL: 35.6%
 VM: 24.3%
 SAR: 39.1%
 SM: 88.3%
 BF: 81.4%
 AM: 92.1%
 AB: 81.2%

VI: 18.5%
 RF: 69.3%
 GRA: 55.4%
 ST: 65.7%
 BF_SH: --
 AL: 60.5%

24.0 cm

Gauche (L)

VL: 81.4%
 VM: 27.9%
 SAR: 29.3%
 SM: 90.5%
 BF: 83.5%
 AM: 91.6%
 AB: --

VI: 17.9%
 RF: 97.0%
 GRA: 44.1%
 ST: 54.9%
 BF_SH: 80.2%
 AL: 55.8%



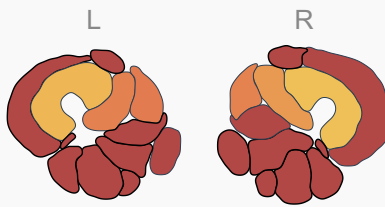

Droite (R)

VL: 49.6%
 VM: 23.2%
 SAR: 27.7%
 SM: 71.0%
 BF: 81.5%
 AM: 91.7%
 AB: --

VI: 16.1%
 RF: 85.8%
 GRA: 54.6%
 ST: 55.1%
 BF_SH: 80.5%
 AL: 46.7%

18.0 cm

Gauche (L)

VL: 74.9%
 VM: 30.3%
 SAR: 36.6%
 SM: 50.1%
 BF: 73.0%
 AM: 89.4%
 AB: --

VI: 19.6%
 RF: 95.4%
 GRA: 36.8%
 ST: 31.9%
 BF_SH: 48.6%
 AL: 29.7%



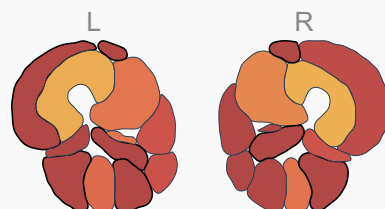

Droite (R)

VL: 38.7%
 VM: 26.7%
 SAR: 40.4%
 SM: 46.8%
 BF: 57.0%
 AM: 95.0%
 AB: --

VI: 18.9%
 RF: 93.5%
 GRA: 42.8%
 ST: 30.4%
 BF_SH: 36.3%
 AL: 45.5%

12.0 cm

Gauche (L)

VL: 56.9%
 VM: 32.3%
 SAR: 28.8%
 SM: 43.5%
 BF: 55.5%
 AM: 71.9%
 AB: --

VI: 21.4%
 RF: --
 GRA: 26.4%
 ST: 36.7%
 BF_SH: 31.9%
 AL: --



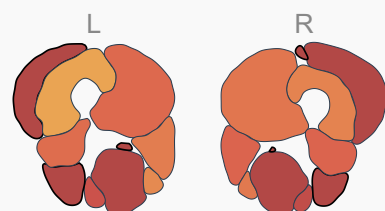

Droite (R)

VL: 40.6%
 VM: 30.1%
 SAR: 33.4%
 SM: 49.7%
 BF: 55.7%
 AM: 79.8%
 AB: --

VI: 27.6%
 RF: 64.8%
 GRA: 29.6%
 ST: 38.2%
 BF_SH: 33.4%
 AL: --

6.0 cm

Gauche (L)

VL: 58.5%
 VM: 27.9%
 SAR: 29.2%
 SM: 39.3%
 BF: 64.5%
 AM: --
 AB: --

VI: 30.7%
 RF: --
 GRA: 51.1%
 ST: --
 BF_SH: 31.1%
 AL: --



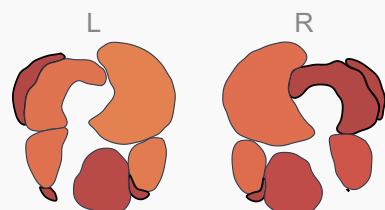

Droite (R)

VL: 74.3%
 VM: 31.3%
 SAR: 31.7%
 SM: 38.3%
 BF: 54.9%
 AM: --
 AB: --

VI: 53.3%
 RF: --
 GRA: 51.2%
 ST: --
 BF_SH: 36.0%
 AL: --

0.0 cm

Distal

Evolution FF - Jambes

Premier examen enregistré — aucun antécédent disponible pour cette séquence.



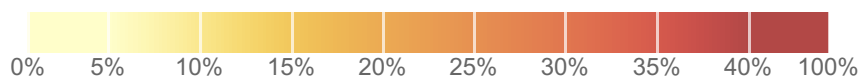

Les contours musculaires sont issus d'une segmentation automatique.



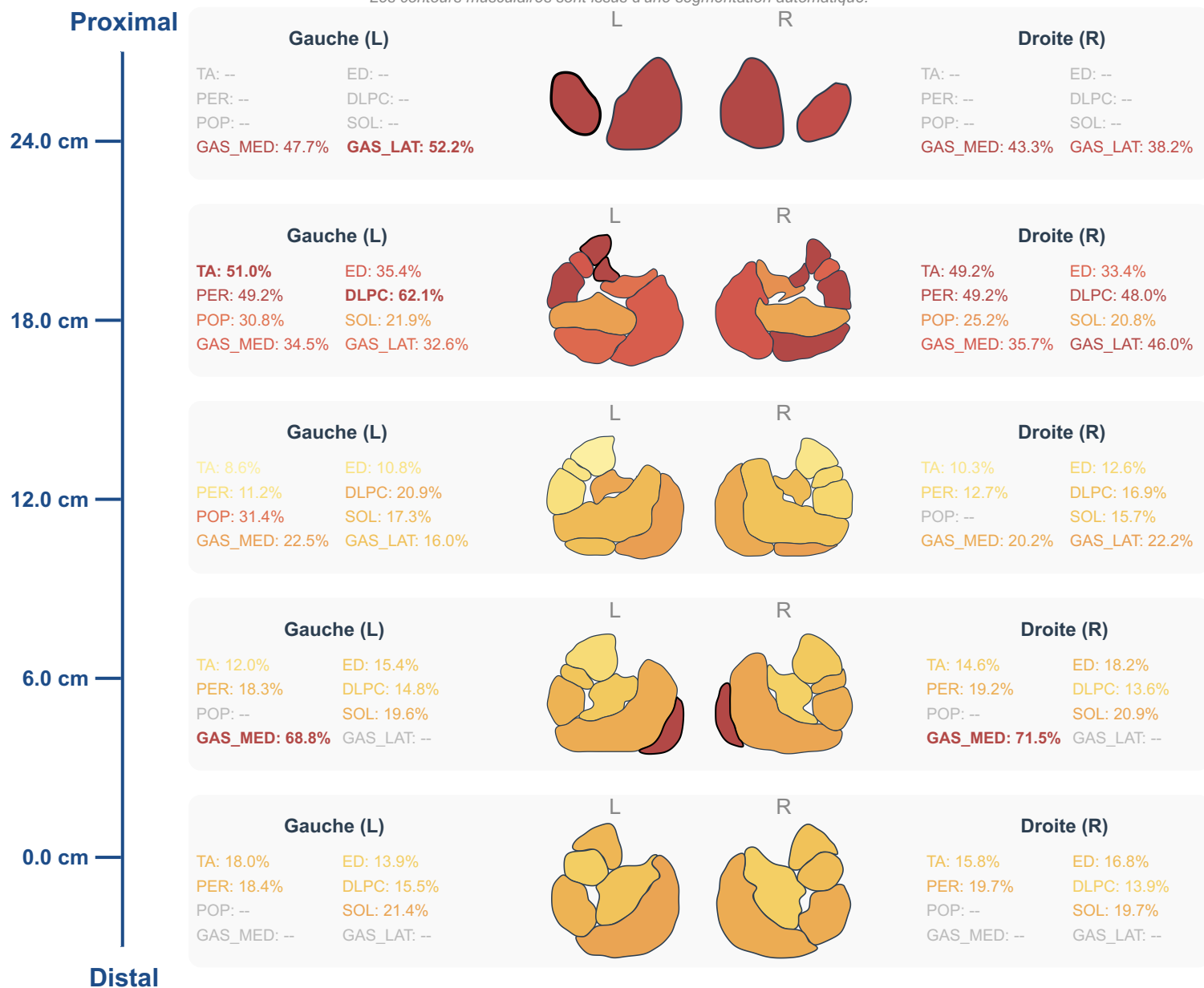

JM. BOISSERIE
S. JOUAN M. DUVENTRU

Dr I. ACKERMANN-BONAN Dr Y. FROMES