

Compte-rendu d'examen

Patient(e) : nom du pat003
Date de naissance : --/--/----

Adressé(e) par Dr -----
Date d'examen : 20260407

Synthèse

T2

Thighs · Legs

Examen actuel : 07/04/2026 — Valeur agrégée sur l'ensemble du volume musculaire, représentative de l'état global du muscle.



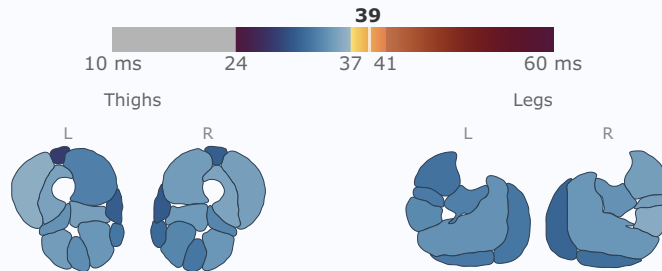

Évolution depuis l'examen précédent — La couleur indique la variation du biomarqueur par rapport à l'examen antérieur.



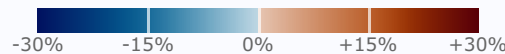

Thighs 29/05/2024 → 07/04/2026

VL: +1ms
VM: +0ms
SAR: -1ms
SM: +1ms
BF: +1ms
AM: +1ms
AB: +10ms

VI: +2ms
RF: -3ms
GRA: +2ms
ST: +0ms
BF_SH: +1ms
AL: +2ms



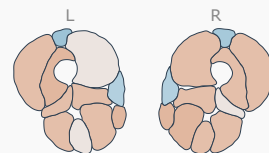

VL: +1ms
VM: +1ms
SAR: -1ms
SM: +2ms
BF: +1ms
AM: +1ms
AB: +7ms

VI: +1ms
RF: -2ms
GRA: +2ms
ST: +1ms
BF_SH: +0ms
AL: +2ms

Legs 29/05/2024 → 07/04/2026

TA: -1ms
PER: +0ms
POP: -2ms
GAS_MED: -1ms

ED: +0ms
DLPC: +0ms
SOL: +0ms
GAS_LAT: -1ms



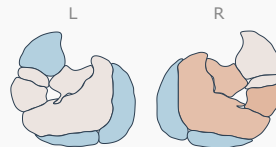

TA: +0ms
PER: +2ms
POP: -1ms
GAS_MED: -1ms

ED: +0ms
DLPC: +1ms
SOL: +1ms
GAS_LAT: -1ms

FF

Thighs · Legs

Examen actuel : 07/04/2026 — Valeur agrégée sur l'ensemble du volume musculaire, représentative de l'état global du muscle.



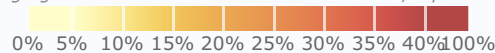

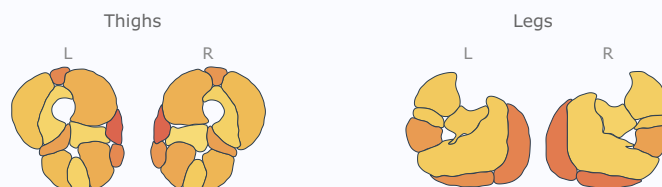

Évolution depuis l'examen précédent — La couleur indique la variation du biomarqueur par rapport à l'examen antérieur.



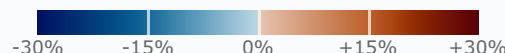

Thighs 29/05/2024 → 07/04/2026

VL: +1%
VM: +3%
SAR: +6%
SM: -2%
BF: +0%
AM: -1%
AB: +10%

VI: +0%
RF: +13%
GRA: -2%
ST: +0%
BF_SH: +1%
AL: -1%



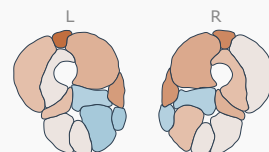

VL: +0%
VM: +4%
SAR: +7%
SM: +1%
BF: +0%
AM: -1%
AB: +7%

VI: +1%
RF: +9%
GRA: -1%
ST: +0%
BF_SH: +3%
AL: +0%

Legs 29/05/2024 → 07/04/2026

TA: +2%
PER: +2%
POP: +4%
GAS_MED: +2%

ED: +2%
DLPC: +2%
SOL: +2%
GAS_LAT: +1%



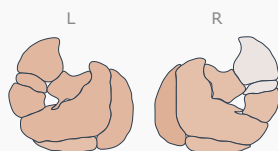

TA: +0%
PER: +1%
POP: +3%
GAS_MED: +3%

ED: +0%
DLPC: +1%
SOL: +1%
GAS_LAT: +1%

Repères anatomiques



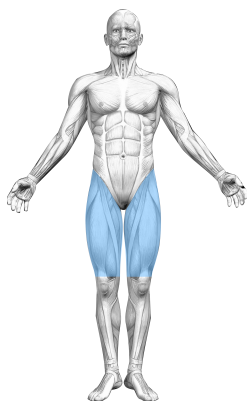

Région : membres inférieurs
Segments : cuisses

Muscles :

VL – Vastus Lateralis

VM – Vastus Medialis

SAR – Sartorius

SM – Semimembranosus

BF – Biceps Femoris

AL – Adductor Longus

VI – Vastus Intermedius

RF – Rectus Femoris

GRA – Gracilis

ST – Semitendinosus

AM – Adductor Magnus

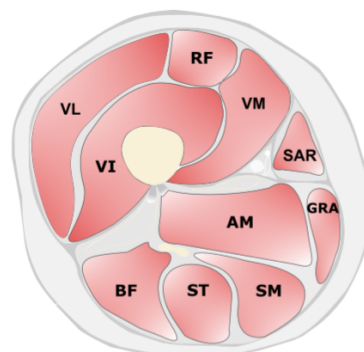

schéma d'une coupe de cuisses

zone anatomique concernée indiquée en bleu



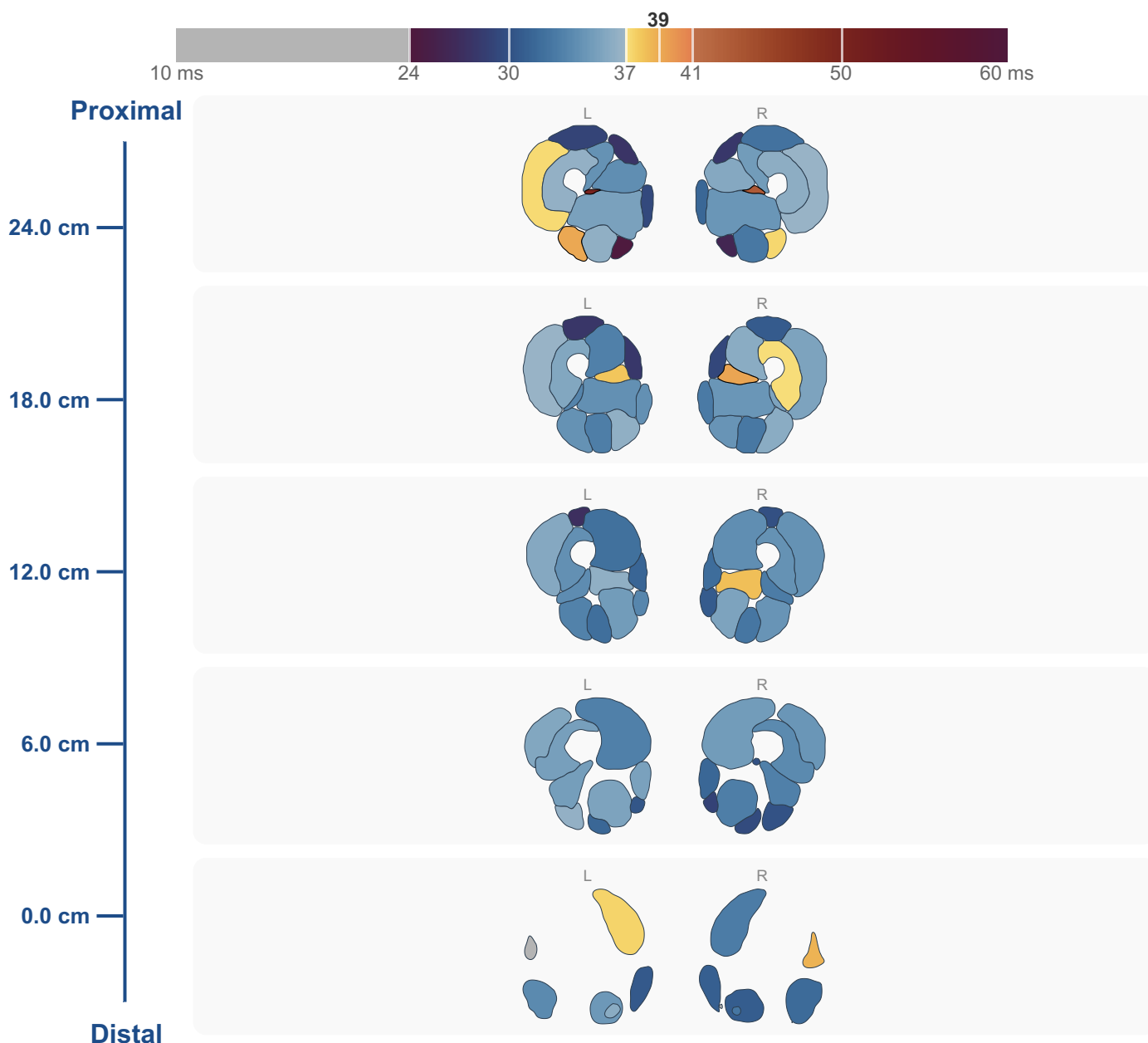

Commentaire : Augmentation modérée et significative des moyennes du T2 musculaire dans plusieurs territoires musculaires suggérant l'existence de processus inflammatoires/lésionnels actifs.

Repères anatomiques



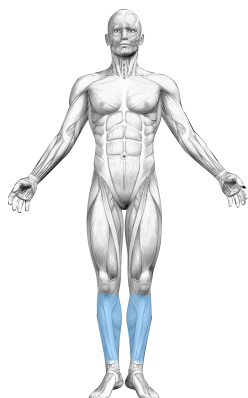

Région : membres inférieurs
Segments : jambes

Muscles :

TA – Tibialis Anterior

PER – Fibularis / Peroneus longus

POP – Popliteus

GM – Gastrocnemius Medialis

ED – Extensor Digitorum

DLPC – Deep Post. Compartment (TP + fléch. longs orteils/hallux)

SOL – Soleus

GL – Gastrocnemius Lateralis

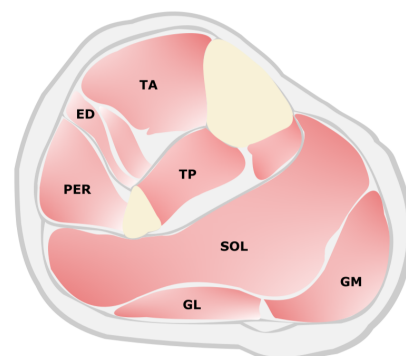

schéma d'une coupe de jambes

zone anatomique concernée indiquée en bleu



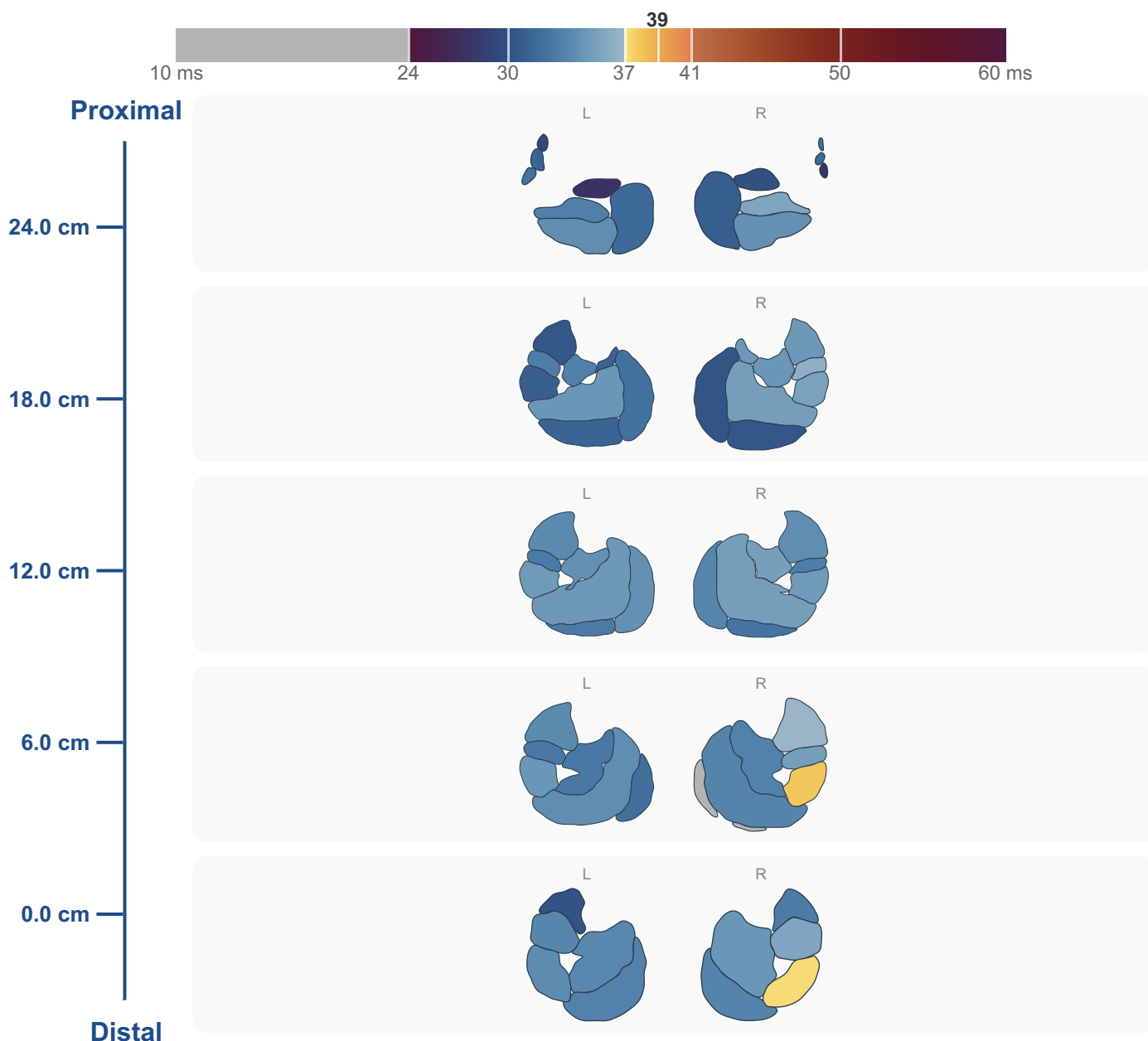

Commentaire : Valeurs des moyennes du T2 musculaire dans la norme.

Evolution FF - Cuisses

Examen précédent — 29/05/2024



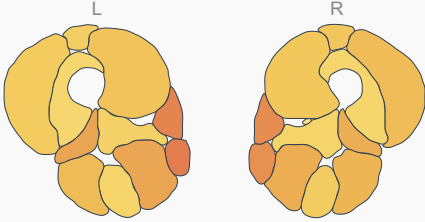

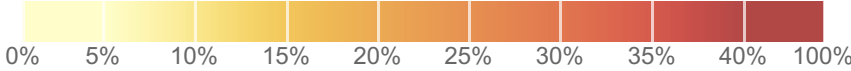

Proximal

24.0 cm

18.0 cm

12.0 cm

6.0 cm

0.0 cm

Distal



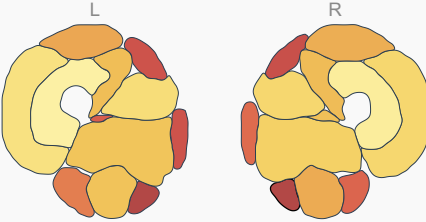

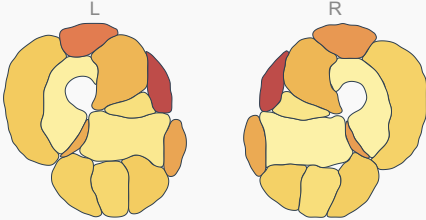

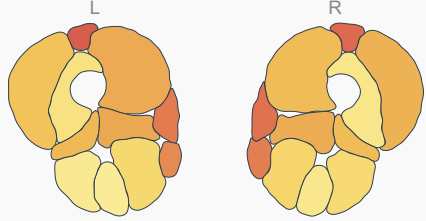

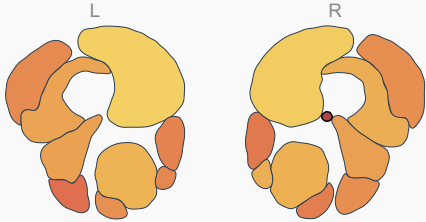

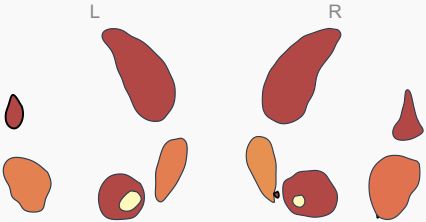

Examen précédent — 29/05/2024



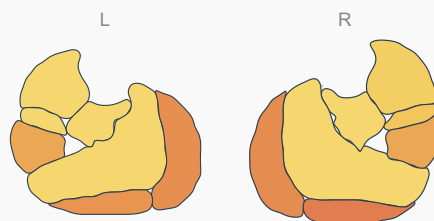

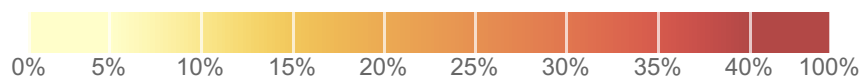

Proximal



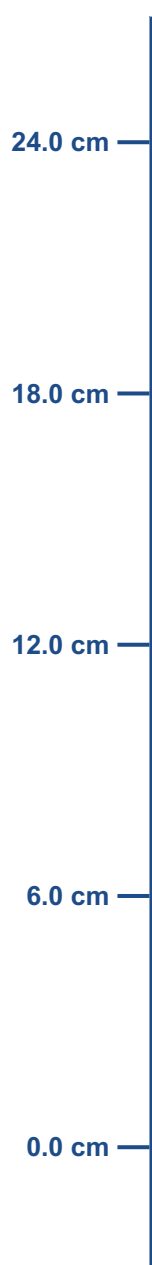

Distal