

Compte-rendu d'examen

Patient(e) : nom du pat006
Date de naissance : --/------

Adressé(e) par Dr -----
Date d'examen : 20221219

Synthèse

T2

Thighs

Examen actuel : 07/07/2025 — Valeur agrégée sur l'ensemble du volume musculaire, représentative de l'état global du muscle.



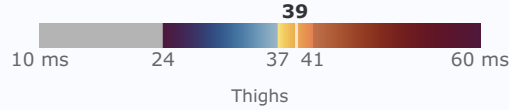

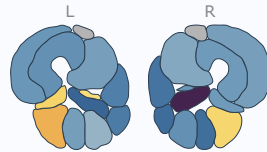

Évolution depuis l'examen précédent — La couleur indique la variation du biomarqueur par rapport à l'examen antérieur.



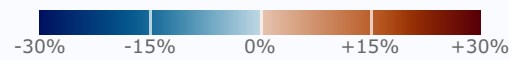

Thighs 19/12/2022 → 07/07/2025



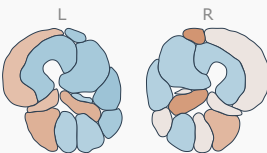

VL: +1ms
VM: -2ms
SAR: -3ms
SM: -1ms
BF: +3ms
AM: +3ms
AB: -3ms

VI: -2ms
RF: -2ms
GRA: -2ms
ST: -1ms
BF_SH: +1ms
AL: -1ms

VL: +0ms
VM: -1ms
SAR: -1ms
SM: -1ms
BF: +2ms
AM: +6ms
AB: +0ms

VI: -1ms
RF: +7ms
GRA: +0ms
ST: +0ms
BF_SH: +0ms
AL: +0ms

FF

Thighs

Examen actuel : 07/07/2025 — Valeur agrégée sur l'ensemble du volume musculaire, représentative de l'état global du muscle.



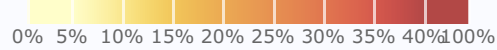

Thighs



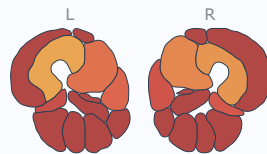

Évolution depuis l'examen précédent — La couleur indique la variation du biomarqueur par rapport à l'examen antérieur.



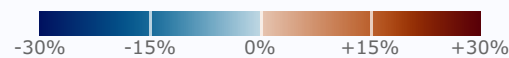

Thighs 19/12/2022 → 07/07/2025



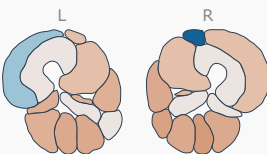

VL: -3%
VM: +1%
SAR: +3%
SM: +4%
BF: +3%
AM: +0%
AB: +0%

VI: +0%
RF: +1%
GRA: +0%
ST: +4%
BF_SH: +3%
AL: +3%

VL: +1%
VM: +1%
SAR: +4%
SM: +4%
BF: +4%
AM: +0%
AB: -6%

VI: +0%
RF: -16%
GRA: +5%
ST: +6%
BF_SH: +0%
AL: +2%

Repères anatomiques



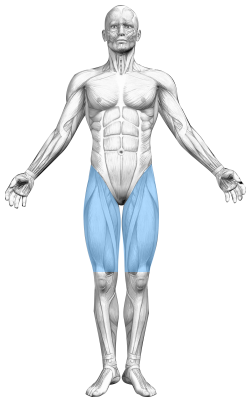

Région : membres inférieurs
Segments : cuisses

Muscles :

- VL** – Vastus Lateralis

VM – Vastus Medialis

SAR – Sartorius

SM – Semimembranosus

BF – Biceps Femoris

AL – Adductor Longus
- VI** – Vastus Intermedius

RF – Rectus Femoris

GRA – Gracilis

ST – Semitendinosus

AM – Adductor Magnus

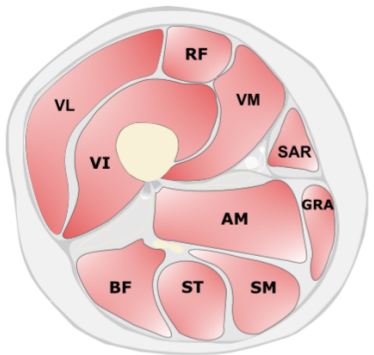

schéma d'une coupe de cuisses

zone anatomique concernée indiquée en bleu

Examen précédent — 19/12/2022

Gauche (L)

VL: 33.5	VI: 36.1
VM: 37.0	RF: 19.7
SAR: 35.7	GRA: 34.9
SM: 38.0	ST: 35.8
BF: 36.1	AM: 28.5
AL: 37.9	



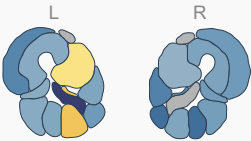

Droite (R)

VL: 34.9	VI: 35.5
VM: 36.5	RF: 13.4
SAR: 33.3	GRA: 32.0
SM: 35.6	ST: 32.0
BF: 35.1	AM: 19.7
AL: 34.3	

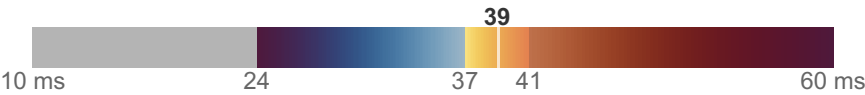

Les contours musculaires sont issus d'une segmentation automatique.

Proximal

Gauche (L)

VL: 30.8	VI: 33.2
VM: 37.6	RF: 28.0
SAR: 30.5	GRA: 33.2
SM: --	ST: 35.6
BF: 37.7	AM: 24.6
AL: 37.9	

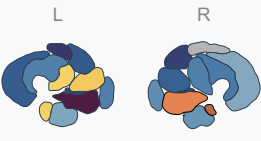

Droite (R)

VL: 36.0	VI: 32.8
VM: 33.2	RF: 22.3
SAR: 28.7	GRA: 34.1
SM: 50.5	ST: 34.5
BF: 41.9	AM: 40.9
AL: 31.1	

Gauche (L)

VL: 33.6	VI: 34.0
VM: 35.2	RF: 11.9
SAR: 32.2	GRA: 32.9
SM: 22.8	ST: 35.7
BF: 37.3	AM: 29.9
AL: 34.5	

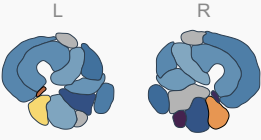

Droite (R)

VL: 33.1	VI: 34.2
VM: 35.8	RF: 18.3
SAR: 33.7	GRA: 31.7
SM: 25.7	ST: 30.2
BF: 40.0	AM: 17.0
AL: 34.9	

Gauche (L)

VL: 37.2	VI: 34.0
VM: 34.5	RF: 13.4
SAR: 36.1	GRA: 33.4
SM: 36.8	ST: 35.5
BF: 40.0	AM: 32.1
AL: 42.6	

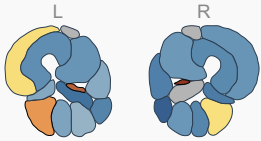

Droite (R)

VL: 34.5	VI: 33.8
VM: 34.8	RF: 15.9
SAR: 33.2	GRA: 31.0
SM: 34.7	ST: 33.6
BF: 37.1	AM: 17.1
AL: 47.5	

Gauche (L)

VL: 36.9	VI: 33.5
VM: 33.5	RF: --
SAR: 33.9	GRA: 32.2
SM: 38.3	ST: 32.7
BF: 37.0	AM: 32.0
AL: --	

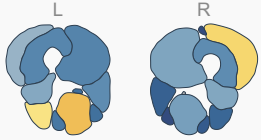

Droite (R)

VL: 37.4	VI: 34.0
VM: 35.6	RF: 29.5
SAR: 31.2	GRA: 29.6
SM: 35.3	ST: 30.7
BF: 31.5	AM: 20.5
AL: --	

Gauche (L)

VL: 37.6	VI: 38.0
VM: 38.2	RF: --
SAR: 32.4	GRA: 26.5
SM: 35.5	ST: --
BF: 29.0	AM: --
AL: --	



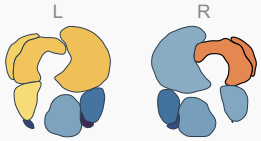

Droite (R)

VL: 40.9	VI: 40.7
VM: 36.2	RF: --
SAR: 32.2	GRA: 29.8
SM: 35.2	ST: --
BF: 19.0	AM: --
AL: --	

Distal

Commentaire : Valeurs des moyennes du T2 musculaire dans la norme.

Commentaire généré automatiquement à partir des valeurs de T2 par muscle.

Repères anatomiques



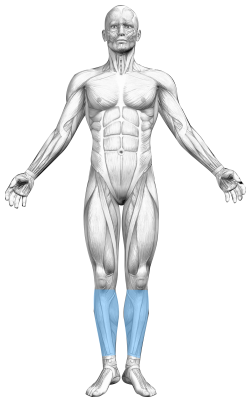

Région : membres inférieurs
Segments : jambes

Muscles :

TA – Tibialis Anterior
PER – Fibularis / Peroneus longus
POP – Popliteus
GM – Gastrocnemius Medialis

ED – Extensor Digitorum
DLPC – Deep Post. Compartment (TP + fléch. longs orteils/hallux)
SOL – Soleus
GL – Gastrocnemius Lateralis

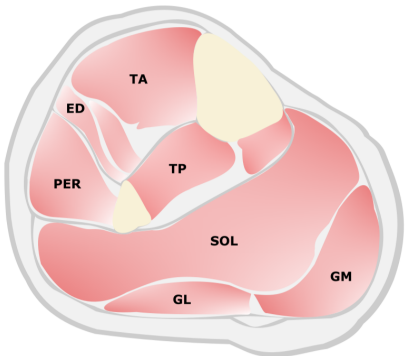

schéma d'une coupe de jambes

zone anatomique concernée indiquée en bleu

Premier examen enregistré — aucun antécédent disponible pour cette séquence.



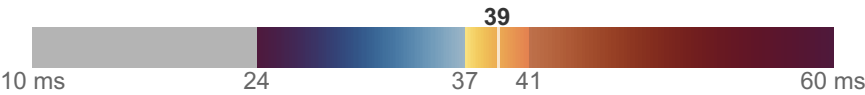

Les contours musculaires sont issus d'une segmentation automatique.



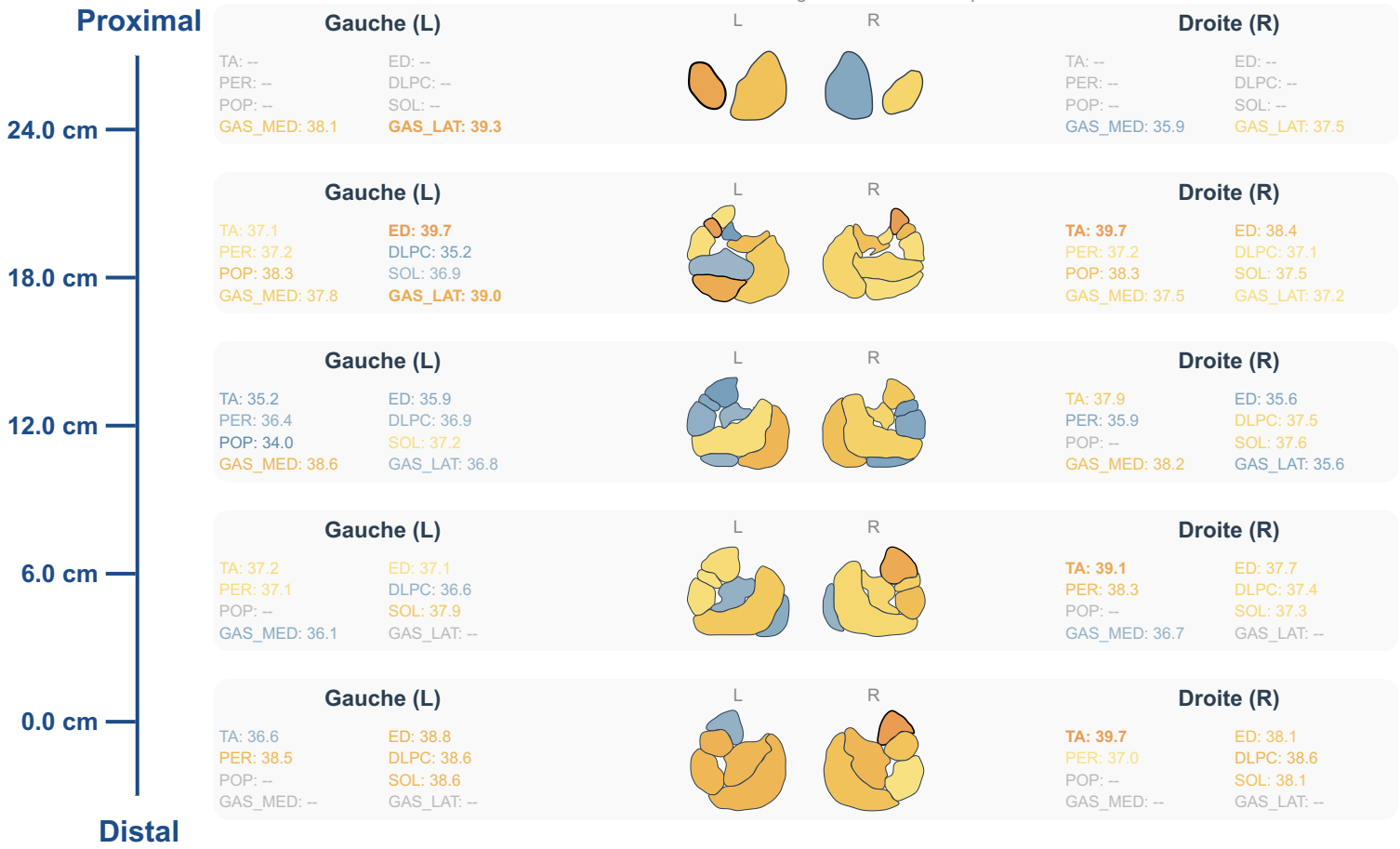

Commentaire : Valeurs des moyennes du T2 musculaire dans la norme.

Commentaire généré automatiquement à partir des valeurs de T2 par muscle.

Examen précédent — 19/12/2022

Gauche (L)

VL: 66.6%
 VM: 29.7%
 SAR: 29.5%
 SM: 42.6%
 BF: 70.7%
 AM: 92.0%
 AB: 94.4%

VI: 20.8%
 RF: 90.9%
 GRA: 41.8%
 ST: 40.3%
 BF_SH: 34.7%
 AL: 57.3%



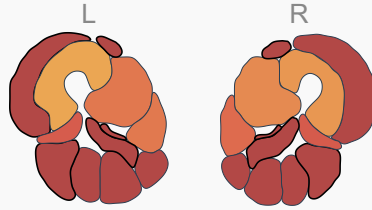

Droite (R)

VL: 42.7%
 VM: 26.4%
 SAR: 32.0%
 SM: 44.6%
 BF: 62.2%
 AM: 93.7%
 AB: 87.4%

VI: 23.8%
 RF: 93.0%
 GRA: 44.4%
 ST: 46.3%
 BF_SH: 35.0%
 AL: 53.3%



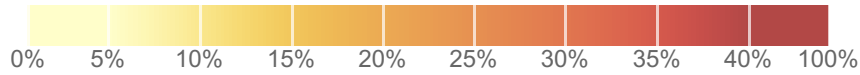

Les contours musculaires sont issus d'une segmentation automatique.

Proximal

Gauche (L)

VL: 41.1%
 VM: 39.7%
 SAR: 39.2%
 SM: --
 BF: 92.7%
 AM: 94.2%
 AB: 94.8%

VI: 19.5%
 RF: 83.6%
 GRA: 47.6%
 ST: 45.2%
 BF_SH: --
 AL: 68.0%



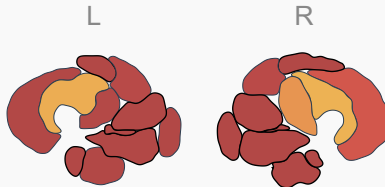

Droite (R)

VL: 35.6%
 VM: 24.3%
 SAR: 39.1%
 SM: 88.3%
 BF: 81.4%
 AM: 92.1%
 AB: 81.2%

VI: 18.5%
 RF: 69.3%
 GRA: 55.4%
 ST: 65.7%
 BF_SH: --
 AL: 60.5%

24.0 cm

Gauche (L)

VL: 81.4%
 VM: 27.9%
 SAR: 29.3%
 SM: 90.5%
 BF: 83.5%
 AM: 91.6%
 AB: --

VI: 17.9%
 RF: 97.0%
 GRA: 44.1%
 ST: 54.9%
 BF_SH: 80.2%
 AL: 55.8%



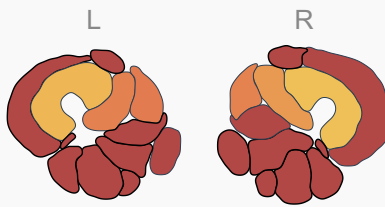

Droite (R)

VL: 49.6%
 VM: 23.2%
 SAR: 27.7%
 SM: 71.0%
 BF: 81.5%
 AM: 91.7%
 AB: --

VI: 16.1%
 RF: 85.8%
 GRA: 54.6%
 ST: 55.1%
 BF_SH: 80.5%
 AL: 46.7%

18.0 cm

Gauche (L)

VL: 74.9%
 VM: 30.3%
 SAR: 36.6%
 SM: 50.1%
 BF: 73.0%
 AM: 89.4%
 AB: --

VI: 19.6%
 RF: 95.4%
 GRA: 36.8%
 ST: 31.9%
 BF_SH: 48.6%
 AL: 29.7%



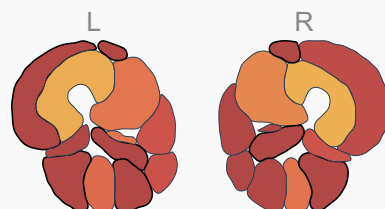

Droite (R)

VL: 38.7%
 VM: 26.7%
 SAR: 40.4%
 SM: 46.8%
 BF: 57.0%
 AM: 95.0%
 AB: --

VI: 18.9%
 RF: 93.5%
 GRA: 42.8%
 ST: 30.4%
 BF_SH: 36.3%
 AL: 45.5%

12.0 cm

Gauche (L)

VL: 56.9%
 VM: 32.3%
 SAR: 28.8%
 SM: 43.5%
 BF: 55.5%
 AM: 71.9%
 AB: --

VI: 21.4%
 RF: --
 GRA: 26.4%
 ST: 36.7%
 BF_SH: 31.9%
 AL: --



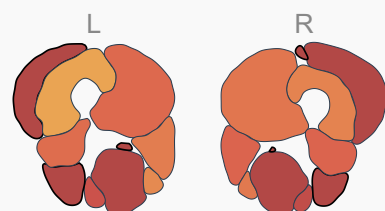

Droite (R)

VL: 40.6%
 VM: 30.1%
 SAR: 33.4%
 SM: 49.7%
 BF: 55.7%
 AM: 79.8%
 AB: --

VI: 27.6%
 RF: 64.8%
 GRA: 29.6%
 ST: 38.2%
 BF_SH: 33.4%
 AL: --

6.0 cm

Gauche (L)

VL: 58.5%
 VM: 27.9%
 SAR: 29.2%
 SM: 39.3%
 BF: 64.5%
 AM: --
 AB: --

VI: 30.7%
 RF: --
 GRA: 51.1%
 ST: --
 BF_SH: 31.1%
 AL: --



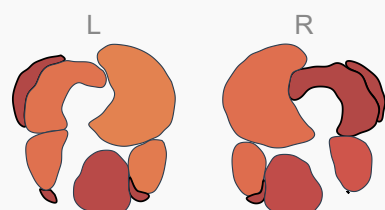

Droite (R)

VL: 74.3%
 VM: 31.3%
 SAR: 31.7%
 SM: 38.3%
 BF: 54.9%
 AM: --
 AB: --

VI: 53.3%
 RF: --
 GRA: 51.2%
 ST: --
 BF_SH: 36.0%
 AL: --

0.0 cm

Distal

Evolution FF - Jambes

Premier examen enregistré — aucun antécédent disponible pour cette séquence.



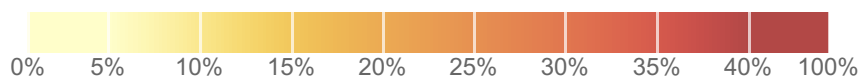

Les contours musculaires sont issus d'une segmentation automatique.



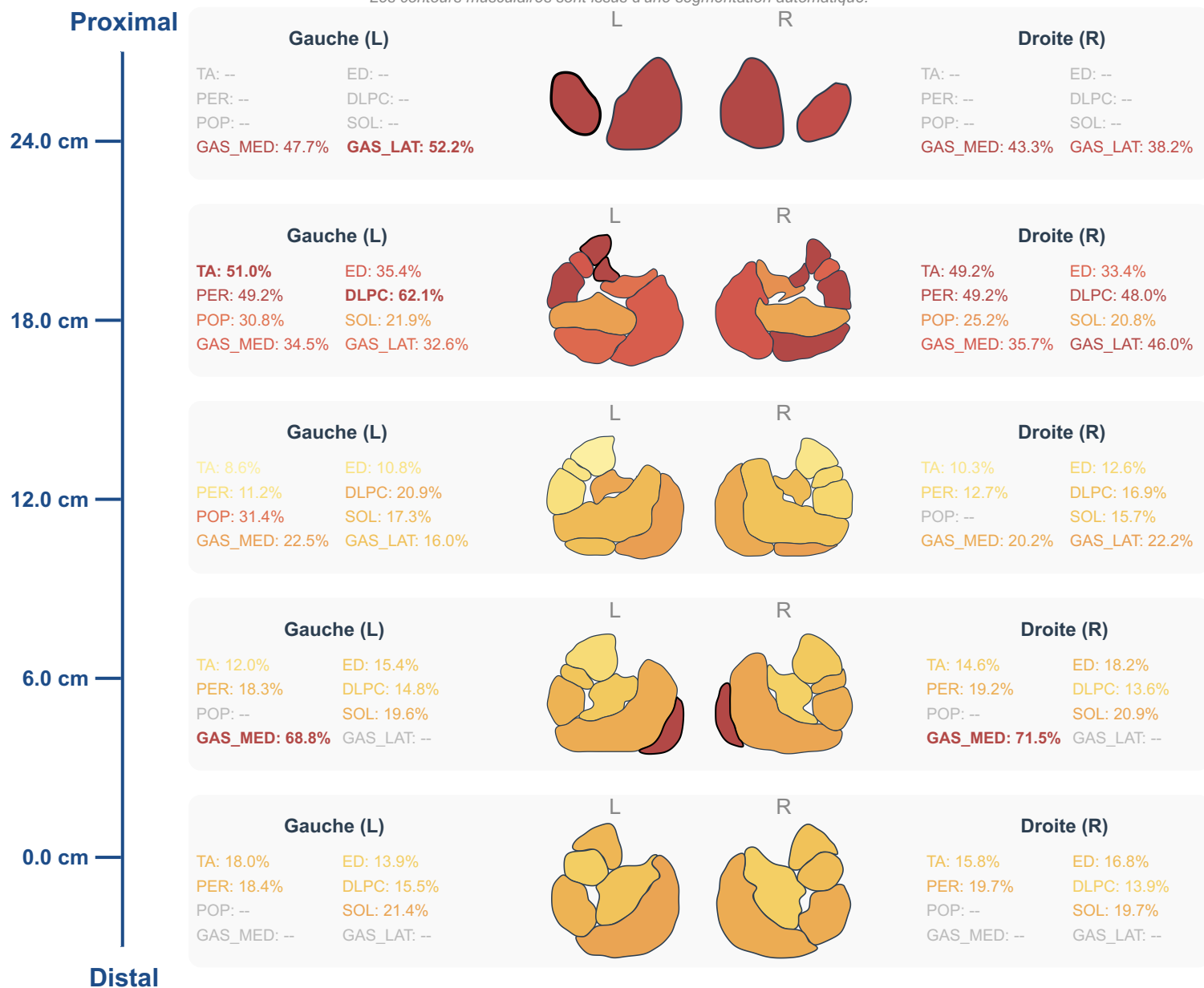

JM. BOISSERIE
S. JOUAN M. DUVENTRU

Dr I. ACKERMANN-BONAN Dr Y. FROMES