

MRI Muscle Examination Report

Patient: nom du pat002

Date of birth: --/------

Referred by Dr -----

Exam date: 20251020

Anatomical landmarks



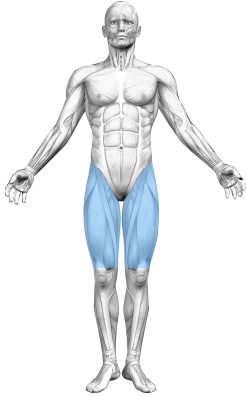

highlighted anatomical region in blue

Region: lower limbs
Segments: thighs

Muscles:

VL – Vastus Lateralis

VM – Vastus Medialis

SAR – Sartorius

SM – Semimembranosus

BF – Biceps Femoris

AL – Adductor Longus

VI – Vastus Intermedius

RF – Rectus Femoris

GRA – Gracilis

ST – Semitendinosus

AM – Adductor Magnus



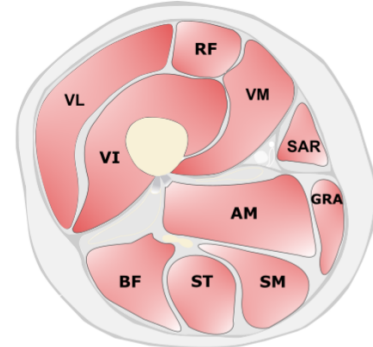

cross-section of the thighs

FF — Thighs



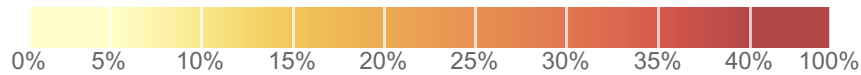

Muscle outlines are from automatic segmentation.

Mean FF (volumetric data)

Left (L)

VL: 29.0%

VM: 32.1%

SAR: 47.8%

SM: 81.3%

BF: 75.2%

AL: 40.3%

VI: 24.4%

RF: 26.5%

GRA: 61.1%

ST: 73.1%

AM: 68.7%

L



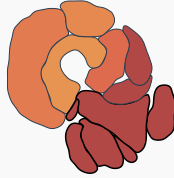

R



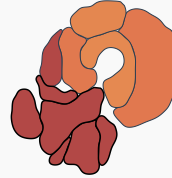

Right (R)

VL: 29.7%

VM: 29.5%

SAR: 45.8%

SM: 80.8%

BF: 73.4%

AL: 68.1%

VI: 26.6%

RF: 27.0%

GRA: 66.3%

ST: 75.2%

AM: 77.0%

Evolution since previous exam — Color indicates the biomarker variation relative to the previous exam.



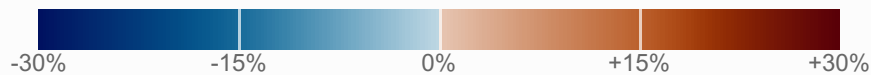

VL: +3%

VM: +5%

SAR: +5%

SM: +7%

BF: +12%

AM: +11%

AB: +7%

VI: +4%

RF: +3%

GRA: +6%

ST: +13%

BF_SH: +10%

AL: +8%

L



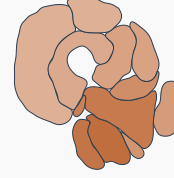

R



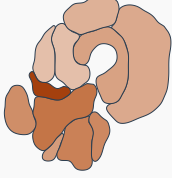

VL: +4%

VM: +1%

SAR: +1%

SM: +6%

BF: +9%

AM: +12%

AB: +14%

VI: +5%

RF: +3%

GRA: +8%

ST: +10%

BF_SH: +9%

AL: +19%

Anatomical landmarks



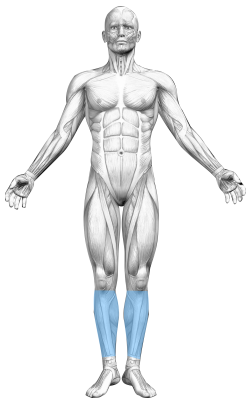

highlighted anatomical region in blue

Region: lower limbs
Segments: legs

- Muscles:
- TA – Tibialis Anterior

PER – Fibularis / Peroneus longus

POP – Popliteus

GAS_MED – Gastrocnemius Medialis
- ED – Extensor Digitorum

DPC – Deep Posterior Compartment (TP + long toe & hallux flexors)

SOL – Soleus

GAS_LAT – Gastrocnemius Lateralis

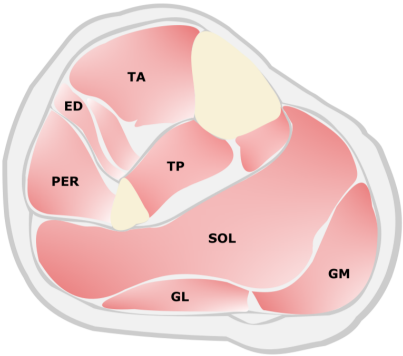

cross-section of the legs

FF — Legs



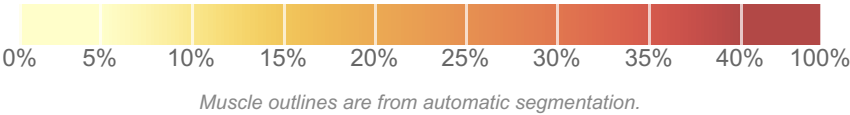

Mean FF (volumetric data)

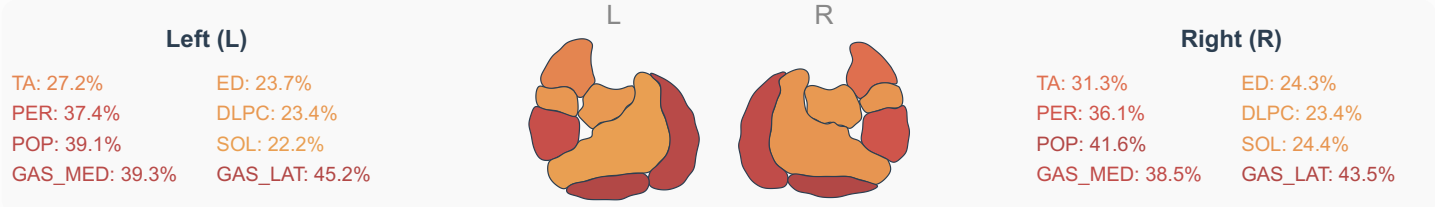

Evolution since previous exam — Color indicates the biomarker variation relative to the previous exam.



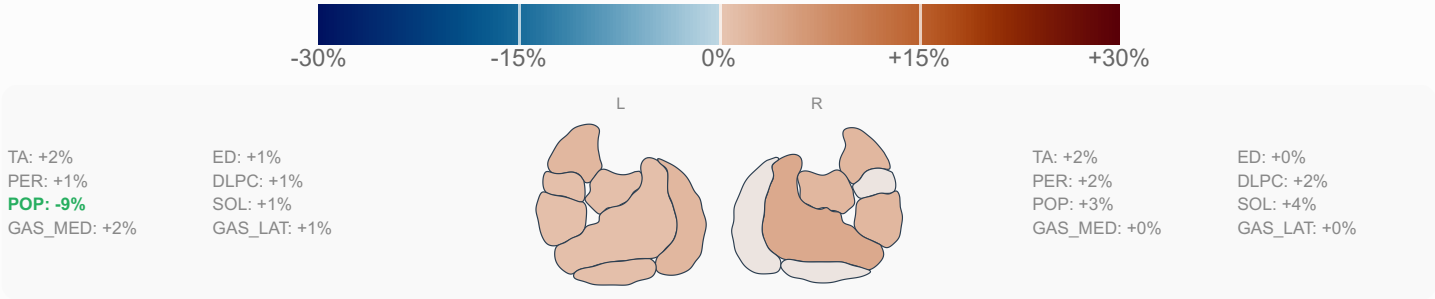

T2 — Thighs

Mean T2 (volumetric data)



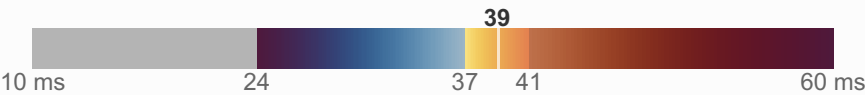

Muscle outlines are from automatic segmentation.

Left (L)

VL: 37.3 ms	VI: 37.5 ms
VM: 37.0 ms	RF: 33.5 ms
SAR: 32.4 ms	GRA: 33.8 ms
SM: 38.1 ms	ST: 34.4 ms
BF: 39.2 ms	AM: 35.9 ms
AL: 38.9 ms	



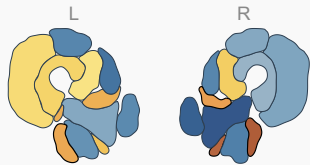

Right (R)

VL: 35.6 ms	VI: 36.9 ms
VM: 37.7 ms	RF: 35.9 ms
SAR: 33.5 ms	GRA: 31.1 ms
SM: 42.3 ms	ST: 33.2 ms
BF: 43.2 ms	AM: 30.4 ms
AL: 39.6 ms	

Evolution since previous exam — Color indicates the biomarker variation relative to the previous exam.



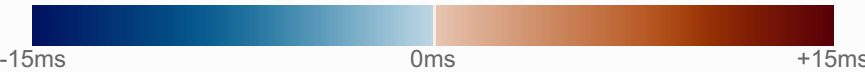

VL: +0ms	VI: -1ms
VM: +1ms	RF: +0ms
SAR: +1ms	GRA: +2ms
SM: +0ms	ST: -2ms
BF: -3ms	BF_SH: -1ms
AM: -1ms	AL: +2ms
AB: -3ms	

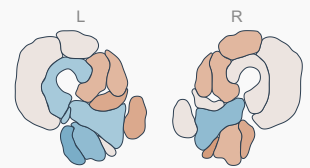

VL: +0ms	VI: +0ms
VM: +1ms	RF: +1ms
SAR: +1ms	GRA: +0ms
SM: +3ms	ST: +1ms
BF: +2ms	BF_SH: +0ms
AM: -2ms	AL: +0ms
AB: +0ms	

Comment: Significant increase in muscular T2 mean values across several muscle territories, suggesting the presence of active pathological processes.

Automatically generated comment from per-muscle T2 values.

Mean T2 (volumetric data)



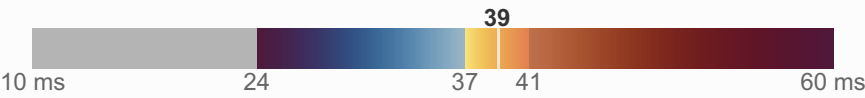

Muscle outlines are from automatic segmentation.



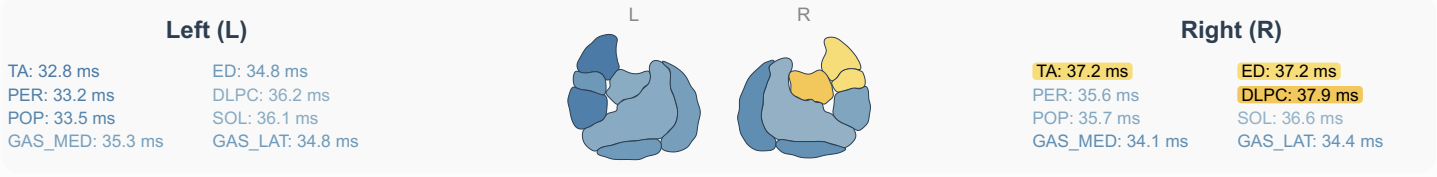

Evolution since previous exam — Color indicates the biomarker variation relative to the previous exam.



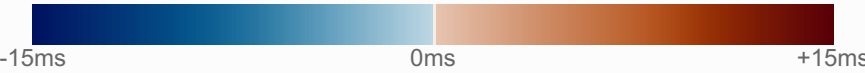

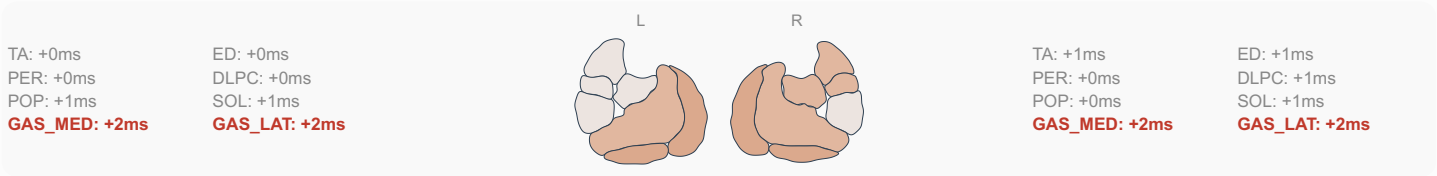

Comment: Muscular T2 mean values within normal range.

Automatically generated comment from per-muscle T2 values.

JM. BOISSERIE
S. JOUAN M. DUVENTRU

Dr I. ACKERMANN-BONAN Dr Y. FROMES