



ସ୍ୱାସ୍ଥ୍ୟ ଓ ପରିବାର କଲ୍ୟାଣ ବିଭାଗ  
Department of Health & Family Welfare  
(Government of Odisha)  
DHH Puri



06752-296626



Grand Road, Medical Square

PR No: 2112807050724102131

OPD CARD

Name: TAPASH KUMAR PANDA

Age/Sex: 34 Years /M

S/O: KAILSH PANDA

Visit Time: 05-Jul-2024 10:21

Address: CHANDRABHAGA, Puri, Odisha, India

Department:

Dialysis

Token No:

QR Code



Room No:

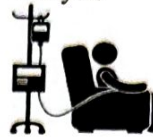

Vitals:

Investigations:

Signature and full Name of the Doctor



ସରକାରୀ ଡାକ୍ତର ଖାନା ରେ ମିଳୁଥିବା ସମସ୍ତ ଔଷଧ ଗୁଣାଗୁଣମାନ ପରୀକ୍ଷା  
ପରେ ବଣ୍ଟନ କରାଯାଏ। ଏହାକୁ ବ୍ୟବହାର କରନ୍ତୁ।





OP Slip

(This ticket is valid for 7 days.)



**UHID No** :- UD-24250059440      **OP No** :- OP-24250003346      **OP Date** :- 23 May 2024 8:01AM  
**Patient Name** :- MR TAPAS KUMAR PANDA      **Age/Sex** :- 34 Y/M      **Mobile No** :- 9040577220  
**Father** :- LATE KAILASH PANDA      **Department** :- NEPHROLOGY  
**Token No** :- NOR. - 1      **Doctor** :- DR BISWARANJAN MOHANTY  
**Address** :- AT- JANGALABORI, PATRASAH, PUR I      **Doctor Room No** :-

**Pulse** :-  
**Temp** :-  
**BP** :-  
**SpO2** :-  
**Resp.** :-  
**Height(cm)** :-  
**Weight (kg)** :-

Past History:

Chief Complaints:

Chills, fever, cough

Gr - Pt. Concuss

Pap - 120/80

Cher Bil on clu

Cause

Gr - concuss

Rx

Female - male

male - male

18 - 60

60 - 70

1 The LAVERA STD on

2 The PANITODIN on

3 The SHELCAI-HD on

4 The BEVON-CN on

5 The FEFLUS on

CELOFE

INVESTIGATIONS

08-05-24 - 22-5-24

Ht 6.8 - 8.1

Wt 166 - 121

Cn - 16.81 - 10.93

Na 131 - 132  
K 4.86 - 5.7

USG - Bil clu  
No obs. - crystal

7609055667

23/5/24



Health Village Hospital

(A unit of Odisha Health Research Private Limited), Registration No: 69/2020, Khurda  
 15/1, Civic Centre, IRC Village, Nayapalli, Bhubaneswar-751015  
 Reception: +91-674-6662555/56, Mob.: 7064427700/01  
 www.healthvillagehospital.com



**OP Slip**

(This ticket is valid for 7 days.)



UHID No :- UD-24250059440      OP No :- OP-24250005088      OP Date :- 21 Jun 2024 8:05AM  
Patient Name :- MR TAPAS KUMAR PANDA      Age/Sex :- 34 Y/M      Mobile No :- 9040577220  
Father :- LATE KAILASH PANDA      Department :- NEPHROLOGY  
Token No :- NOR. - 1      Doctor :- DR BISWARANJAN MOHANTY  
Address :- AT- JANGALABORI, PATRASAH, PUR I      Doctor Room No :-

**Past History:**

**Chief Complaints:**

Convulsion

Pulse :-  
Temp :-  
BP :-  
SPo2 :-  
Resp. :-  
Height(cm) :-  
Weight (kg) :-

CNS, ERTA

on H<sub>2</sub>O

- Low BP

- HR ↓

Seizure disorder

**R<sub>x</sub>**

BP - 130/80

**INVESTIGATIONS**

AVF BRUIT (+)  
[R+]

R

Regular H<sub>2</sub>O fine weekly

UF - 1-1.5L

BP 120/80

2 Ca Gluconate 500 mg 1 cap 3 times a day once (hr after H<sub>2</sub>O) once a day

Low Hb in cre. creat Natter Ca<sup>2+</sup>

D<sub>5</sub> + 21/06/24

- ① 700 LAVERA 500 BR
- ② 700 PANTOCID 40 OD.
- ③ 700 VALPARIN CITRANO (250) BA
- ④ 700 SHELICAL - H<sub>2</sub>O once daily.
- ⑤ Cap BEVON-CD once daily
- ⑥ 700 FEFLOS once daily
- ⑦ 700 XIDORIN (2.5) 2 tw 1/2 hr B/daily
- ⑧ 700 NODOSIS 1g TDS
- ⑨ 700 ZEPERIDOL 1 tw 3 day



Patient Name : Mr. TAPAS KUMAR PANDA  
Age / Gender : 34 Years / Male  
UHID : GNX365245674  
Mobile # : 9040577220  
Referred By : Dr. A.P Dash

Reg. No.



240522SN02060

Reg. Date : 22-May-2024 09:39:18 AM  
Reported On : 22-May-2024 01:28:12 PM

**USG KUB**

**KIDNEYS** : Small left kidney with cortical thinning. Both kidneys are normal in site and shows raised cortical echotexture with diminished CMD. No evidence of hydronephrosis. (Calculi better visualized in CT KUB).

Few tiny echogenic foci in right kidney, measuring upto ~2 mm.

Right kidney measures: 8.2 x 4.3 cm.

Left kidney measures: 6.0 x 2.3 cm.

**URINARY BLADDER**: Partially filled. Foley's bulb in situ.

**PROSTATE**: Normal in size (Vol: 13.7 cc) with homogenous echogenicity.

**OTHERS** : No evidence of any free fluid in the peritoneal cavity.

**IMPRESSION:**

- **Raised bilateral renal cortical echotexture with diminished CMD - Likely CKD change.**
- **Small left kidney with cortical thinning.**
- **Few tiny echogenic foci in right kidney - ? Renal concretions.**

***Suggested: RFT correlation***

Disclaimer: (1) It is an interpretation of medical imaging based on clinical data and not final diagnosis. All modern machines/procedures have their own limitation. If there is any clinical discrepancy, this investigation may be repeated or reassessed by other tests. (2) In case of any typographical error/discrepancy, kindly intimate the centre for rectification at the earliest.

\*\*\*Stay Healthy, GenX Diagnostics\*\*\*



  
**Dr. Anamika Shahi**  
Consultant Radiologist

Correlate test results with relevant clinical findings for diagnosis & treatment. All disputes subjected to Khorda Jurisdiction.  
Checked By : **High Field MRI, Weight bearing open MRI, AI based 160 Slice CT Scan, USG, Mammo, BMD, X-ray, Patho. / Bio. / Micro/ Histo. / Mol. Bio.**

Print On : 22/05/24 13:28:14 | By : Krishna |  
Sahid Nagar (USG2-PC)

**Genx Diagnostics Ltd.**

**Sahid Nagar :**  
A-19, Sahid Nagar, Maharshi College Road,  
SCIVC Campus, Bhubaneswar-751 007, Odisha  
M - 9078078888 / 9637002233

**Regd. Office - Chandrasekharpur :**  
Plot No-1, Chandrasekharpur, BDA,  
District Center, Bhubaneswar, Khurda - 751016  
M - 9692668040

**Jagatsinghpur :**  
Plot No. 112/4558, Mukundapur  
Jagatsinghpur - 754103  
M - 9861716436 / 9692456091

CIN-U85195OR2016PLC019956

Email: info@genxlive.in, www.genxlive.in