# EViCT / VISUAL CT ANALYSIS

RESEARCH ONLY

Evidence-grounded segmentation | Vision-language draft | Selected 2D image

CASE IDENTIFIER

medseg_slice_015_seed42_agreement_filtered_ema

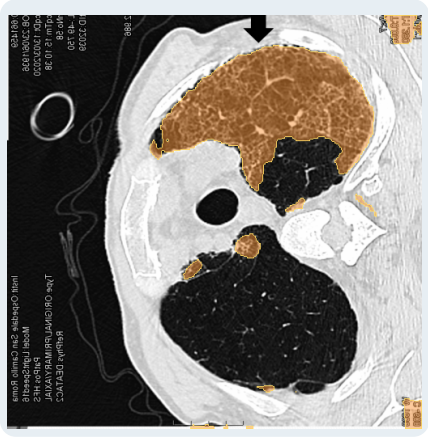
EXAMINATION Selected CT image / no whole-volume evaluation

## 01 VISUAL EVIDENCE

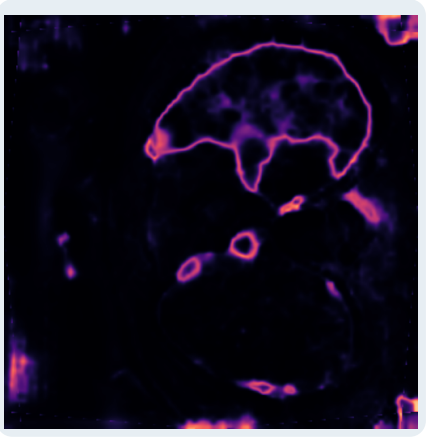
A ORIGINAL CT



B PREDICTED TARGET



C UNCERTAINTY



Warm-color overlay = model prediction; uncertainty is NOT disease probability.
Display contrast normalized for visualization; CT pixel values are not verified Hounsfield units.

| MODEL TARGET | SEGMENTED PIXELS | IMAGE-GRID AREA | UNCERTAINTY |
|---|---|---|---|
| DETECTED | 31,126 | 11.87% | 0.6105 |

Pixel extent is descriptive and UNGATED; percentage is of image grid, not lung involvement.

## 02 FINDINGS / MODEL-DERIVED

A binary target-opacity region is predicted on the selected CT image. The model combines ground-glass opacity and consolidation as one target and cannot separate them.

## 03 VLM VISUAL DRAFT / NOT CLINICALLY VERIFIED

VLM wording withheld by conservative screening. Raw text retained for audit.

Screen: withheld

## 04 IMPRESSION / RESEARCH CONCLUSION

Model-predicted opacity is present on this image. Etiology and anatomical distribution remain undetermined.

NOT FOR CLINICAL USE

No patient identification, anatomy/laterality, volumetry, diagnosis or independent radiologist review.

Frozen EViCT prediction | New presentation format, not Notebook-11 validated report quality.

16 Oct 2026 UTC