EViCT / VISUAL CT ANALYSIS

RESEARCH ONLY

Evidence-grounded segmentation | Vision-language draft | Selected 2D image

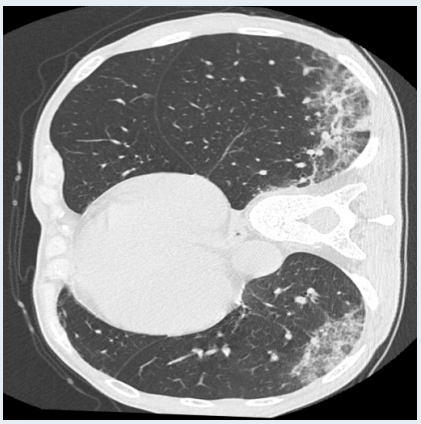
CASE IDENTIFIER

medseg_slice_067_seed42_agreement_filtered_ema

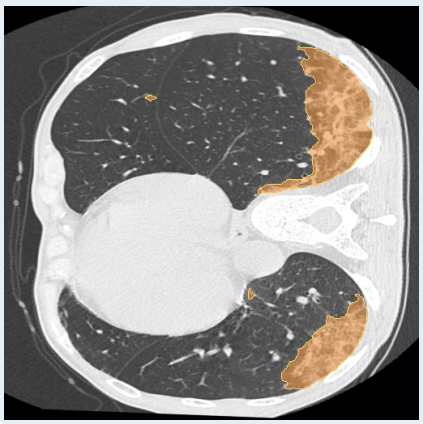
EXAMINATION Selected CT image / no whole-volume evaluation

01 VISUAL EVIDENCE

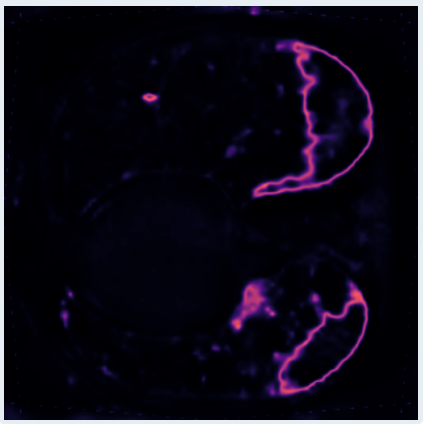
A ORIGINAL CT



B PREDICTED TARGET



C UNCERTAINTY



Warm-color overlay = model prediction; uncertainty is NOT disease probability.
Display contrast normalized for visualization; CT pixel values are not verified Hounsfield units.

MODEL TARGET	SEGMENTED PIXELS	IMAGE-GRID AREA	UNCERTAINTY
DETECTED	16,631	6.34%	0.5233

Pixel extent is descriptive and UNGATED; percentage is of image grid, not lung involvement.

02 FINDINGS / MODEL-DERIVED

A binary target-opacity region is predicted on the selected CT image. The model combines ground-glass opacity and consolidation as one target and cannot separate them.

03 VLM VISUAL DRAFT / NOT CLINICALLY VERIFIED

On this selected CT slice, the lung fields appear to have a generally normal texture with no obvious signs of consolidation or abnormal opacities. The mediastinum and heart structures are visible but without specific details about their size or shape.

Screen: terminology_screen_passed_unverified

04 IMPRESSION / RESEARCH CONCLUSION

Model-predicted opacity is present on this image. Etiology and anatomical distribution remain undetermined.

NOT FOR CLINICAL USE

No patient identification, anatomy/laterality, volumetry, diagnosis or independent radiologist review.

Frozen EViCT prediction | New presentation format, not Notebook-11 validated report quality.

16 Oct 2026 UTC