# File:Méningo-encéphalite amibienne primitive.JPG



From Wikimedia Commons, the free media repository



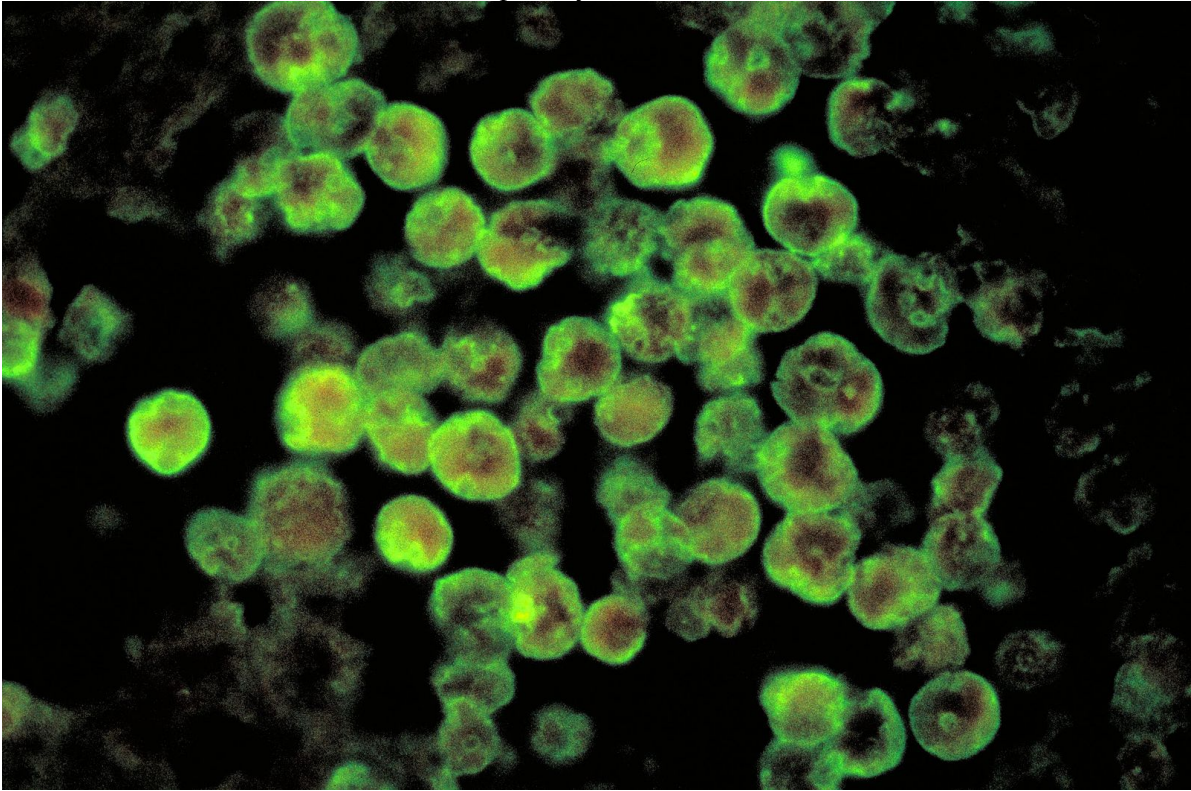

Size of this preview: 800 × 530 pixels.  
Original file (2,876 × 1,904 pixels, file size: 758 KB, MIME type: image/jpeg); ZoomViewer: [flash/no flash](#)

[Open in Media Viewer](#)

**Download**  
all sizes



**Use this file**  
on the web



**Use this file**  
on a wiki




**Email a link**  
to this file



**Information**  
about reusing



Description	<p><b>English:</b> Histopathology of amebic meningoencephalitis due to <i>Naegleria fowleri</i>. Direct fluorescent antibody stain.</p> <p><b>Français :</b> Anatomo-pathologie de la méningo-encéphalite amibienne primitive due à <i>Naegleria fowleri</i>. Coloration par technique immunofluorescence directe.</p> <p><b>Polski:</b> Pełzaki w płynie mózgowo-rdzeniowym pacjenta z negleriozą, uwidocznione w immunofluorescencji bezpośredniej.</p> <p><b>Italiano:</b> Naegleria fowleri al microscopio.</p> <p><b>Català:</b> Histopatologia de la meningoencefalitis amèbica.</p>
Date	1980
Source	<div><div></div><div><p>This media comes from the Centers for Disease Control and Prevention's Public Health Image Library (<a href="http://phil.cdc.gov/phil/home.asp">http://phil.cdc.gov/phil/home.asp</a>) (PHIL), with identification number <b>#408</b> (<a href="http://phil.cdc.gov/phil/details.asp?pid=408">http://phil.cdc.gov/phil/details.asp?pid=408</a>).</p><p><b>Note:</b> Not all PHIL images are public domain; be sure to check copyright status and credit authors and content providers.</p></div></div>
Author	<ul style="list-style-type: none"><li>Photo Credit:</li><li>Content Providers(s): CDC/ Dr. Govinda S. Visvesvara</li></ul>
Permission (Reusing this file)	<p>PD-USGov-HHS-CDC</p> <p><b>English:</b> None - This image is in the public domain and thus free of any copyright restrictions. As a matter of courtesy we request that the content provider be credited and notified in any public or private usage of this image.</p>

Licensing

*This image is a work of the **Centers for Disease Control and Prevention**, part of the **United States Department of Health and Human Services**, taken or made as part of an employee's official duties. As a work of the **U.S. federal government**, the image is in the **public domain**.*



čeština (<https://commons.wikimedia.org/wiki/Template:PD-USGov-HHS-CDC/cs>) | Deutsch (<https://commons.wikimedia.org/wiki/Template:PD-USGov-HHS-CDC/de>) | English (<https://commons.wikimedia.org/wiki/Template:PD-USGov-HHS-CDC/en>) | español (<https://commons.wikimedia.org/wiki/Template:PD-USGov-HHS-CDC/es>) | eesti (<https://commons.wikimedia.org/wiki/Template:PD-USGov-HHS-CDC/et>) | suomi (<https://commons.wikimedia.org/wiki/Template:PD-USGov-HHS-CDC/fi>) | français (<https://commons.wikimedia.org/wiki/Template:PD-USGov-HHS-CDC/fr>) | italiano (<https://commons.wikimedia.org/wiki/Template:PD-USGov-HHS-CDC/it>) | македонски (<https://commons.wikimedia.org/wiki/Template:PD-USGov-HHS-CDC/mk>) | Nederlands (<https://commons.wikimedia.org/wiki/Template:PD-USGov-HHS-CDC/nl>) | polski (<https://commons.wikimedia.org/wiki/Template:PD-USGov-HHS-CDC/pl>) | português (<https://commons.wikimedia.org/wiki/Template:PD-USGov-HHS-CDC/pt>) | slovenščina (<https://commons.wikimedia.org/wiki/Template:PD-USGov-HHS-CDC/sl>) | українська (<https://commons.wikimedia.org/wiki/Template:PD-USGov-HHS-CDC/uk>) | 中文 (<https://commons.wikimedia.org/wiki/Template:PD-USGov-HHS-CDC/zh>) | 中文（简体） (<https://commons.wikimedia.org/wiki/Template:PD-USGov-HHS-CDC/zh-hans>) | 中文（繁體） (<https://commons.wikimedia.org/wiki/Template:PD-USGov-HHS-CDC/zh-hant>) | +/- (<https://commons.wikimedia.org/w/index.php?title=Template:PD-USGov-HHS-CDC/lang&action=edit>)



File history

Click on a date/time to view the file as it appeared at that time.

	Date/Time	Thumbnail	Dimensions	User	Comment
current	<a href="#">23:15, 7 July 2006</a>		2,876 × 1,904 (758 KB)	<a href="#">Raziel~commonswiki</a> (talk   contribs)	Histopathology of amebic meningoencephalitis due to "Naegleria fowleri". Direct fluorescent antibody stain. Histopathologie de la méningo-encéphalite amibienne primitive du à "Naegleria fowleri". Coloration par technique im

- You cannot overwrite this file.

File usage on Commons

The following page links to this file:

- [Neurohistopathology](#)

File usage on other wikis

The following other wikis use this file:

- Usage on ca.wikipedia.org
  - [Naegleria fowleri](#)
  - [Meningoencefalitis amèbica primària](#)
  - [Meningoencefalitis](#)
- Usage on de.wikipedia.org
  - [Naegleria fowleri](#)
- Usage on eml.wikipedia.org
  - [Neglèria fowleri](#)
- Usage on en.wikipedia.org
  - [Naegleriasis](#)
  - [Portal:Medicine/Selected picture](#)
  - [Portal:Medicine/Selected picture/32, 2006](#)
  - [Portal:Medicine/Selected picture archive of 2006](#)
  - [Portal:Medicine/Selected picture/78](#)
  - [User:Daniel Mietchen/Wikidata lists/Items with Disease Ontology IDs](#)
- Usage on es.wikipedia.org
  - [Portal:Medicina/Imagen destacada/Archivo/2009](#)
  - [Portal:Medicina/Subpágina imagen destacada](#)
  - [Portal:Medicina/Subpágina imagen destacada/5](#)
  - [Meningoencefalitis amebiana primaria](#)
- Usage on es.wiktioary.org

- [encefalitis](#)
- Usage on [fa.wikipedia.org](#)
  - [نگلیریا فاولری](#)
- Usage on [fr.wikipedia.org](#)
  - [Méningo-encéphalite amibienne primitive](#)
- Usage on [hr.wikipedia.org](#)
  - [Primarni amebni meningoencefalitis](#)
- Usage on [id.wikipedia.org](#)
  - [Naegleriasis](#)
- Usage on [it.wikipedia.org](#)
  - [Naegleria fowleri](#)
  - [Meningoencefalite amebica primaria](#)
- Usage on [pl.wikipedia.org](#)
  - [Dyskusja wikipedysty:Panek/Archiwum do marca 2010](#)
  - [Neglerioza](#)
  - [Dyskusja wikipedysty:Louve/Ostatnia 2](#)
  - [Dyskusja wikipedysty:Quolav](#)
  - [Dyskusja Wikiprojektu:Nauki medyczne/Archiwum 5](#)
  - [Dyskusja wikipedysty:Filip em/Archiwum 5](#)
  - [Wikiprojekt:Mikrobiologia](#)
  - [Wikiprojekt:Mikrobiologia/zaproszenie](#)
  - [Dyskusja wikipedysty:Milen/2006-2008](#)
  - [Dyskusja wikipedysty:Ggg~plwiki](#)
- Usage on [ru.wikipedia.org](#)
  - [Первичный амёбный менингоэнцефалит](#)
- Usage on [sl.wikipedia.org](#)
  - [Naegleria fowleri](#)
- Usage on [th.wikipedia.org](#)
  - [เนเกลอีเชีส](#)
- Usage on [vi.wikipedia.org](#)
  - [Naegleriasis](#)
- Usage on [www.wikidata.org](#)
  - [Q922927](#)
  - [Q2346415](#)
- Usage on [zh.wikipedia.org](#)
  - [Draft:食腦變形蟲感染](#)

## Metadata

This file contains additional information such as Exif metadata which may have been added by the digital camera, scanner, or software program used to create or digitize it. If the file has been modified from its original state, some details such as the timestamp may not fully reflect those of the original file. The timestamp is only as accurate as the clock in the camera, and it may be completely wrong.

---

Retrieved from "[https://commons.wikimedia.org/w/index.php?title=File:Méningo-encéphalite\\_amibienne\\_primitive.JPG&oldid=117198329](https://commons.wikimedia.org/w/index.php?title=File:Méningo-encéphalite_amibienne_primitive.JPG&oldid=117198329)"

---

**This page was last edited on 24 February 2014, at 01:53.**

Text is available under the [Creative Commons Attribution-ShareAlike License](#); additional terms may apply. By using this site, you agree to the [Terms of Use](#) and [Privacy Policy](#).