RADINOVA AI

STUDY TYPE: CHEST XRAY
DATE: 2026-08-20 19:04:39 UTC

Patient ID: RN-90824 Age / Sex: 48 / Female Accession #: ACC-2026-X8

Original Radiograph



Grad-CAM Explainability Heatmap



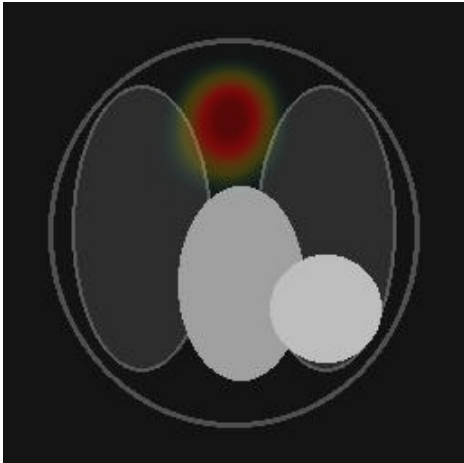

AI CLASSIFICATION: **PNEUMONIA** CONFIDENCE SCORE: 86.5%

CLINICAL DECISION SUPPORT GUIDANCE

Summary: Focal infiltrative haziness or bronchovascular perihilar thickening suggestive of developing pneumonia.

Differential Considerations:

- Early bacterial or viral pneumonia
- Atelectasis (subsegmental volume loss)
- Bronchial inflammation / acute bronchitis

Recommended Follow-Up & Clinical Correlation:

- Clinical evaluation including pulse oximetry and auscultation
- Serial imaging in 24-48 hours if symptoms persist or deteriorate
- Consider high-resolution CT thorax if diagnostic uncertainty remains

Attending Radiologist / Clinician Verification

Signature: _____
Date: _____

Institutional Disclaimer

This computer-assisted analysis must be reviewed in conjunction with patient history, laboratory diagnostics, and clinical physical examination.