



Ipsi axons
 Contra axons
 Aberrantly crossed
EphB1^{-/-} axons

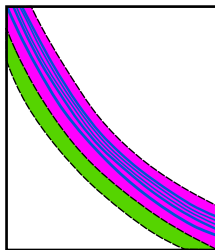

In the medial tract
 (contra region)

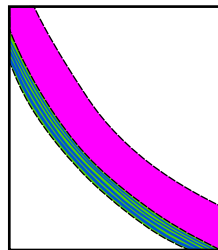

In the lateral tract
 (ipsi region)