MOHAMED REDA KESHK

+2 01027562551 | Keshk201@gmail.com | Dakahlia, Egypt

General Dentist

Highly skilled **General Dentist** with **+2 years** of experience in **restorative dental treatment**, endodontics, and cosmetic dentistry. Proficient in dental diagnosis, treatment planning, and performing dental procedures such as fillings, extractions, and root canals. Working closely with other dental professionals to ensure the highest quality of care for patients, seeking a challenging role in a reputable dental center or hospital to deliver exceptional patient dental care and clinical outcomes.

EDUCATION

Bachelor of Dental Surgery (BDS), Faculty of Dentistry, Mansoura University – Egypt **2023**
Courses: **Orthodontics Course** – with Dr. Mahmoud Yaseen (in progress)
Composite Veneers Course – with Dr. Mohamed Khashaba | **First Aid Course** – Mansoura University

WORK EXPERIENCE

General Dentist / First Operator | **Shalaby Dental Center – Egypt** **May 2025 – Present**

- Performing daily clinical dentistry procedures, including cleanings, fillings, tooth extractions, and restorations.
- Diagnosing and treating various oral health issues and expertly managing pediatric cases.
- Prescribing pharmacological regimens (antibiotics, analgesics, other medicines), ensuring patient safety.
- Examining patients' medical records and histories and following standardized treatment protocols.
- Conducting successful periodontal maintenance programs for long-term gum health.
- Teeth cleaning, plaque removal, and whitening treatments.
- Designing and fitting dental prosthetics, such as bridges and crowns.
- Utilizing digital X-rays to enhance treatment efficiency and maintain sterile protocols.
- Collaborating with dental assistants to streamline appointment workflows, reducing patient wait times.
- Educating patients on proper oral hygiene practices, preventive care, and post-procedure care

First Operator | **Al Manar Islamic Medical Center – Egypt** **May 2025 – Jul 2025**
First Operator | **Dr. Abdelrahman Almaghraby Dental Clinic – Egypt** **Mar 2025 – May 2025**
First Operator | **Dr. Kholoud El-Azouly Dental Clinic – Egypt** **Jan 2025 – Mar 2025**
First Operator | **El Mansheya Specialized Center – Ismailia, Egypt** **Nov 2024 – Jan 2025**

Internship Dentist (Rotational Clinical Training) **Nov 2023 – Oct 2024**
(El Manzala General Hospital – 9 months) and (Mansoura University Dental Hospital – 3 months)

CORE SKILLS

- Comprehensive examination & treatment planning
- Scaling and polishing
- Restorative Procedures (Fillings, Crowns, Bridges)
- Endodontic Treatment (Root Canal Therapy)
- Tooth Extraction
- Cosmetic Restorations (Composite & Esthetic Fillings)
- Fixed & Removable Prosthodontics
- Digital Sensor X-Ray
- Emergency and Pediatric Dental Care
- Infection Control and Sterilization
- Patient education and counseling
- Proficiency in dental tools and equipment
- Microsoft Office (Word, PowerPoint)
- Empathy and ability to handle patient anxiety
- Verbal and written communication
- Strong ethical standards

LANGUAGE

Arabic: Fluent (Native language)
English: Very good (Both written and spoken)

PERSONAL INFORMATION

Nationality: Egyptian.
Date of Birth: 20/5/1999
Military Status: Exempted

COMPOSITE RESTORATION

- **Case 1 :**



- **Case 2:**


Before
After
Dr. Muhammed Reda
CHALABY DENTAL CLINIC


CHALABY DENTAL CLINIC
Dr. Muhammed Reda
Enjoy
With
Anatomy

- **Case 3:**



- **Case 4:**


Pre-Operative situ
SHALABY DENTAL CLINIC
Dr.Muhammed Reda


Post-Operative
Dr.Muhammed Reda

- **Case 5 :**


Pre-operative situ
Dr. Muhammed Reda


Remove the caries
Dr. Muhammed Reda


Before finishing
Dr. Muhammed Reda


Enjoy
Dr. Muhammed Reda

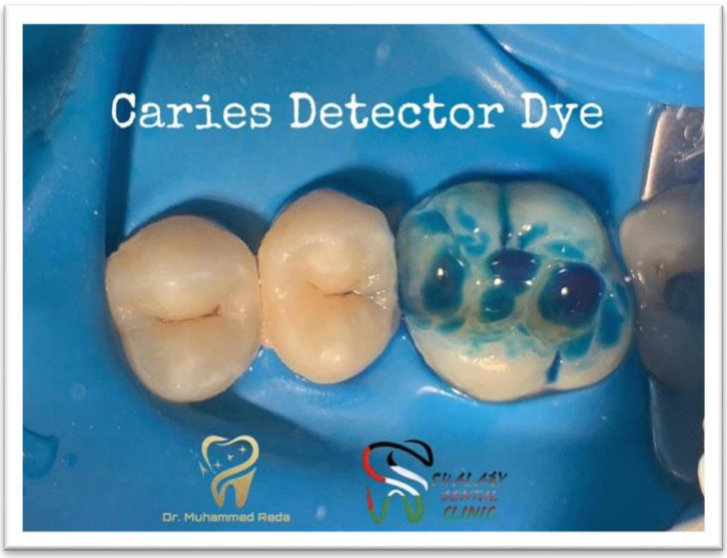
- **Case 6:**



- **Case 7:**



- **Case 8 :**


Caries Detector Dye
Dr. Muhammed Reda


Clean
Dr. Muhammed Reda


MTA to save the pulp
Dr. Muhammed Reda


Enjoy
Dr. Muhammed Reda

- **Case 9 :**



- **Case 10 :**



- **Case 11 :**



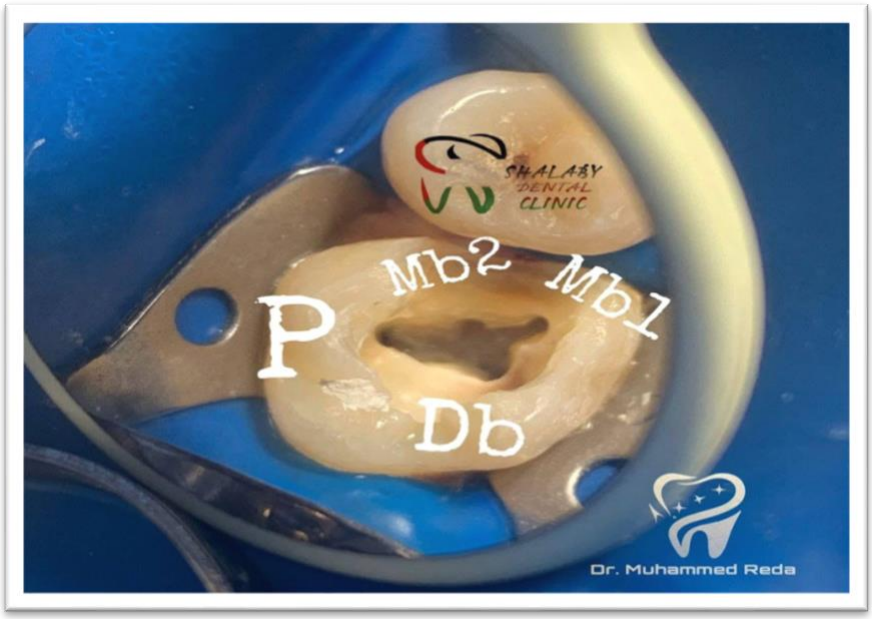


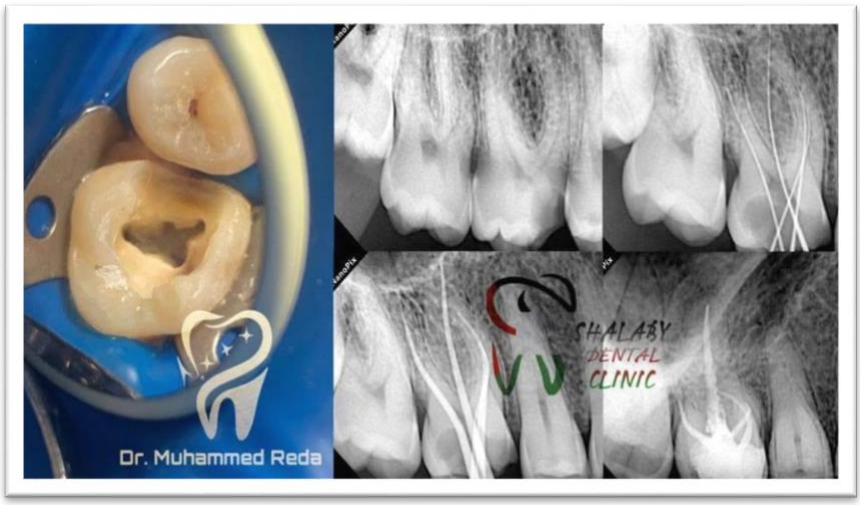




Endo Ttt

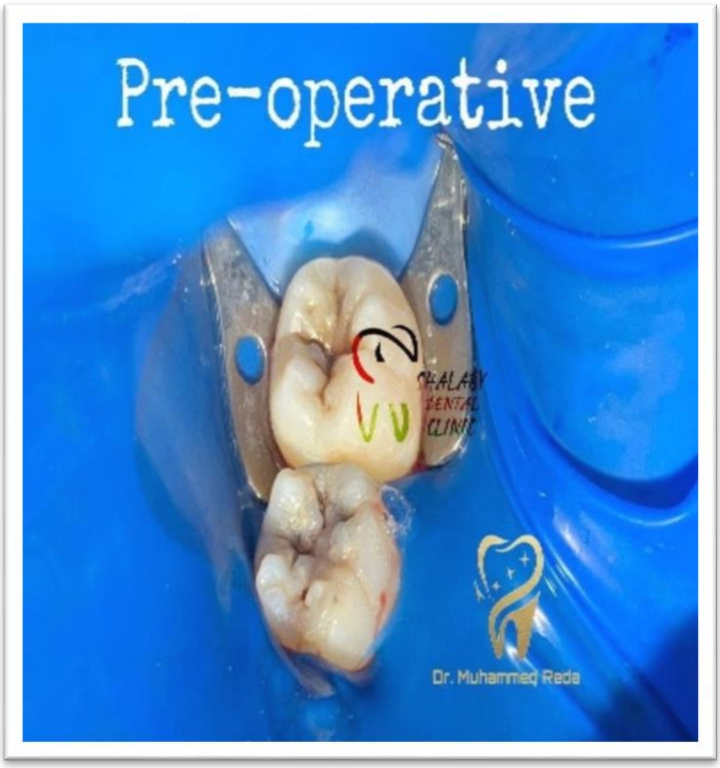
- **Case 1:**







- **Case 2 :**

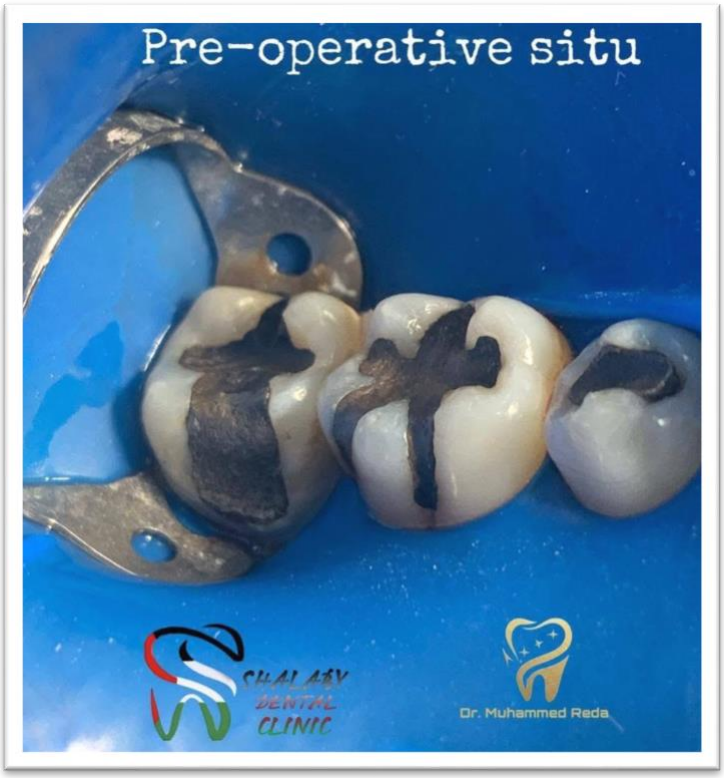

Pre-operative
Dr. Muhammed Reda


Remove the caries
&
Access cavity
Dr. Muhammed Reda


Dr. Muhammed Reda
Pre-operative
Master-cone
Obturation
Restoration


Dr. Muhammed Reda
Enjoy with anatomy

- **Case 3:**

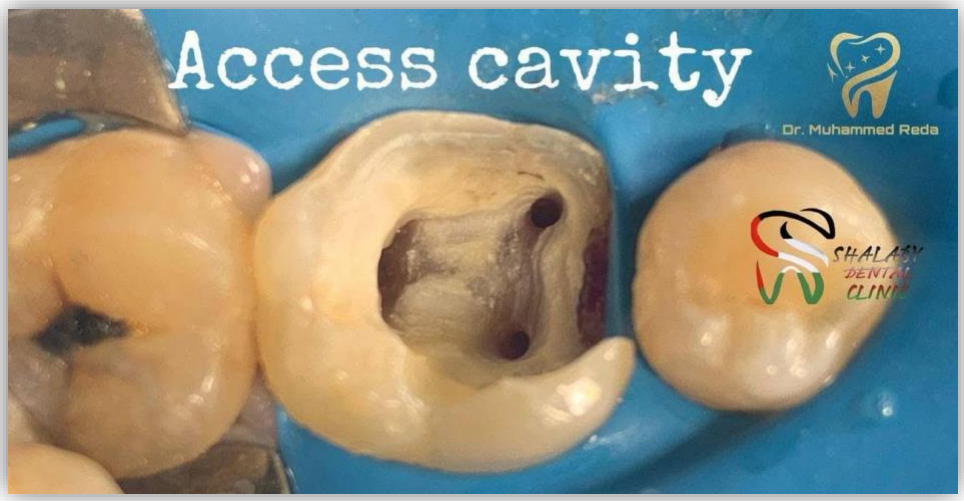

Pre-operative situ
SHALABY DENTAL CLINIC
Dr. Muhammed Reda


Remove the old restoration & Access cavity
Dr. Muhammed Reda


Pre-operative
Master-cone
Obturation


To be crowned later
SHALABY DENTAL

- **Case 4:**


Access cavity
Dr. Muhammed Reda

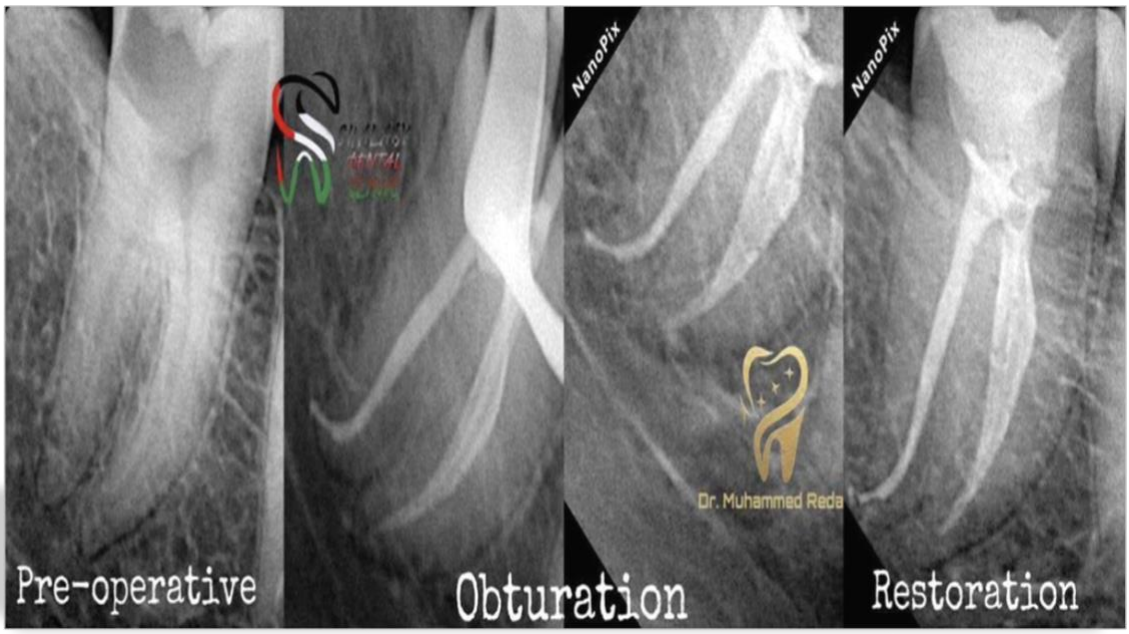

Pre-operative
Master-cone
Obturation
Dr. Muhammed Reda

- **Case 5:**

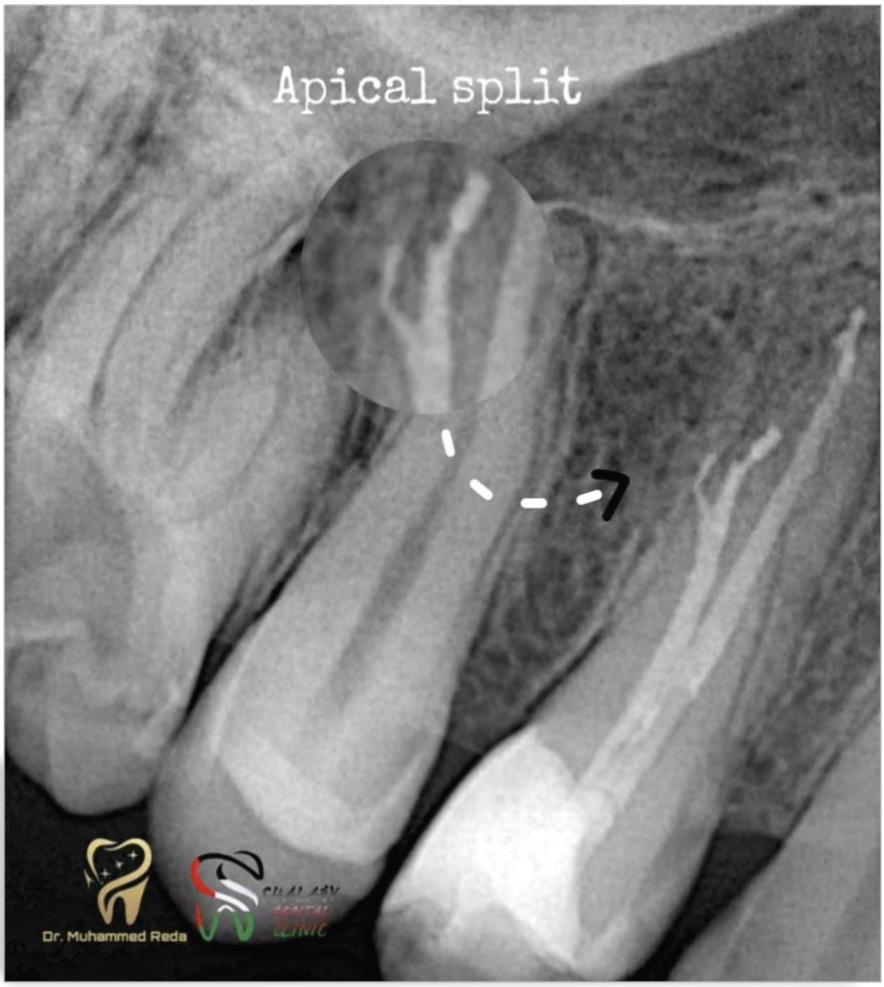

Dr. Muhammed Reda
Pre-operative
Obturation


SHALABY
DENTAL
CLINIC
Dr. Muhammed Reda

- **Case 6:**


NanoPix
NanoPix
Dr. Muhammed Reda
Pre-operative
Obturation
Restoration

Case 7:



- **Case 8:**


Pre-operative situ
Dr. Muhammad Reda


Access cavity


Pre-operative
Master-cone
Obturation
Restoration


Enjoy

- **Case 9 :**


NanoPix
Pre-operative
Dr. Muhammed Reda

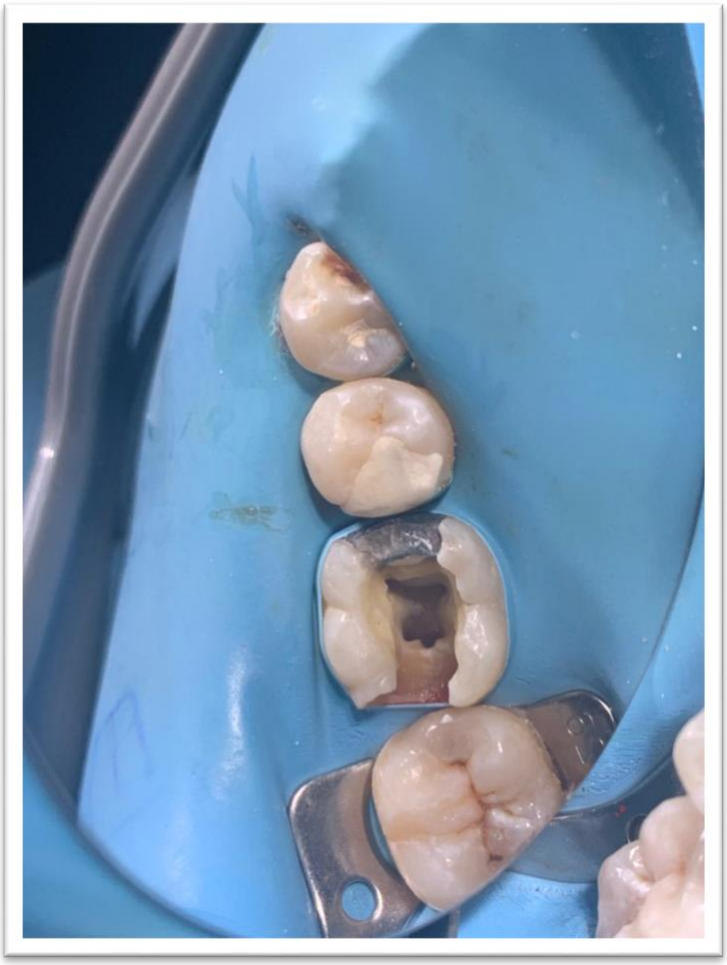

Pre-operative
Access cavity
Dr. Muhammed Reda


NanoPix
Dr. Muhammed Reda
Obturation


Master-Cones
Dr. Muhammed Reda

- **Case 10:**





Scaling and polishing

- **Case 1:**



- **Case 2:**



- **Case 3:**


Before
After
Dr.Muhammed Reda


Before
After
Dr.Muhammed Reda

- **Case 4:**


Before
After
Dr.Muhammed Reda


Before
After
Dr.Muhammed Reda

- **Case 5:**


Before
After
Dr. Muhammed Reda
SHALABY DENTAL CLINIC

- **Case 6:**


Before
After
SHALABY DENTAL CLINIC
Dr. Muhammed Reda

- **Case 7:**









Fixed and removable prosthesis

- **Case 1:**





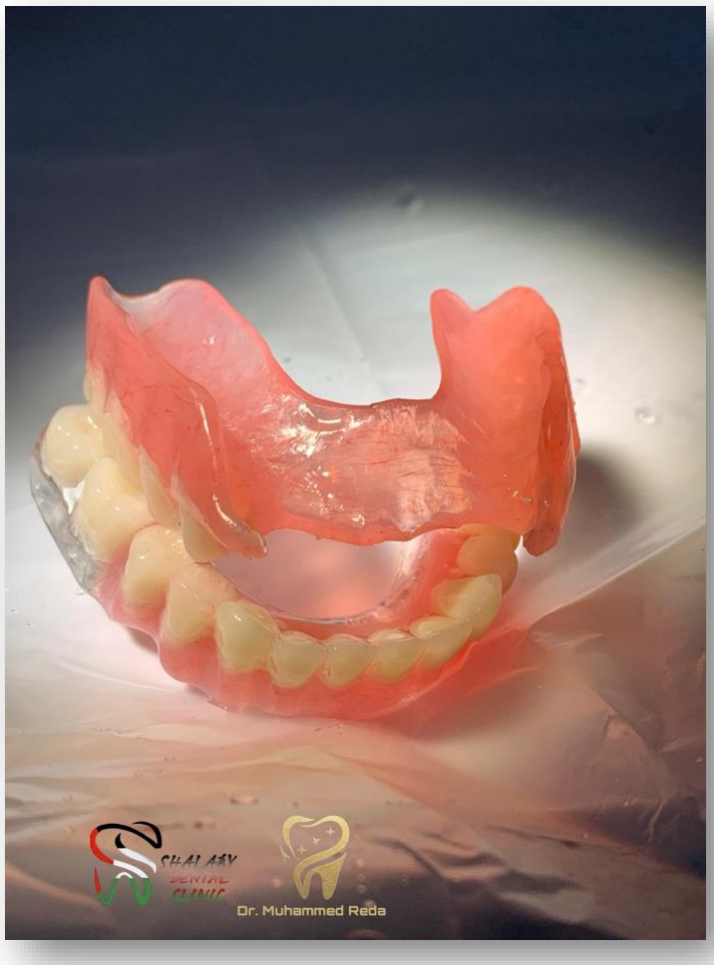




- **case 2:**


Dr. Muhammed Reda
Before
After


You
Can
Smile
Again
Dr. Muhammed Reda


Dr. Muhammed Reda

- **Case 3:**



- **Case 4: Snap-on smile**





Extraction

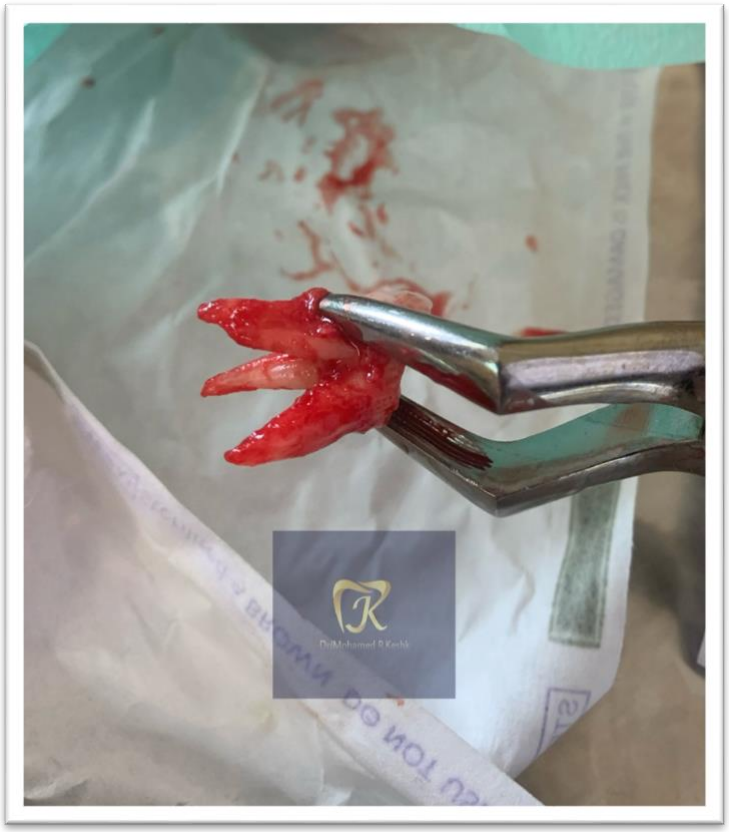
- **Case 1: L8**



- **Case 2: U8**



- **Case 3: U7**



- **Case 4: L8**



- **Case 5: U8**



- **Case 5: L8**



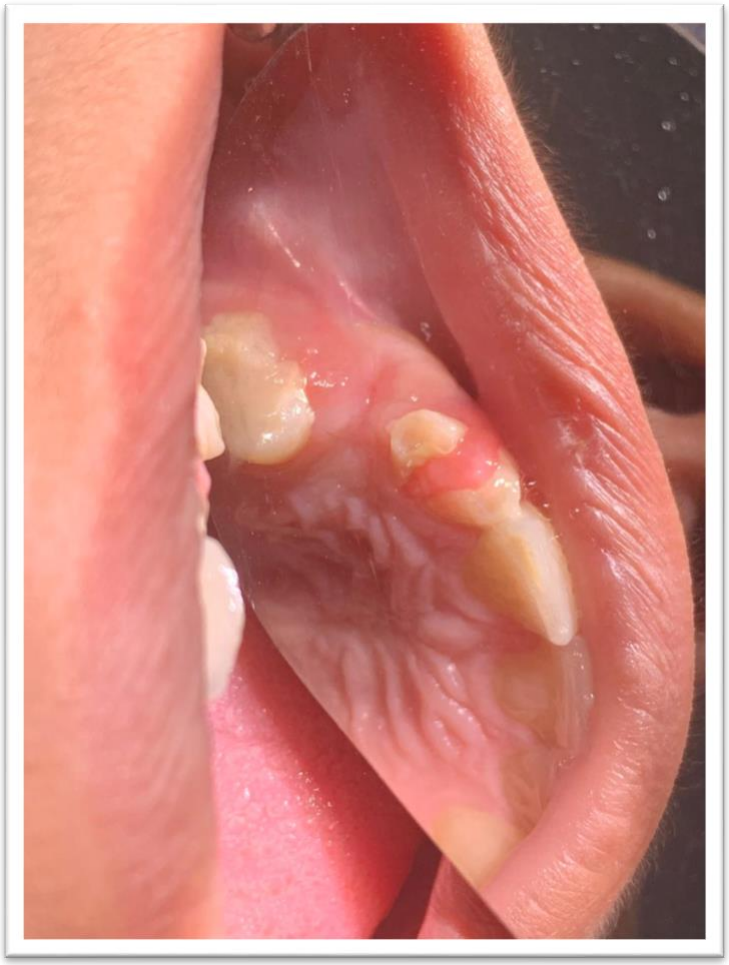
- **Case 6: U8**



- **Case 7: U8**



Extraction of impacted canine







1.