Patient: liujinan M, 1987/1/28 (30 yrs)

Monday, October 23, 2017 at 5:21:22 PM

Recorded: **Duration:** 30s 80 bpm **Heart Rate:**





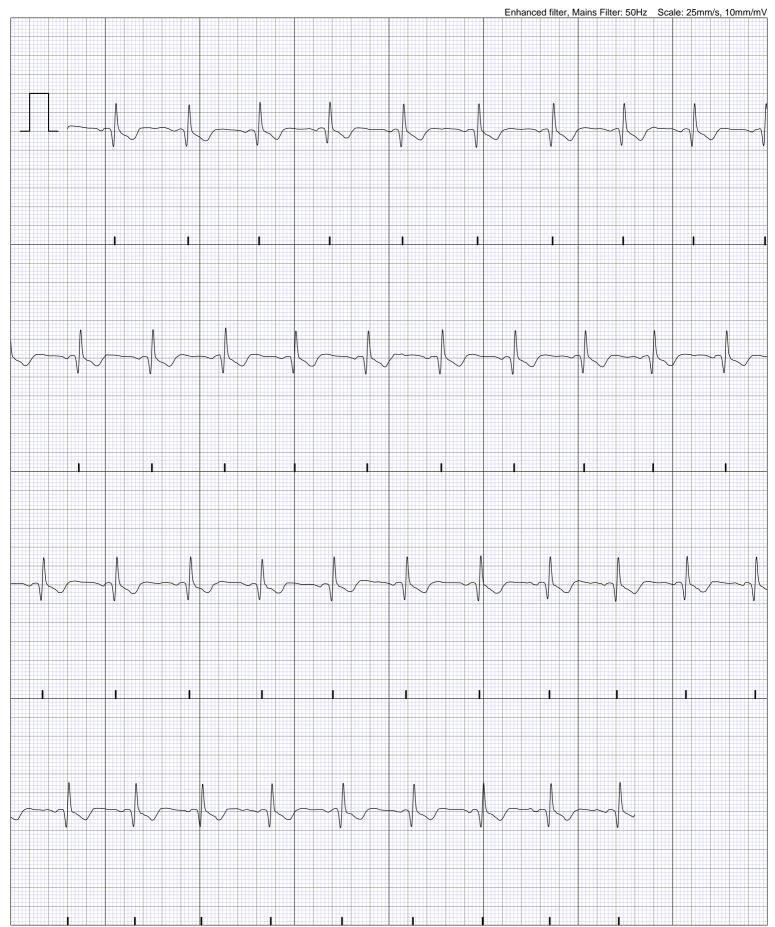

Finding by AliveCor: Normal