TW2 Bone Sites — AP Hand Radiograph
(Male, 12.5 years)



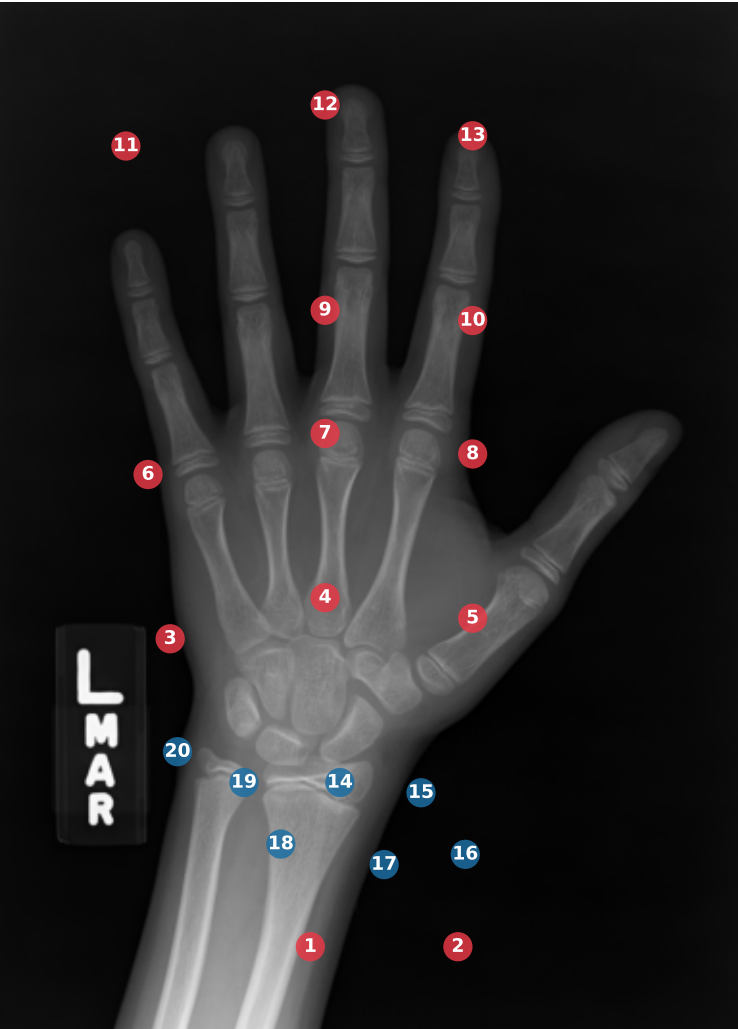

Bone Reference

Metacarpal Bones (long bones)

- 1 Radius
- 2 Ulna
- 3 MC-1
- 4 MC-3
- 5 MC-5
- 6 PP-1
- 7 PP-3
- 8 PP-5
- 9 MP-3
- 10 MP-5
- 11 DP-1
- 12 DP-3
- 13 DP-5

Carpal Bones

- 14 Capitate
- 15 Hamate
- Triquetrum
- Lunate
- Scaphoid
- Trapezoid
- Trapezium

MC = Metacarpal
PP = Proximal Phalanx
MP = Middle Phalanx
DP = Distal Phalanx