TW2 Bone Sites — AP Hand Radiograph (Male, 12.5 years)



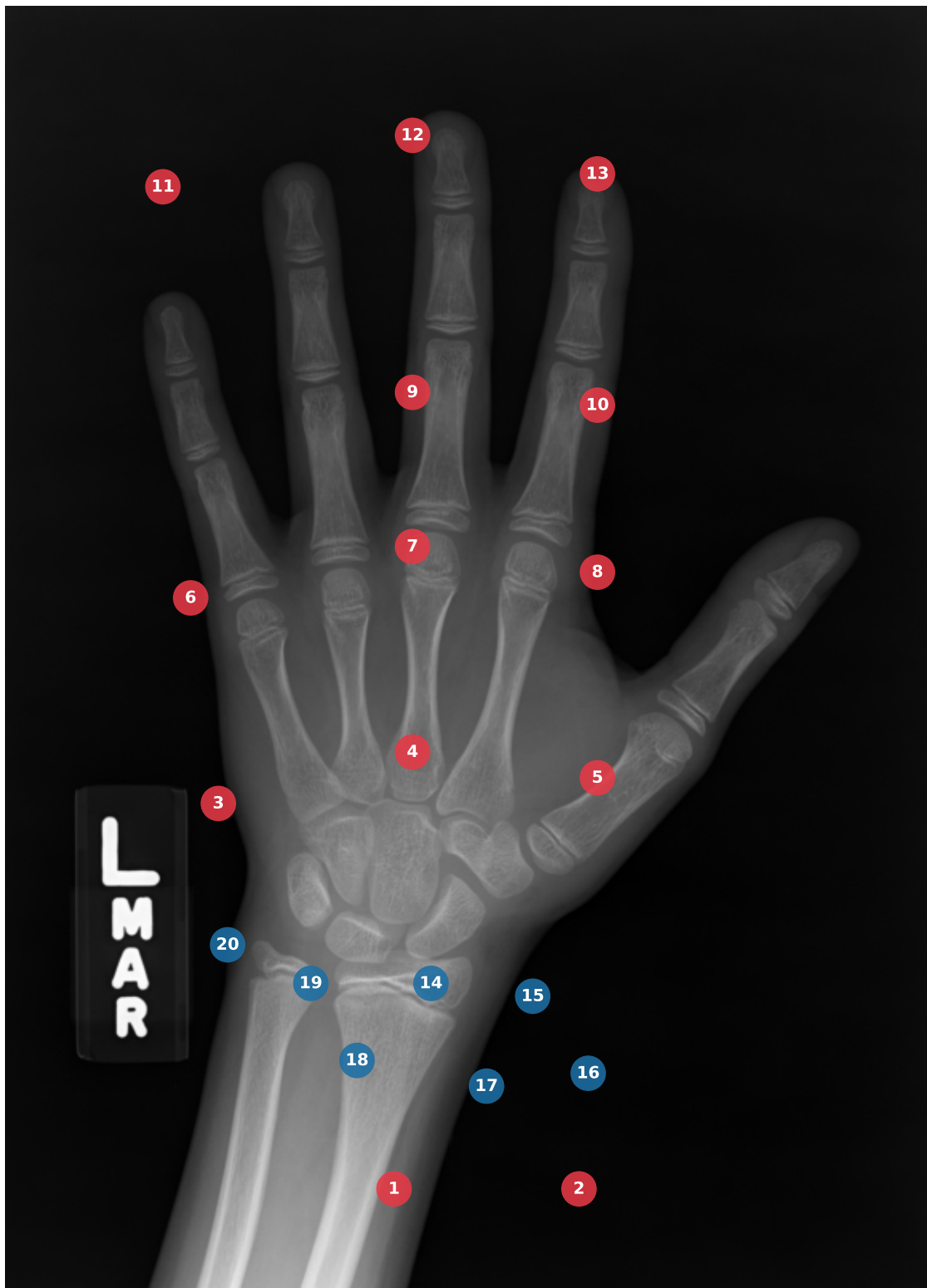

RUS Bones (long bones)

1	Radius	8	PP-5
2	Ulna	9	MP-3
3	MC-1	10	MP-5
4	MC-3	11	DP-1
5	MC-5	12	DP-3
6	PP-1	13	DP-5
7	PP-3		

Carpal Bones

14	Capitate
15	Hamate
16	Triquetral
17	Lunate
18	Scaphoid
19	Trapezoid
20	Trapezium

MC = Metacarpal
 PP = Proximal Phalanx
 MP = Middle Phalanx
 DP = Distal Phalanx