TW2 Bone Sites — AP Hand Radiograph (Male, 12.5 years)



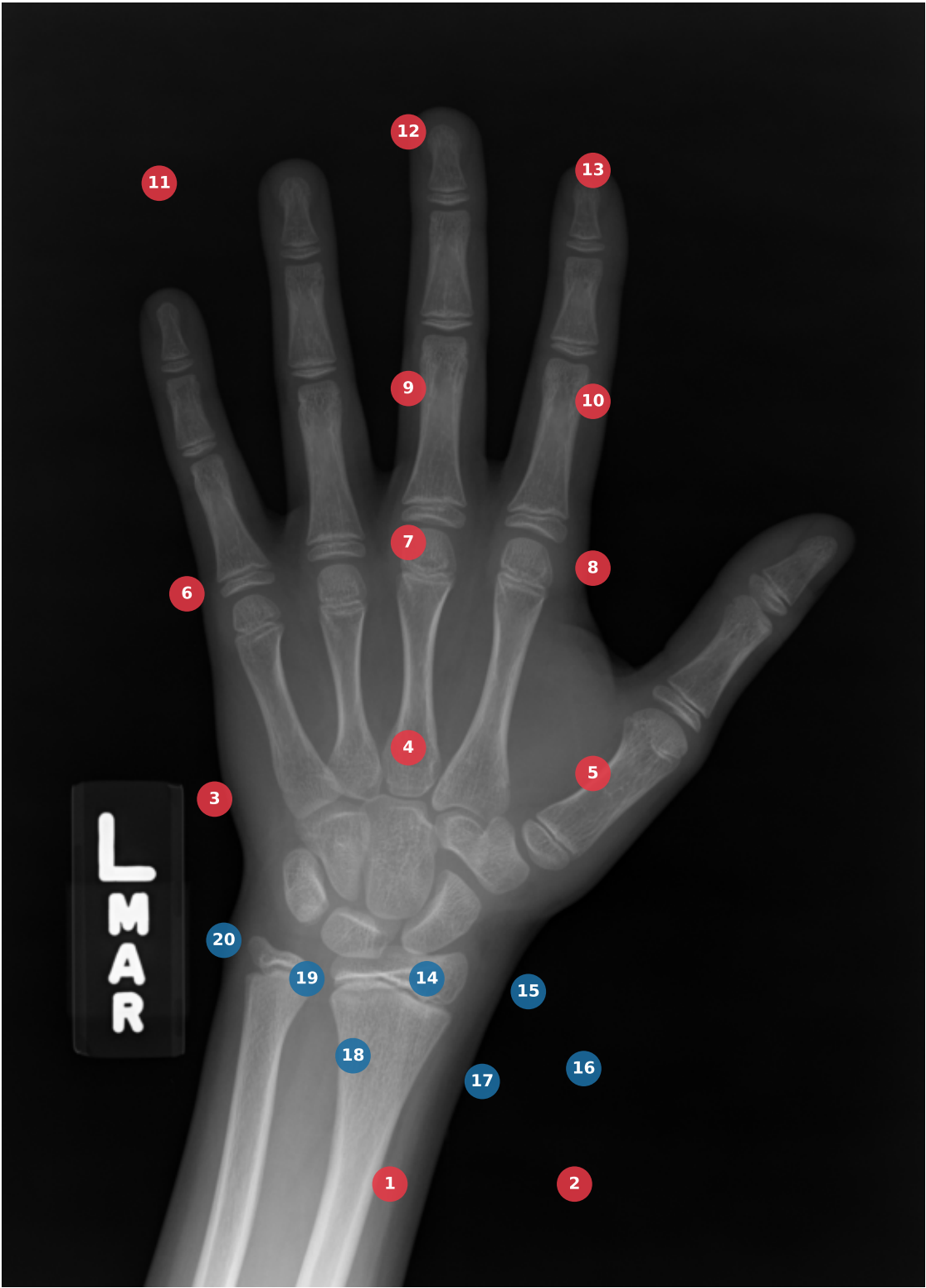

#	RUS Bones (long bones)	#	Carpal Bones
1	Radius	14	Capitate
2	Ulna	15	Hamate
3	MC-1	16	Triquetral
4	MC-3	17	Lunate
5	MC-5	18	Scaphoid
6	PP-1	19	Trapezoid
7	PP-3	20	Trapezium
8	PP-5		
9	MP-3		
10	MP-5		
11	DP-1		
12	DP-3		
13	DP-5		