Edema

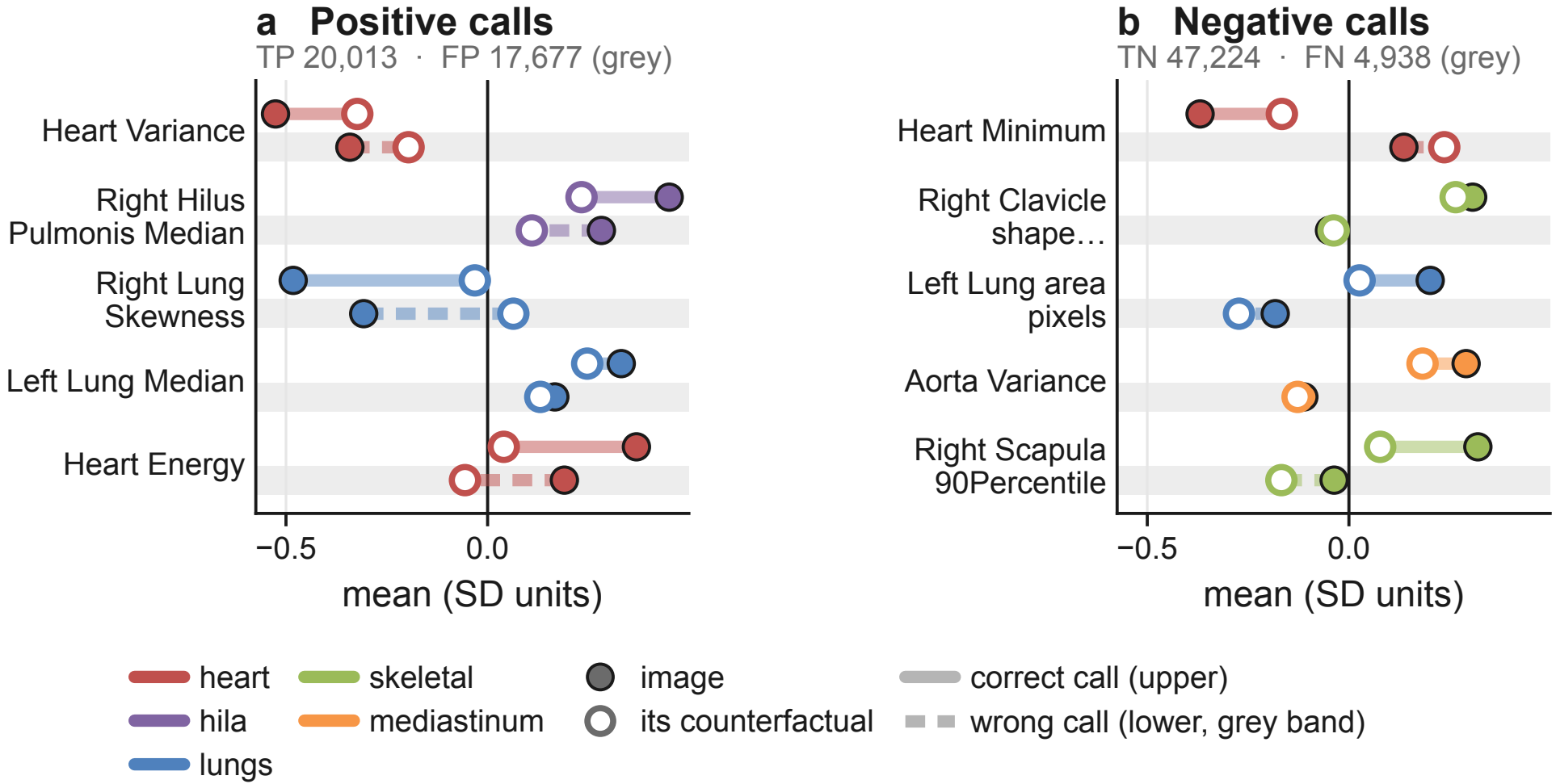
a Positive calls
TP 20,013 · FP 17,677 (grey)
Heart Variance
Right Hilus Pulmonis Median
Right Lung Skewness
Left Lung Median
Heart Energy
−0.5
0.0
mean (SD units)
b Negative calls
TN 47,224 · FN 4,938 (grey)
Heart Minimum
Right Clavicle shape…
Left Lung area pixels
Aorta Variance
Right Scapula 90Percentile
−0.5
0.0
mean (SD units)
heart
hila
lungs
skeletal
mediastinum
image
its counterfactual
correct call (upper)
wrong call (lower, grey band)