BRISC MRI preprocessing: raw vs preprocessed

Raw
glioma axial



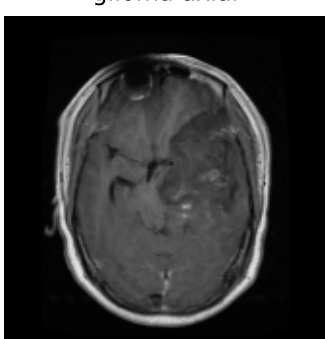

Preprocessed



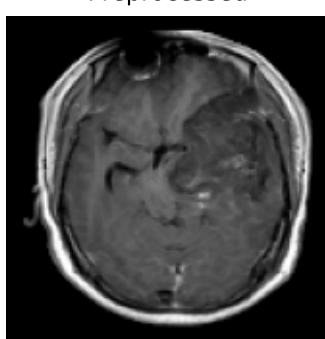

Raw
glioma coronal



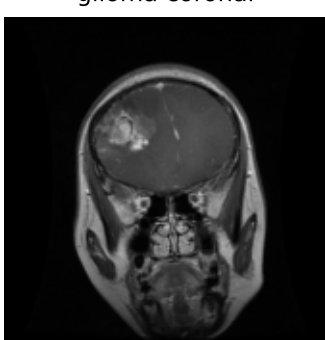

Preprocessed



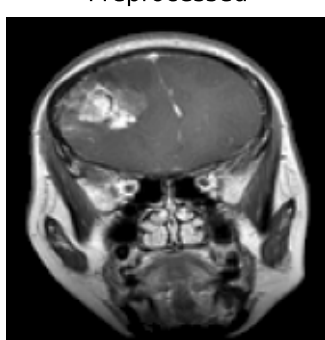

Raw
glioma sagittal



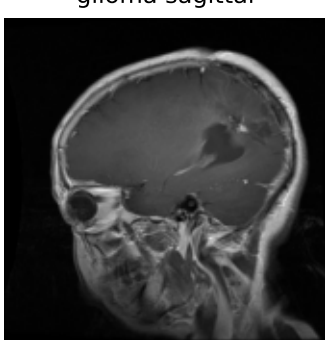

Preprocessed



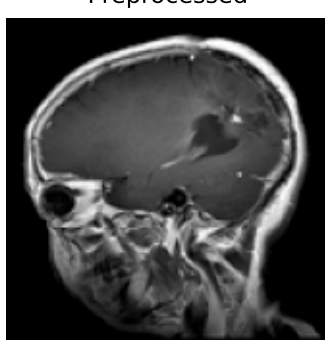

Raw
meningioma axial



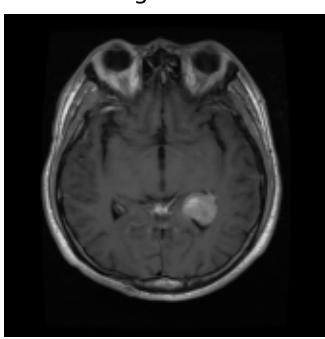

Preprocessed



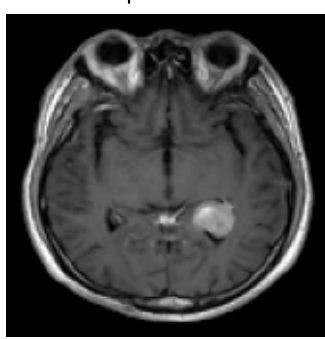

Raw
meningioma coronal



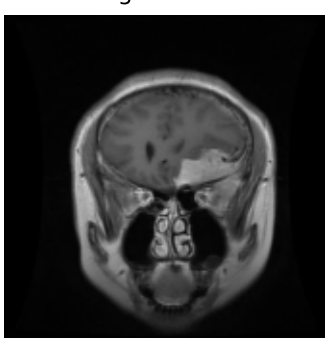

Preprocessed



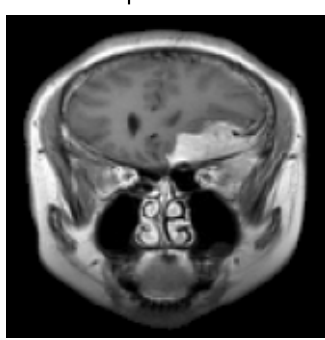

Raw
meningioma sagittal



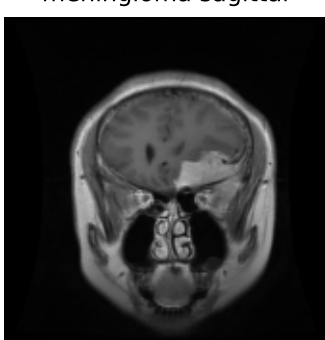

Preprocessed



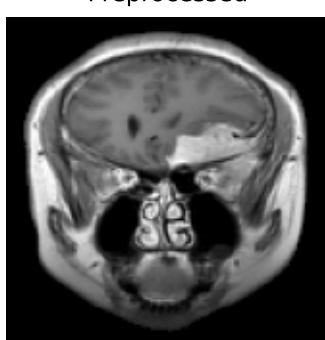

Raw
no_tumor axial



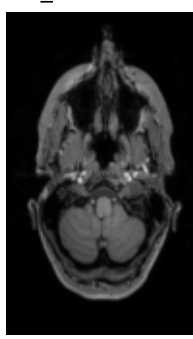

Preprocessed



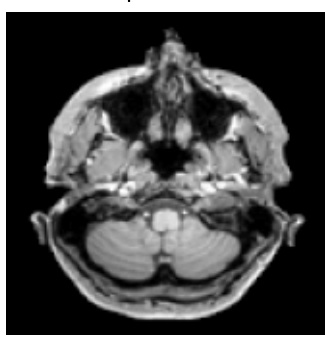

Raw
no_tumor coronal



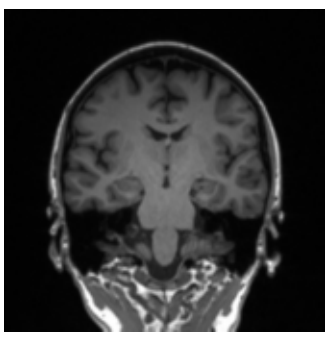

Preprocessed



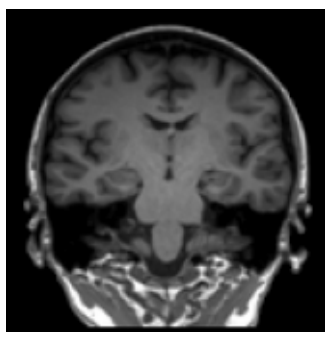

Raw
no_tumor sagittal



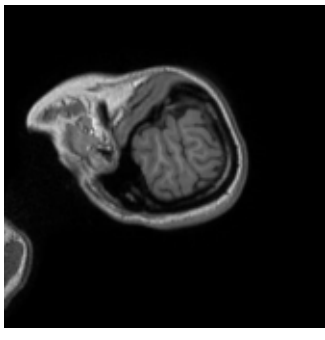

Preprocessed



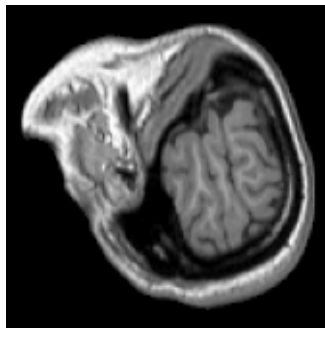

Raw
pituitary axial



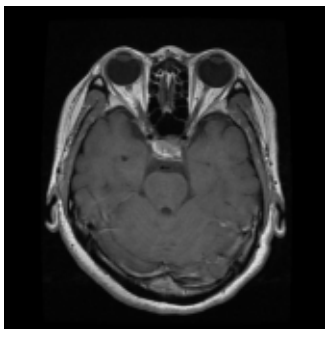

Preprocessed



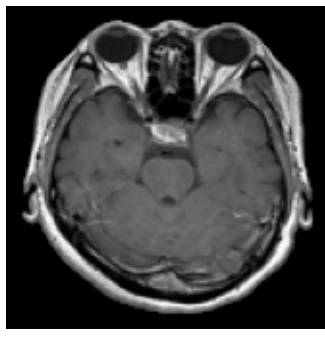

Raw
pituitary coronal



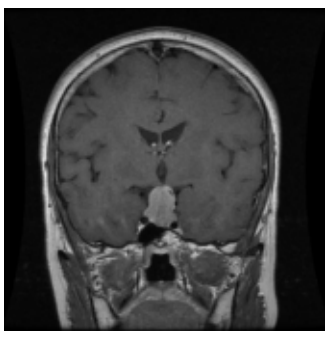

Preprocessed



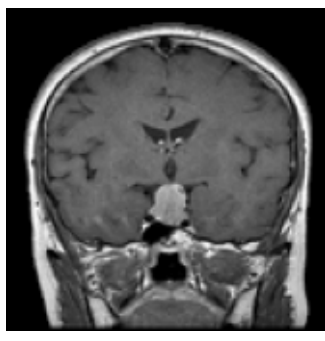

Raw
pituitary sagittal



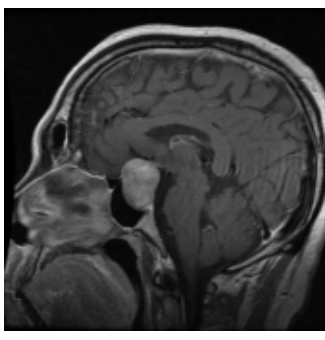

Preprocessed

