



Diagnosis

Florid Osseous Dysplasia

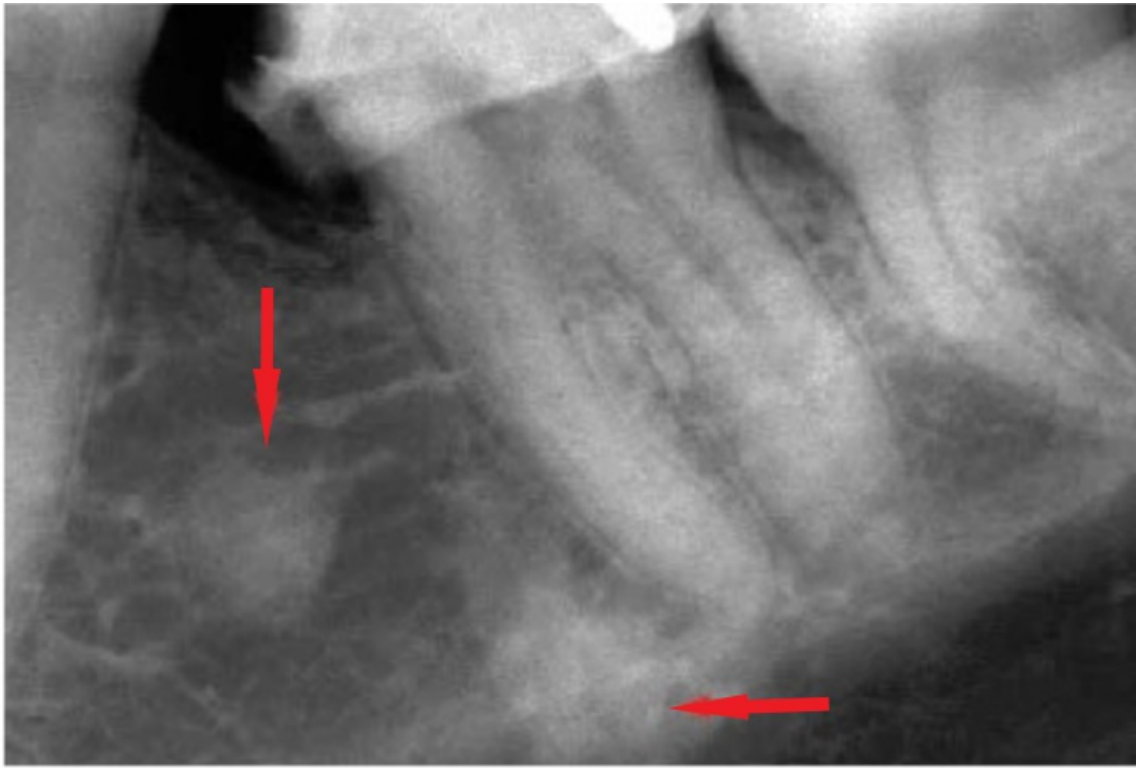

Diagnosis

Dense Bone Island

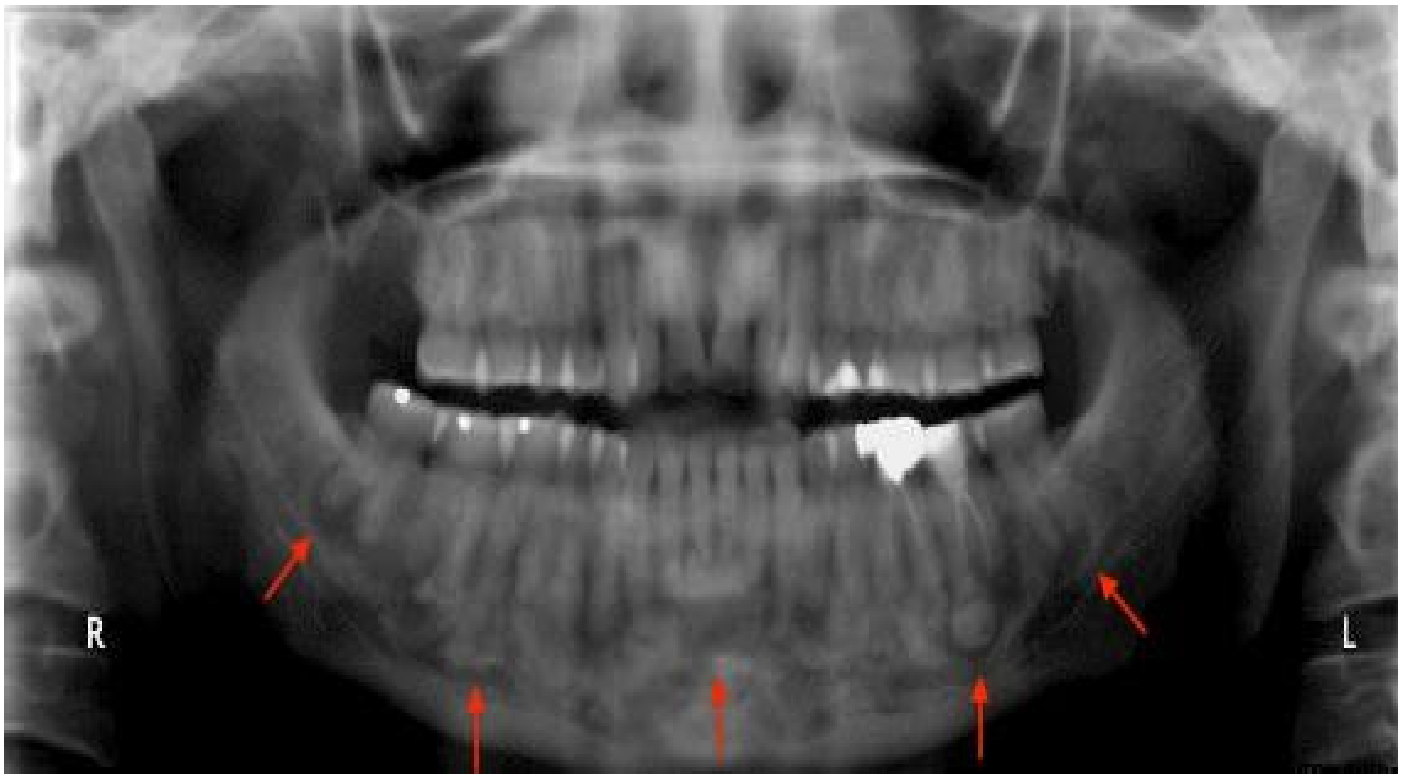

Diagnosis

Florid Osseous Dysplasia

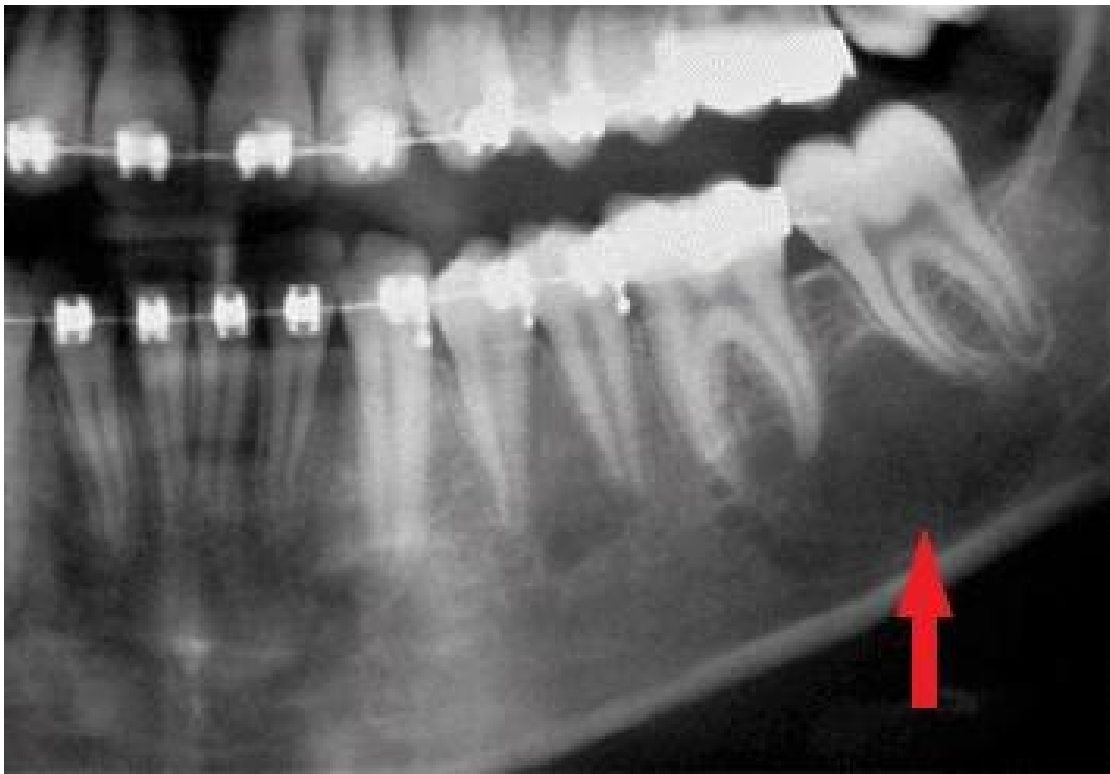

Diagnosis

Simple Bone Cavity

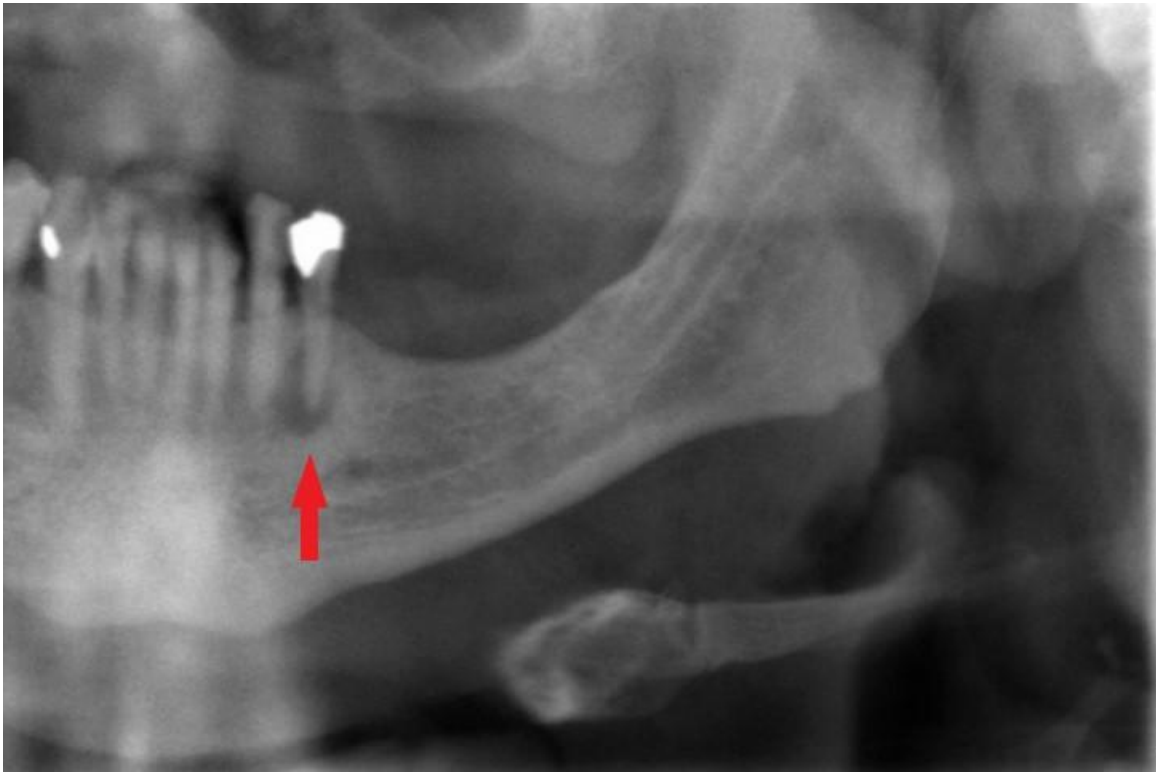

Diagnosis

Apical Rarefying Osteitis

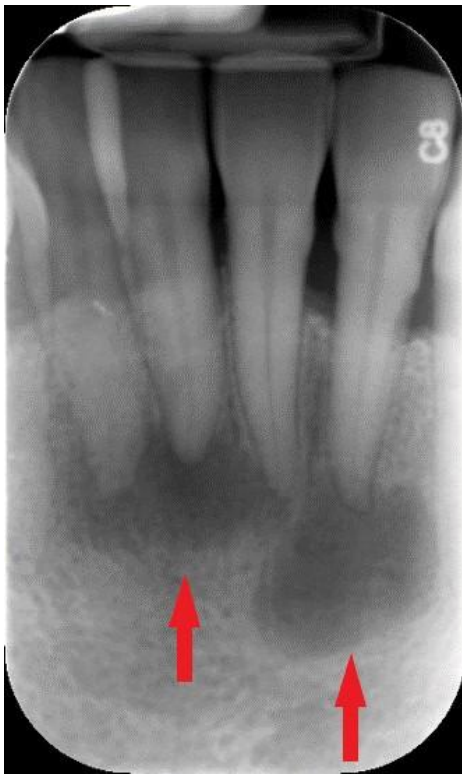

Diagnosis

Periapical Osseous Dysplasia

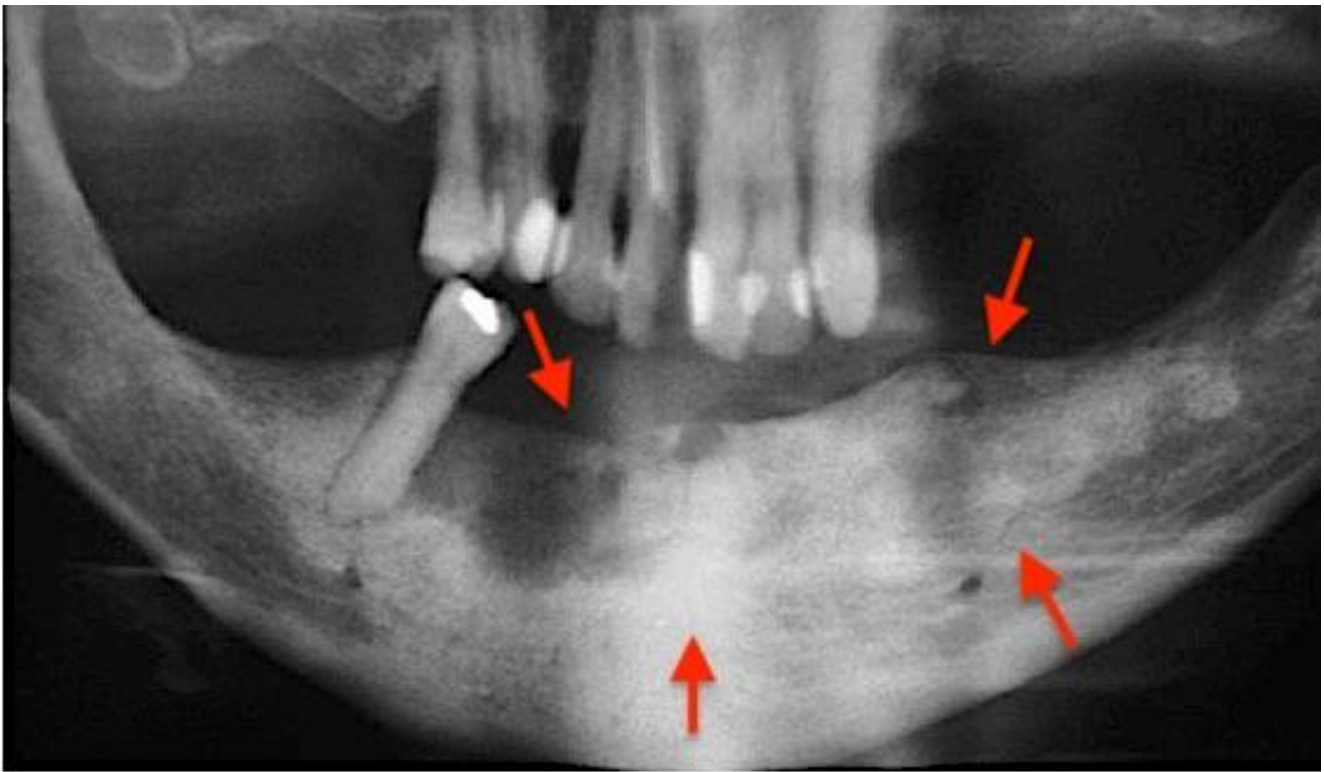

Diagnosis

Osteomyelitis

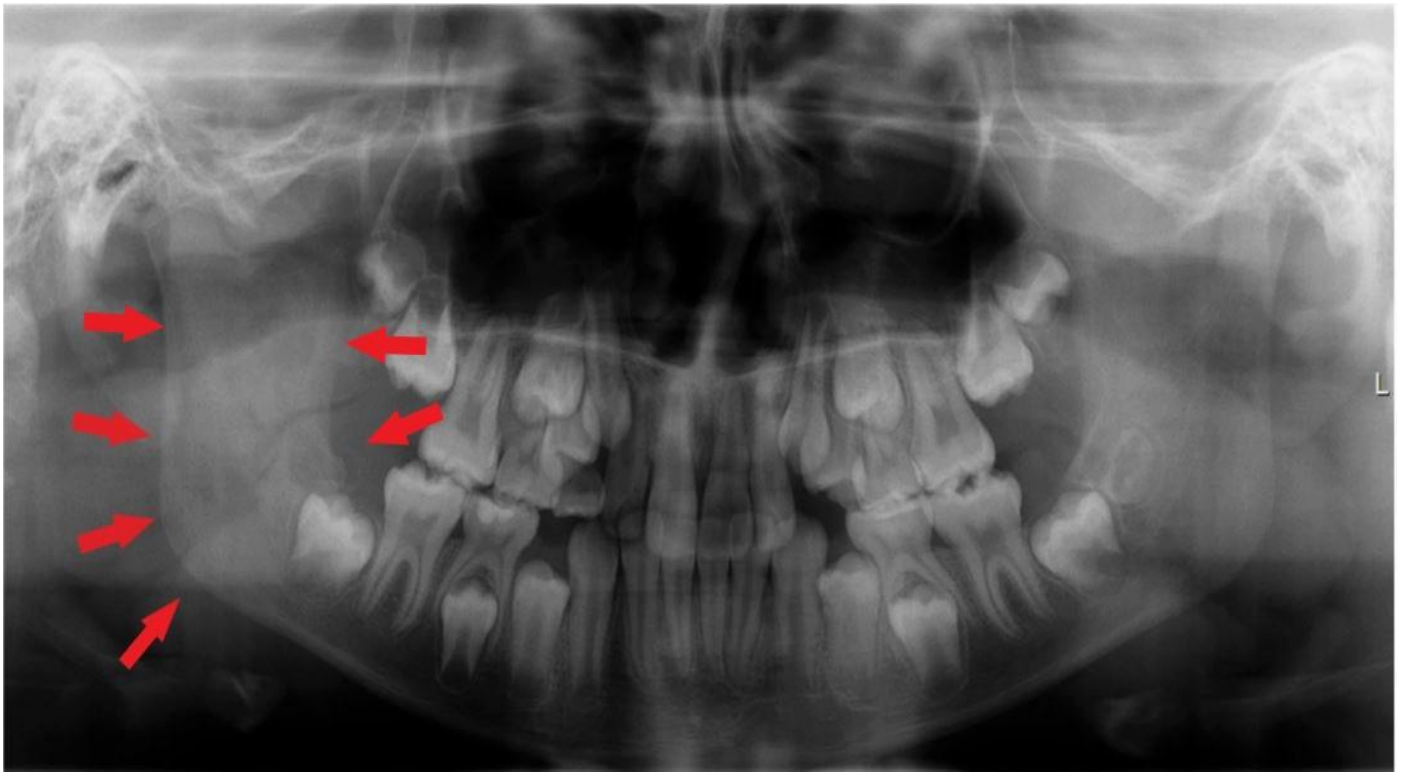

Diagnosis

Osteomyelitis

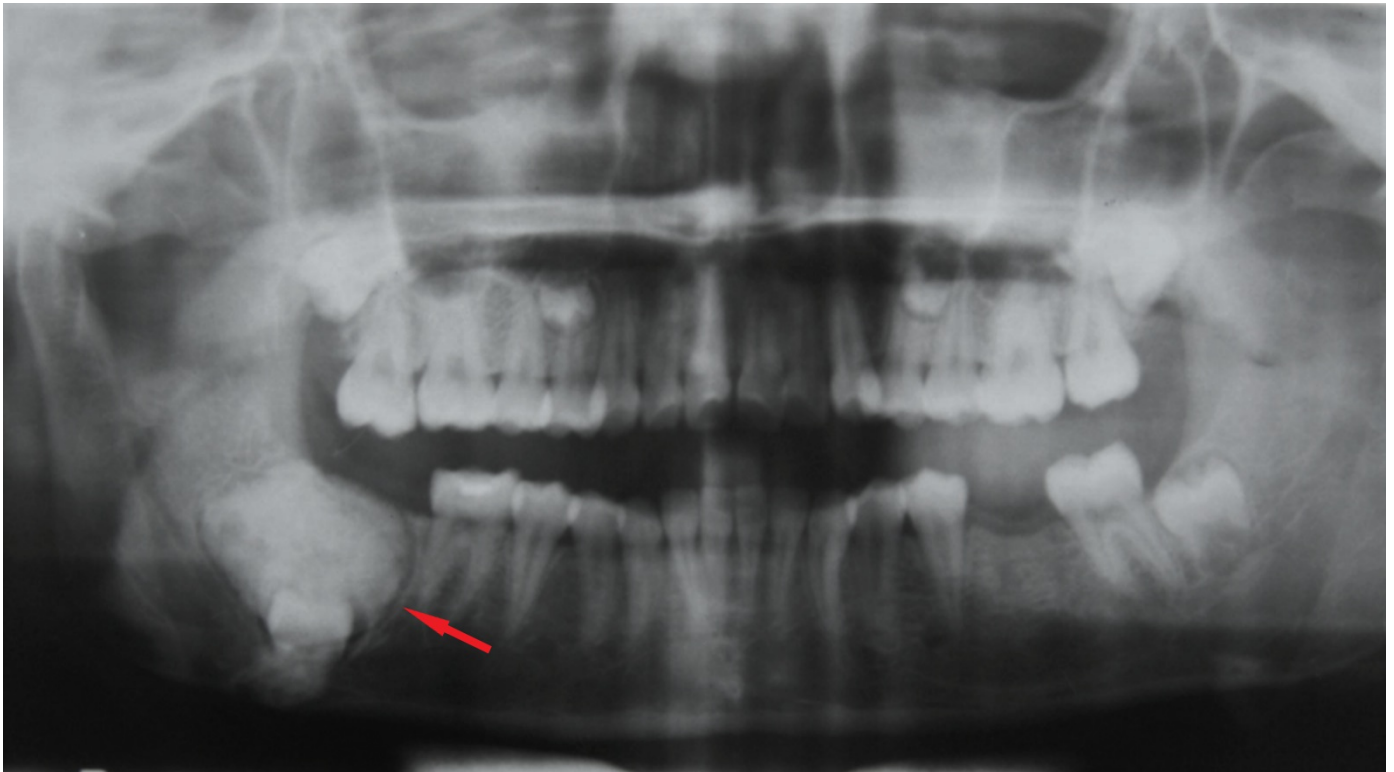

Diagnosis

Odontoma

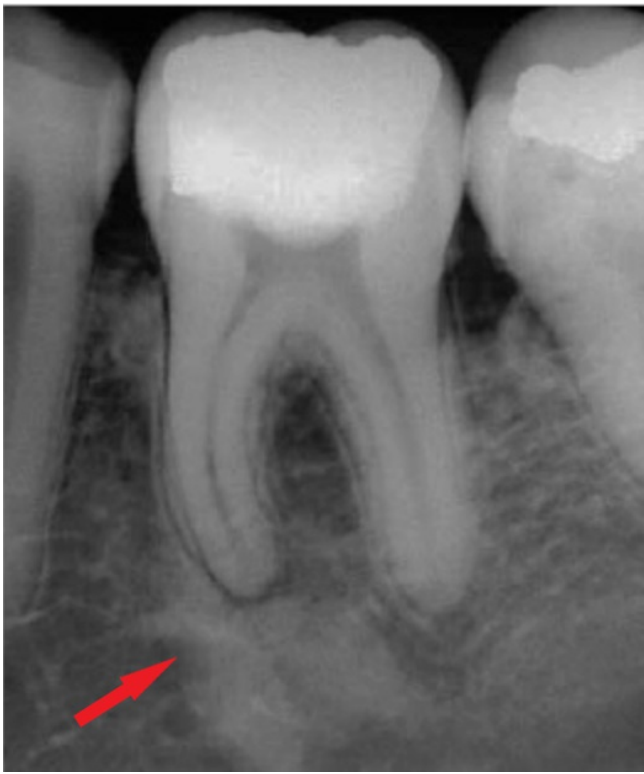

Diagnosis

Condensing Osteitis

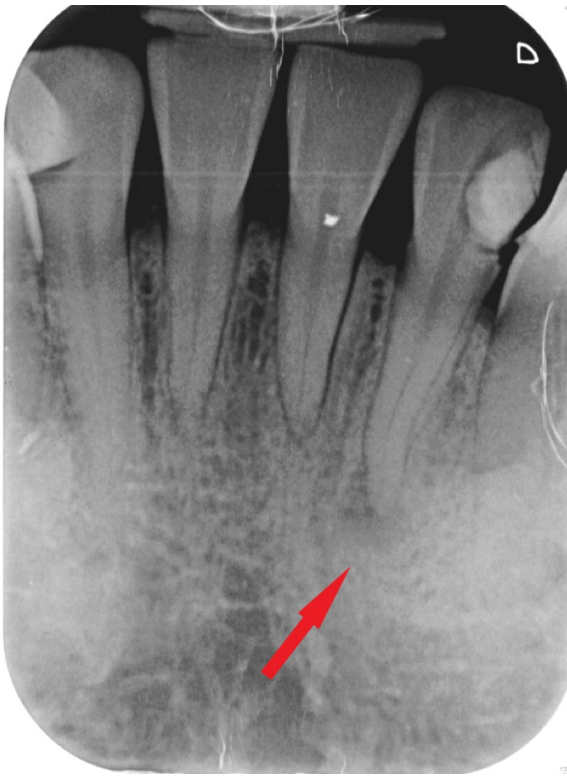

Diagnosis

Apical Rarefying Osteitis

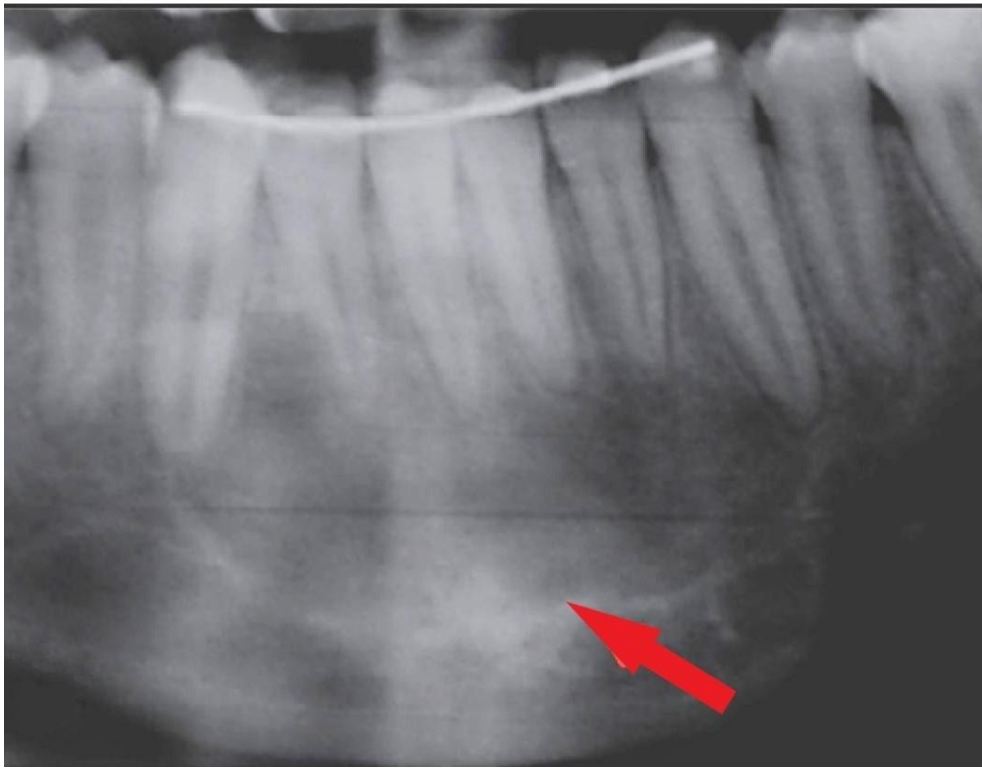

Diagnosis

Simple Bone Cavity

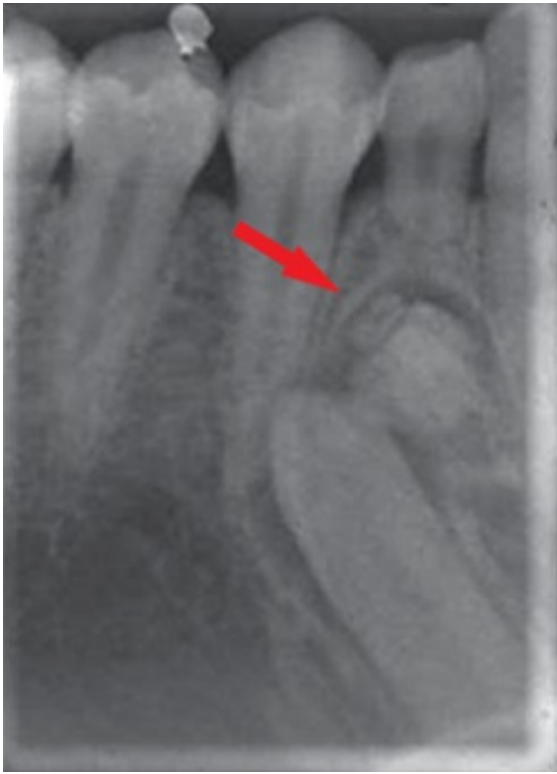

Diagnosis

Odontoma

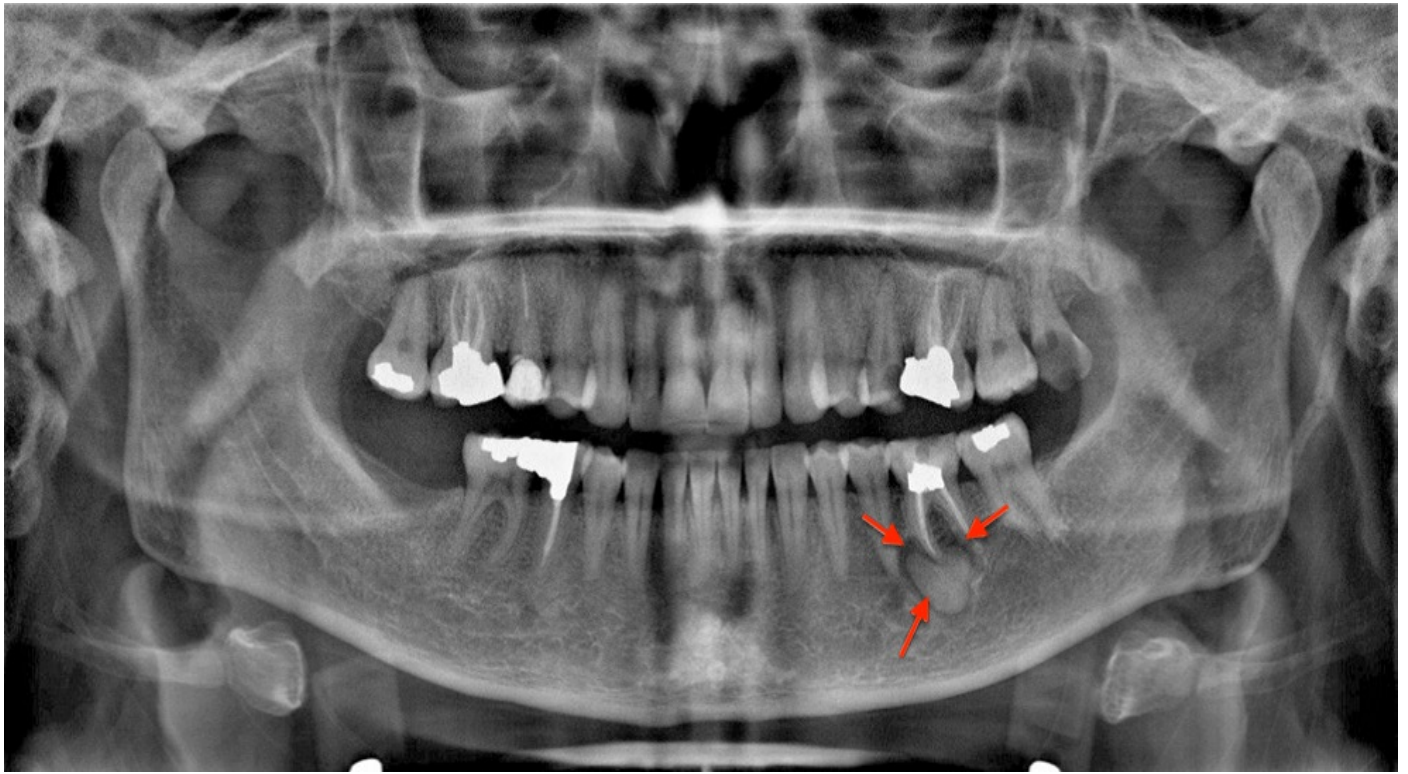

Diagnosis

Periapical Osseous Dysplasia

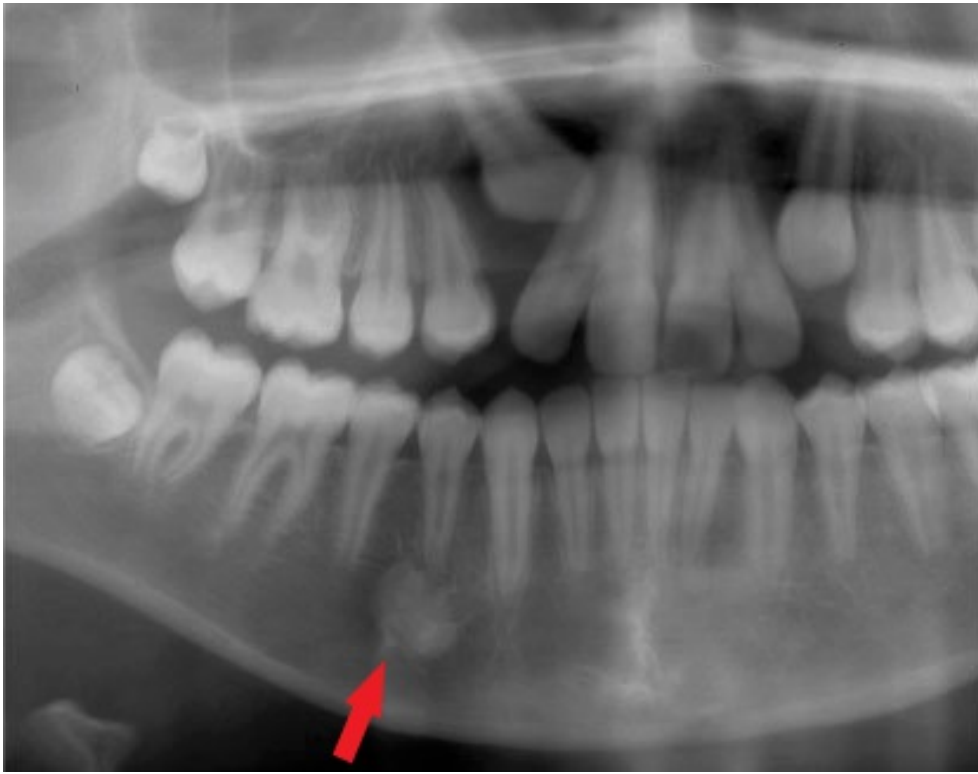

Diagnosis

Dense Bone Island

Image Credits:

1. Case courtesy taken from <http://www.eurorad.org/eurorad/case.php?id=11761>. Licensed under CC BY NC-SA 4.0
2. Thistle Barba, Lucía, Muela Campos, Daniela, Nevárez Rascón, Martina M, Ríos Barrera, Víctor A, & Nevárez Rascón, Alfredo. (2016). Descriptive aspects of the odontoma: review of the literature. *Mexican Dental Journal*, 20 (4), 272-276. <https://dx.doi.org/10.1016/j.rodex.2016.11.009>. Licensed under CC-BY-NC 4.0.
3. Consolaro, Alberto, & Consolaro, Renata Bianco. (2012). Advancements in the knowledge of induced tooth movement: idiopathic osteosclerosis, cortical bone and orthodontic movement. *Dental Press Journal of Orthodontics*, 17(4), 12-16. <https://dx.doi.org/10.1590/S2176-94512012000400004>. Licensed under CC-BY-NC 4.0.
4. Poletto, Cesar Augusto Rodenbusch, Itiberê, Claudinéia, Ignácio, Sérgio Aparecido, Kuriki, Lucilia, Tanaka, Orlando Motohiro, & Camargo, Elisa. (2013). Could idiopathic osteosclerosis have correlations with palatally impacted maxillary canines?. *Brazilian Journal of Oral Sciences*, 12(2), 105-108. <https://dx.doi.org/10.1590/S1677-32252013000200007>. Licensed under CC-BY-NC 4.0.
5. Consolaro, Alberto, & Consolaro, Renata Bianco. (2012). Advancements in the knowledge of induced tooth movement: idiopathic osteosclerosis, cortical bone and orthodontic movement. *Dental Press Journal of Orthodontics*, 17(4), 12-16. <https://dx.doi.org/10.1590/S2176-94512012000400004>. Licensed under CC-BY-NC 4.0.
6. Mortazavi, H., Baharvand, M., Rahmani, S., Jafari, S., & Parvaei, P. (2015). Radiolucent rim as a possible diagnostic aid for differentiating jaw lesions. *Imaging science in dentistry*, 45(4), 253-61. Licensed CC BY-NC 3.0.
7. Daviet-Noual, V., Ejeil, A. L., Gossio, C., Moreau, N., & Salmon, B. (2017). Differentiating early stage florid osseous dysplasia from periapical endodontic lesions: a radiological-based diagnostic algorithm. *BMC oral health*, 17(1), 161. doi:10.1186/s12903-017-0455-5. Licensed under CC by 4.0.
8. Battisti, Maíra de Paula Leite, Soares, Mariana Quirino Silveira, Rubira, Cássia Maria Fischer, Bullen, Izabel Regina Fischer Rubira de, Lauris, José Roberto Pereira, & Damante, José Humberto. (2018). Assessment of spontaneous resolution of idiopathic bone cavity. *Journal of Applied Oral Science*, 26, e20170288. Epub May 07, 2018. <https://dx.doi.org/10.1590/1678-7757-2017-0288>. Licensed under CC-BY-NC 4.0.
9. Valladares, Carla Peixoto, Israel, Mônica Simões, Noletto, José Wilson, Braga, Cícero Luiz Souza, Lourenço, Simone de Queiroz Chaves, & Dias, Eliane Pedra. (2008). Cisto ósseo simples em pacientes sob tratamento ortodôntico: relato de dois casos. *Revista Dental Press de Ortodontia e Ortopedia Facial*, 13(2), 132-137. <https://dx.doi.org/10.1590/S1415-54192008000200015>. Licensed under CC-BY-NC 4.0.
10. Guimarães, E. P., Pedreira, F. R., Jham, B. C., de Carli, M. L., Pereira, A. A., & Hanemann, J. A. (2013). Clinical management of suppurative osteomyelitis, bisphosphonate-related osteonecrosis, and osteoradionecrosis: report of three cases and review of the literature. *Case reports in dentistry*, 2013, 402096. Licensed under CC by 4.0.
11. Caroline Berglund, Karin Ekströmer, and Jahan Abtahi, "Primary Chronic Osteomyelitis of the Jaws in Children: An Update on Pathophysiology, Radiological Findings, Treatment Strategies, and Prospective Analysis of Two Cases," *Case Reports in Dentistry*, vol. 2015, Article ID 152717, 12 pages, 2015. <https://doi.org/10.1155/2015/152717>. Licensed under CC by 3.0.