

Chest imaging atlas (TEST FIXTURE)

TEST FIXTURE — synthetic structural document for automated tests. Not a medical reference.

Figure 1: Chest X-ray showing a right-sided pneumothorax (synthetic image).

Figure 2: CT chest showing a right-sided pneumothorax (synthetic image).

Figure 3: Abdominal X-ray showing dilated small bowel loops (synthetic image).

Figure 4: Chest X-ray: no evidence of pneumothorax (synthetic image).

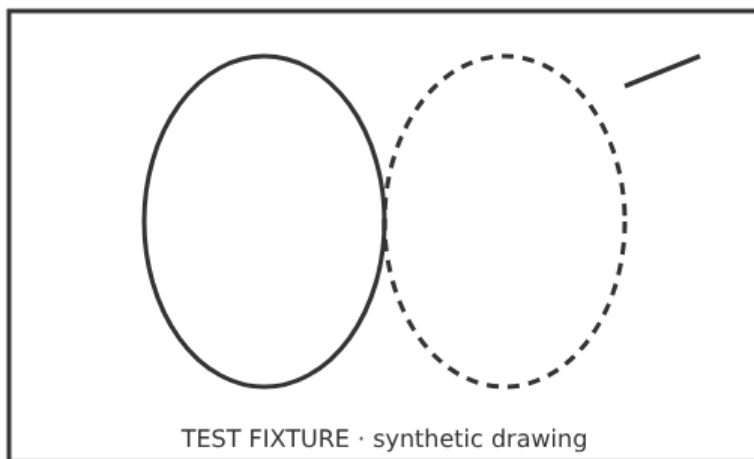

Figure 5: Chest X-ray appearance of a tension pneumothorax (artist's illustration).

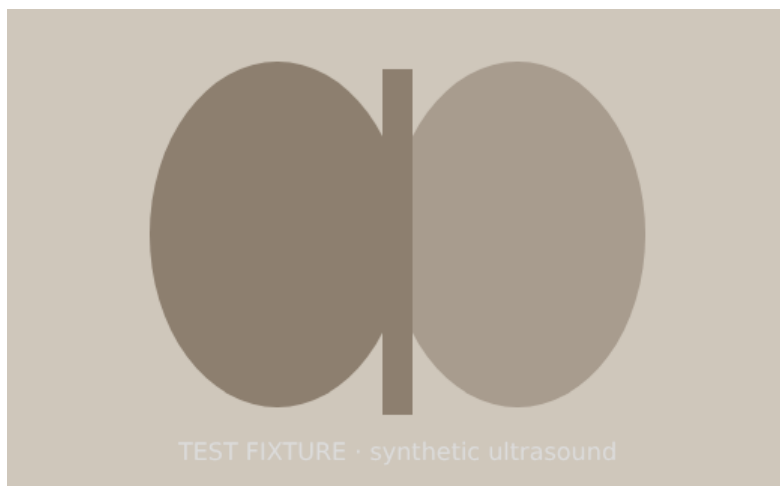

Figure 6: Ultrasound of the chest showing the lung point of a pneumothorax (synthetic image).



الشكل 7: صورة أشعة سينية للصدر تُظهر استرواح الصدر في الجهة اليمنى (صورة اصطناعية).

Figure 8: Follow-up chest X-ray after chest drain insertion: resolved pneumothorax (synthetic image).

Figure 9: Chest X-ray of a child showing a left pneumothorax (synthetic image).

Figure 10: Chest X-ray and CT side by side; the CT shows a small pneumothorax (synthetic image).