

G5 Marked Question Bank

TEST FIXTURE - synthetic structural document for automated tests. Not a medical reference.

1. Where is the tenderness classically located in acute appendicitis?
 - A. Murphy's point
 - B. McBurney's point ✓
 - C. Kehr's point
 - D. Castell's point
2. Which imaging test is first-line in children with suspected appendicitis?
 - A. Ultrasound *
 - B. CT abdomen
 - C. MRI pelvis
 - D. Plain abdominal X-ray
3. Which clinical sign is associated with acute cholecystitis?
 - A. Murphy's sign
 - B. Psoas sign
 - C. Obturator sign
 - D. Rovsing's sign Answer: A

4. What does the image below show?

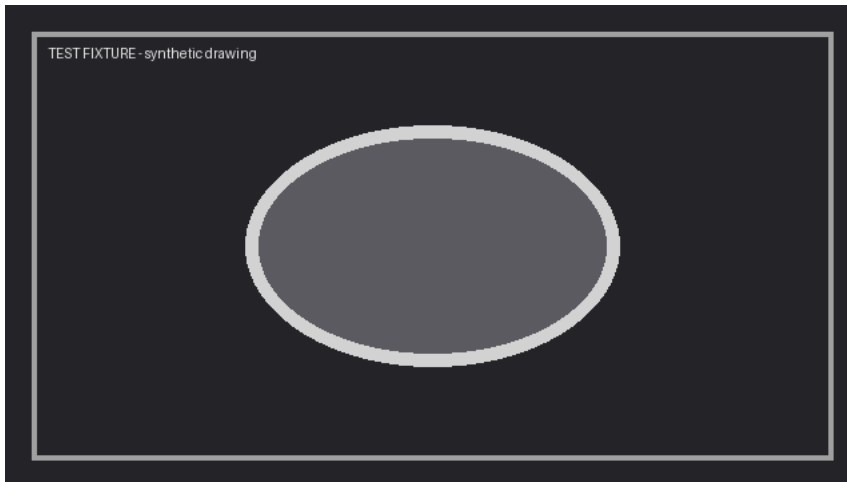

Figure 1: Ultrasound of an inflamed appendix (synthetic TEST FIXTURE drawing).

- A. Inflamed appendix
- B. Gallstones
- C. Kidney stone
- D. Normal bowel loop

Answers

1. B 2. A 4. A