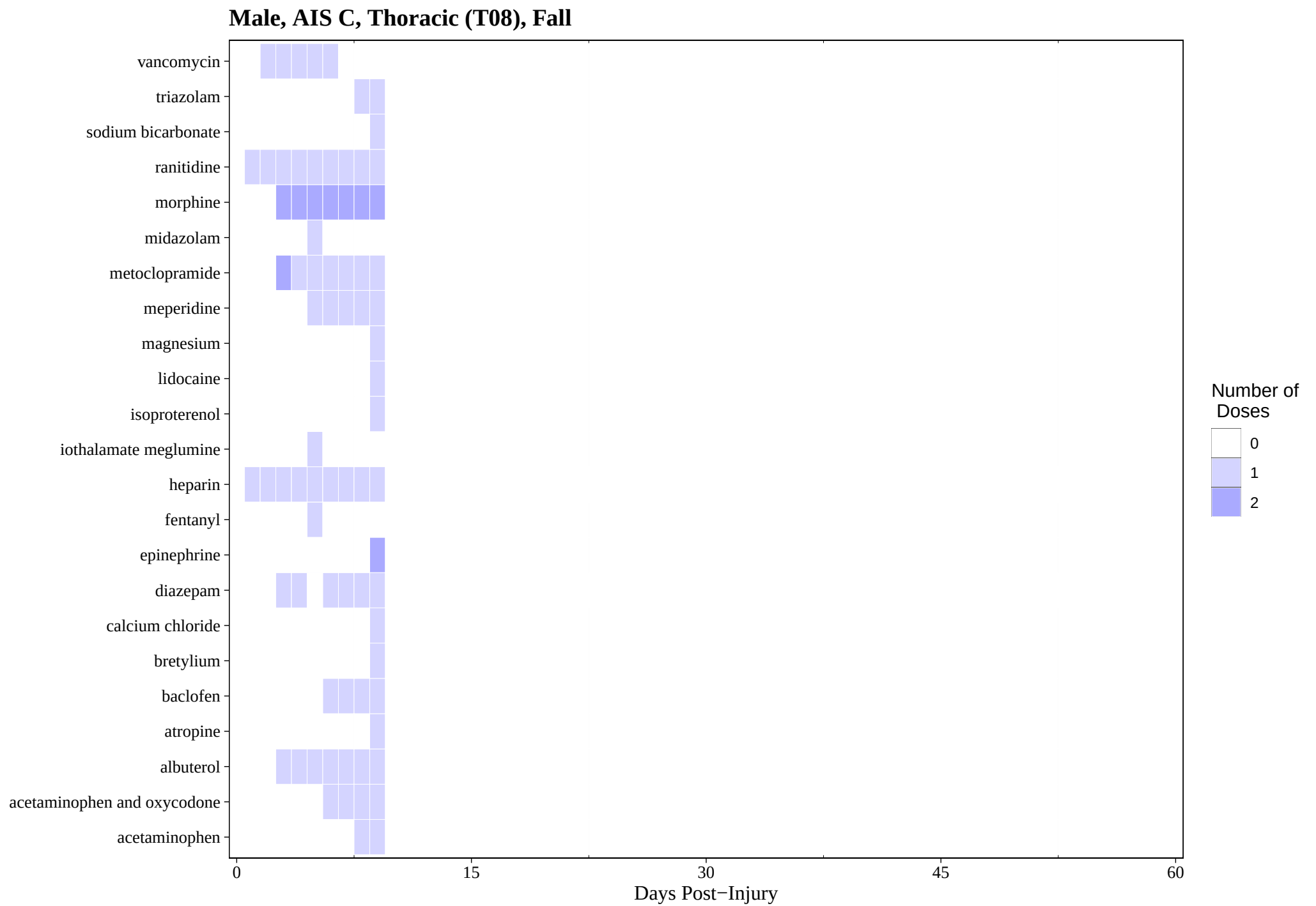
Male, AIS C, Thoracic (T08), Fall
vancomycin
triazolam
sodium bicarbonate
ranitidine
morphine
midazolam
metoclopramide
meperidine
magnesium
lidocaine
isoproterenol
iothalamate meglumine
heparin
fentanyl
epinephrine
diazepam
calcium chloride
bretylium
baclofen
atropine
albuterol
acetaminophen and oxycodone
acetaminophen
0
15
30
45
60
Days Post−Injury
Number of Doses
0
1
2