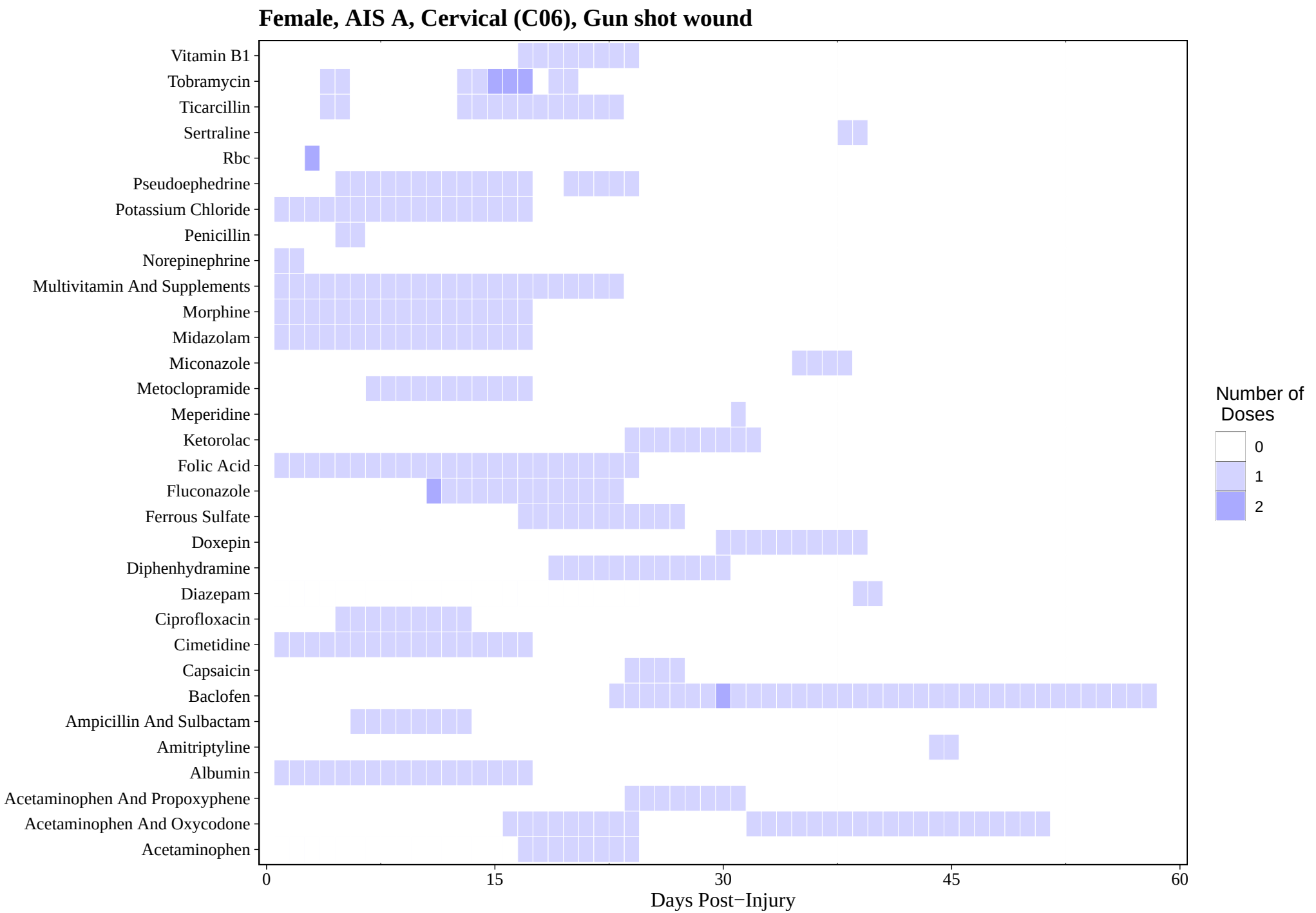
Female, AIS A, Cervical (C06), Gun shot wound
Vitamin B1
Tobramycin
Ticarcillin
Sertraline
Rbc
Pseudoephedrine
Potassium Chloride
Penicillin
Norepinephrine
Multivitamin And Supplements
Morphine
Midazolam
Miconazole
Metoclopramide
Meperidine
Ketorolac
Folic Acid
Fluconazole
Ferrous Sulfate
Doxepin
Diphenhydramine
Diazepam
Ciprofloxacin
Cimetidine
Capsaicin
Baclofen
Ampicillin And Sulbactam
Amitriptyline
Albumin
Acetaminophen And Propoxyphene
Acetaminophen And Oxycodone
Acetaminophen
0
15
30
45
60
Days Post−Injury
Number of Doses
0
1
2