



Image
Encoder

$$B \times K \times D$$

[CLS]

Text
Encoder

$$B \times |Q| \times D$$

[CLS]

FLaS

Factorized Latent
Similarity Matrix



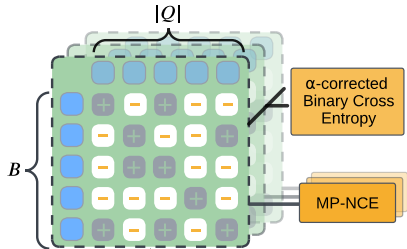

+ The heart is mildly enlarged

+ Mild cardiomegaly

+ Right lower lobe consolidation

- Evidence of intrathoracic malignancy

- Volume loss in the left lower lobe

⋮

- There is bone fractures