

CARDIOLOGY DIAGNOSTIC CENTER - 12 LEAD ECG REPORT

Patient: Harold Finch Age: 59 Sex: Male Date: 2026-08-10

Heart Rate: 72 bpm PR Interval: 160 ms QRS Duration: 88 ms QT/QTc: 390/420 ms

Rhythm: Normal Sinus Rhythm. No acute ST-T elevation or depression.



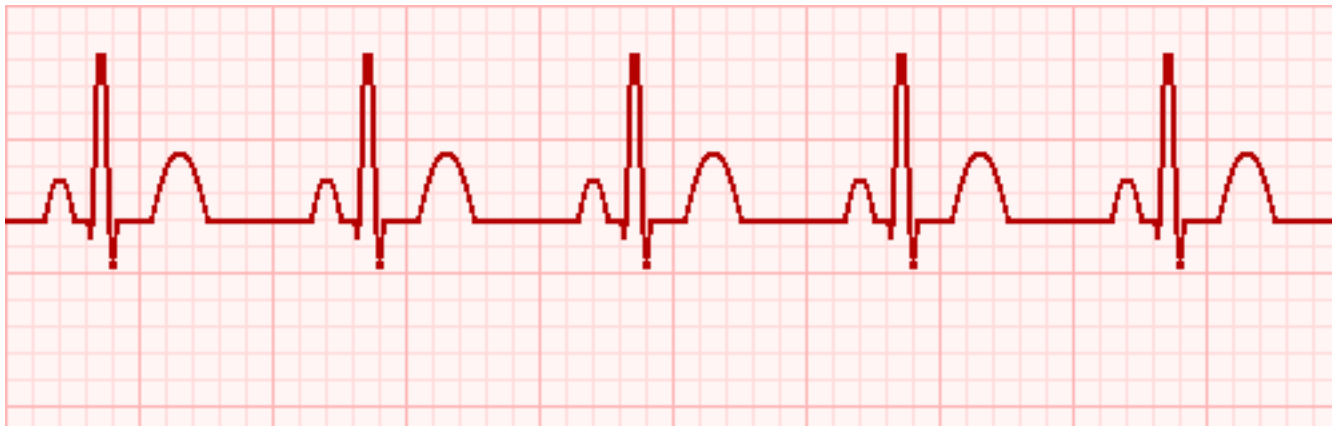

Conclusion: Normal 12-Lead Electrocardiogram.

Reporting Cardiologist: Dr. H. Vance, MD, DM