# ECHOCARDIOGRAPHY REPORT (TTE)

Patient: Bruce Wayne Age: 46 M Date: 2026-08-14

LVEF: 60% LVEDD: 46 mm LVESD: 28 mm LA Diameter: 34 mm

Findings: Normal left ventricular size and systolic function. No regional wall motion abnormality. Valves structurally normal.



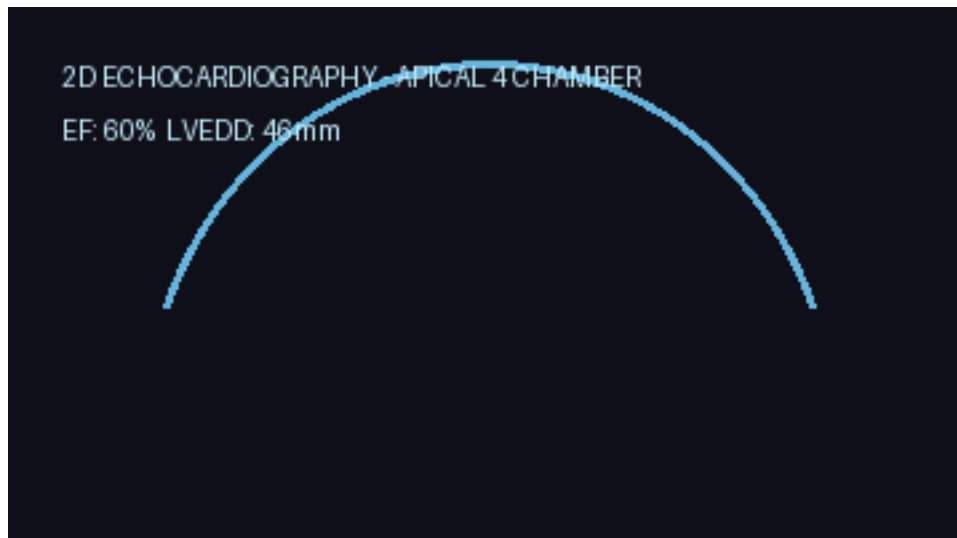

Impression: Normal Transthoracic Echocardiogram. Normal LV Systolic Function.