

BRAIN TUMOR MRI SEGMENTATION REPORT

SIC Capstone 2026 -- BraTS 2023 Deep Learning Analysis

CASE INFORMATION

Patient / Case ID:	BraTS-GLI-2026
Report Timestamp:	05/09/2026 16:06:47
Inference Execution Time:	0.45 s
Voxel Spacing Resolution:	1.00 x 1.00 x 1.00 mm
Matrix Volume Dimensions:	240 x 240 x 155 voxels
Diagnostic Finding:	POSITIVE - TUMOR REGIONS DETECTED

VOLUMETRIC MEASUREMENT TABLE

Subregion	Voxels	Volume (cm3)	Brain Volume %
Whole Tumor (WT)	192,769	192.769 cm3	2.1592%
Tumor Core (TC)	78,081	78.081 cm3	0.8746%
Necrotic Core (NCR)	31,059	31.059 cm3	0.3479%
Enhancing Tumor (ET)	47,022	47.022 cm3	0.5267%
Peritumoral Edema (ED)	114,688	114.688 cm3	1.2846%

3-VIEW MRI ORTHOGONAL SEGMENTATION VIEWER



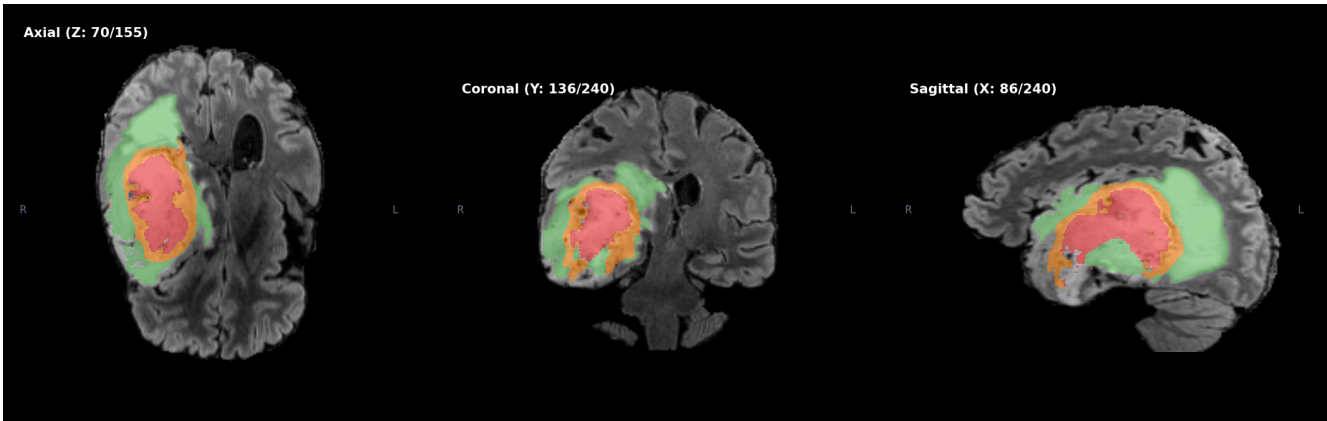

CLINICAL DISCLAIMER:

- This report is automatically generated by AI for academic research (SIC Capstone 2026).
- Not intended as a sole basis for clinical diagnosis or treatment planning.