

EXPLAINABLE MEDICAL AI DIAGNOSTIC REPORT

Automated Chest X-Ray Screening for Pneumonia Detection with Visual Explanations

Patient Name:	John Doe	Report Date:	2026-07-03 00:35:27
Diagnostic ID:	REC-#6	Model Version:	PneumoniaCNN v1.0.0

AI DIAGNOSTIC RESULT: PNEUMONIA
Probabilities — Pneumonia: 50.71% | Normal: 49.29%

Confidence score: 50.71%
Analysis Processing Time: 41.00 seconds

IMAGE FINDINGS & EXPLAINABLE AI ANALYSIS

Original Chest X-Ray



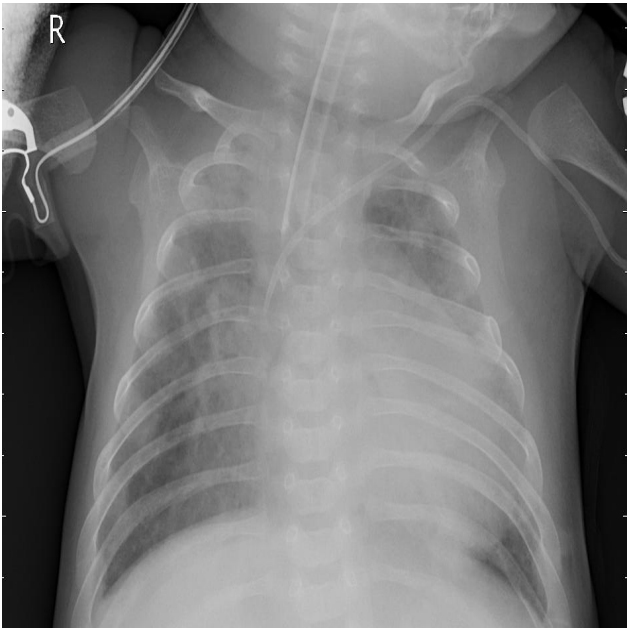

Grad-CAM Localization Heatmap



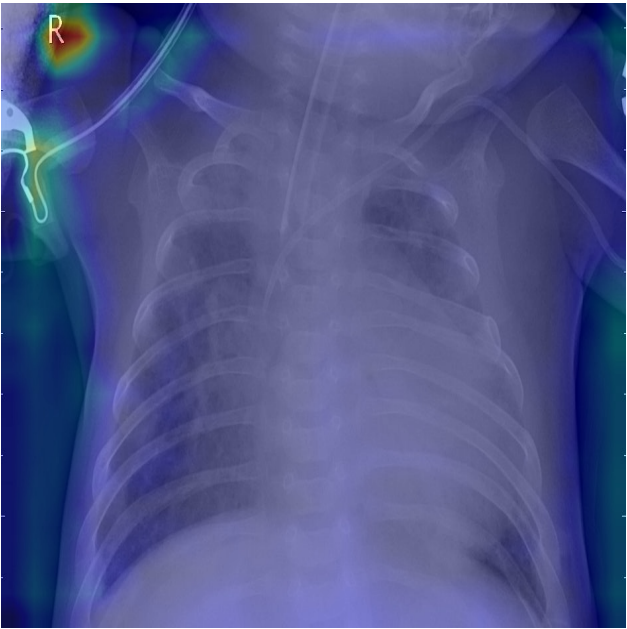

AI DIAGNOSTIC FINDINGS CHECKLIST

✓ Lung Opacity: The model detected areas of increased density in pulmonary fields.

✓ Lower Lobe Abnormalities: Focal densities and consolidations localized in the lobes.

✓ High Density Infiltrates: Fluid density regions detected, strongly shifting probability values.

Visual Explanation Summary: The AI model identified localized regions of high density and opacity, highlighted by the red/yellow regions in the Grad-CAM heatmap above. These patterns correspond to consolidated lung parenchyma and fluid infiltrates, which are standard clinical indicators of pneumonia infection.

Disclaimer: This diagnostic report was generated by an experimental Artificial Intelligence system. It is intended solely for educational, portfolio demonstration, and decision-support purposes. This report does NOT constitute a medical diagnosis. The findings and explanations should always be verified by a board-certified physician or radiologist.