



Q: AT WHAT AGE DOES THE 2ND PREMOLAR ERUPT?
A:10YRS

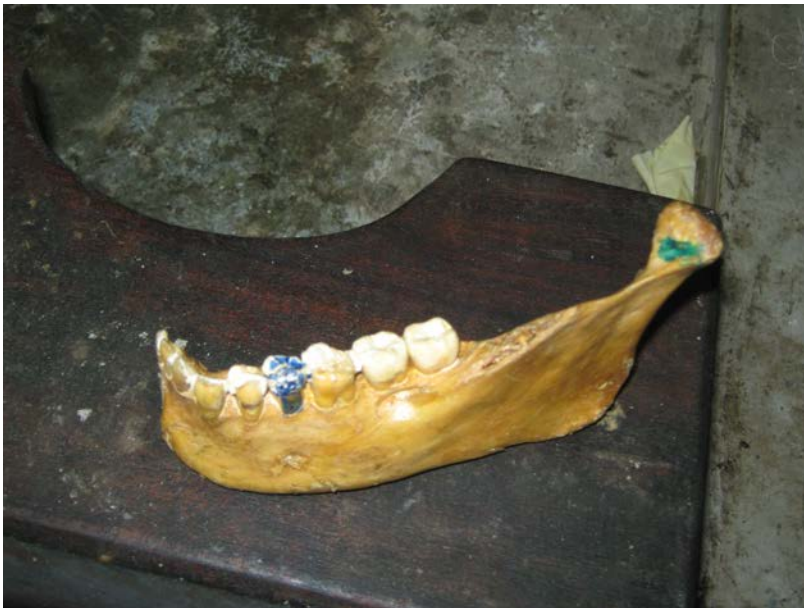

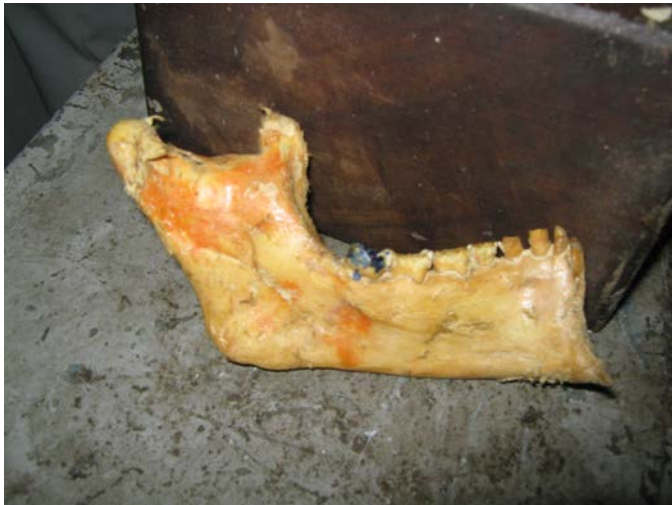

Q: WHEN DOES THE 3RD MOLAR ERUPT?
A: 17-25 YRS

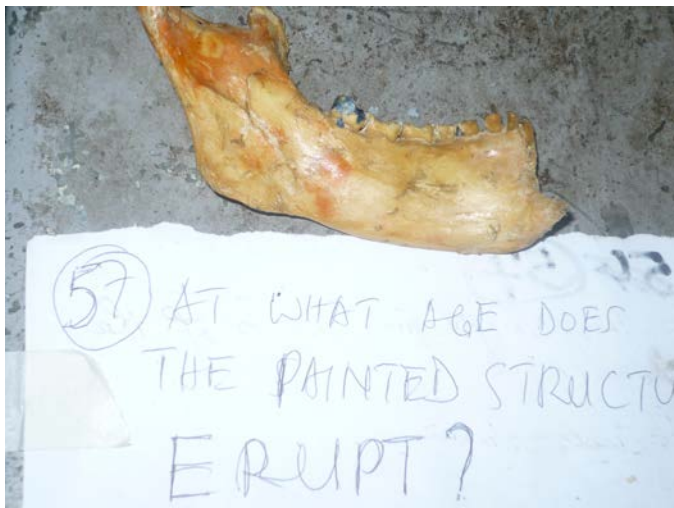

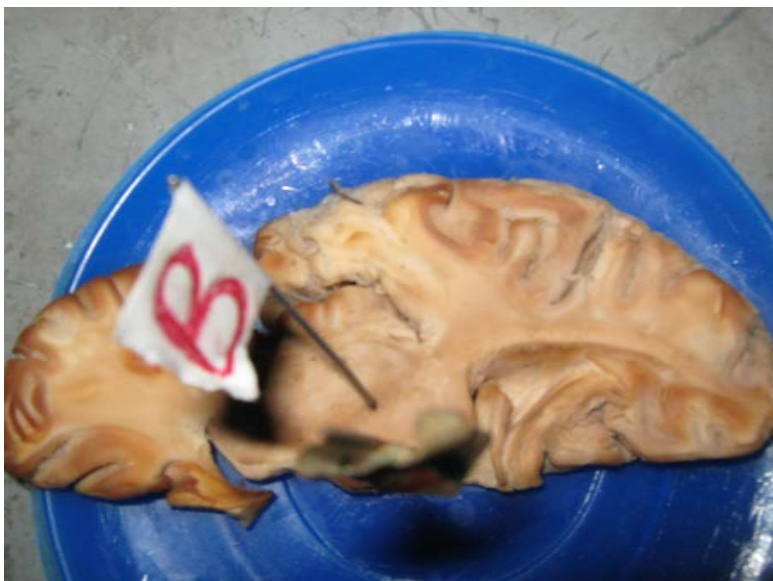

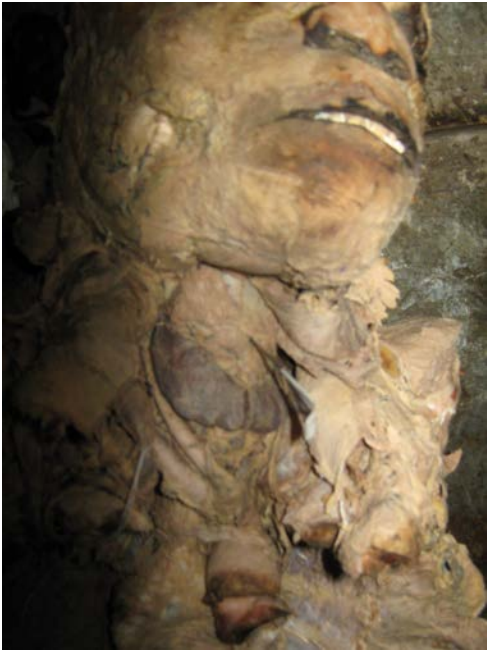

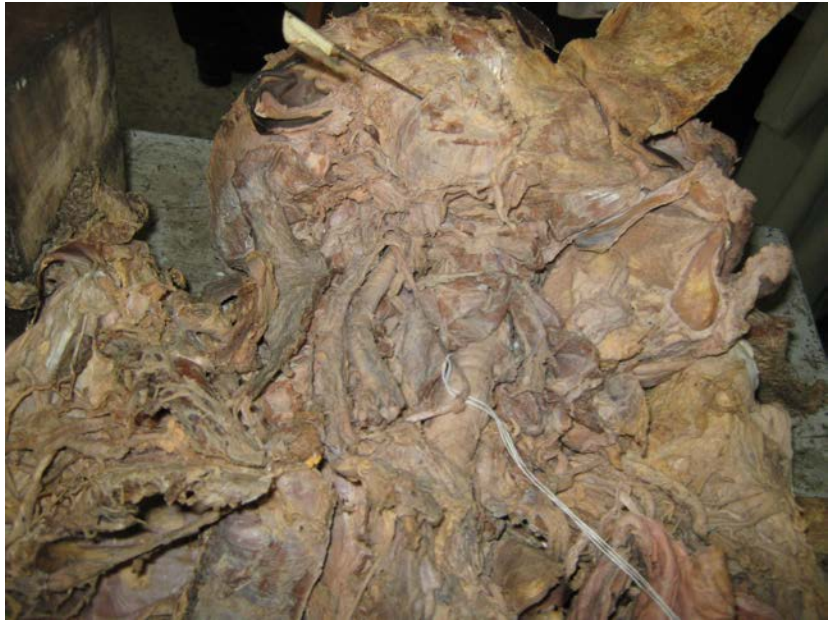

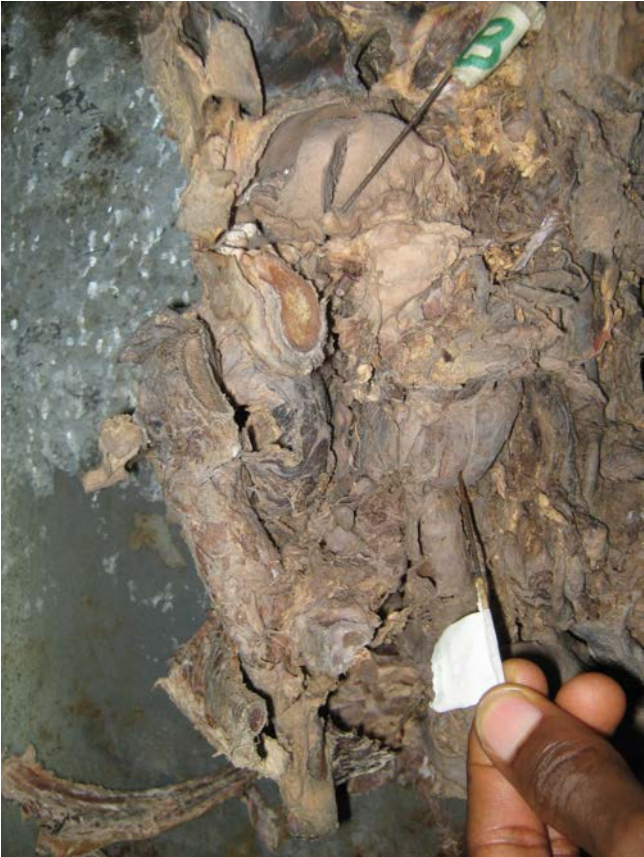

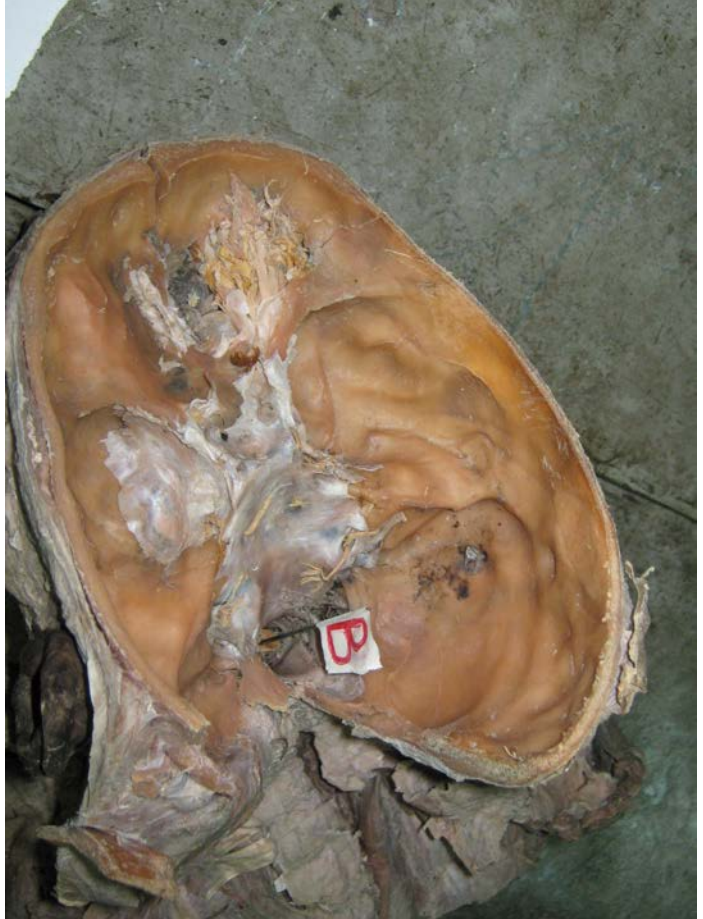

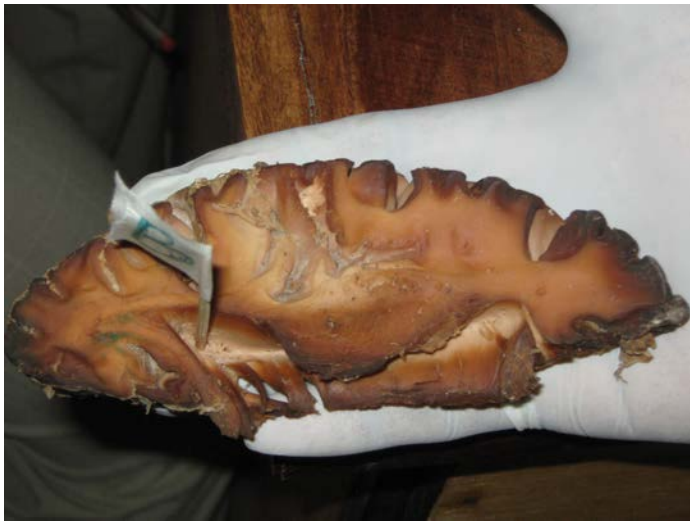

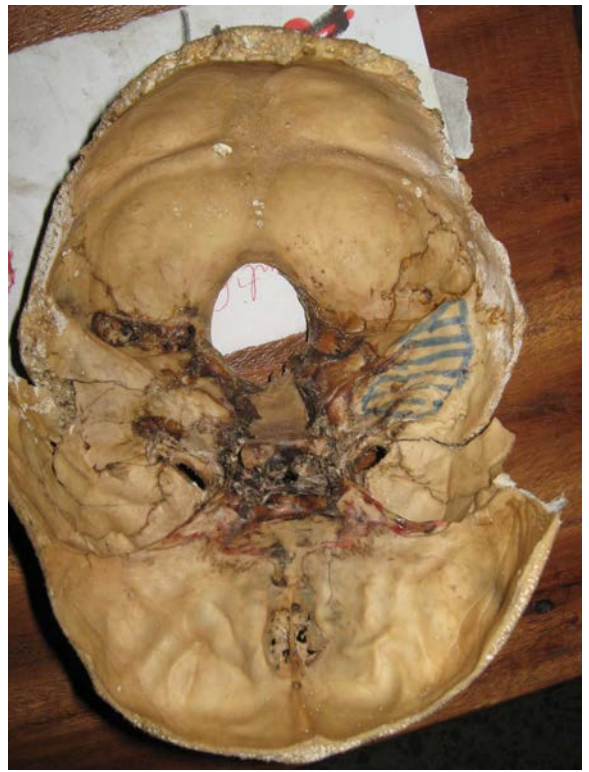

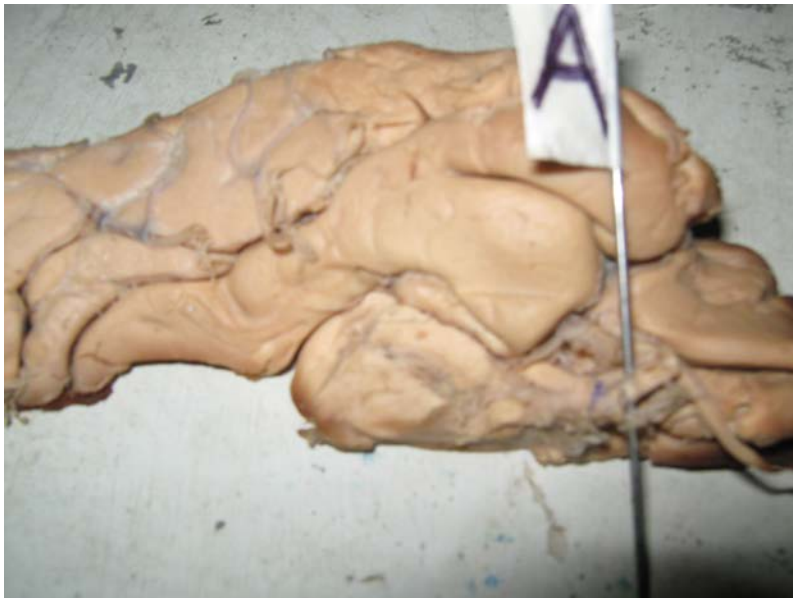

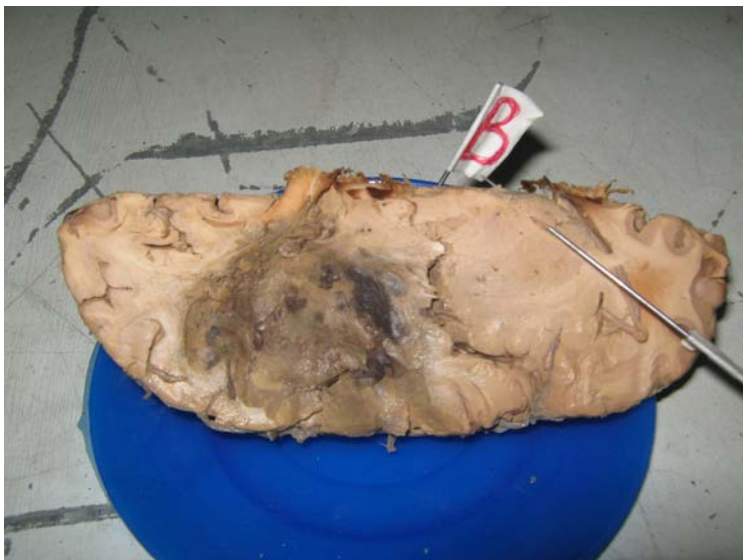

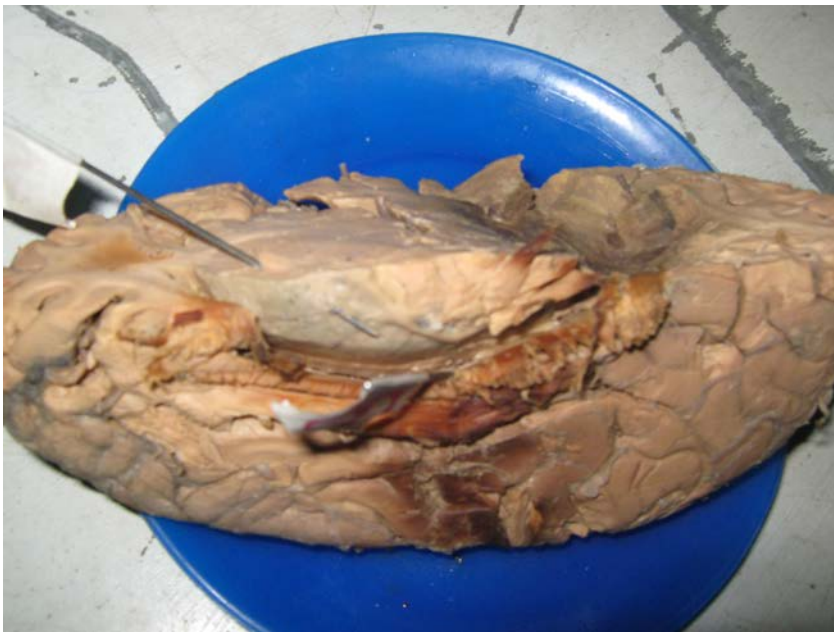

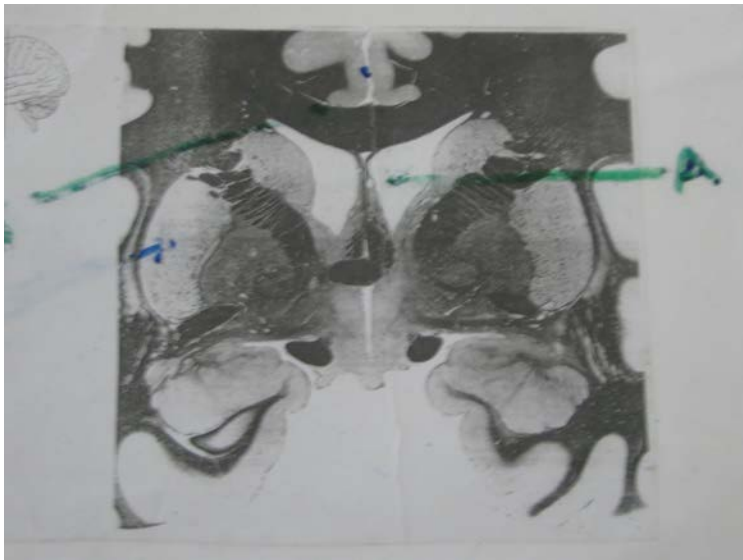

A:LATERAL VENTRICLE
B:CINGULATE GYRUS
AND CINGULUM
C:PUTAMEN



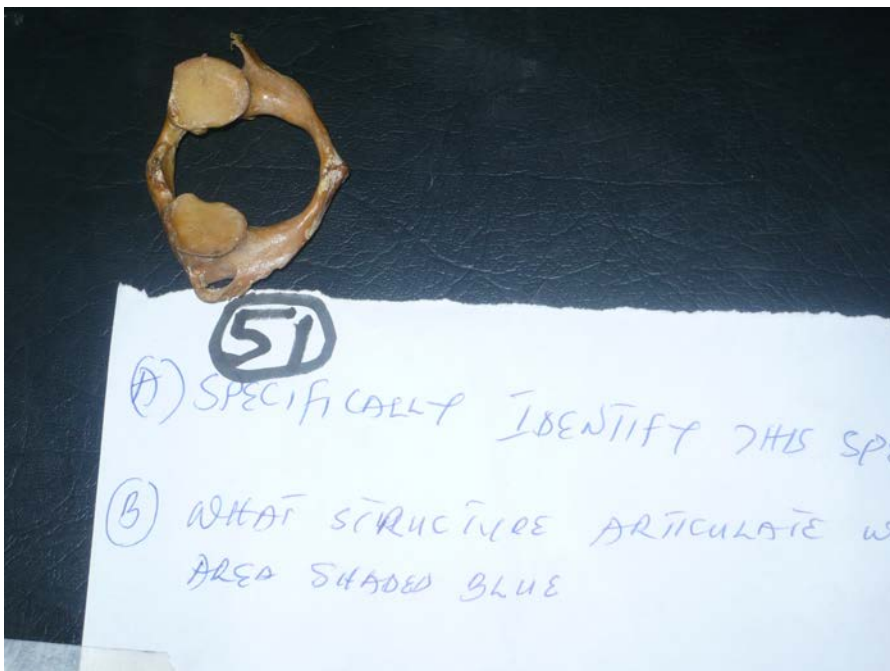

A. ATLAS VERTEBRAL
B. OCCIPITAL
CONDYLE

51
(A) SPECIFICALLY IDENTIFY THIS SP
(B) WHAT STRUCTURE ARTICULATE W
AREA SHADED BLUE



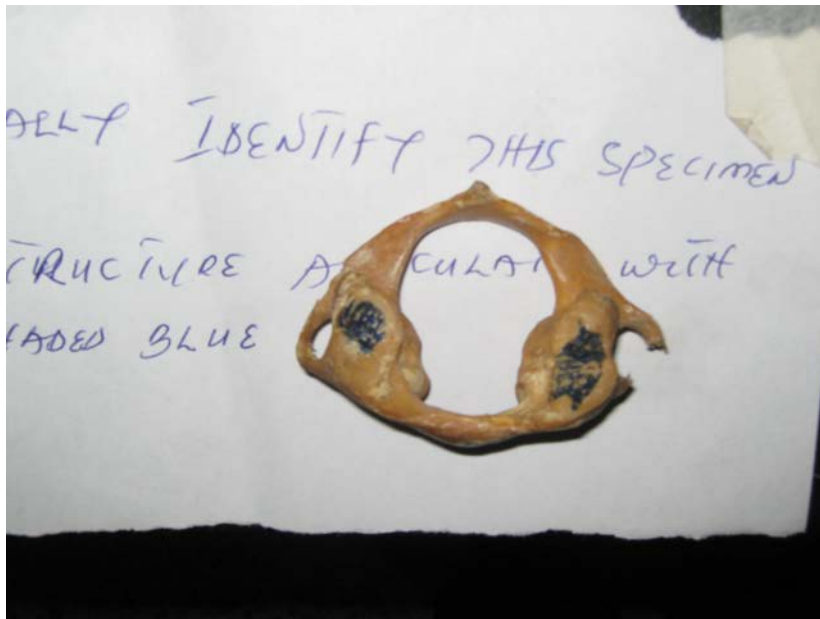

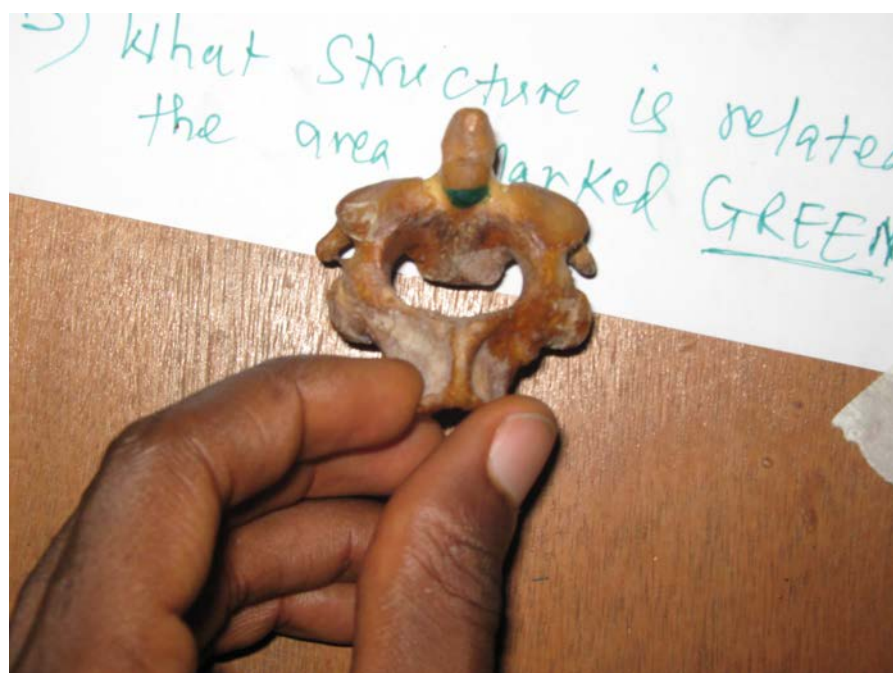

AAXIS
B.TRANSVERSE
LIGAMENT OF ATLAS



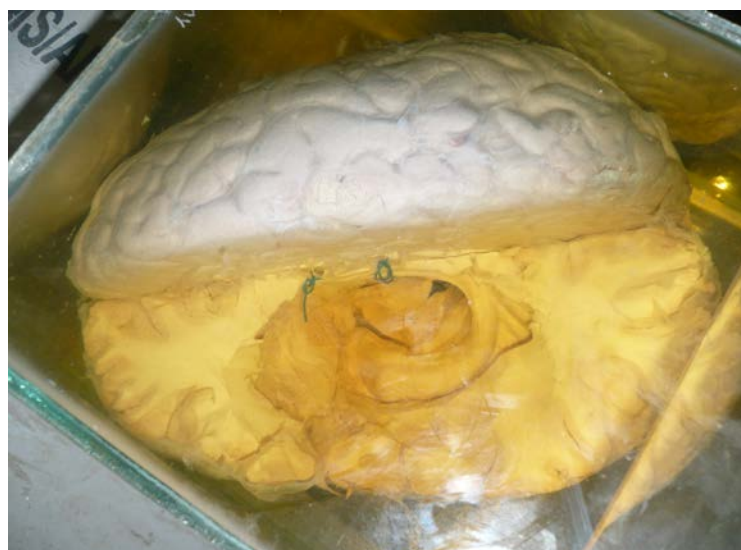

BODY OF FORRNIX, TRANSVERSE
SECTION



BUCCINATOR MM
BUCCAL BRANCH
OF TERMINAL
FACIAL NV



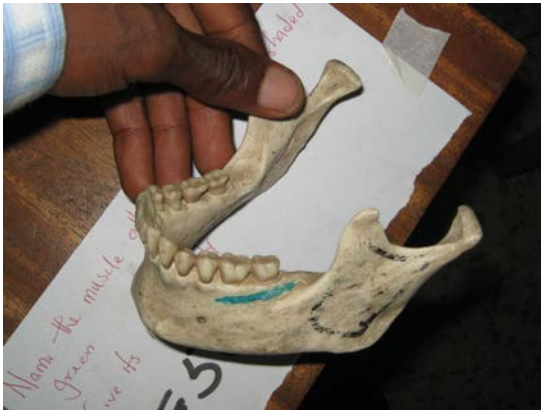

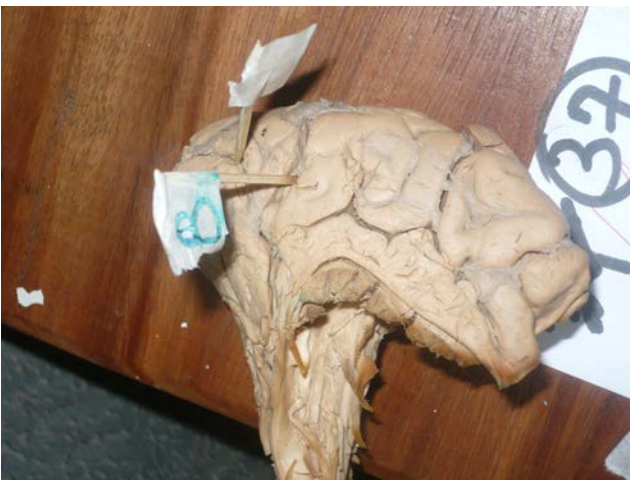

CALCARINE SULCUS
PREOCCIPITAL
SULCUS



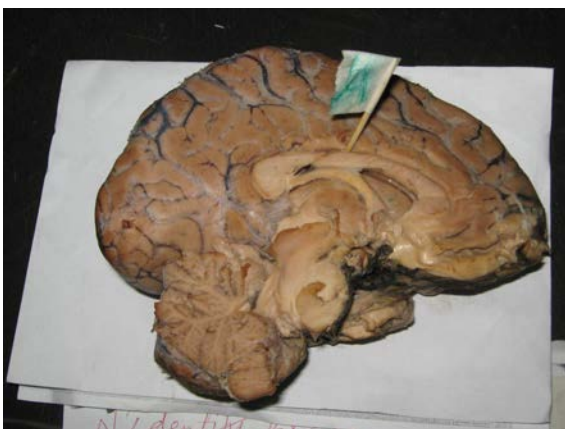

CALLOSAL SULCUS
CONTAINING ANT
CEREBRAL
ARTERY



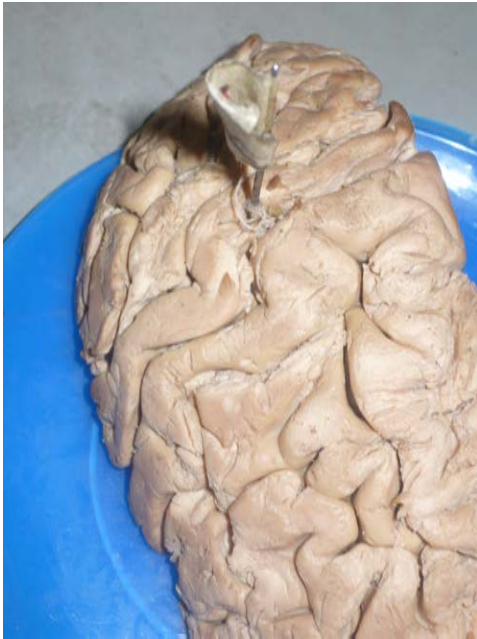

CENTRAL SULCUS, SUPEROLATERAL SURFACE



CERVICAL AND ATLAS VERTBRAL



CERVICAL VERTBRAE



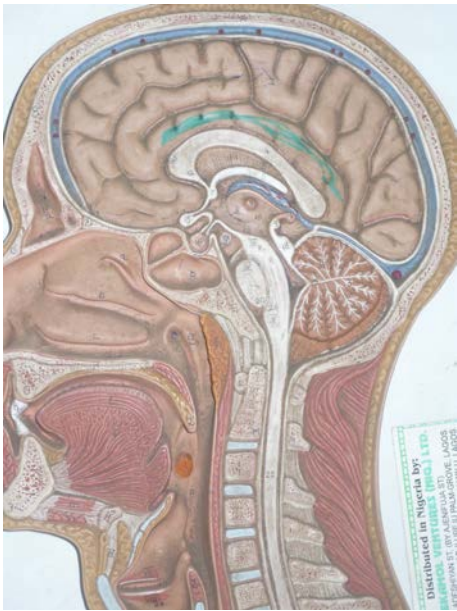

CINGULATE GYRUS INVOLVED IN EMOTION



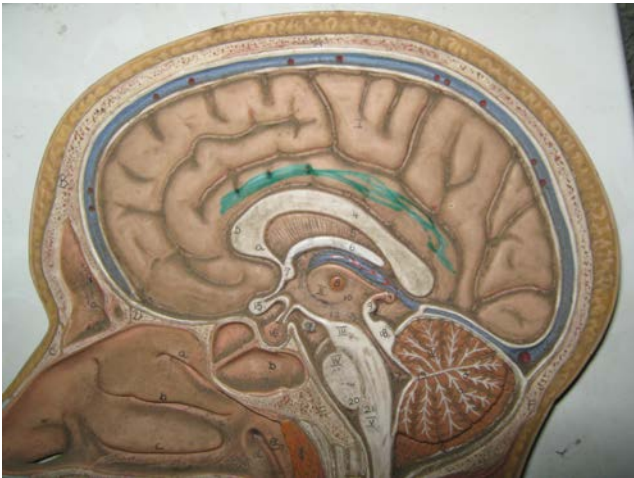

COMMON CAROTID A



COMMON CAROTID A



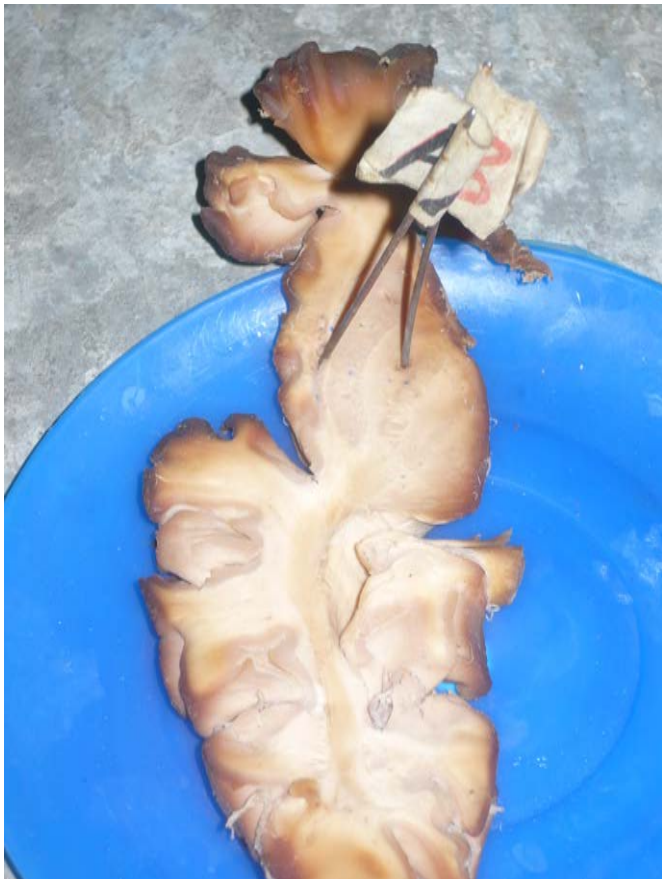

CLAUSTRUM AND GLOBUS PALLIDUS



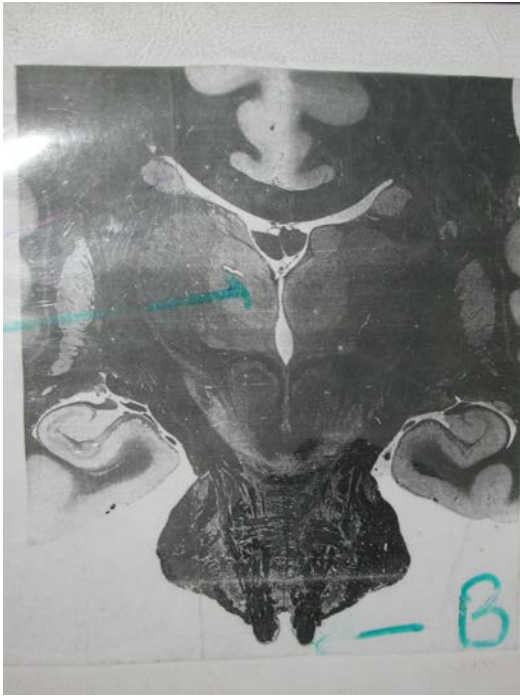

CORONAL SECTION OF CEREBRAL HEMISPHERE

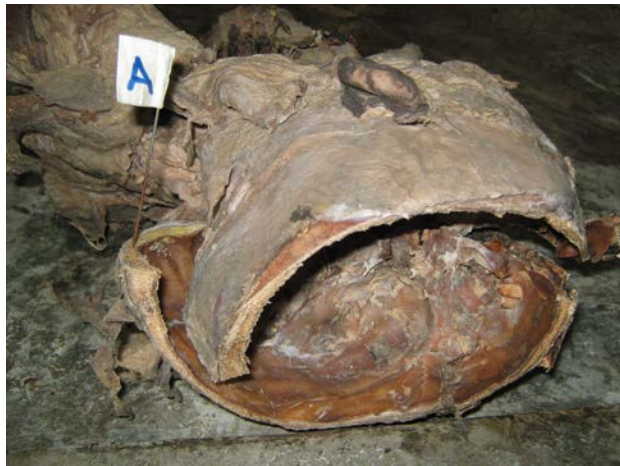

DIPLOE OF OCCIPITAL BONE



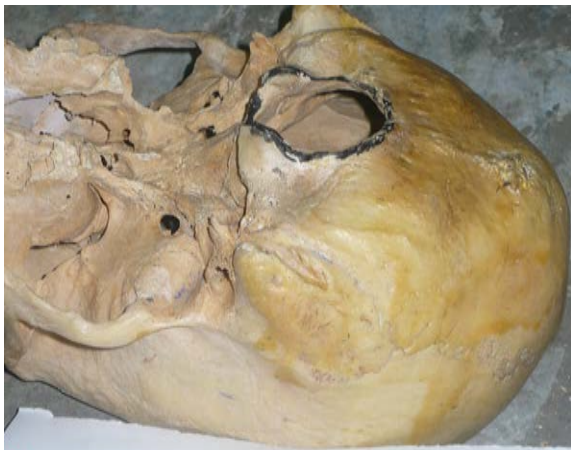

FORAMEN MAGNUM
LOWER PART OF
MEDULLA AND 3
MENINGES

A) Identify the structure
#45
Name 2 structures that
pass through its posterior



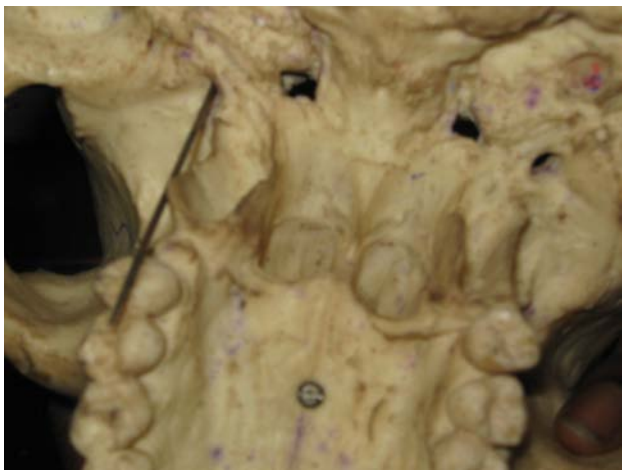

FORAMEN OVALE



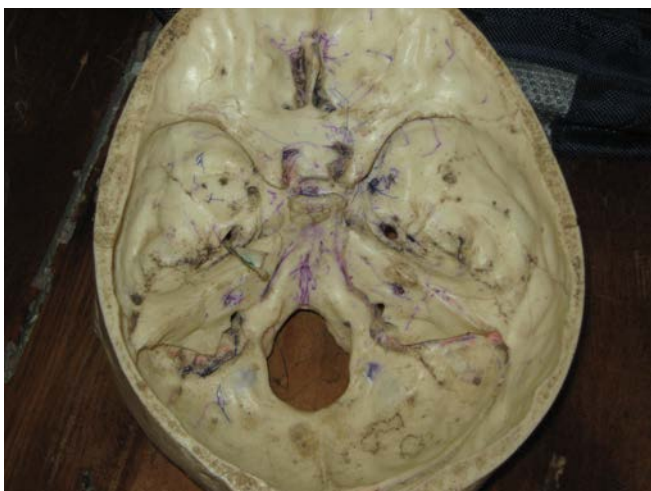

FORAMEN OVALE



GREATER HORN OF HYOID BONE



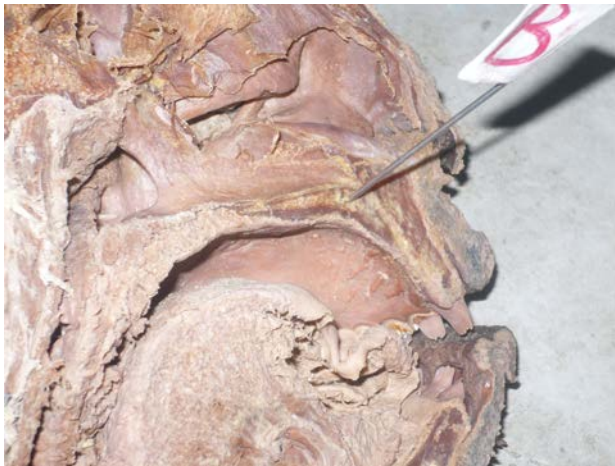

HARD PALATE
ORIGINATE
FROM
FRONTONASA
L
PROMINENCE



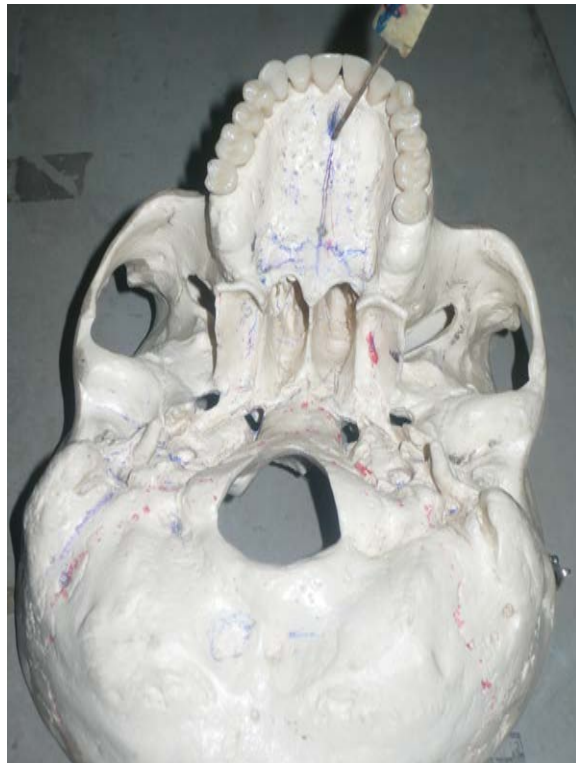

INCISIVE CANAL
GREATER
PALTER A,
NASOPALATINE
NV



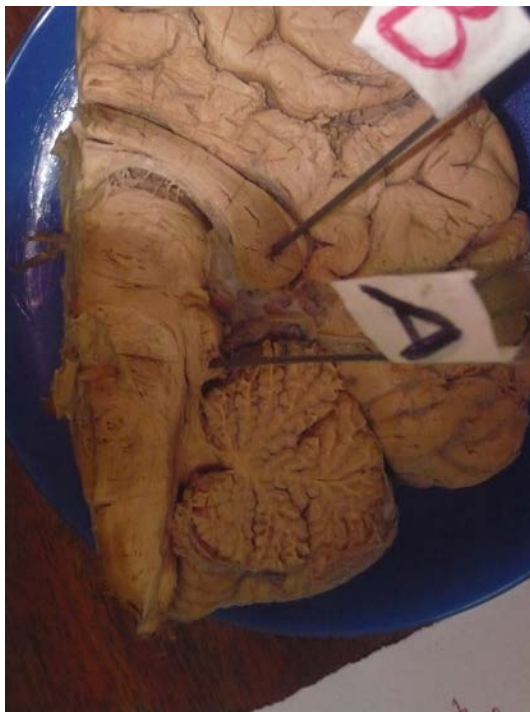

inf colliculus n splenium of corpus callosum, Supplied by pericallosal artery



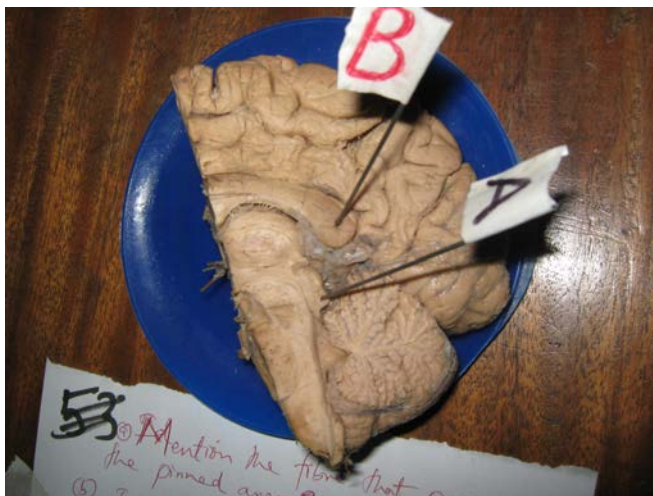

53 Q) Mention the fibres that the pinnal area...



lat pterygoid ,n, 1st pharyngeal arch

30 A) What structure is attached to the area marked BLACK
B) What is its embryological origin.



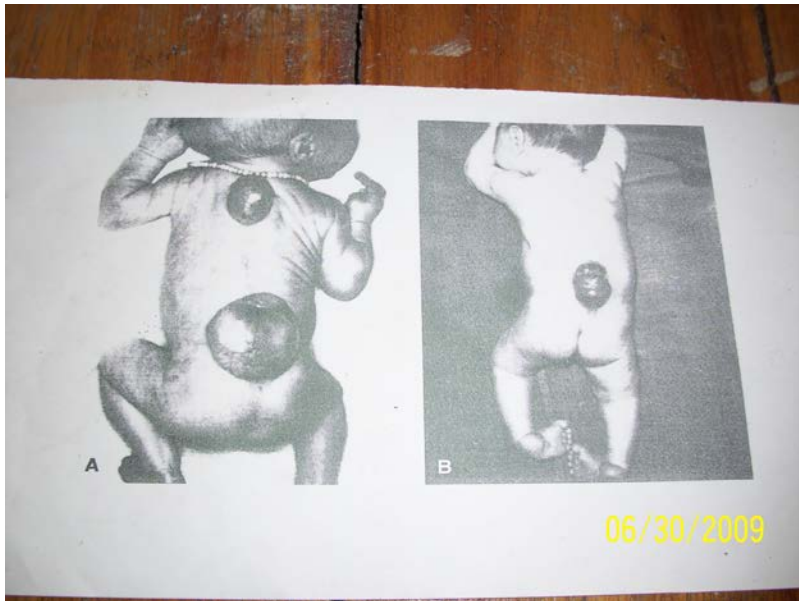

lumbar spina bifida cystica,neural tube defect



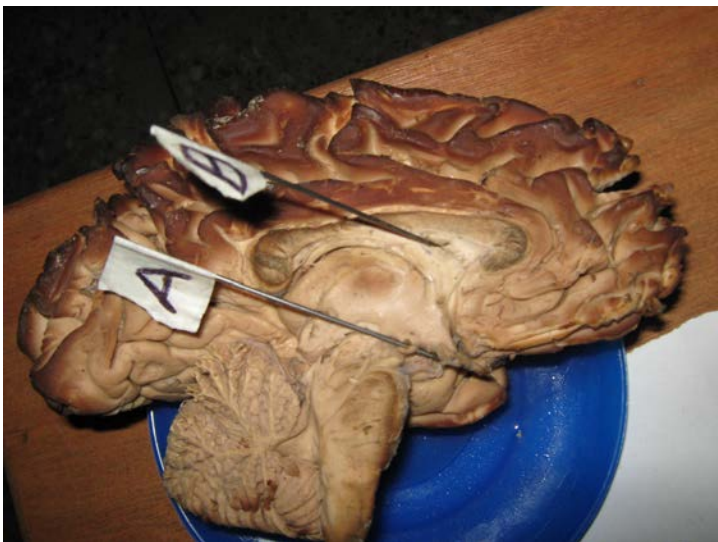

mammillary body,n,thalamus



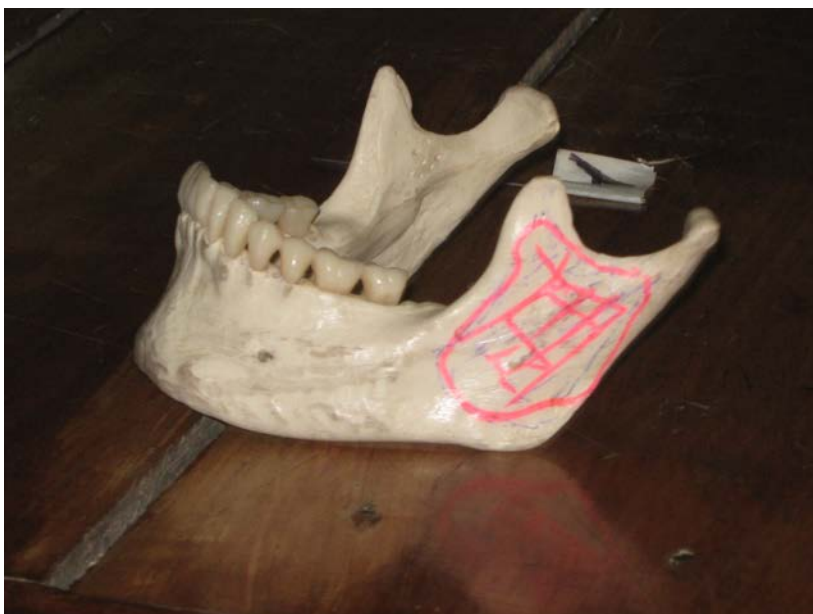

masseters_mandibular nerve



maxillary prominence,cheek



MAXILLARY SINUS



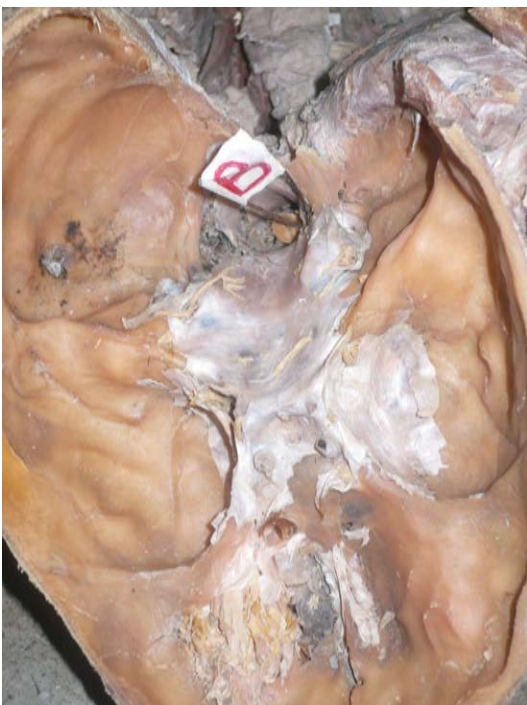

MEDULLA



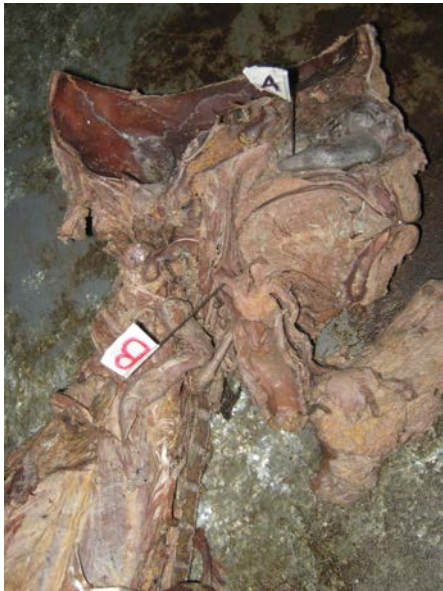

middle meatus,epiglottis,caudal part of hypobranchial eminence



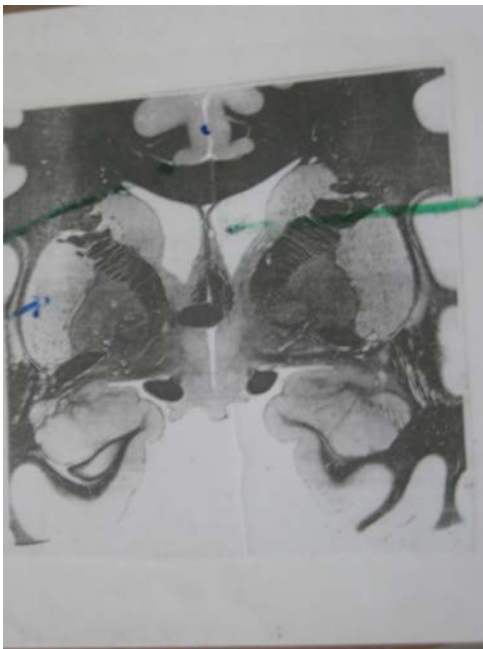

obliques sectn of cerebral hemisphere



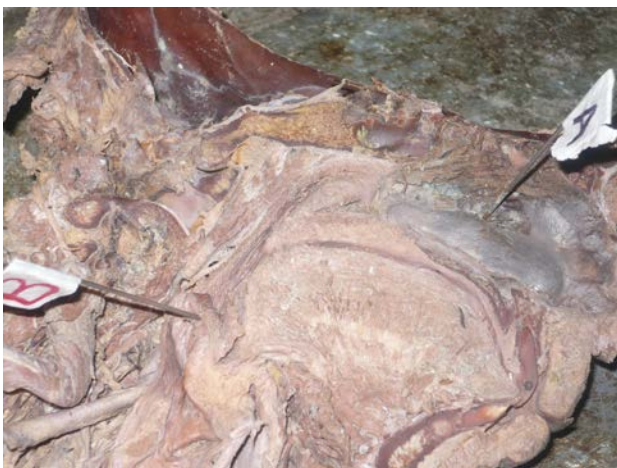

middle meatus,epiglottis



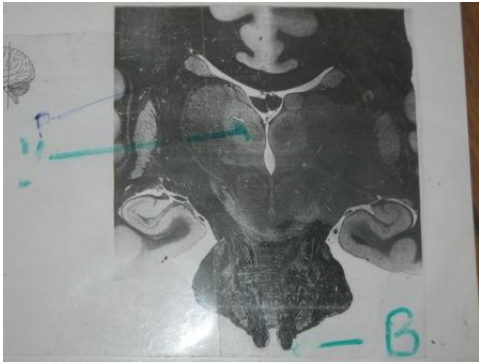

p_caudatenucleus,
y_medialdorsalnucleusoftalamus,
b_pramid



palatine rugae



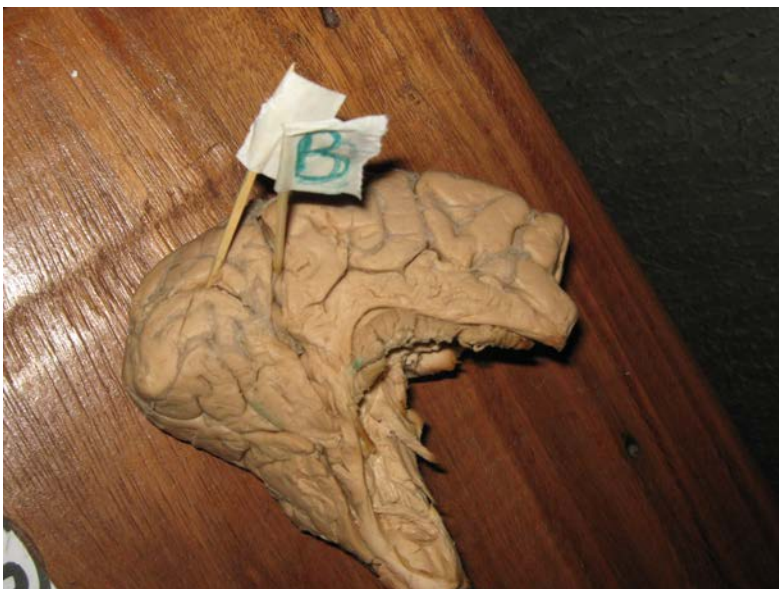

parietooccipital&calcarine sulcus



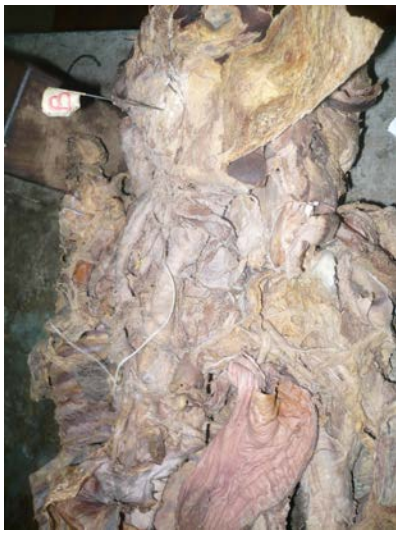

PAROTID GLAND



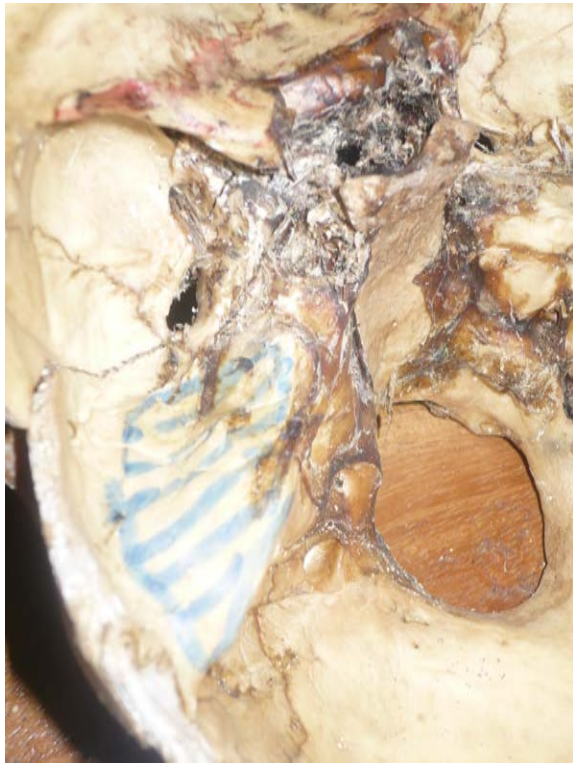

perous part of temporal bone

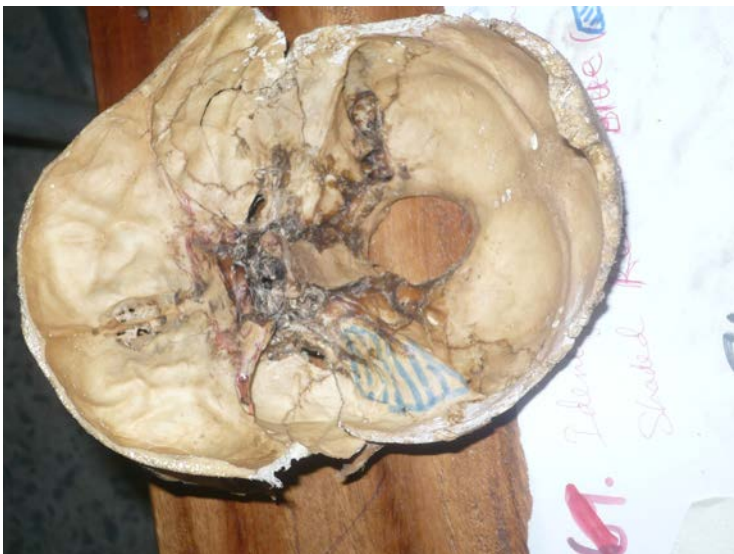

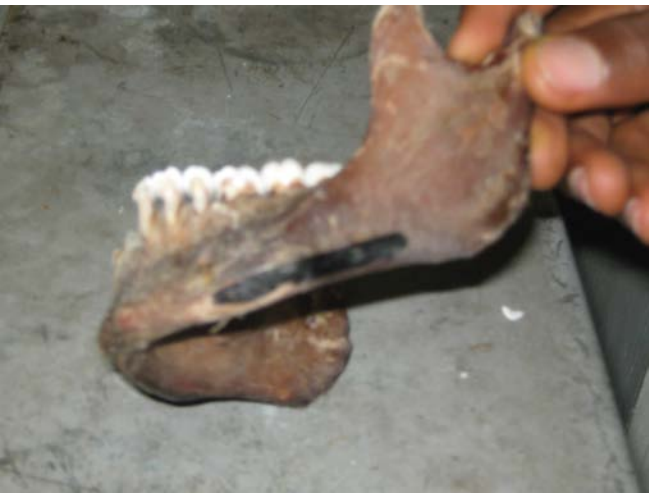

platysma_mandible

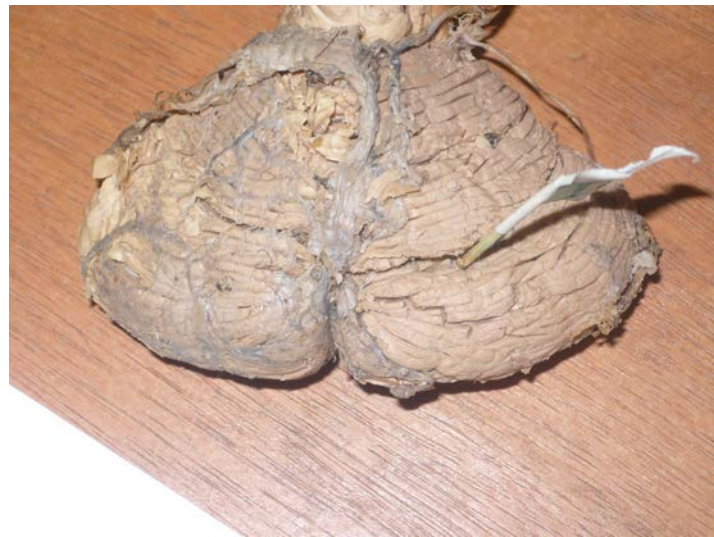

postlunate fissure

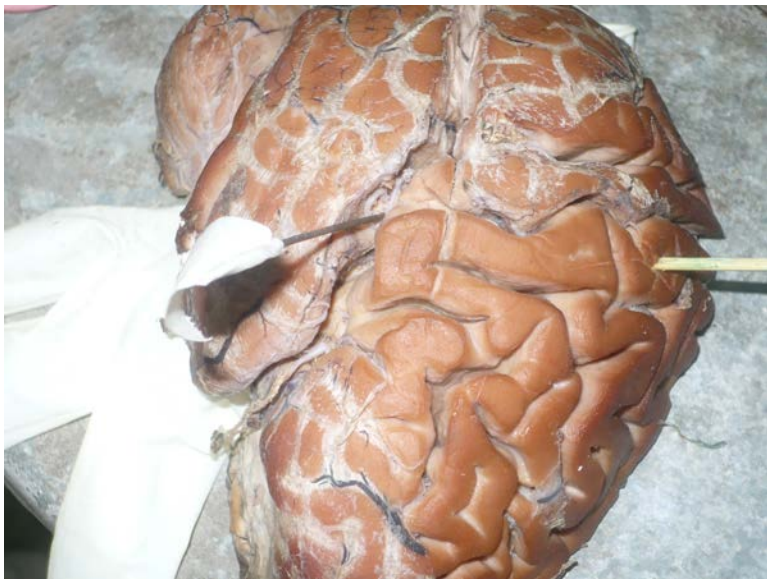

precentral gyrus n insula



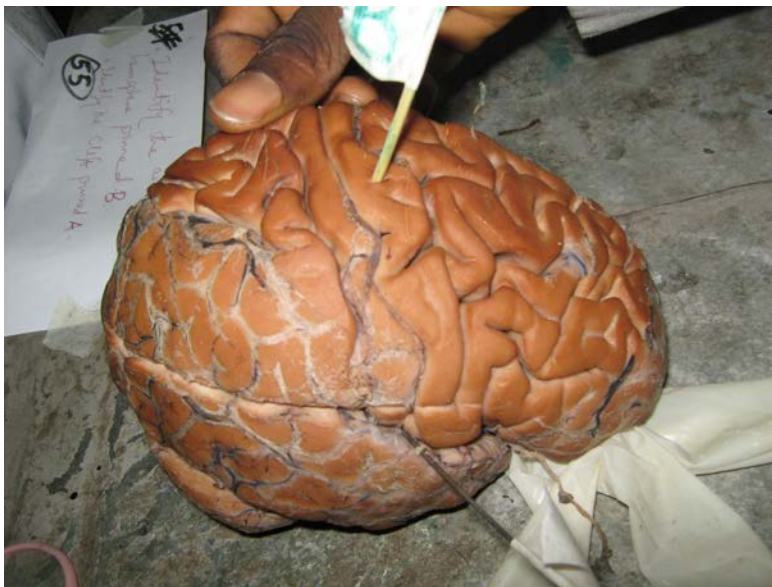

precentral gyrus



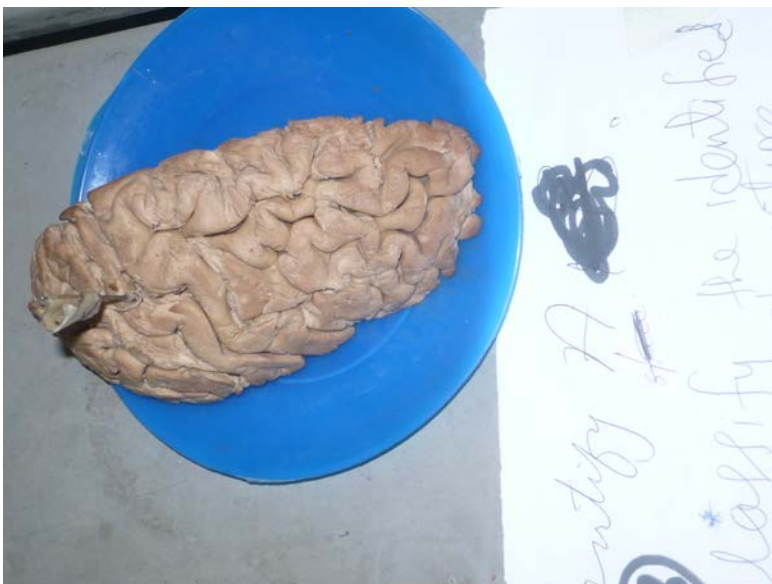

precentral gyrus n frontal Lobe



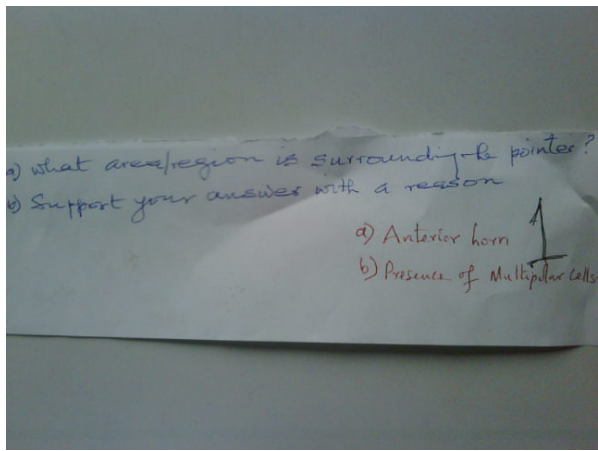

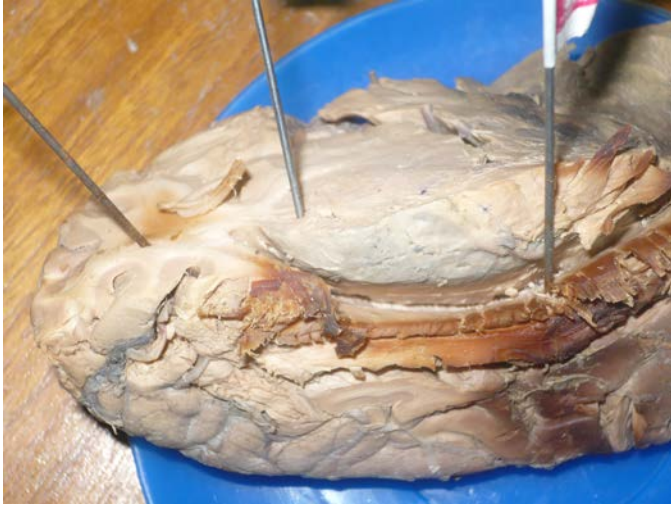

radiate fibre, ext capsule, 3rd ventricle



retrotonsillar fissure



sigmoid sulcus,n,sigmoid sinus wch bcome IJV @ d jugular foramen



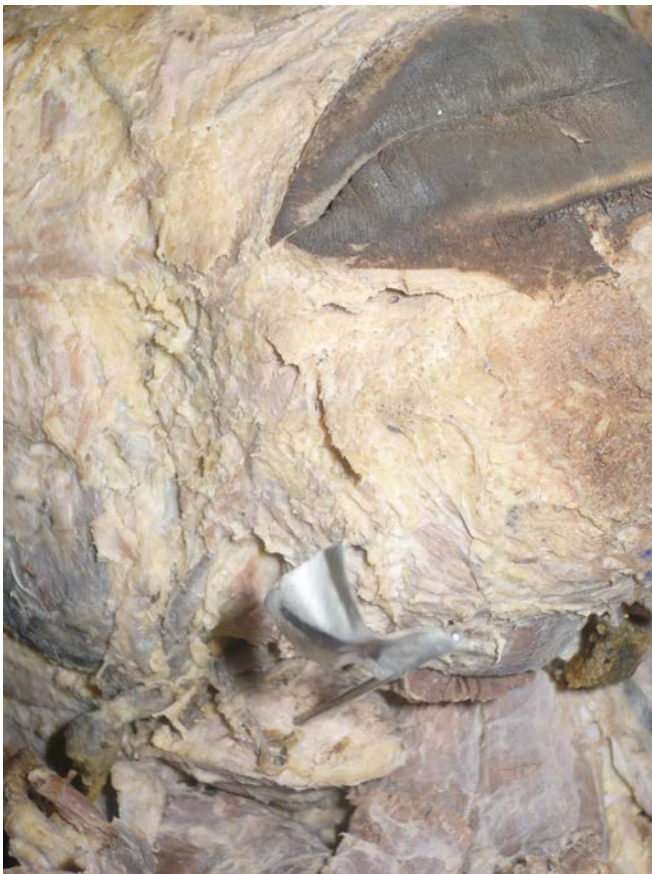

sternocleidomastoid n spinal accessory nerve



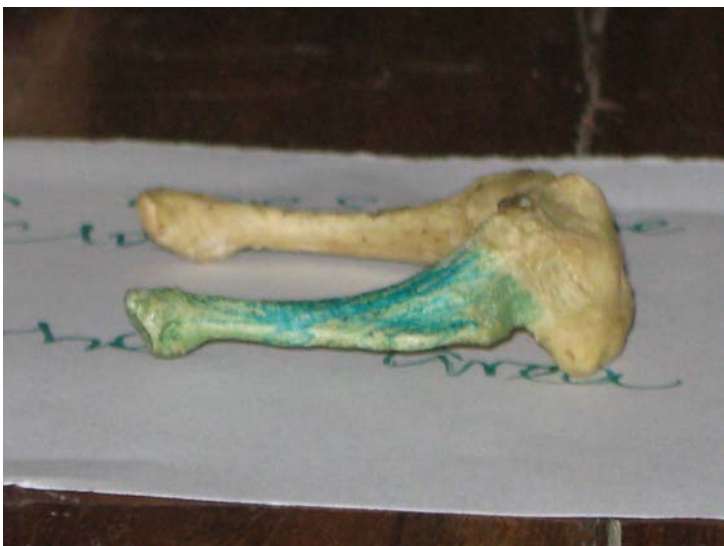

stylohyoid mscl,3rd pharyngeal arch,greaer horn of hyoid bone



submandibular gland



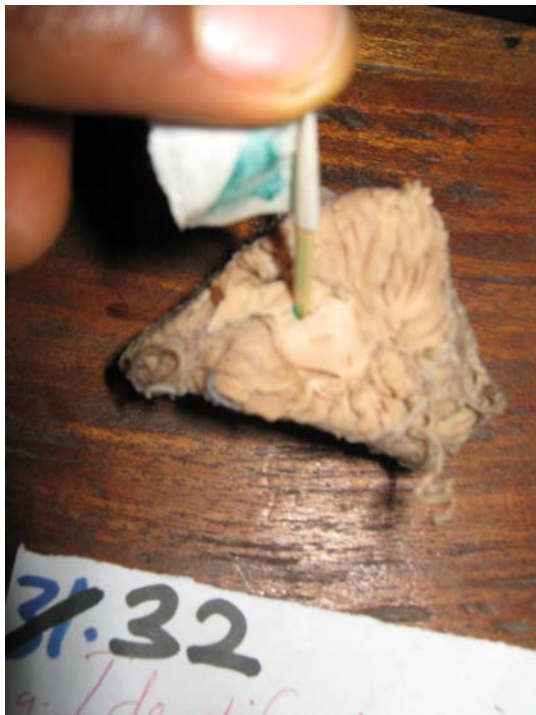

sup cerebellar peduncle..





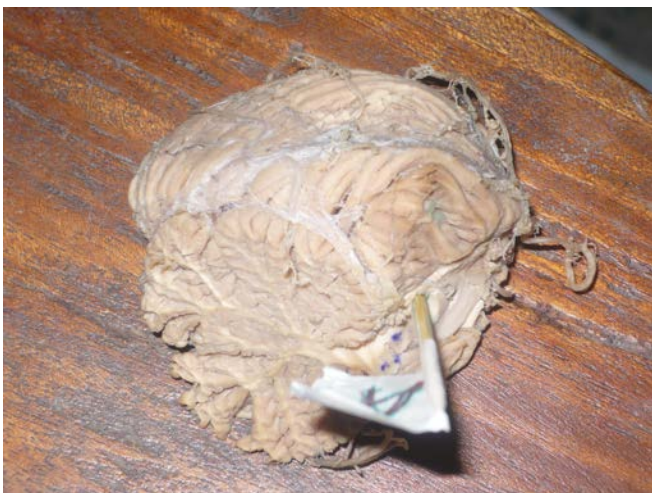

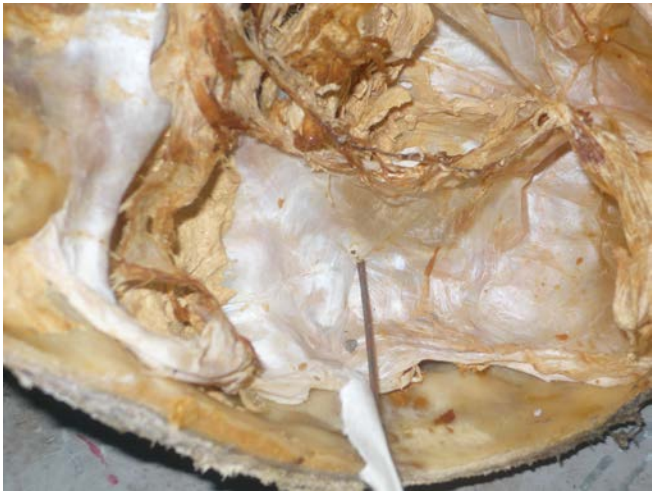

tentorium cerebelli



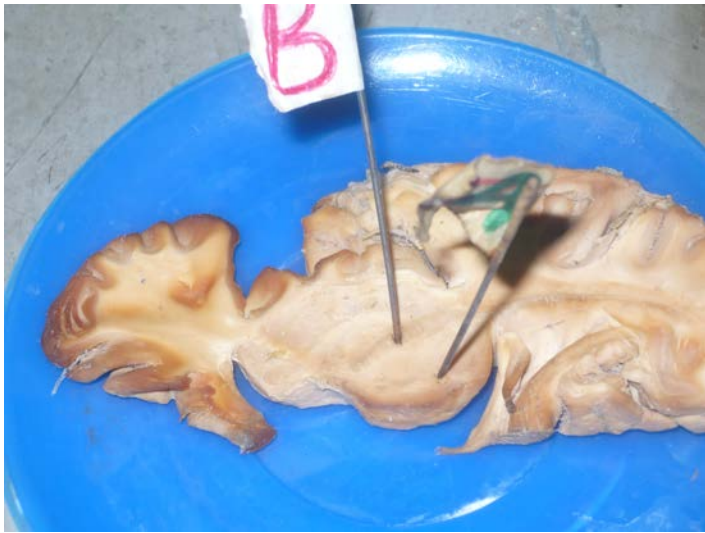

thalamus n internal capsule



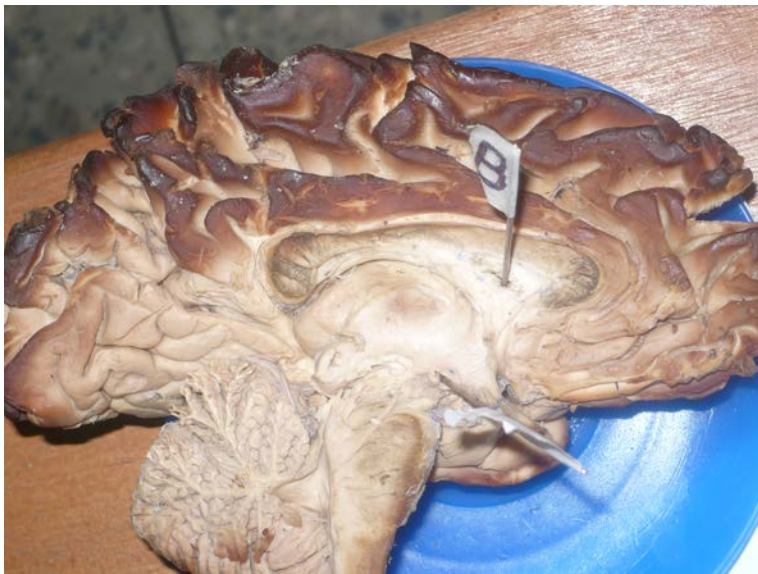

thalamus n mammillary body



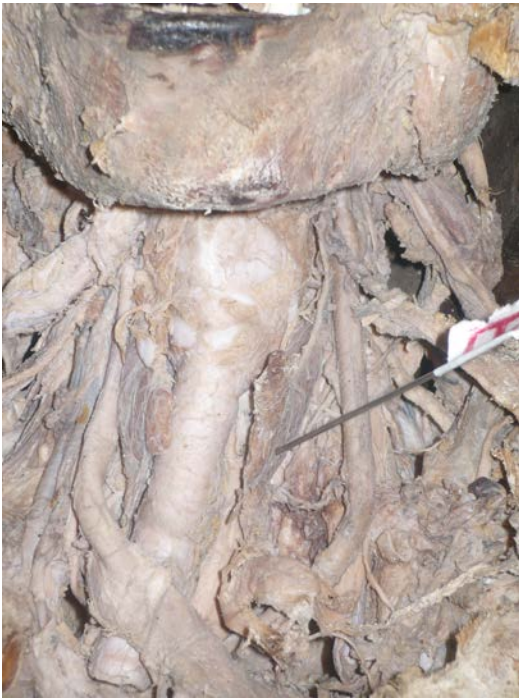

thyroglossal duct,4thwk of IUL



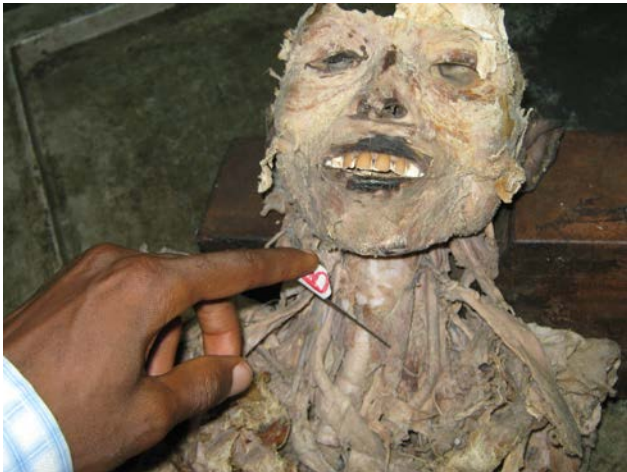

thyroid gland,thyroglossal duct

