Raw CT slices by class (brain window only, lesion outlined)

Intraventricular



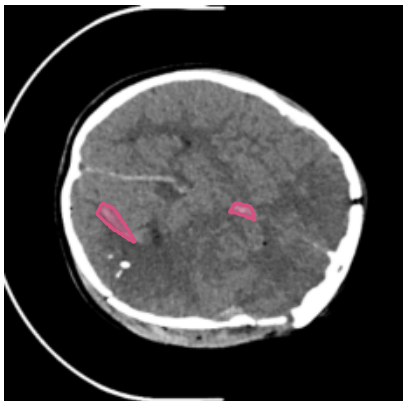

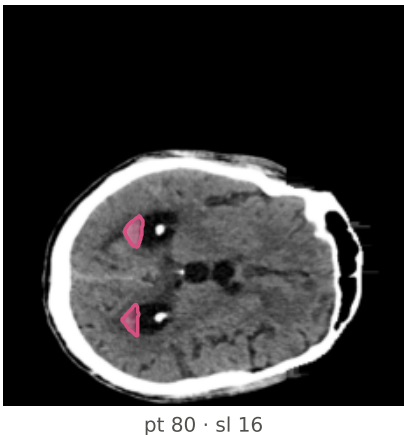

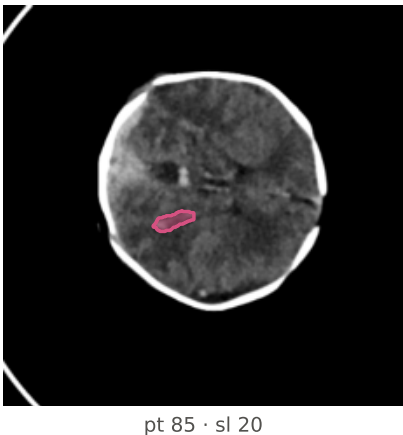

Intraparenchymal



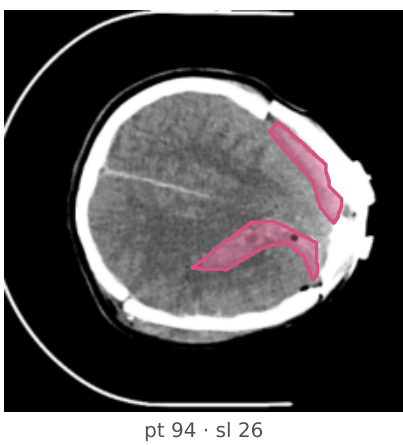

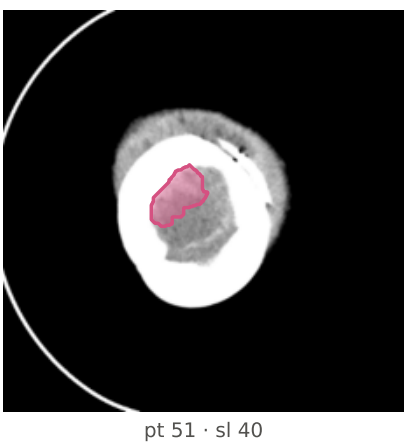

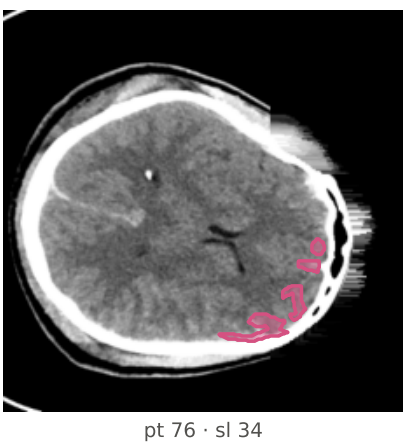

Subarachnoid



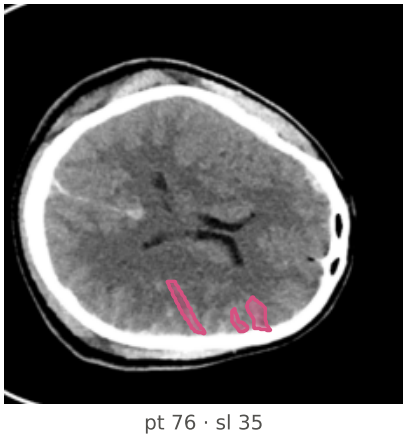

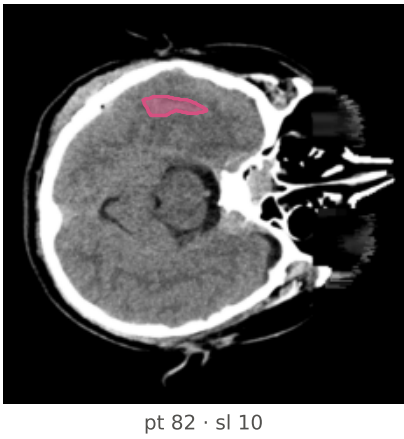

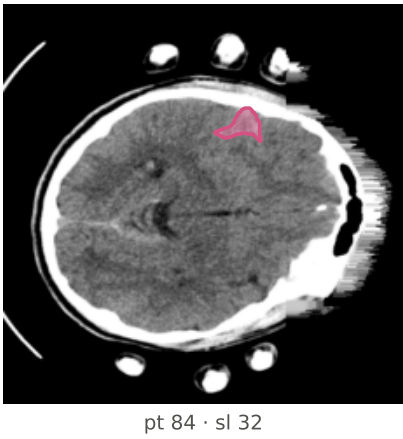

Epidural



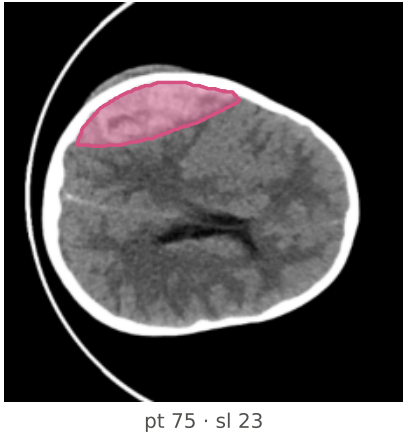

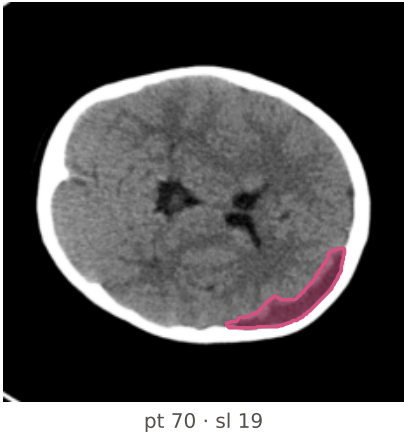

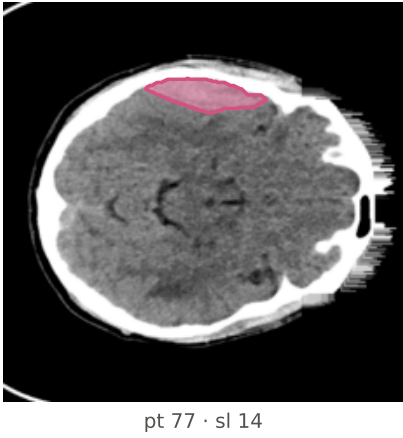

Subdural



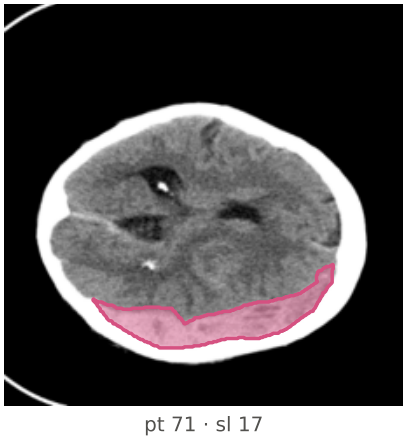

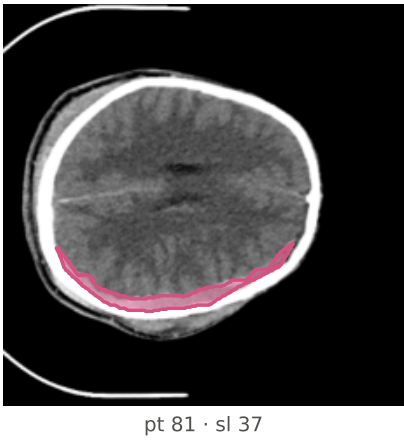

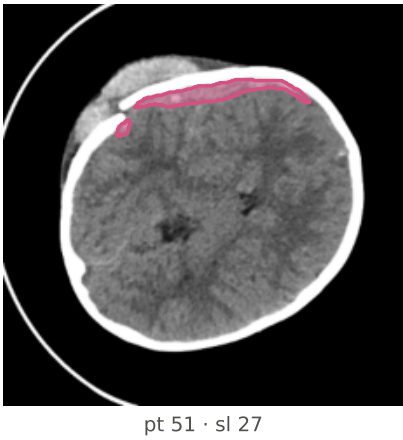

Skull fracture



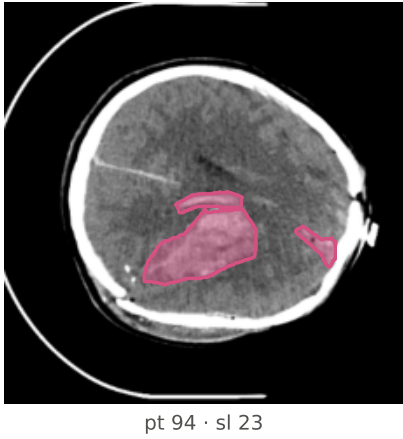

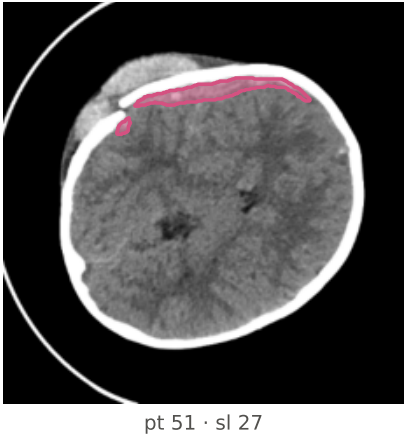

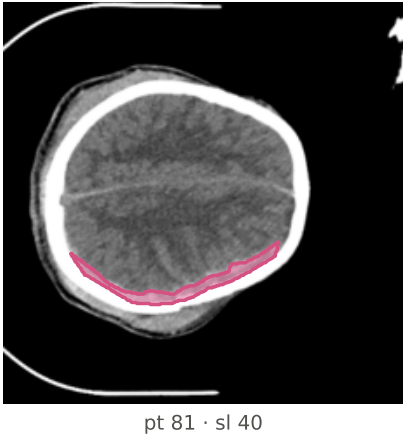

No hemorrhage

