The same slices after preprocessing (brain windowing + CLAHE)

Intraventricular



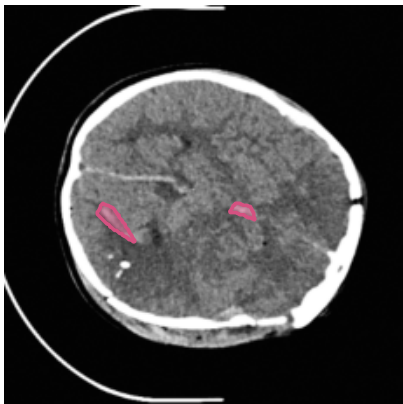

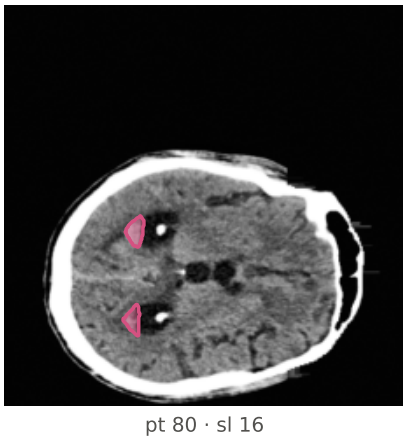

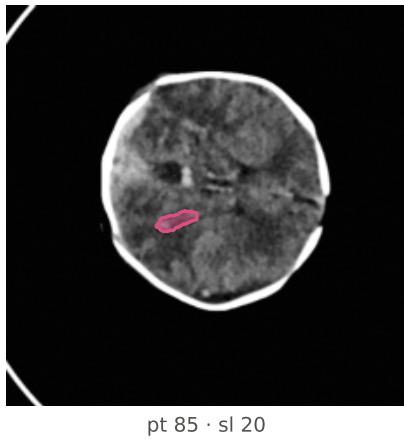

Intraparenchymal



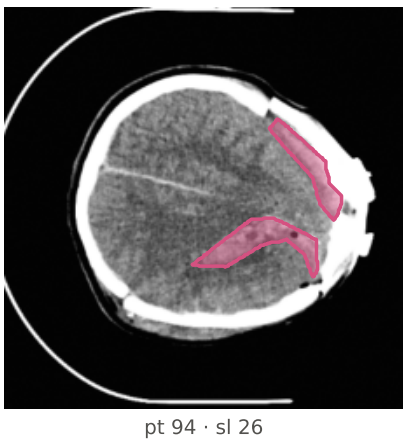

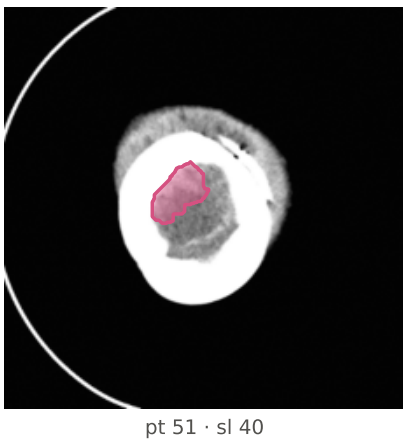

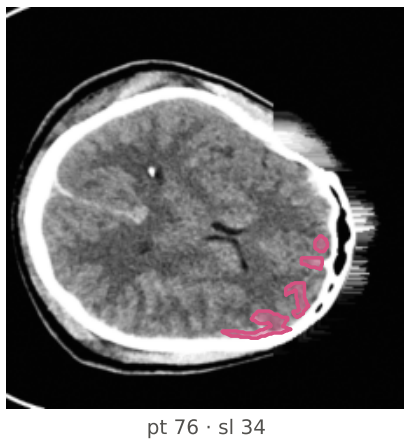

Subarachnoid



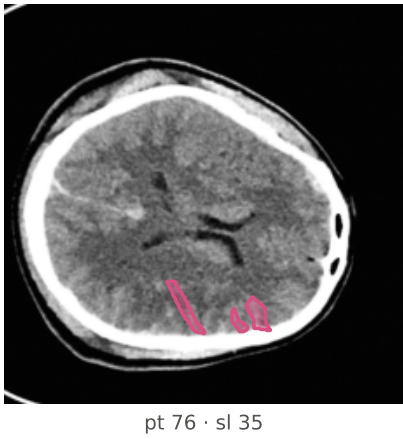

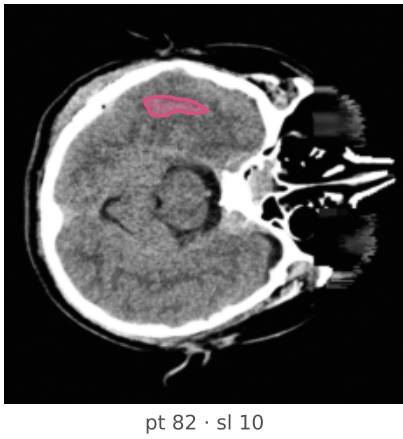

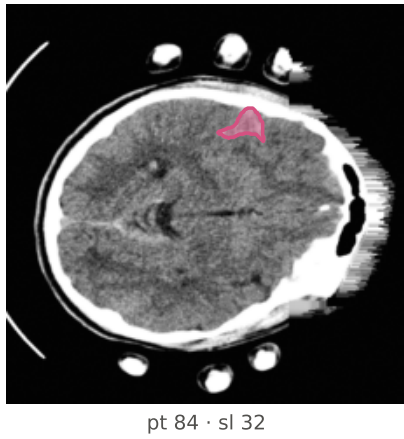

Epidural



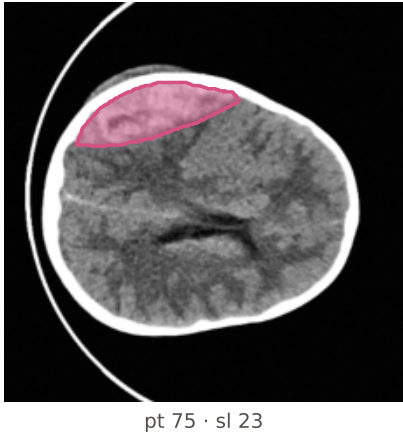

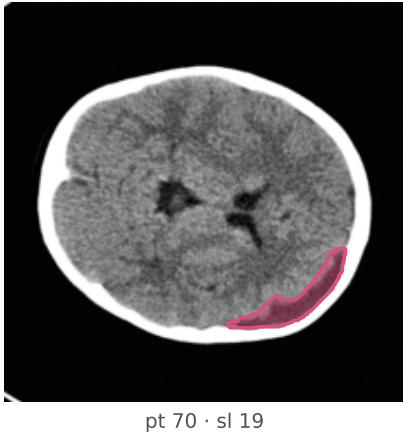

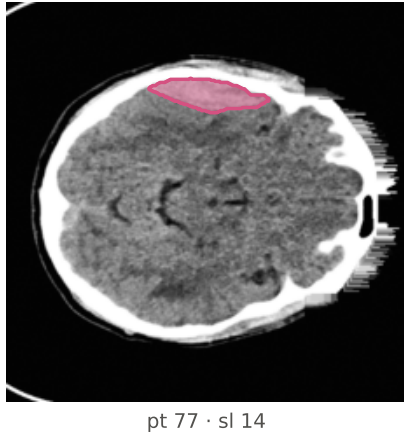

Subdural



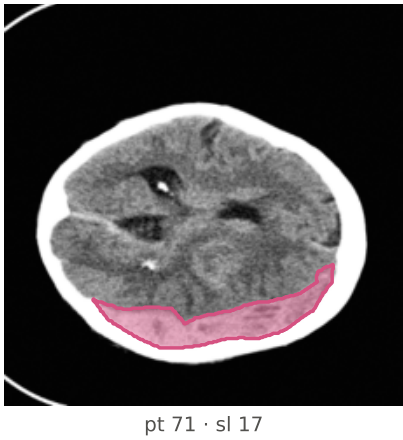

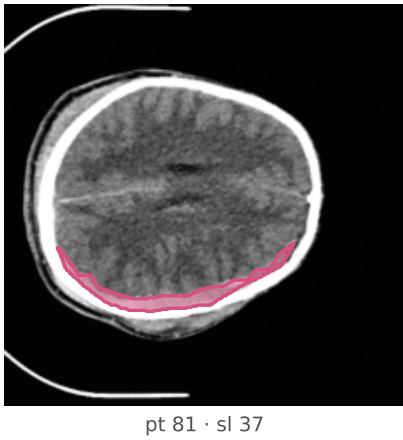

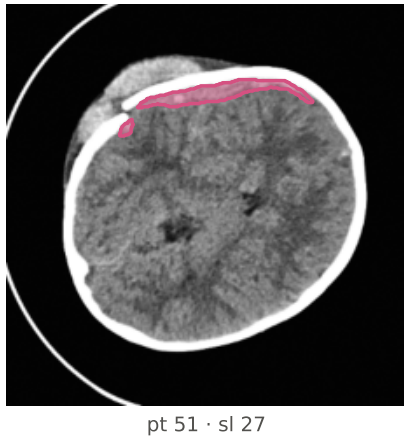

Skull fracture



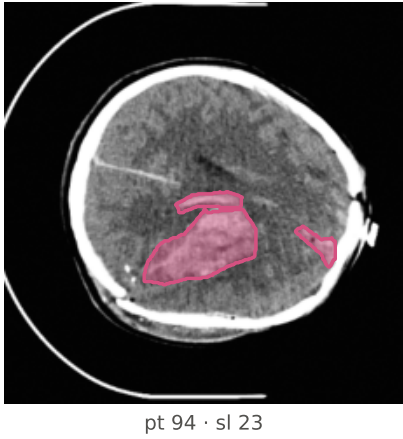

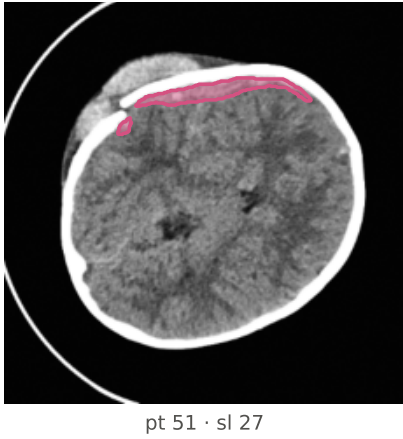

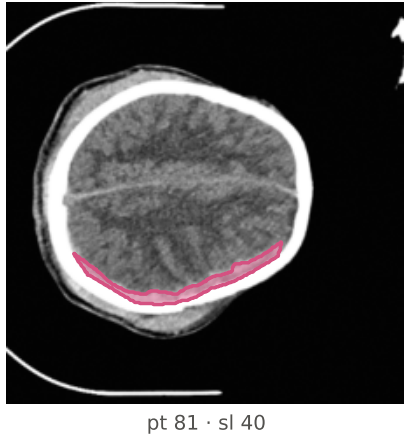

No hemorrhage

