Horizontal flip — left-right mirror; valid on axial head CT because the skull is broadly symmetric, and it doubles the effective lesion laterality

original



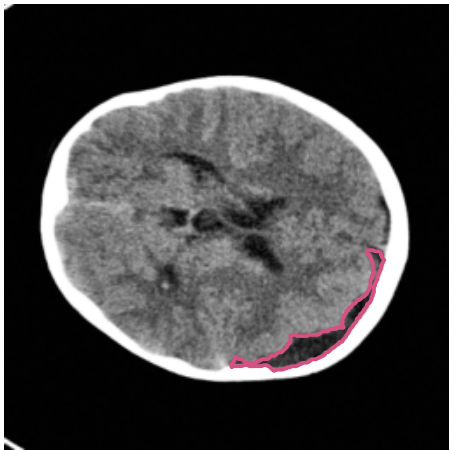

sample 1



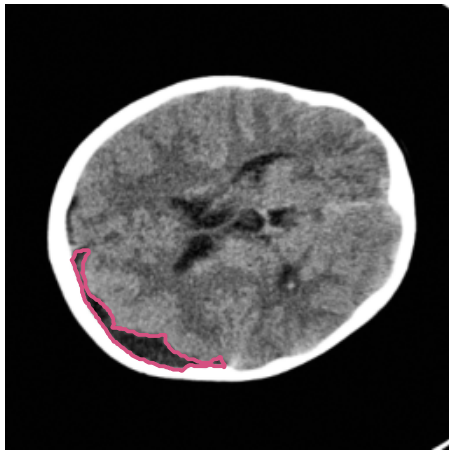

sample 2



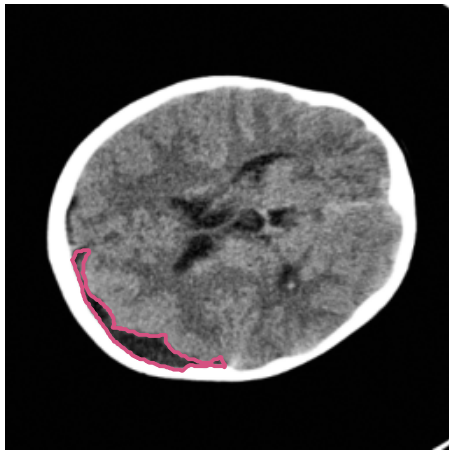

sample 3



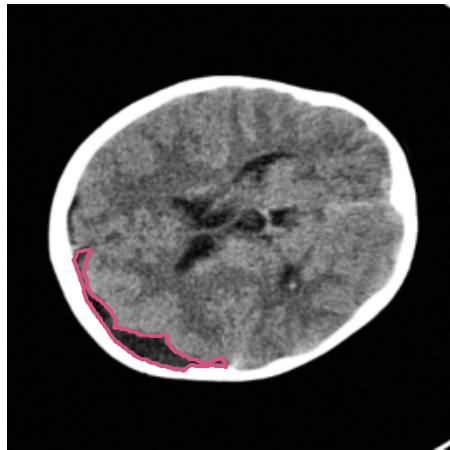

sample 4

