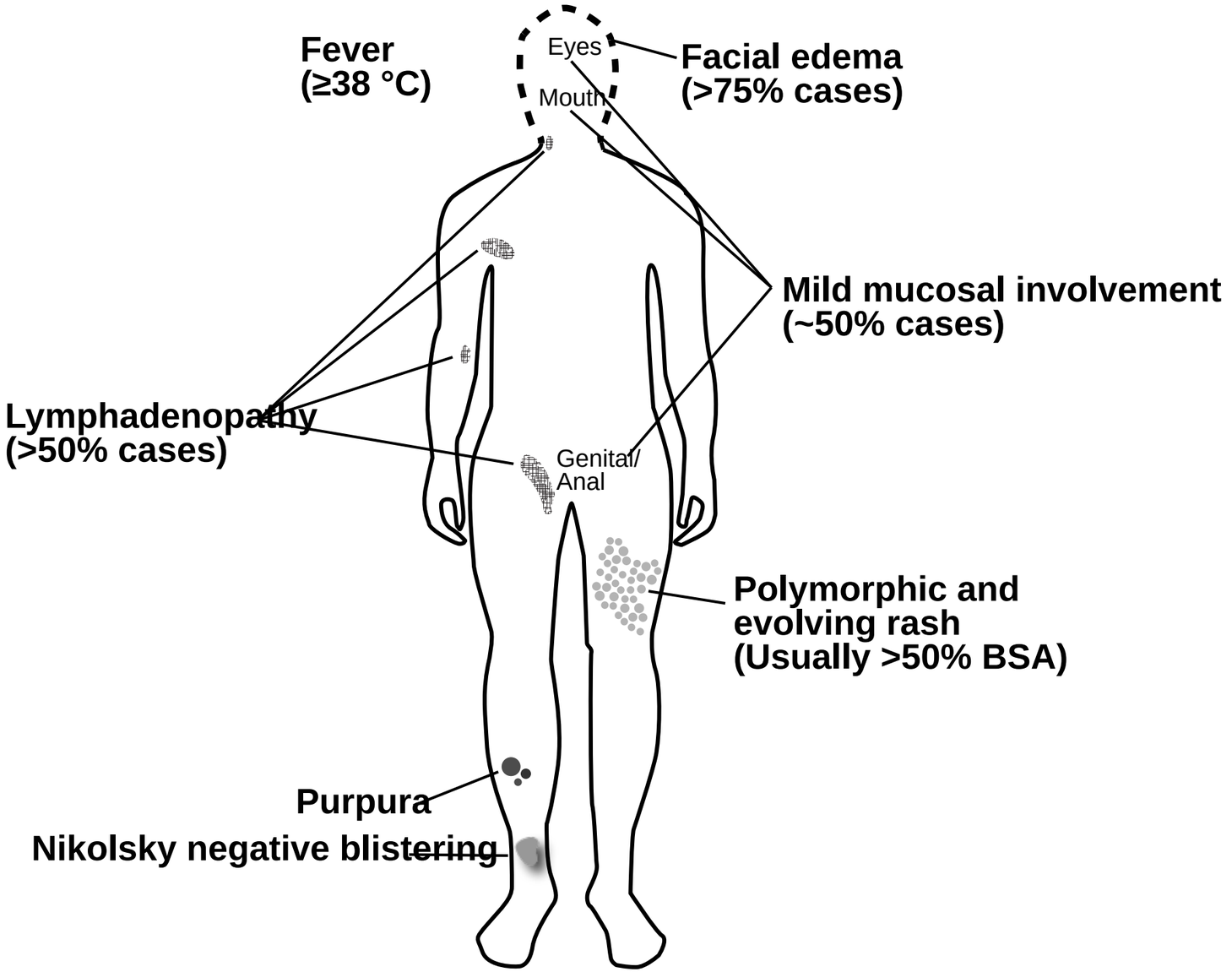
Fever
(≥38 °C)
Eyes
Mouth
Facial edema
(>75% cases)
Mild mucosal involvement
(~50% cases)
Lymphadenopathy
(>50% cases)
Genital/
Anal
Polymorphic and
evolving rash
(Usually >50% BSA)
Purpura
Nikolsky negative blistering