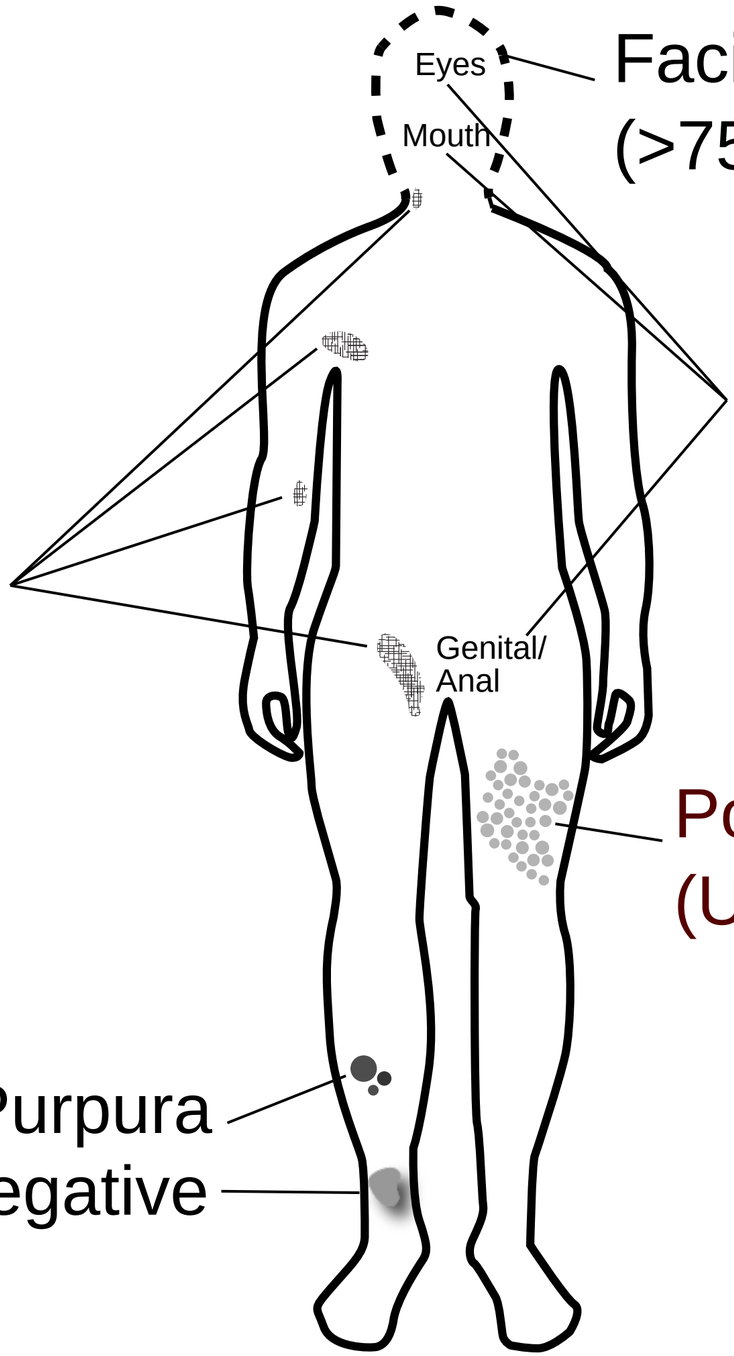

Facial edema
(>75% cases)

Mild mucosal involvement
(~50% cases)

Lymphadenopathy
(>50% cases)

Polymorphic, evolving rash
(Usually >50% BSA)

Purpura

Nikolsky negative
blistering