

Colonoscopy

Hospital No : 999999/66 Name : นาย ศุภศักดิ์ กุลวงศ์
Date : 14 ธันวาคม 2566 Colonoscope : CF-EZ1500DL

Age : 6 Year 5 Month 2 Day

Status : Elective

Previous Operation : None
Bowel Preparation : PEG 2000 cc.
Quality of Preparation : Good
Additional Bowel Preparation : None cc.
Indication : Screening
Other :
Record : Photo , Video
Other :

Sedation

Dormicum : 5.0 mg iv Pethidine : 25 mg iv

Scope finding

Scope pass through : Terminal ileum Procedure : Diverticulum :

Start : 12:33 To : 13:30 Total time : 57.0 mins

Terminal ileum : Normal

Cecum : Normal

Ascending colon : Normal

Transverse colon : Normal

Descending colon : Normal

Sigmoid : Normal

Rectum : Normal

Note

Diagnosis :

Diagnosis groups : Normal

Remark :

1.Endoscopist : นพ.สุภกิจ ขมวิลัย

2.Endoscopist : N/A

Plan for Treatment :

Picture :



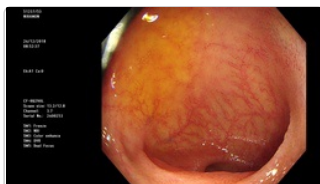

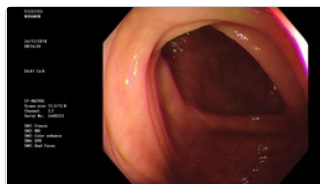

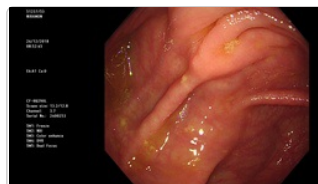

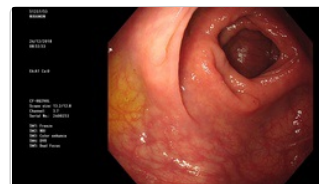

Sign :