

Congenital heart Surgery

Kriangkrai Tantiwongkosri, MD.
Siriraj Hospital
Mahidol University

- Cyanotic Heart disease
- Acyanotic heart disease
- Obstructive heart disease

- Closed heart surgery
- Open heart surgery

Closed Heart Surgery



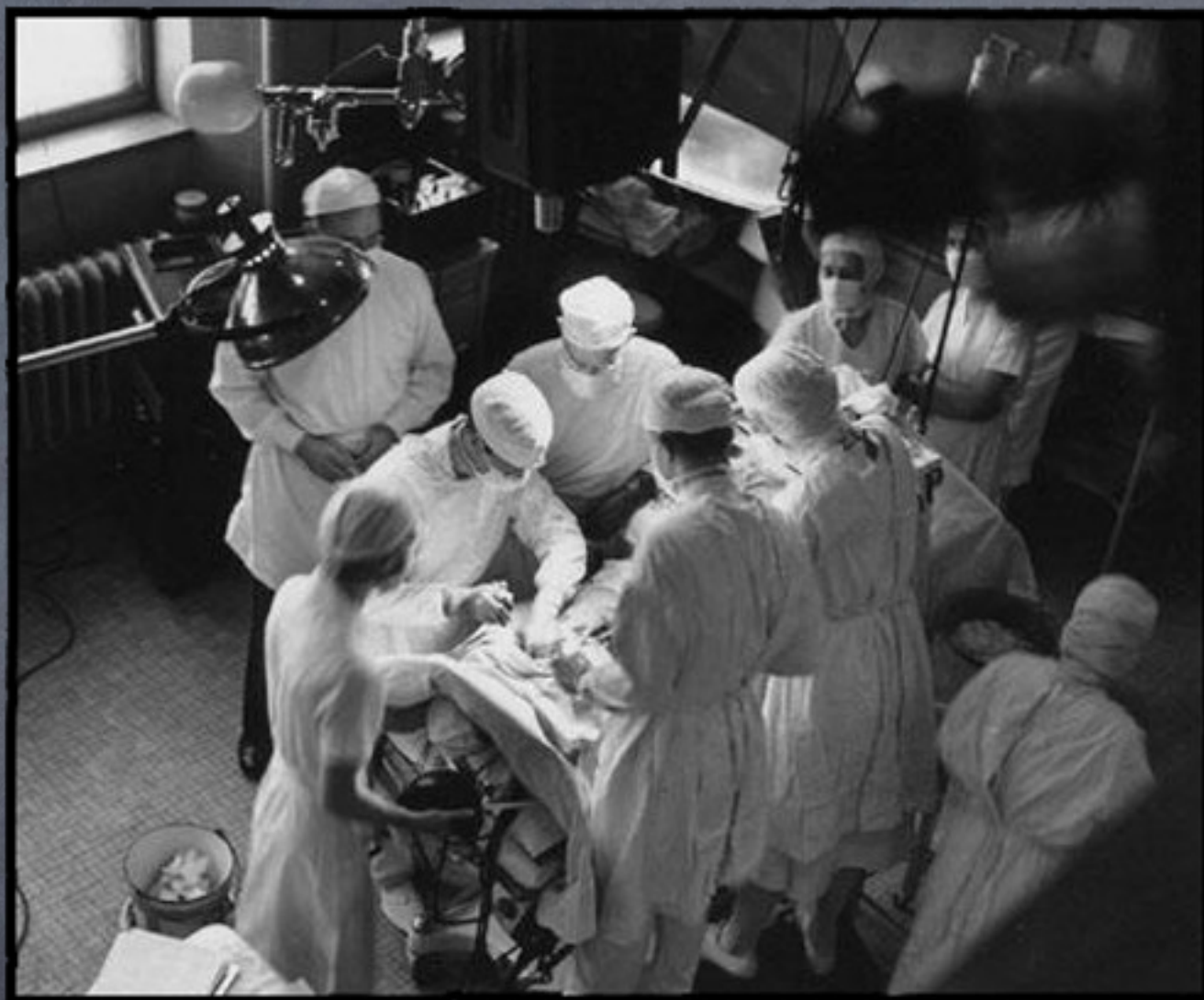

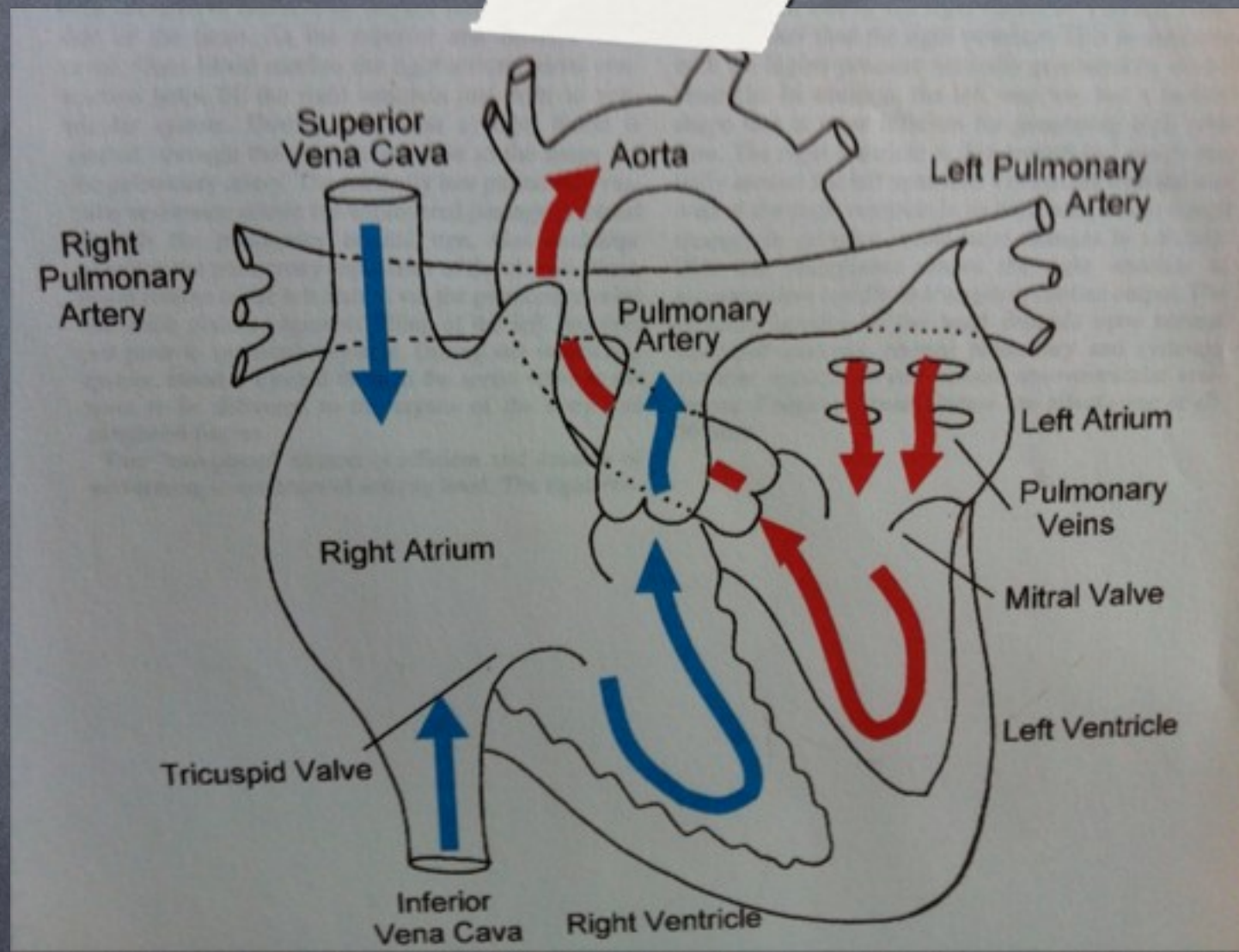

Normal Heart



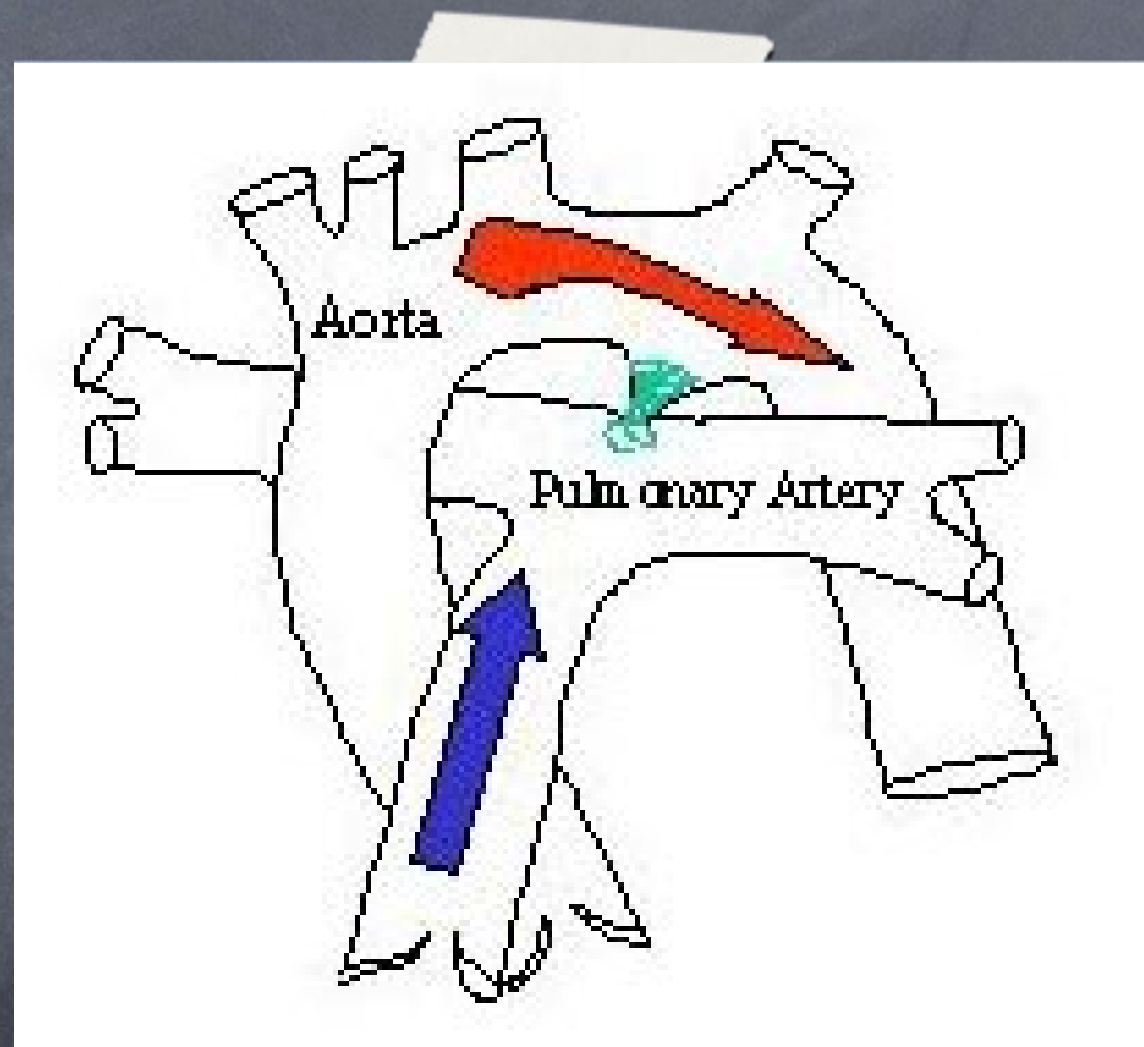

PDA



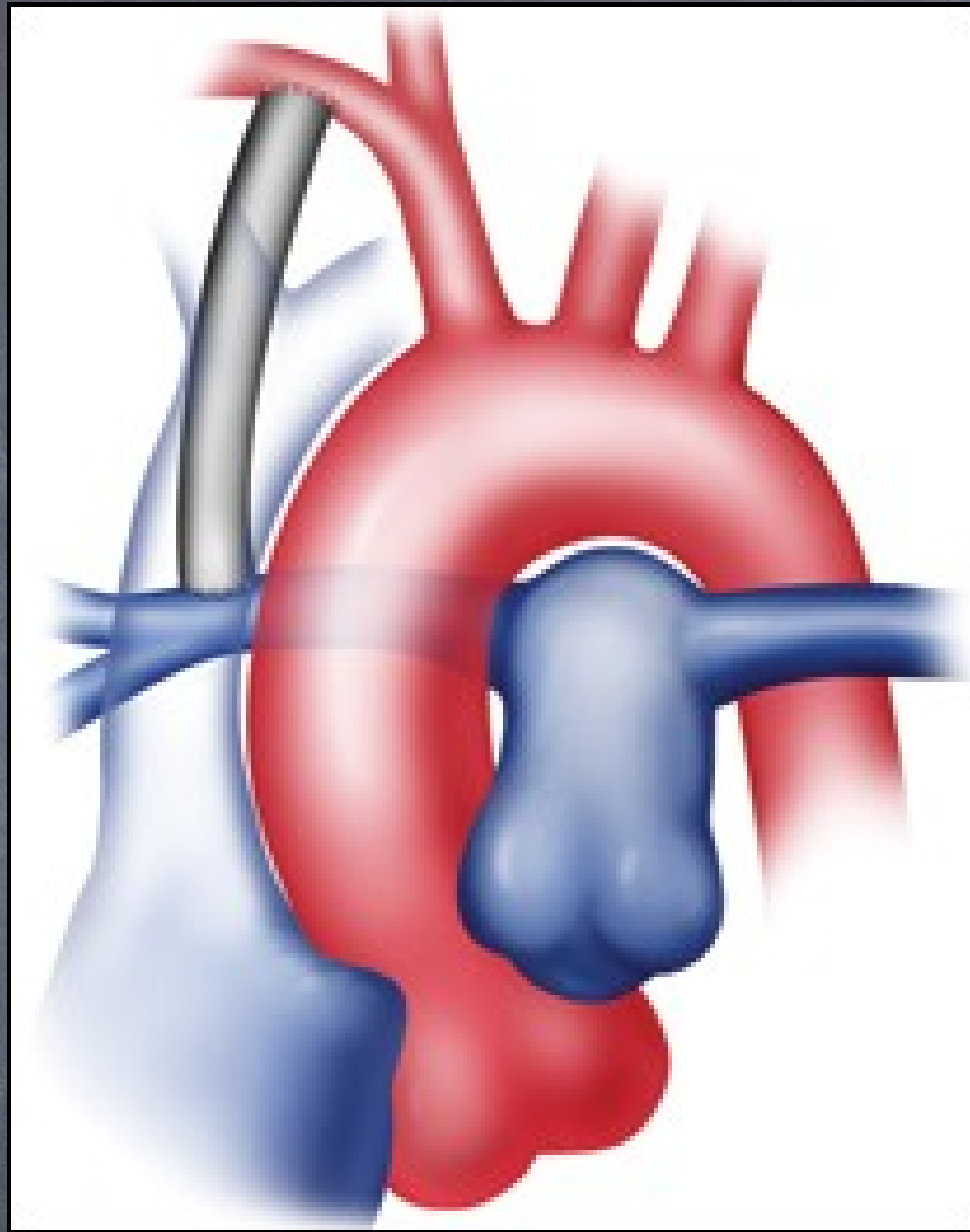

MBTS



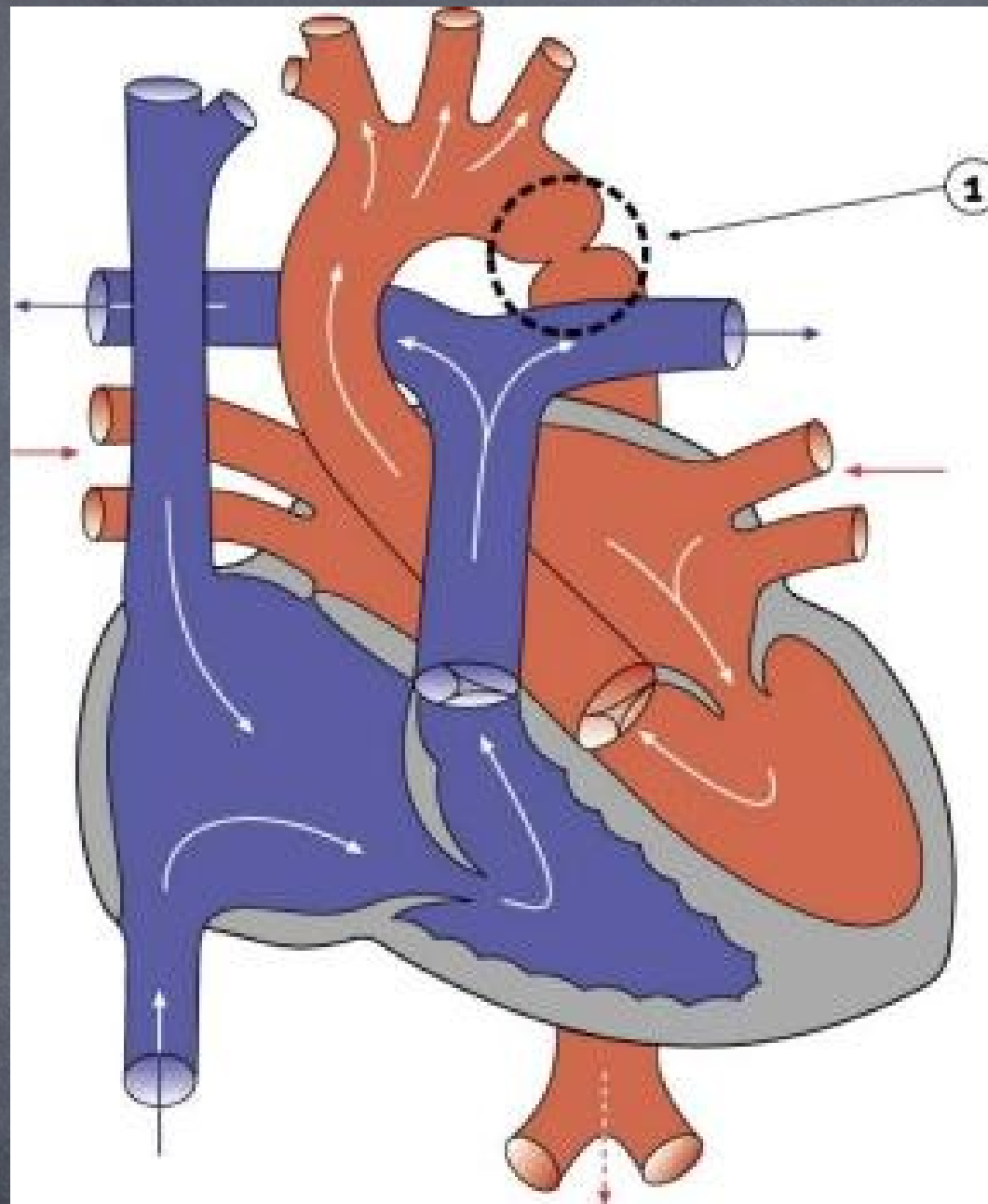

Coarctation of aorta



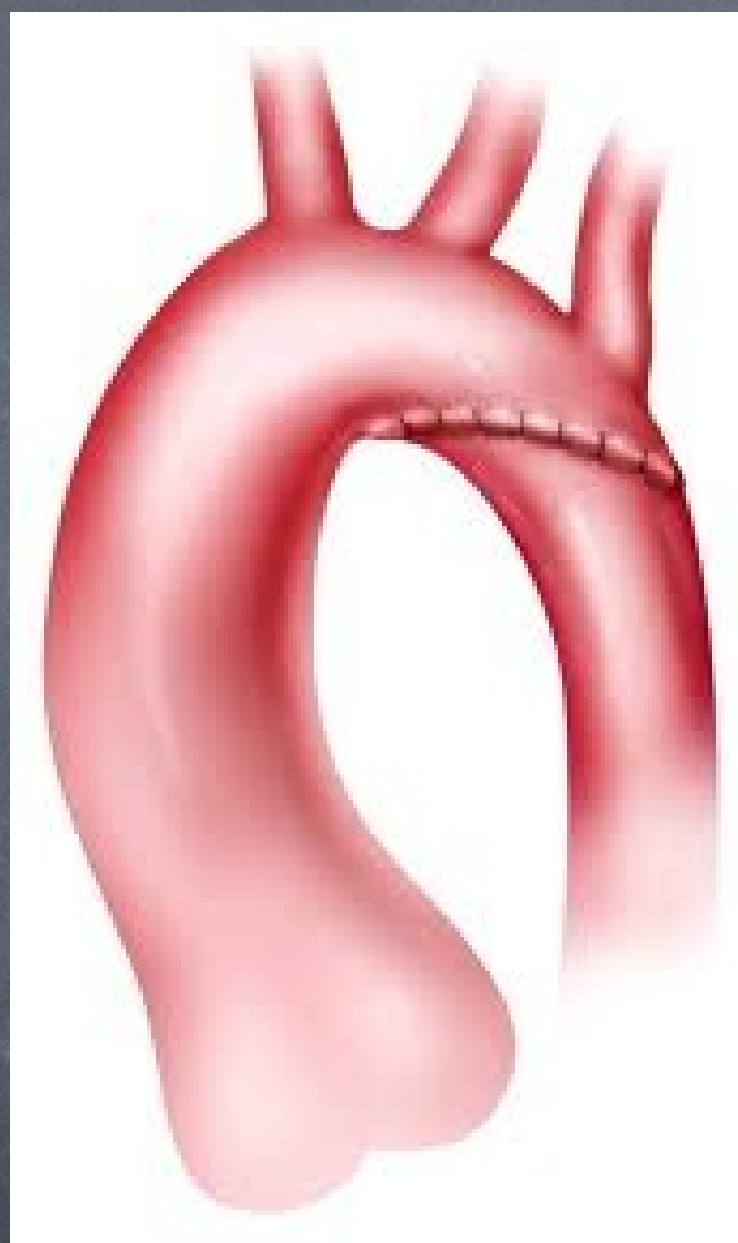

2.



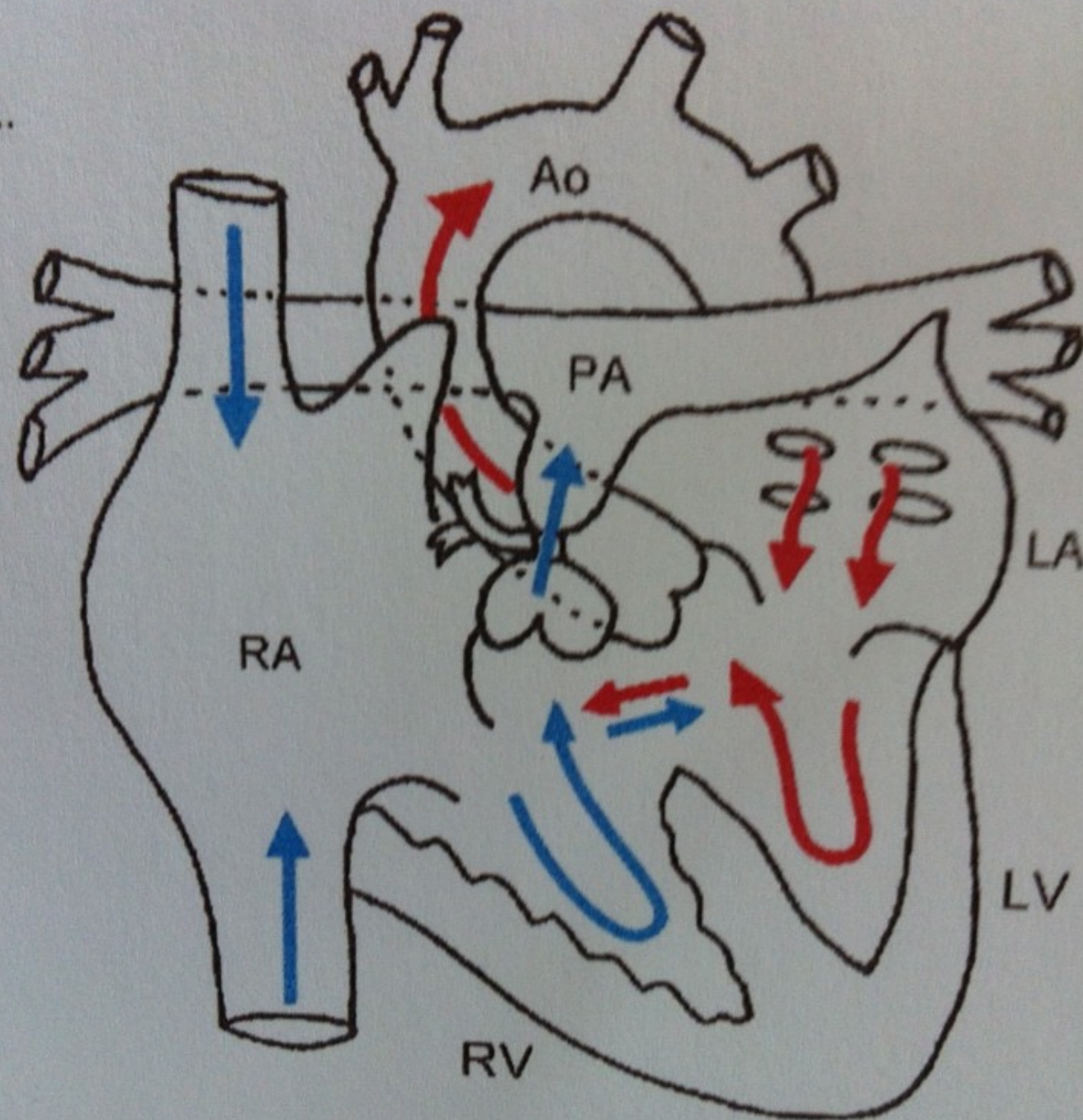

PA banding

Open Heart Surgery

Typical Cardiopulmonary Bypass Setup



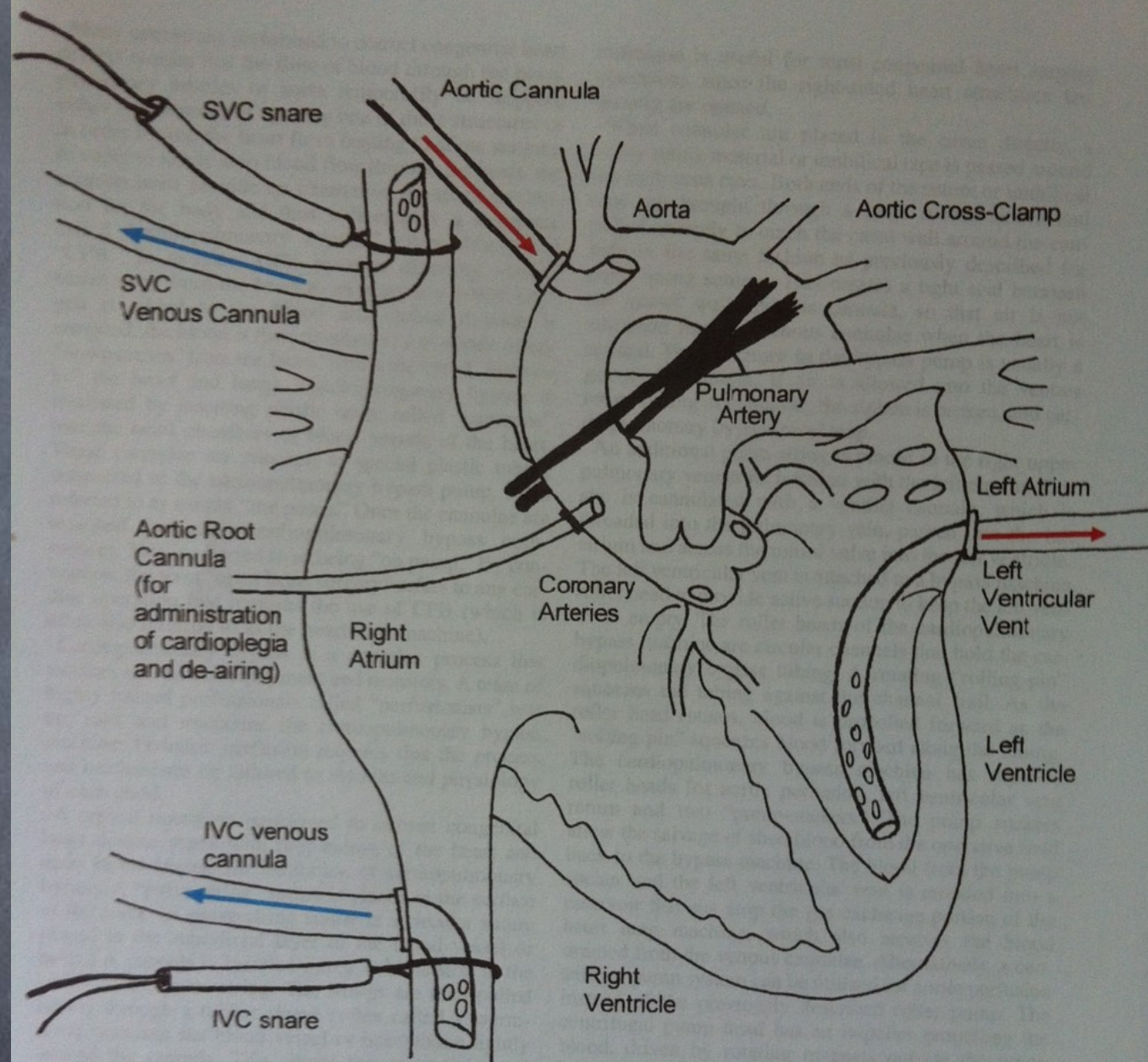

* Caval snares are shown loose for clarity, these snares are pulled tight during full cardiopulmonary bypass



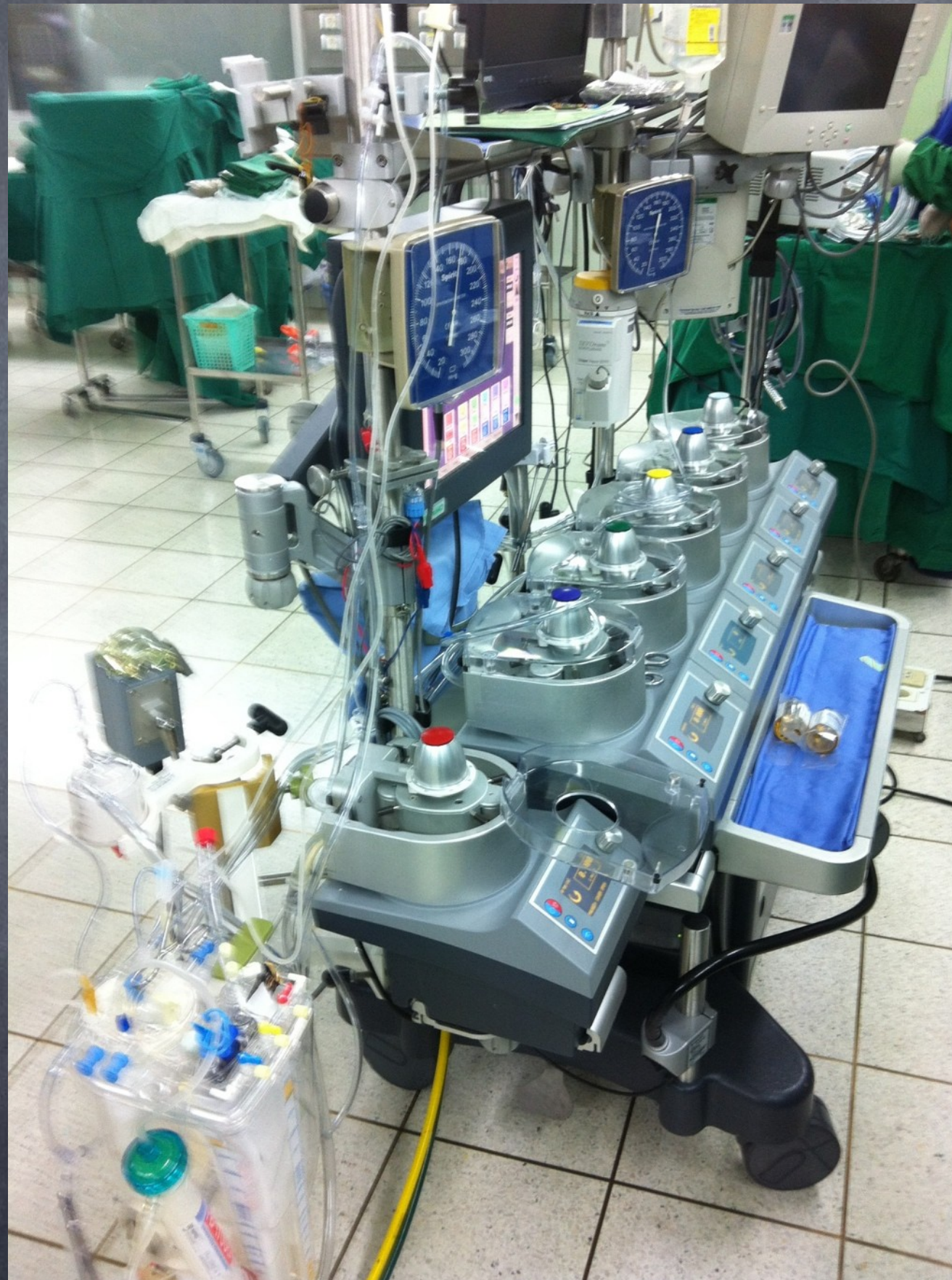

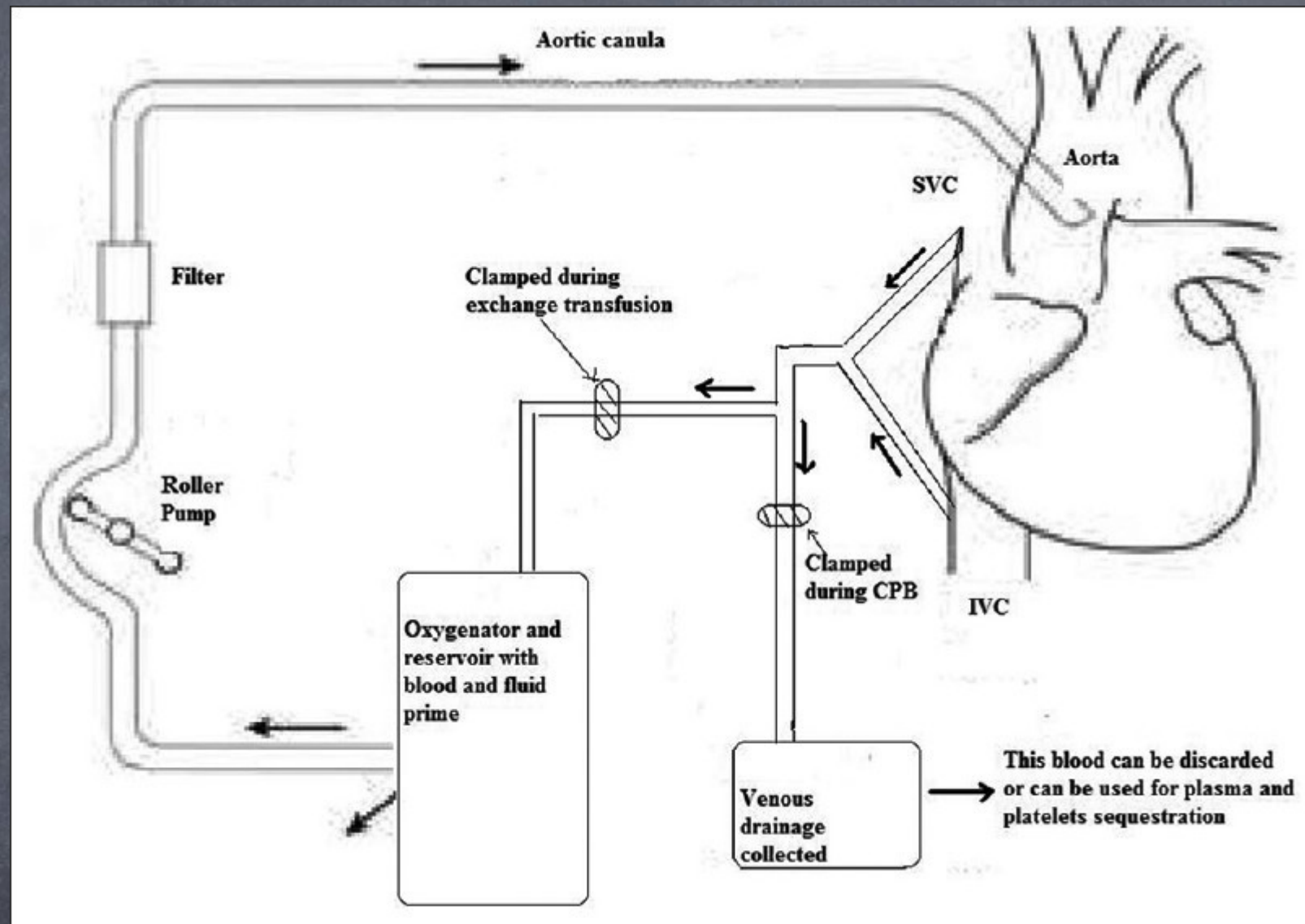

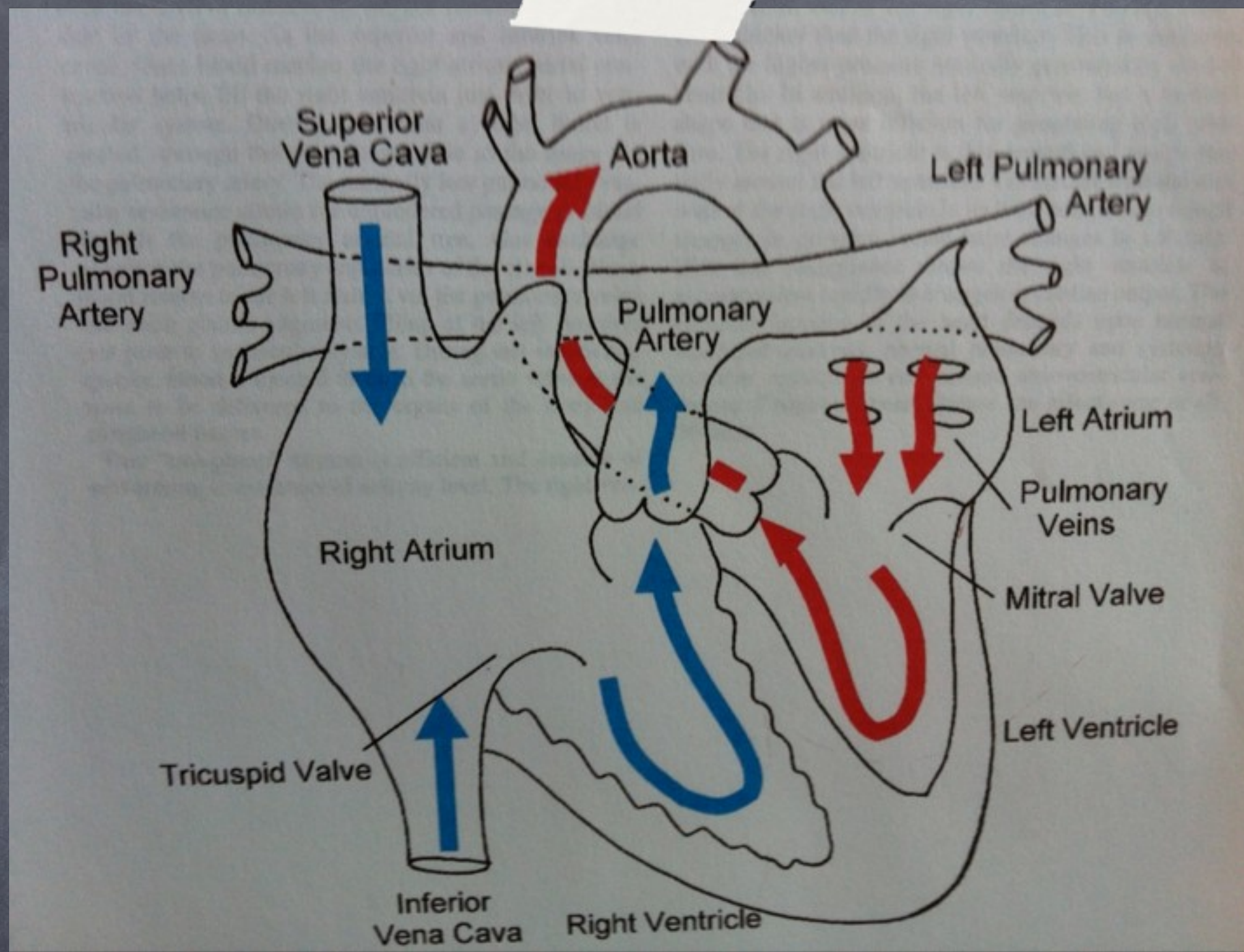

Normal Heart



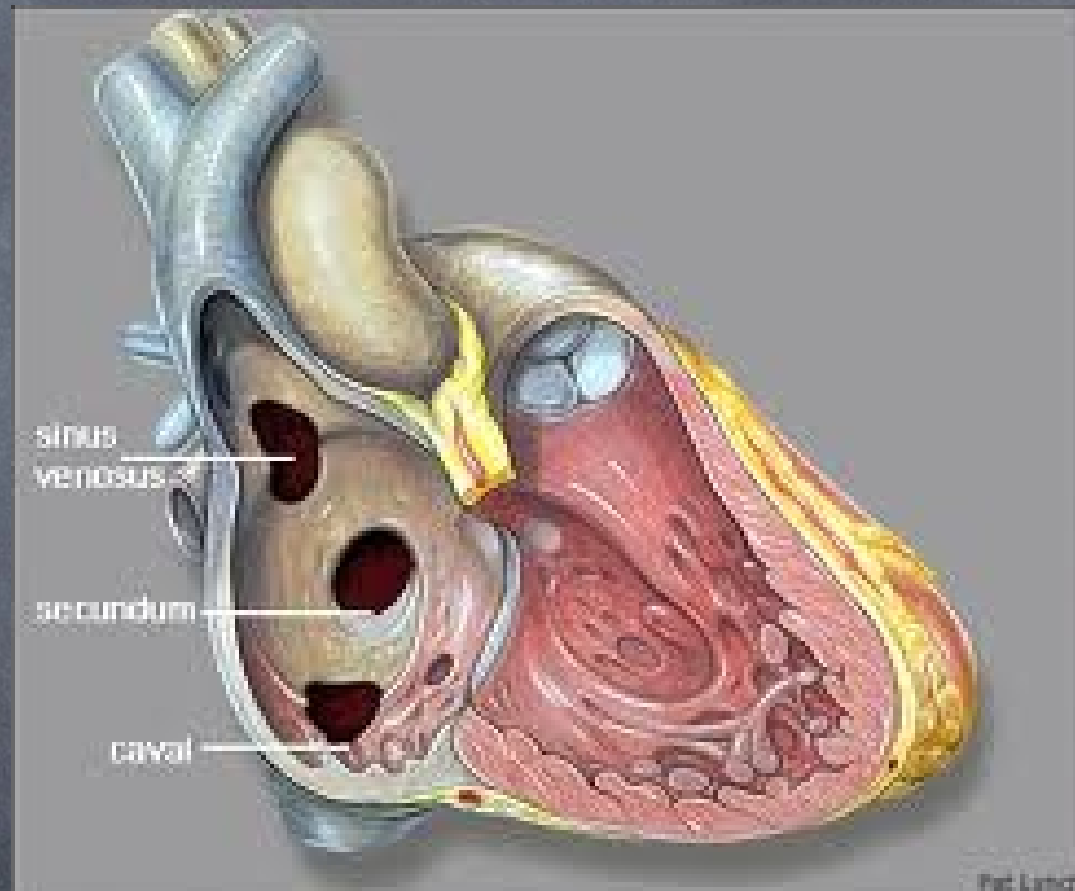

ASD



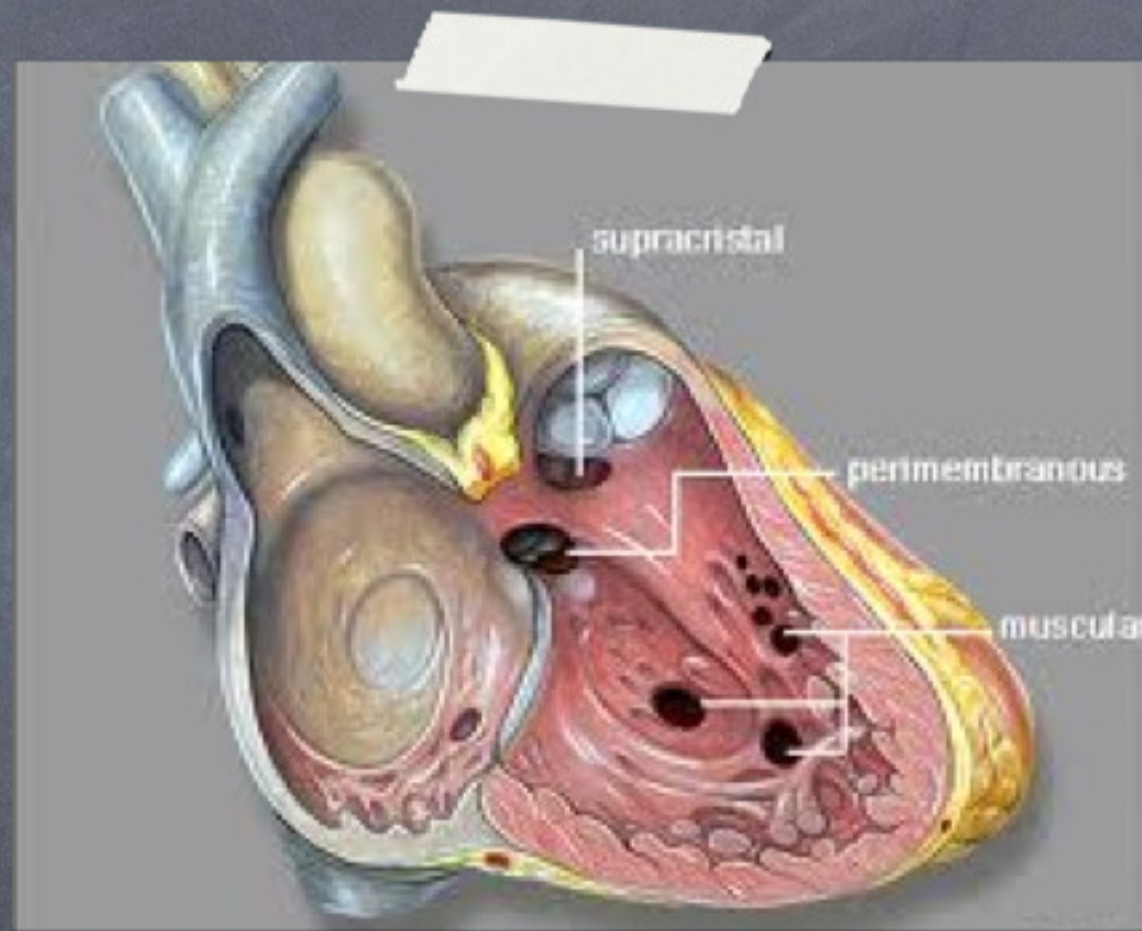

VSD



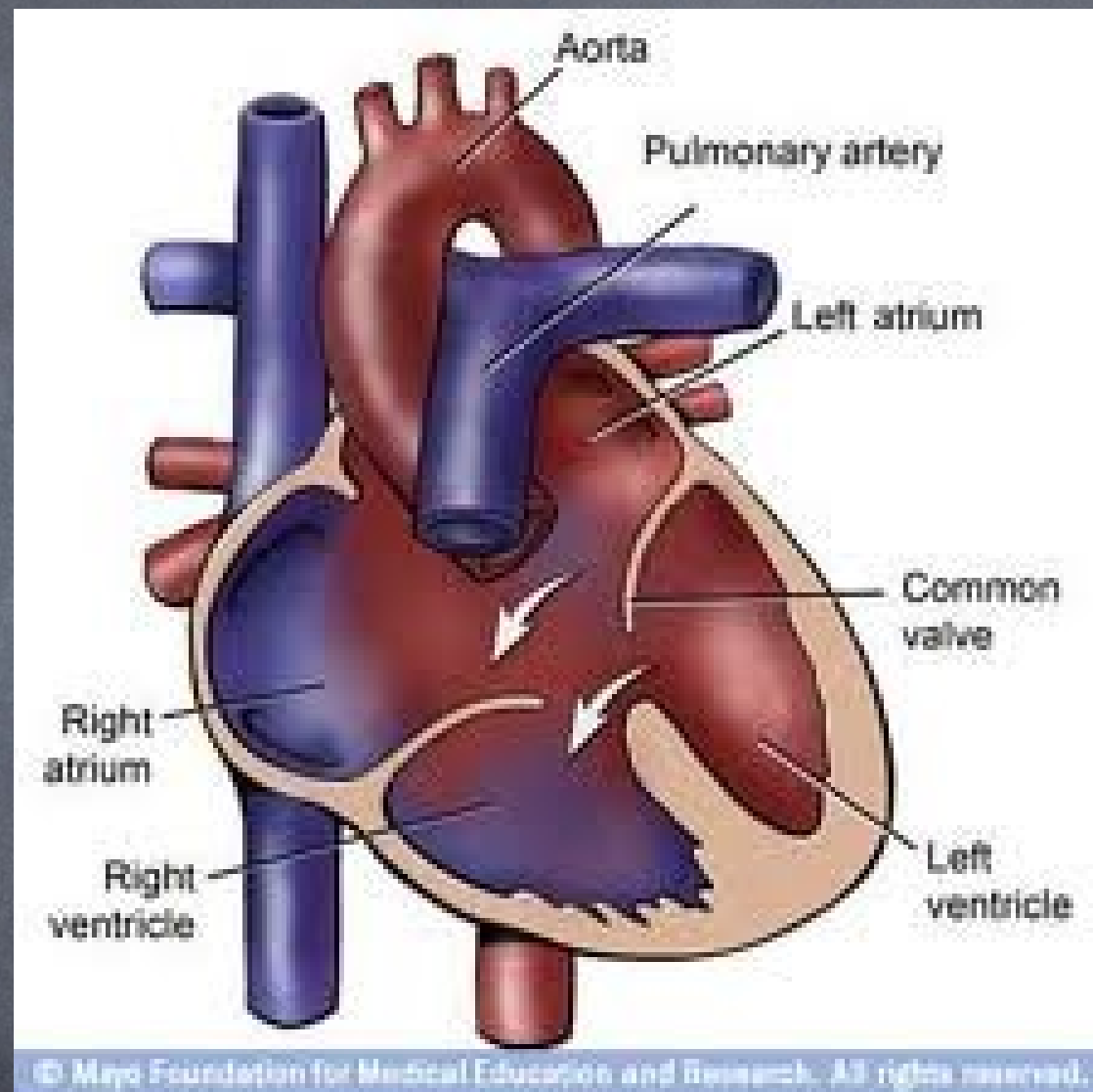

CAVC (AVSD)

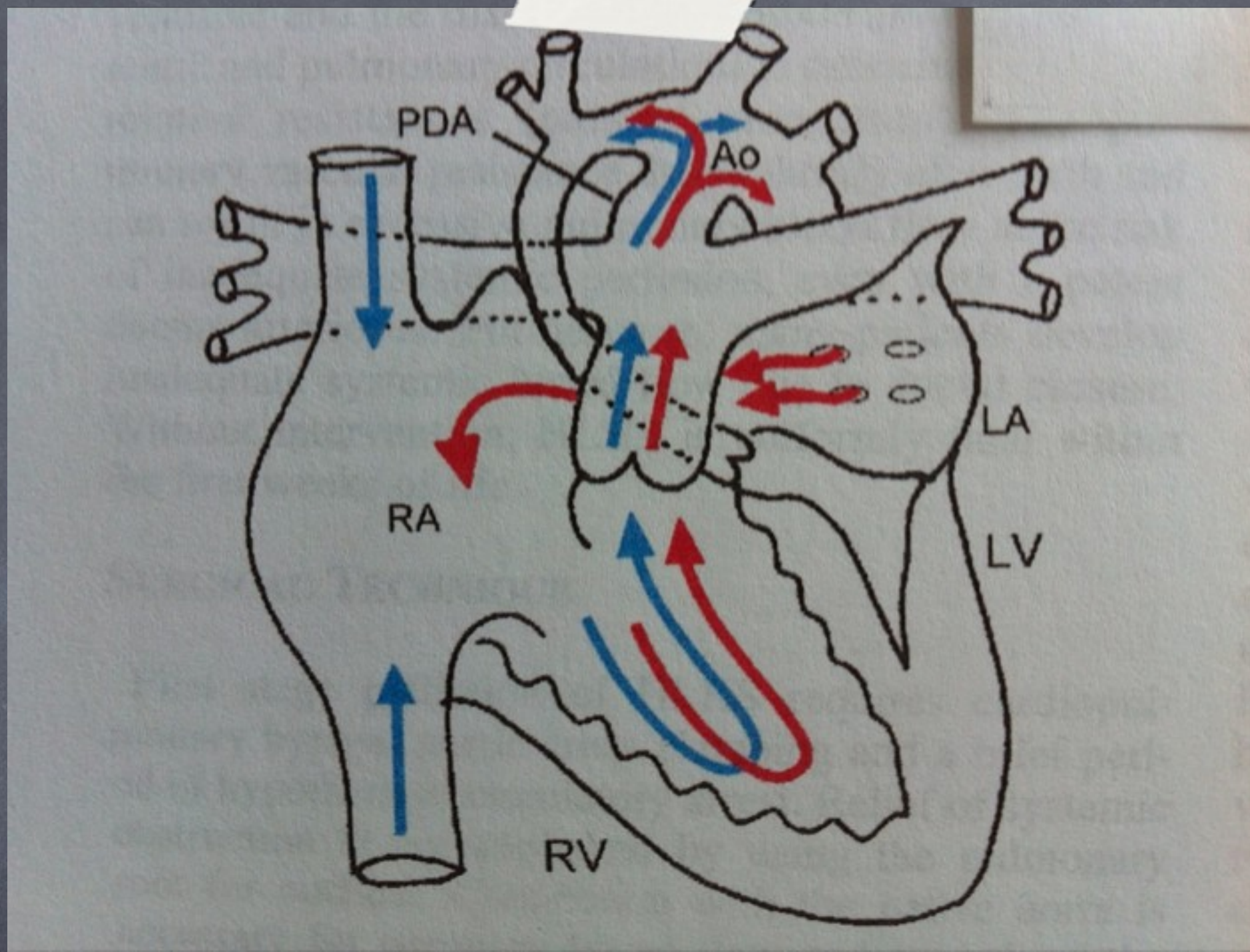

HLHS



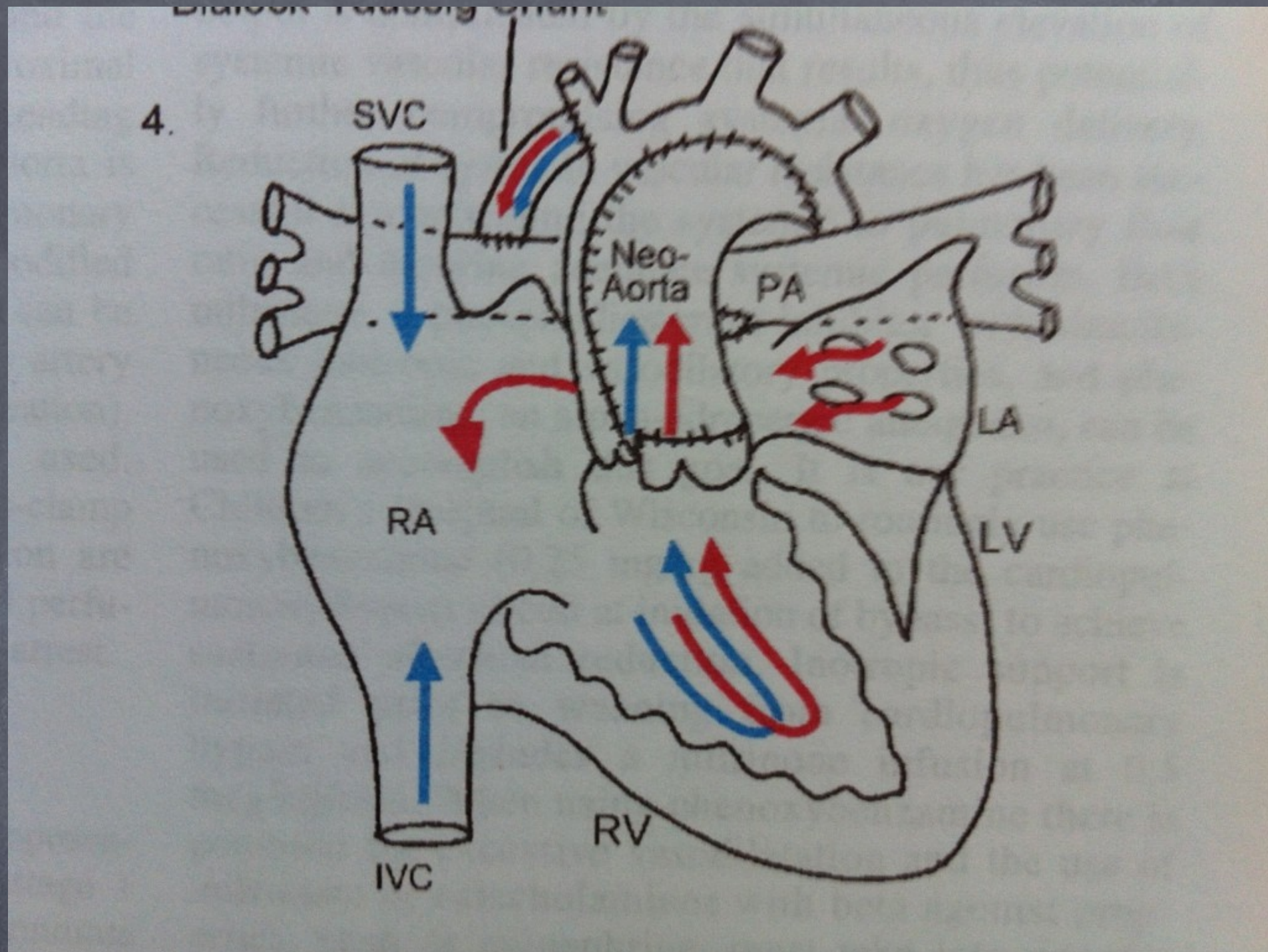

Norwood with BTS



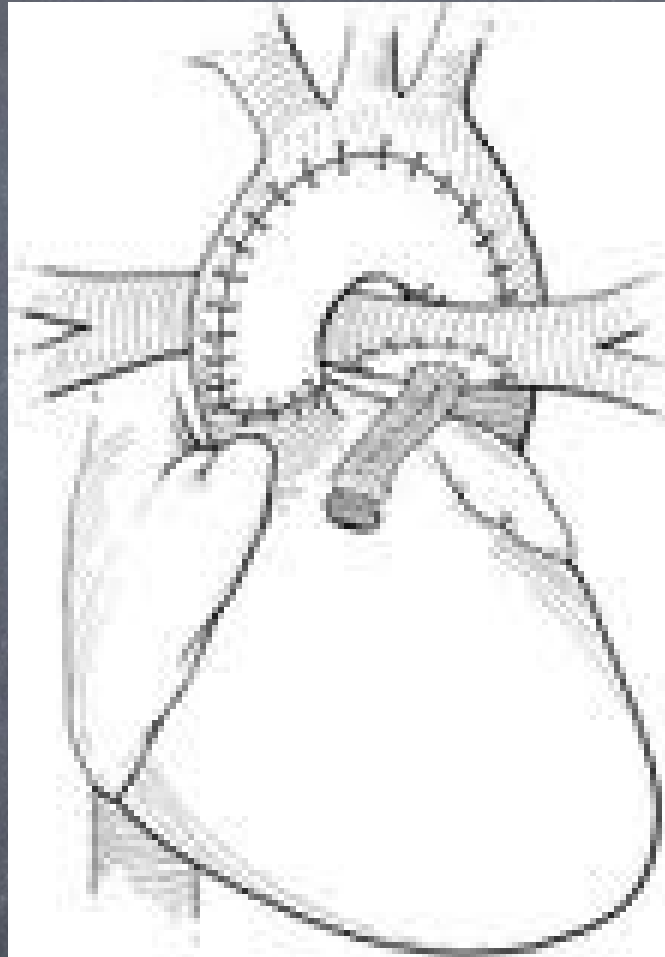

Norwood with Sano
shunt

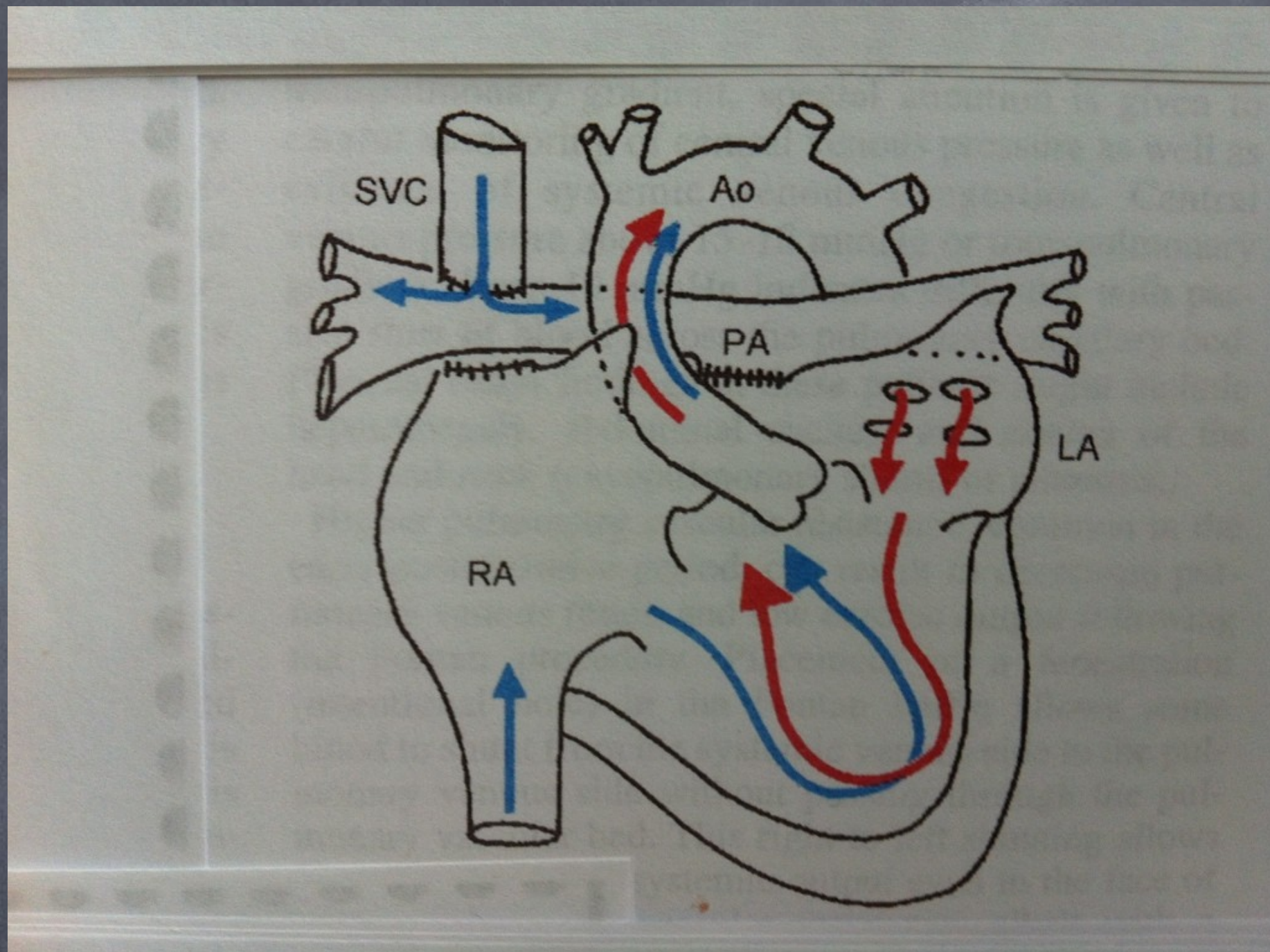

Bidirectional Glenn
shunt

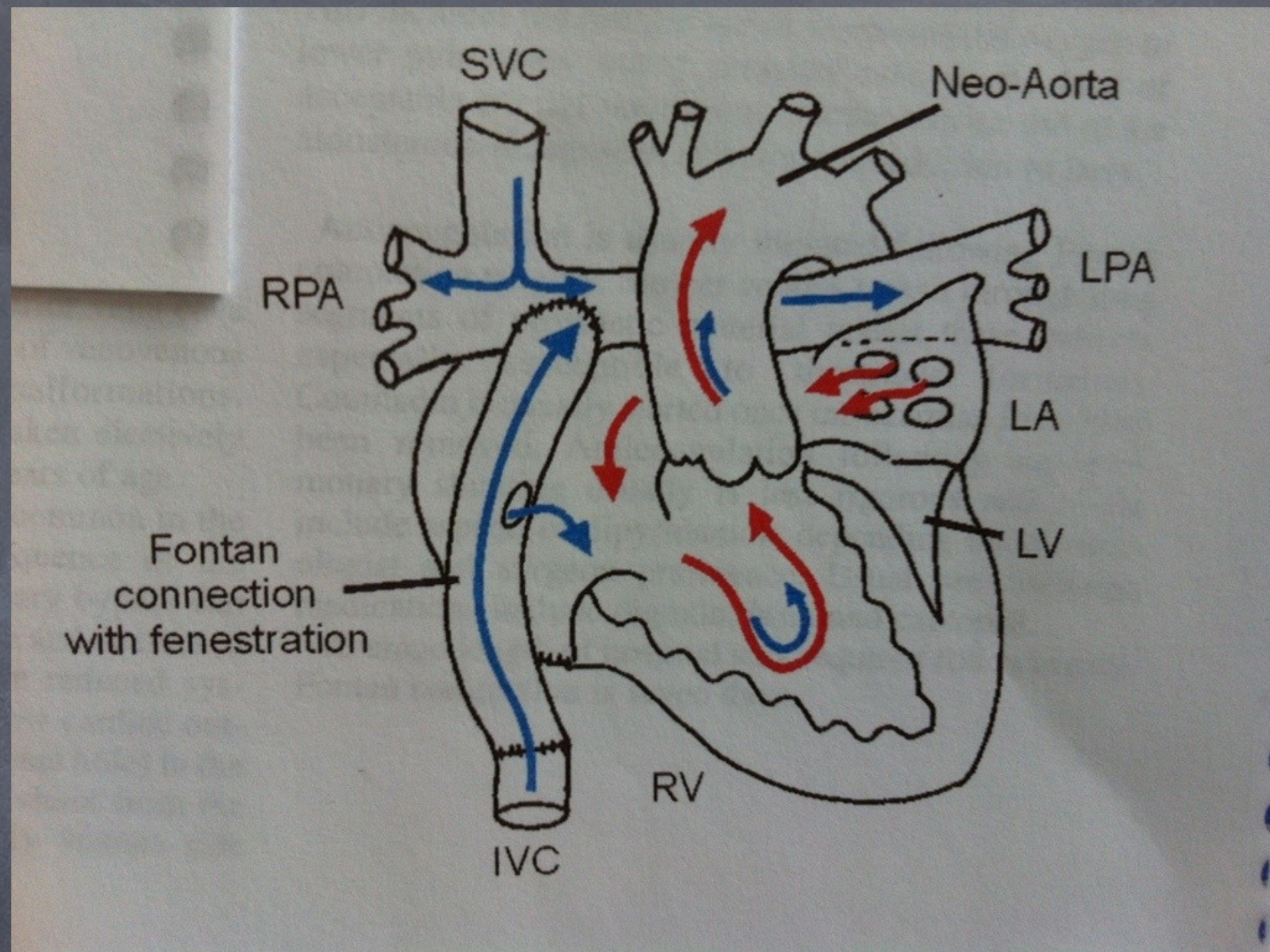

Fontan procedure

1. Tetralogy of Fallot



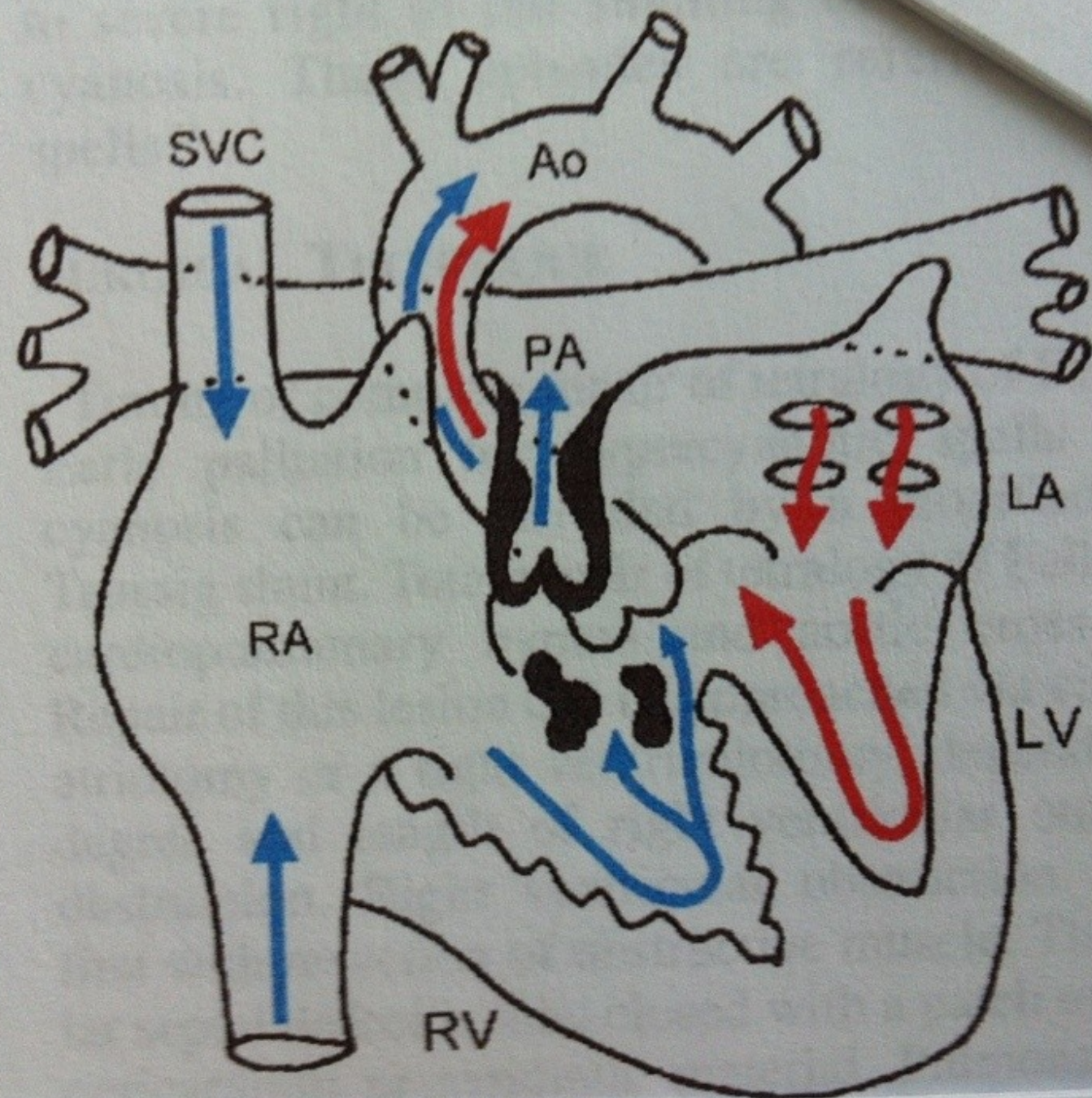

TOF

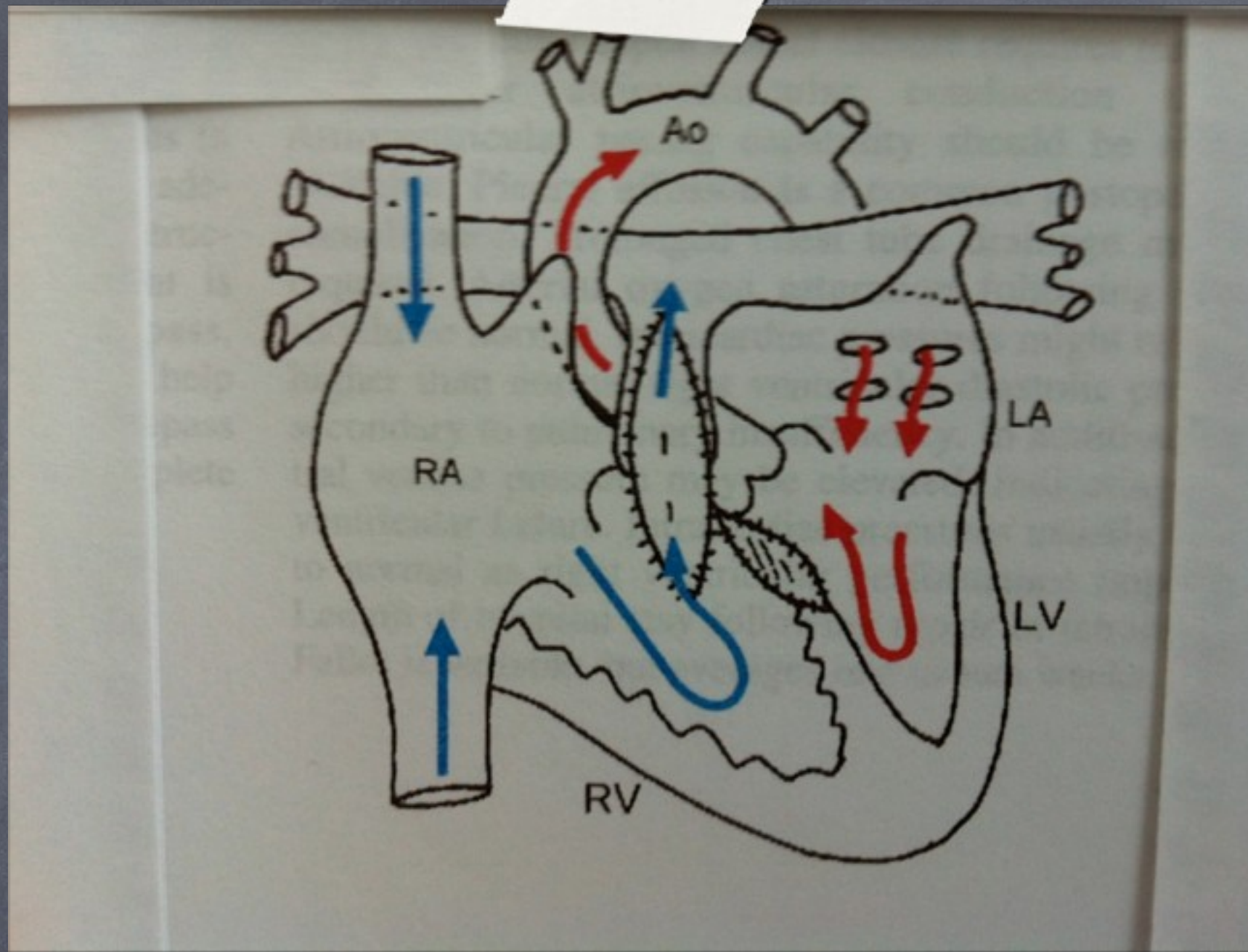

Transannular patch



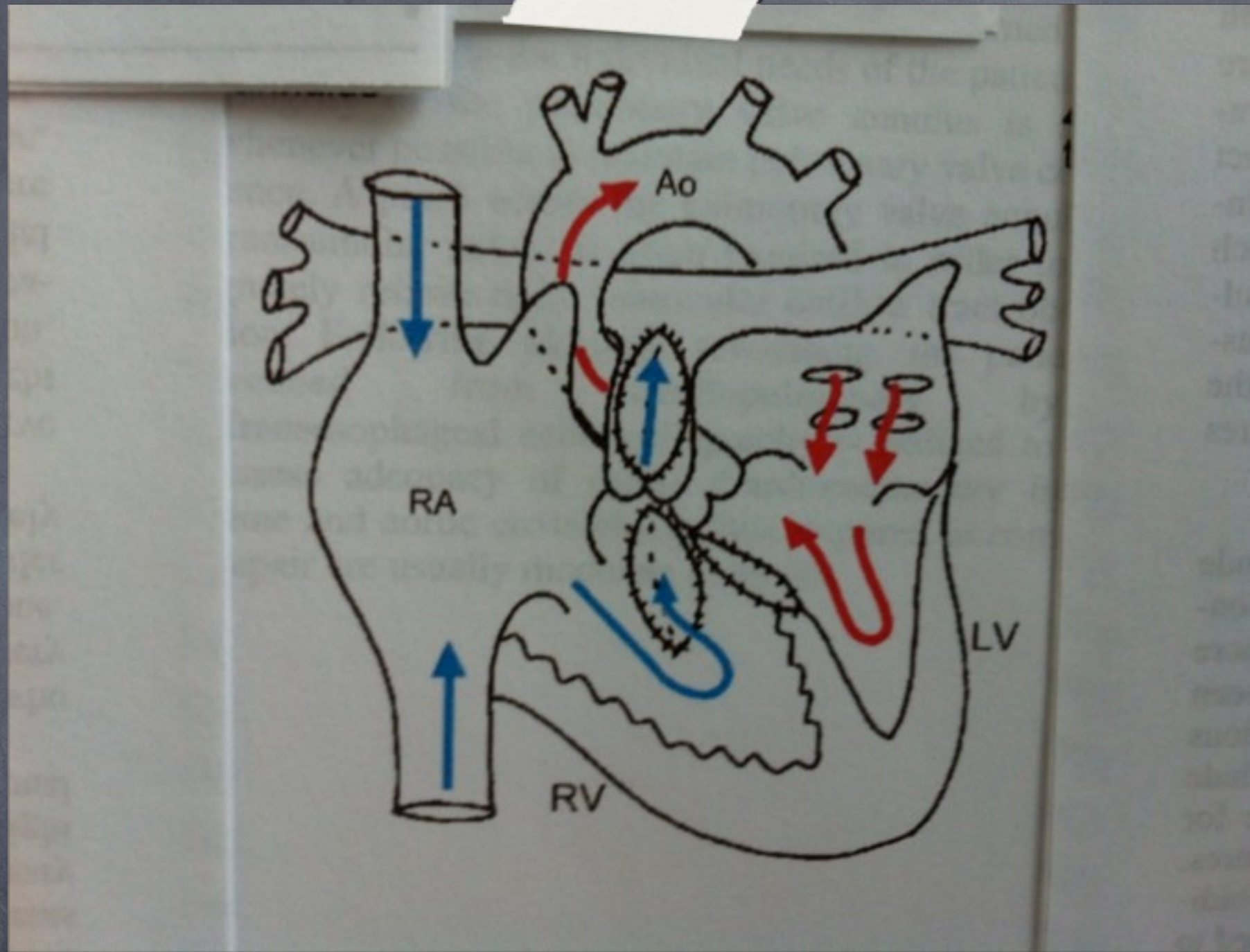

Non-transannular patch

ECMO























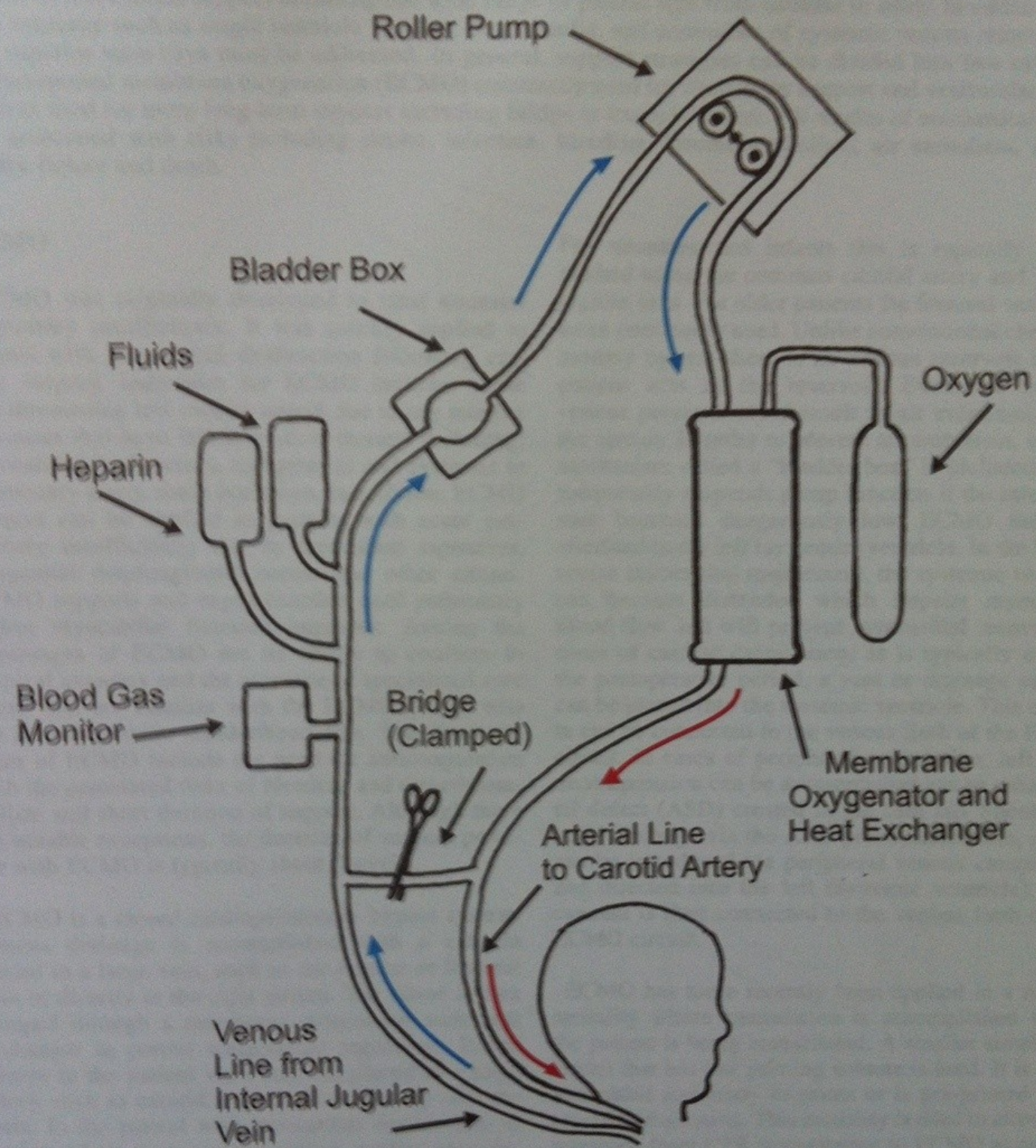

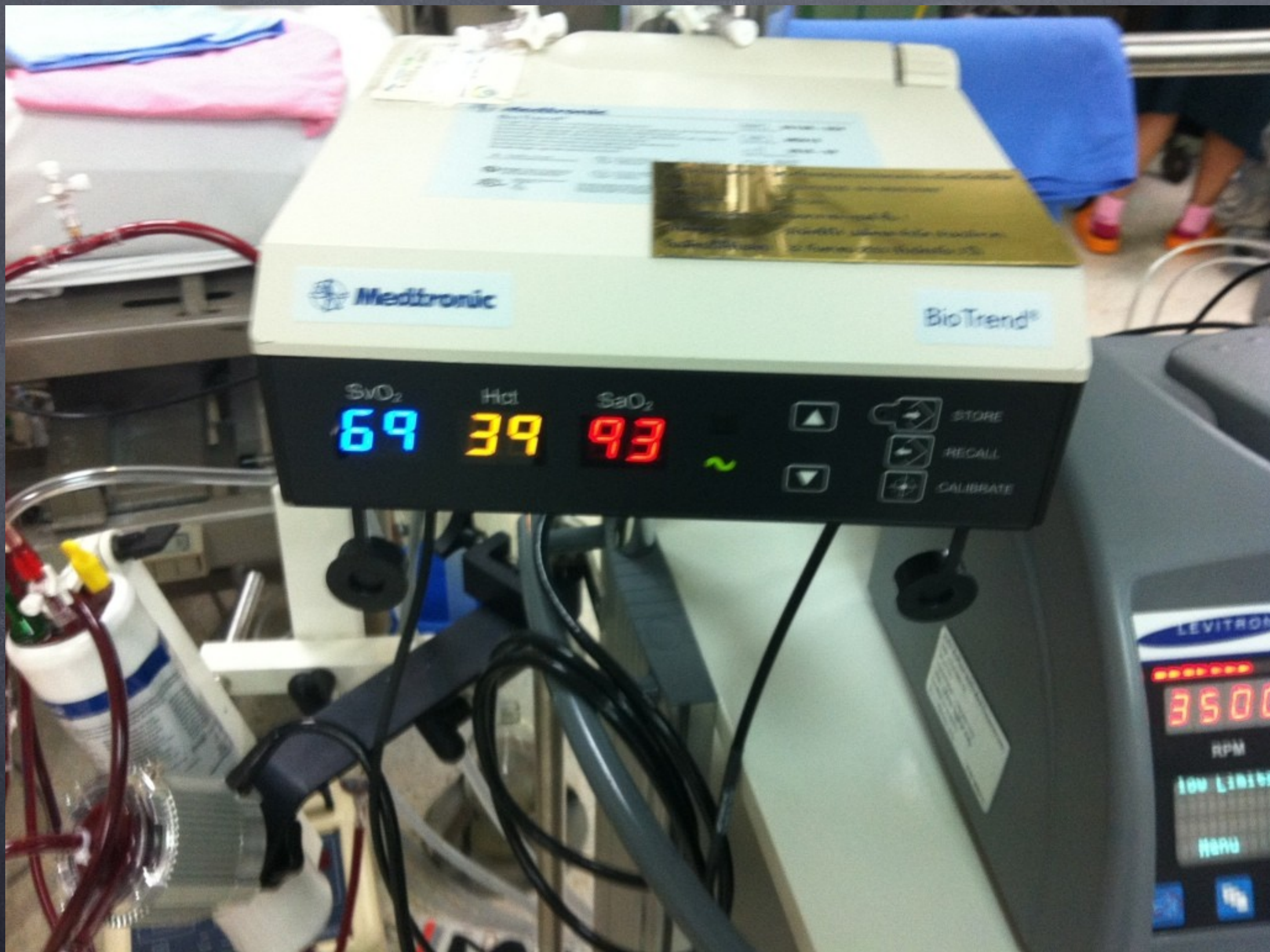

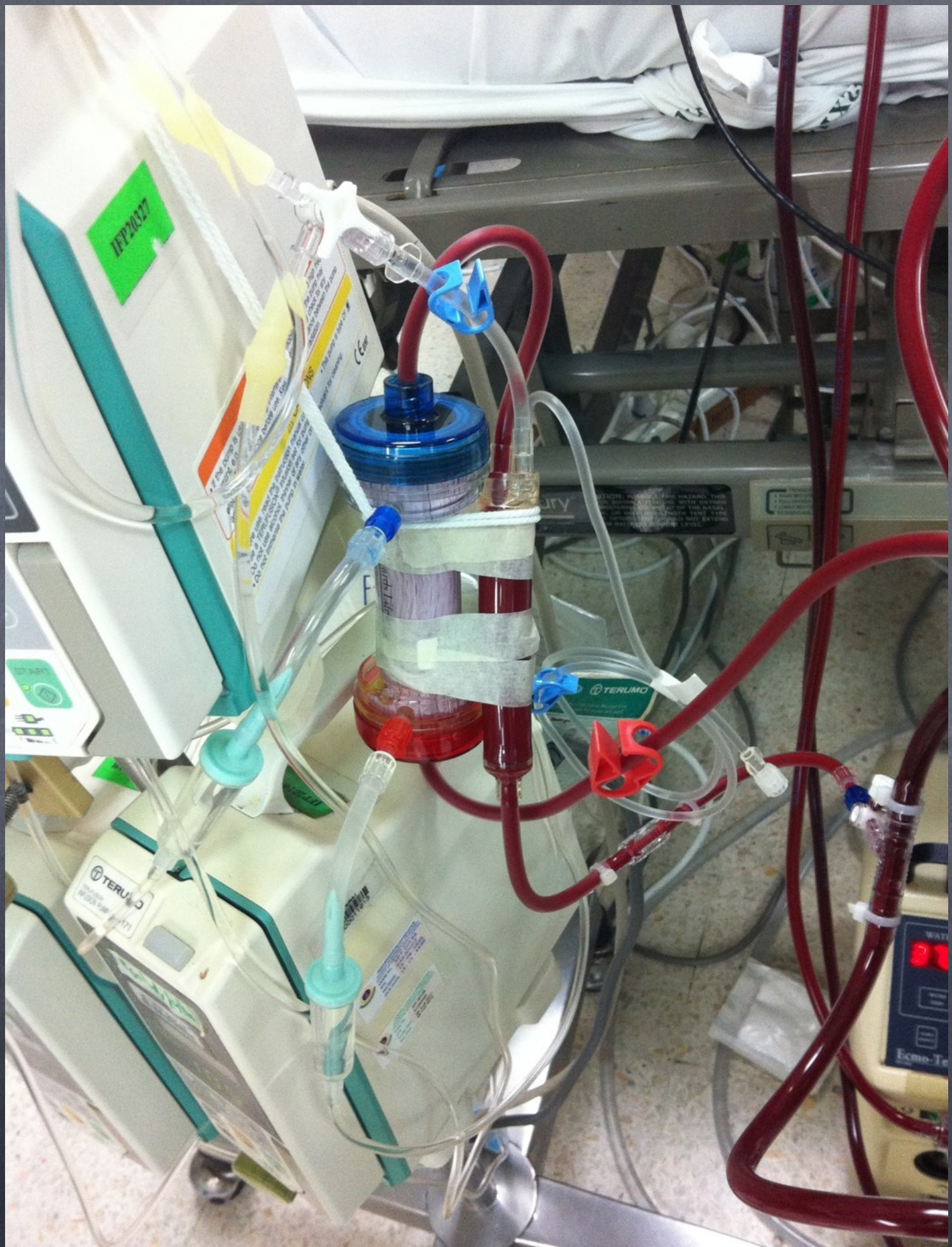

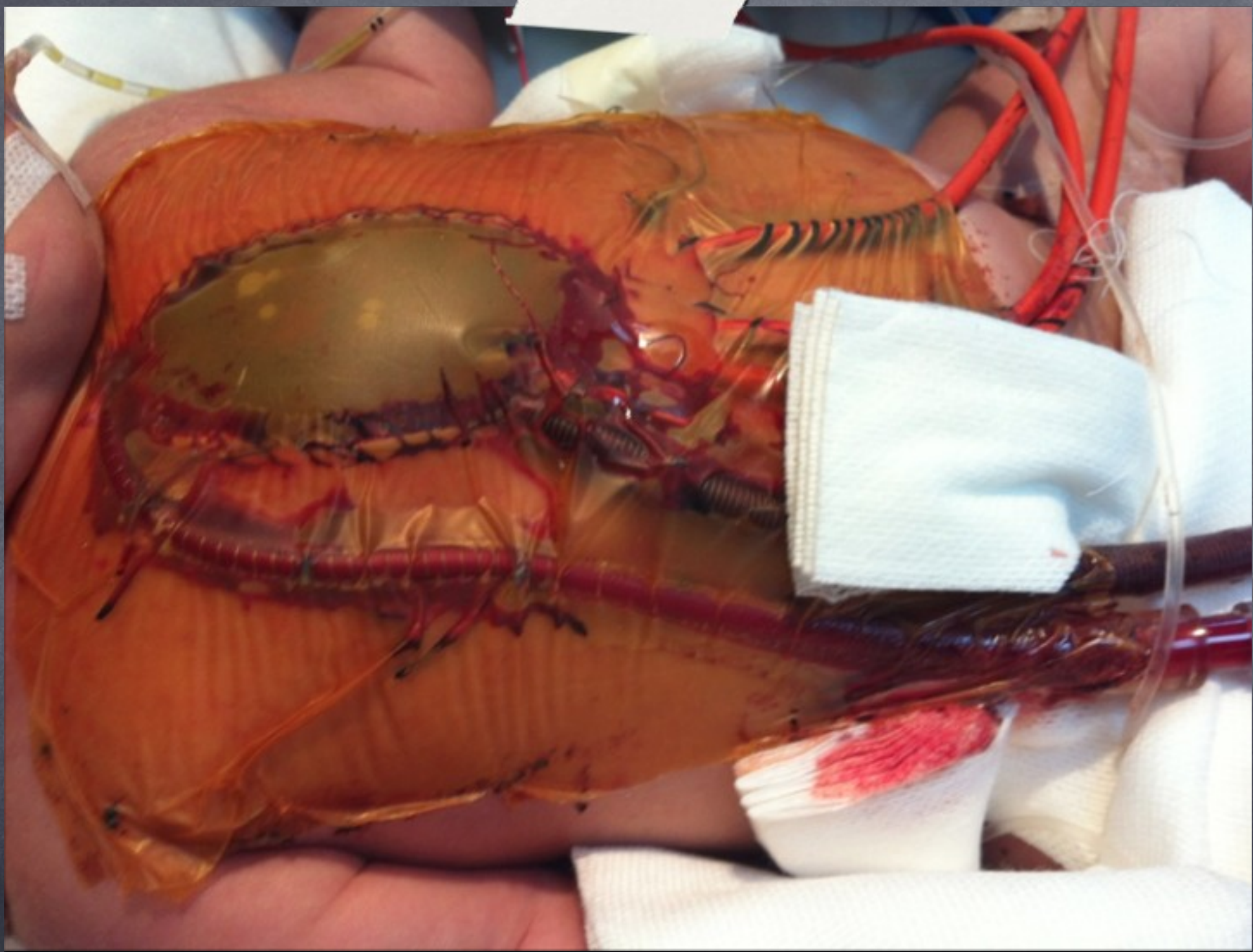

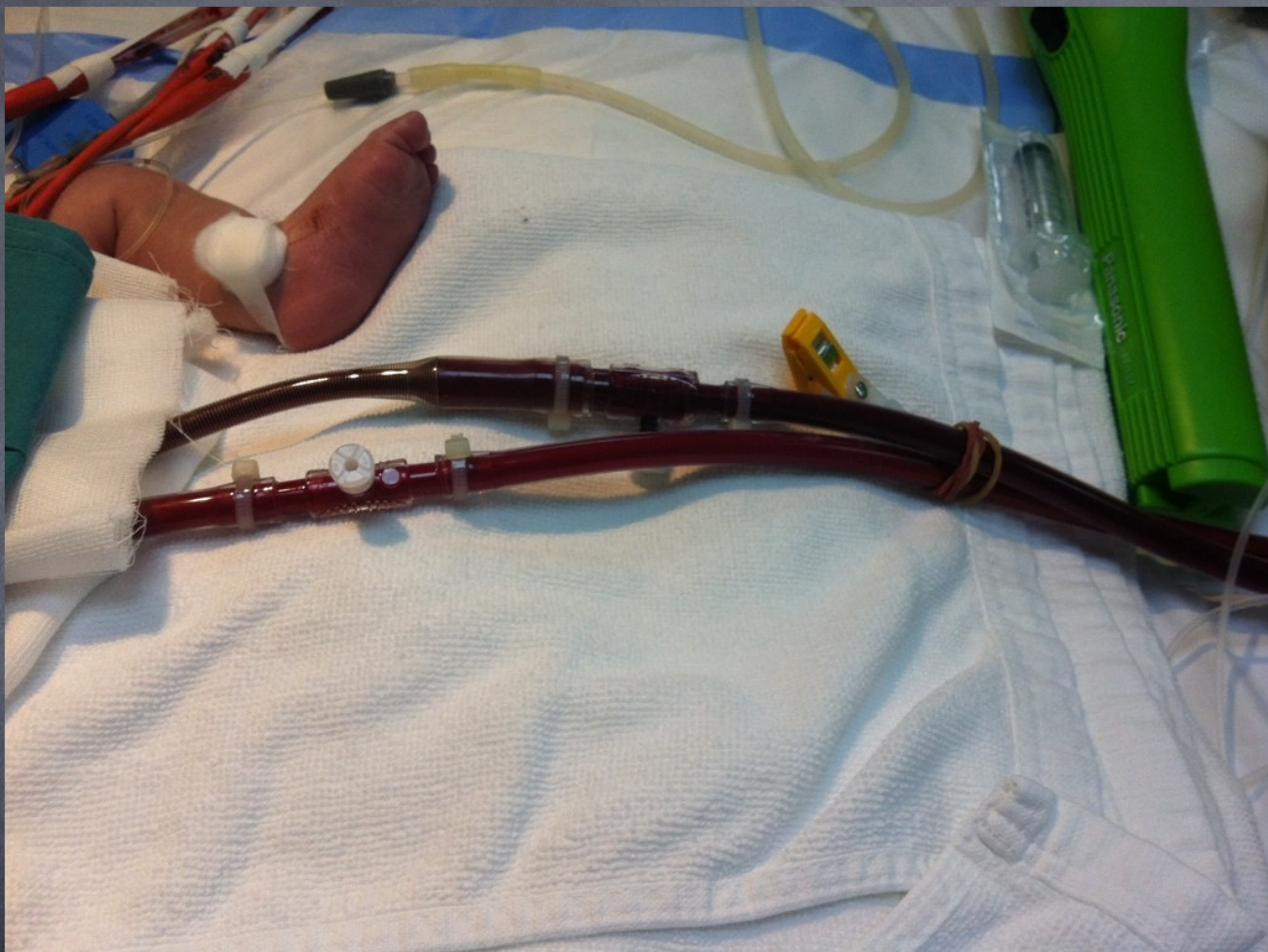

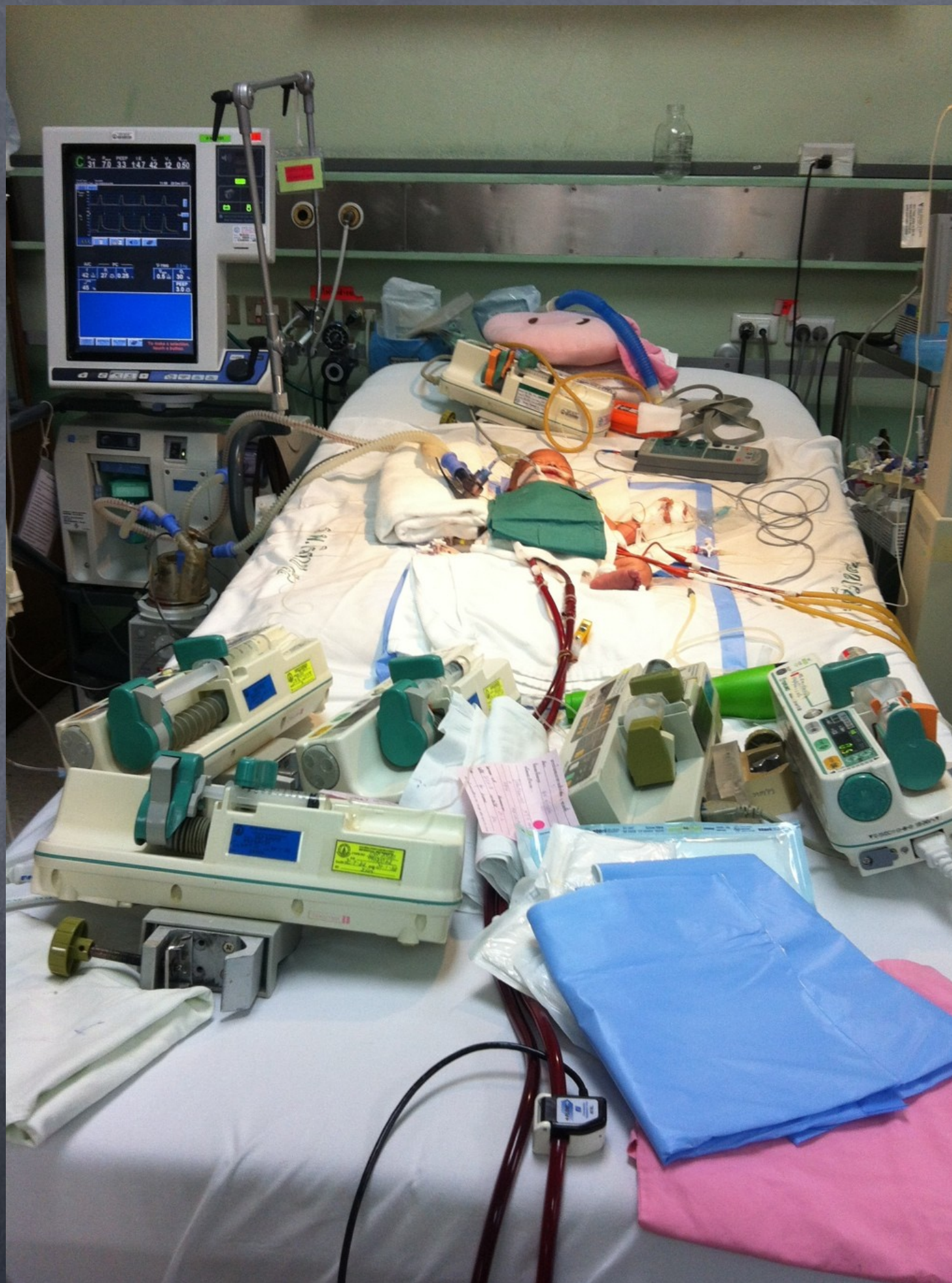

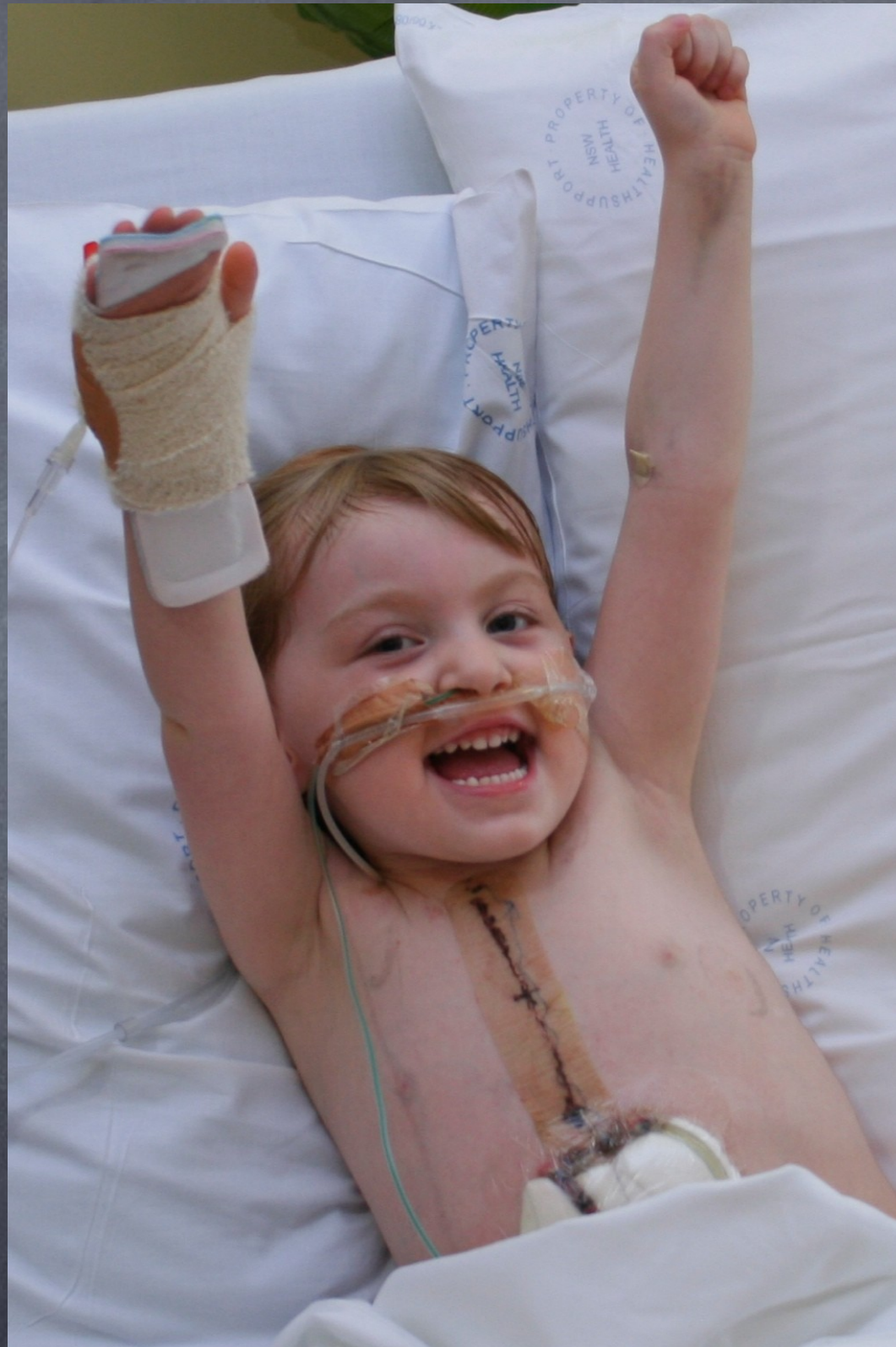

Thank you