

**Akash Institute of Medical Sciences &
Research Centre (AIMSRC)**

Patient Name: MAMATHA^34Y/F	Age/Gender: undefined/undefined	Patient ID: 3215586
Study Date: N/A	Ref. Doctor: john	Accession No: 65800
Reported Date: 16/2/2026, 1:13:21 pm	Modality: CR	Body Part: CHEST

CR CHEST REPORT

History:

Findings:

Key Images:



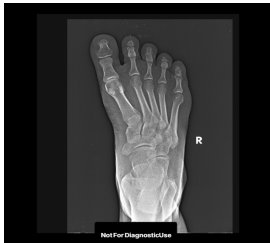

Conclusion:

