

Status: FINAL

Patient Name: HANS RAJ	Age/Gender: 33Y/M	Patient ID: 3049906
Study Date: N/A	Ref. Doctor: hggfyt	Accession No: 53344
Reported Date: 5/2/2026, 3:54:41 pm	Modality: CR	Body Part: PELVIS

CR PELVIS REPORT

History:

- Normal clinical history.

Findings:

- Normal study.
- No abnormality detected.

Conclusion:

- Within normal limits.

Key Images:



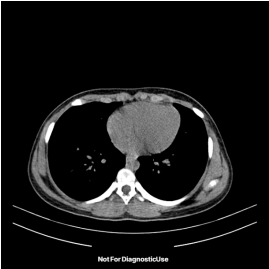

Reported By: N/A

Approved By: N/A