

Status: FINAL

Patient Name: MAMATHA	Age/Gender: 34Y/F	Patient ID: 3215586
Study Date: N/A	Ref. Doctor: dsf	Accession No: 65800
Reported Date: 29/1/2026, 10:59:30 am	Modality: CR	Body Part: CHEST

CR CHEST REPORT

History:

Patient presented with chest pain or trauma. Routine chest examination requested.

Findings:

Lungs are clear bilaterally. Heart size within normal limits. No evidence of consolidation or pneumothorax. Bony thorax is intact.",

Conclusion:

Normal chest radiograph. No acute pathology detected.

Key Images:



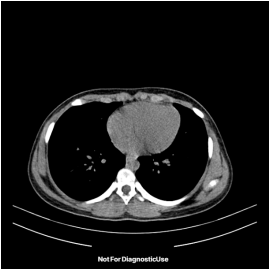

Reported By: N/A

Approved By: N/A